



INSTITUTO DO  
CÂNCER  
DO ESTADO DE  
SÃO PAULO  
OCTAVIO FRIAS DE OLIVEIRA

ORGANIZAÇÃO SOCIAL DE SAÚDE



# Caso do mês

**Marcela Regina Longo Borsato**

Sociedade Brasileira de Patologia

## Dados clínicos

---

- Paciente do sexo feminino, 55 anos
- Nódulo renal à esquerda medindo 3,8 cm

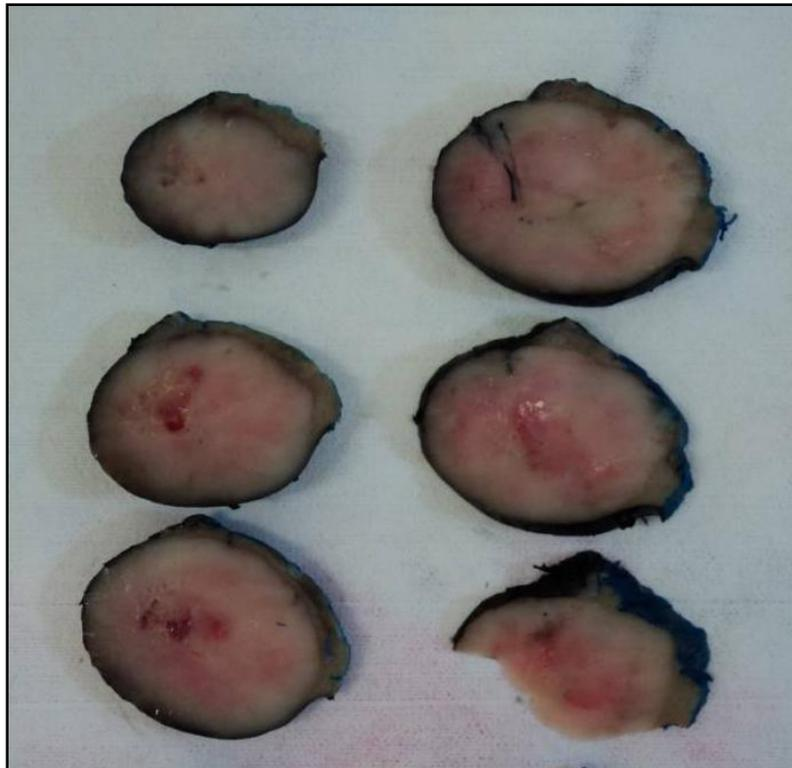

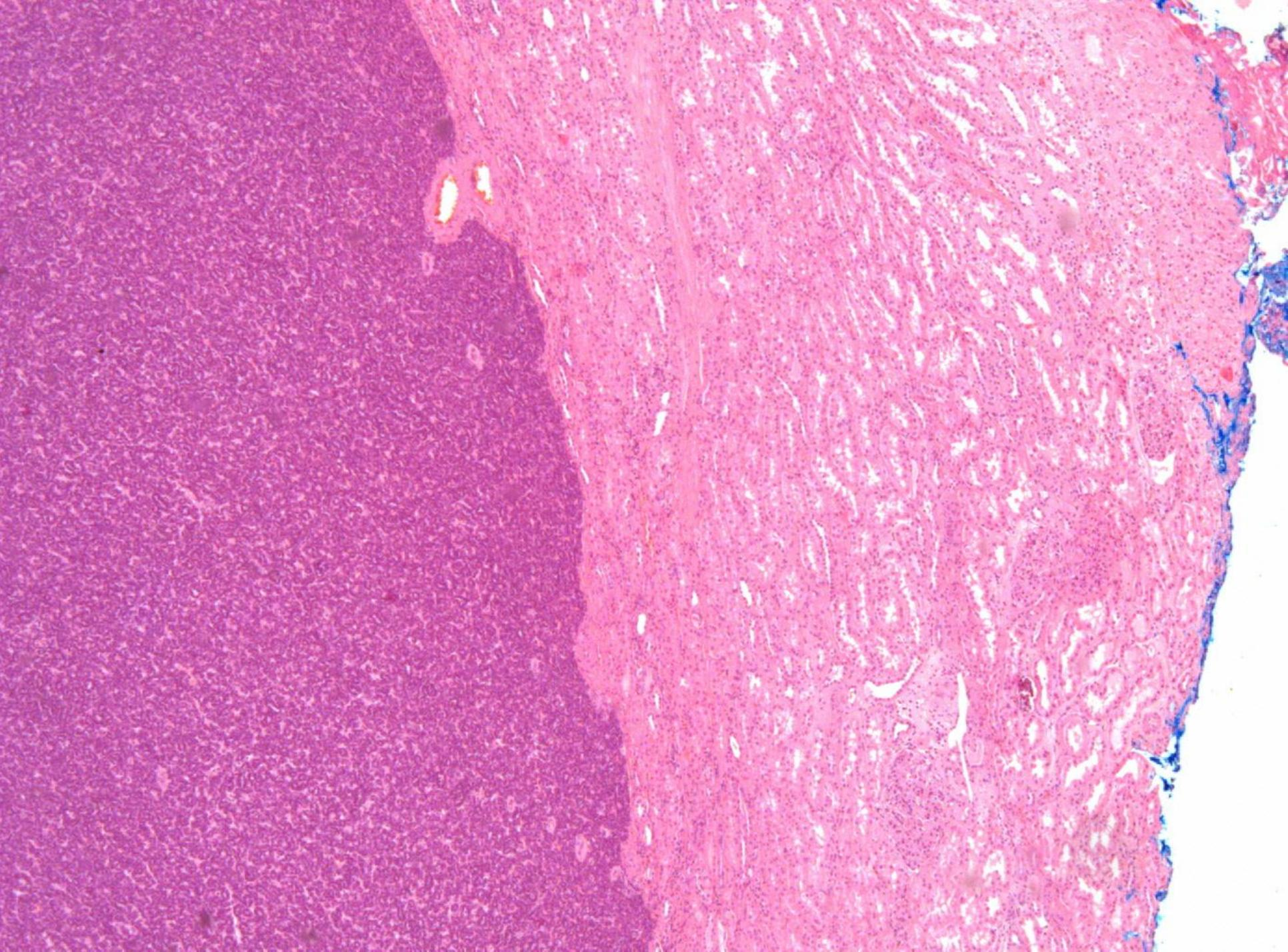

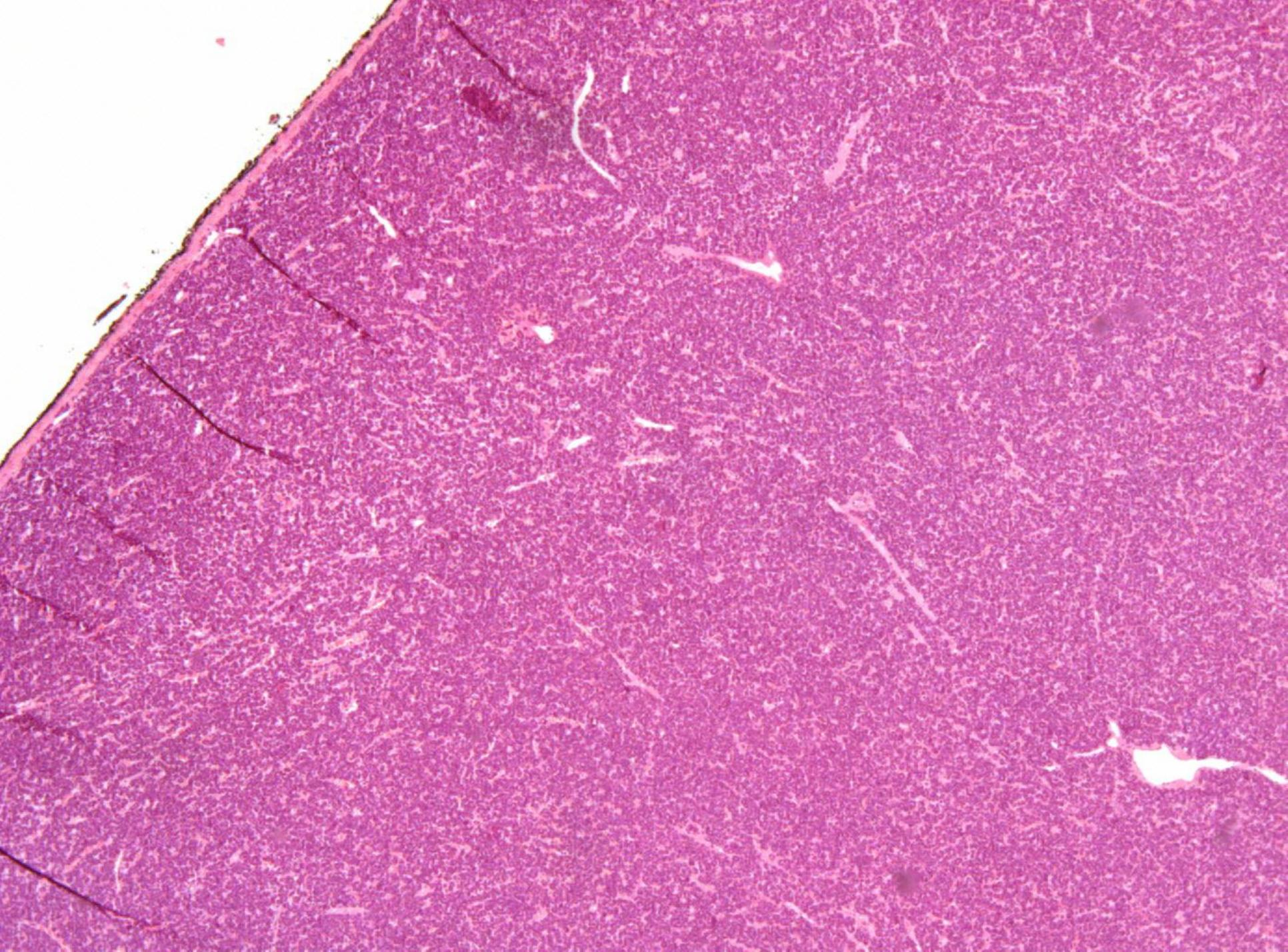

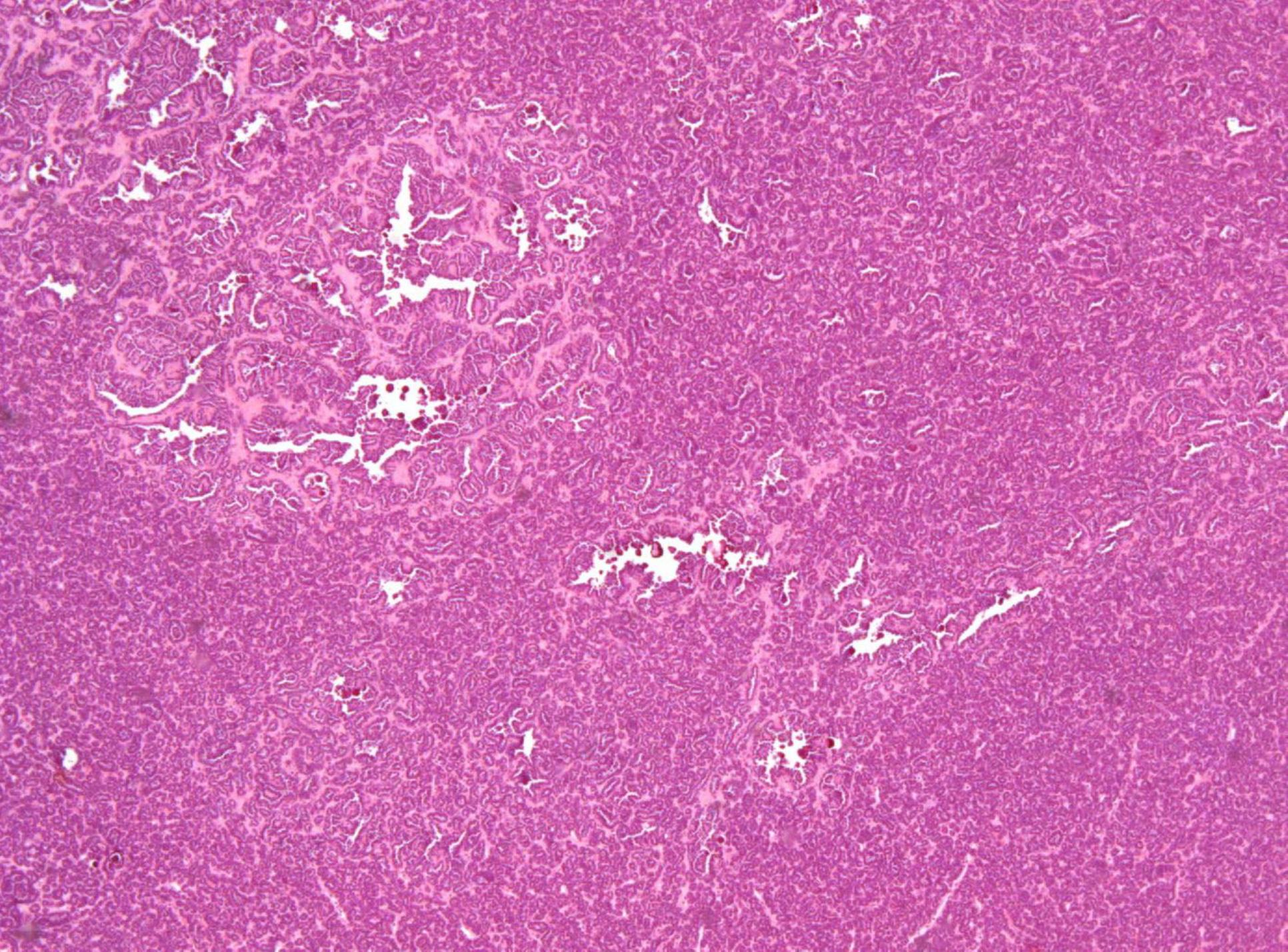

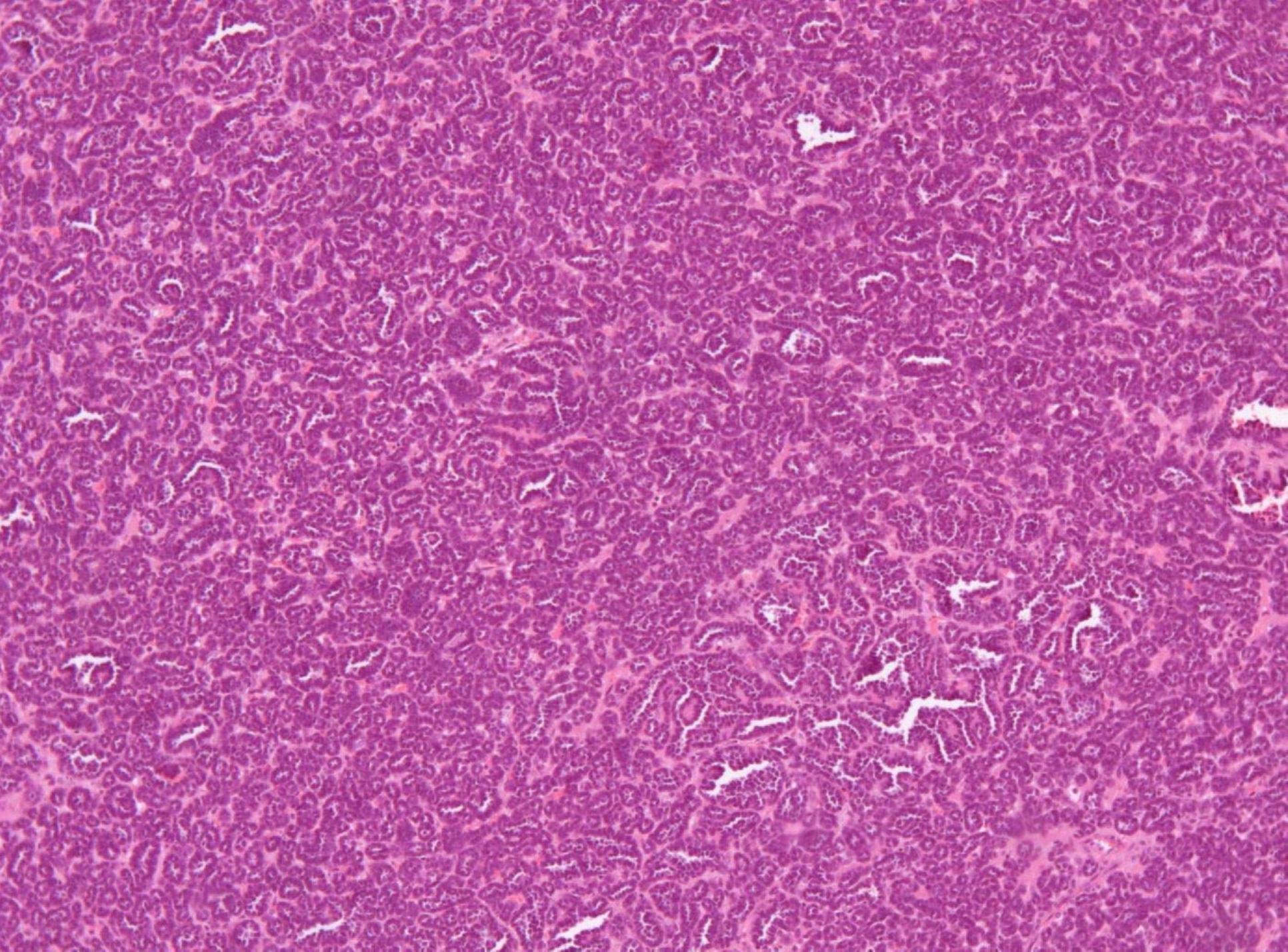

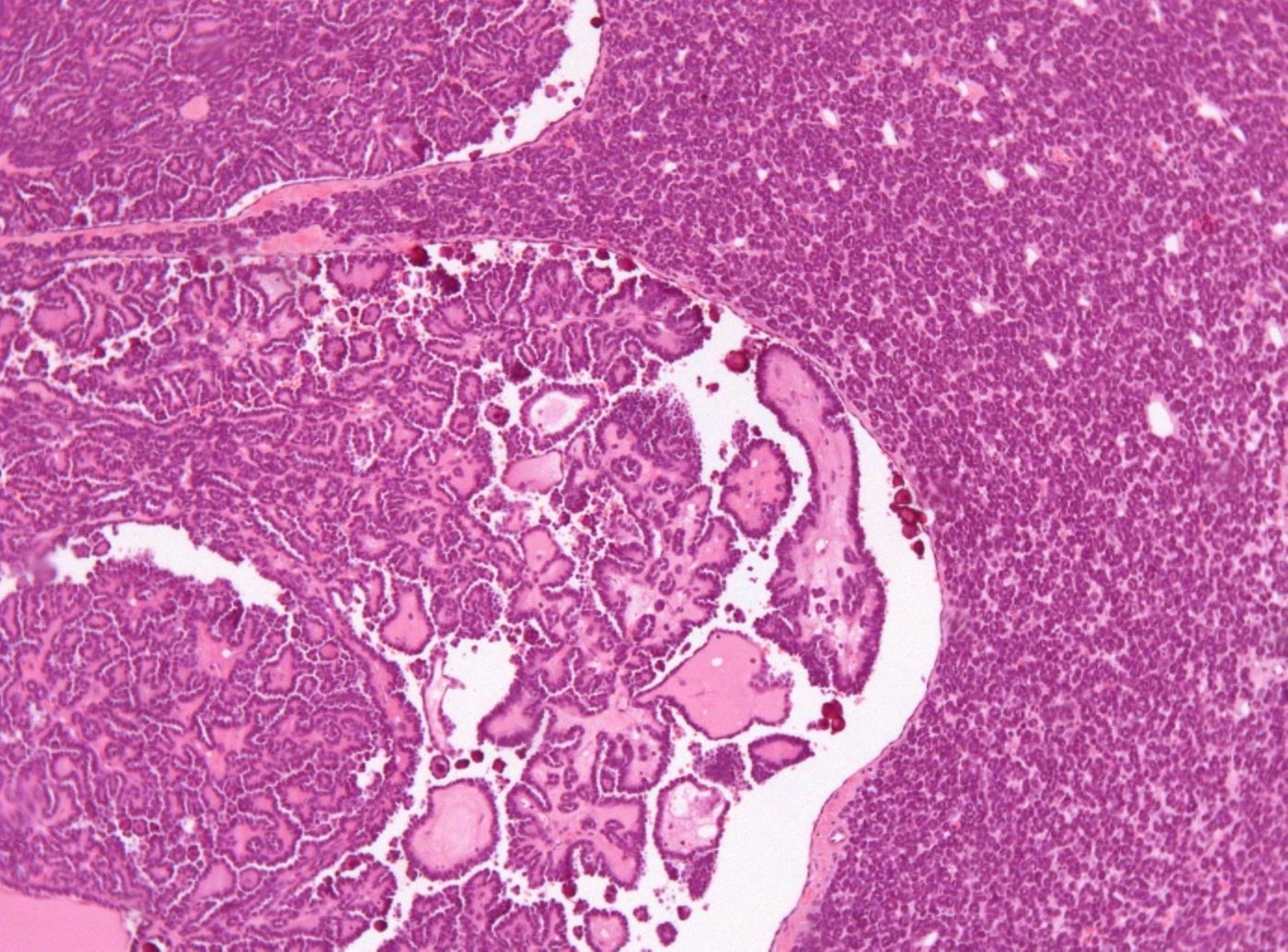

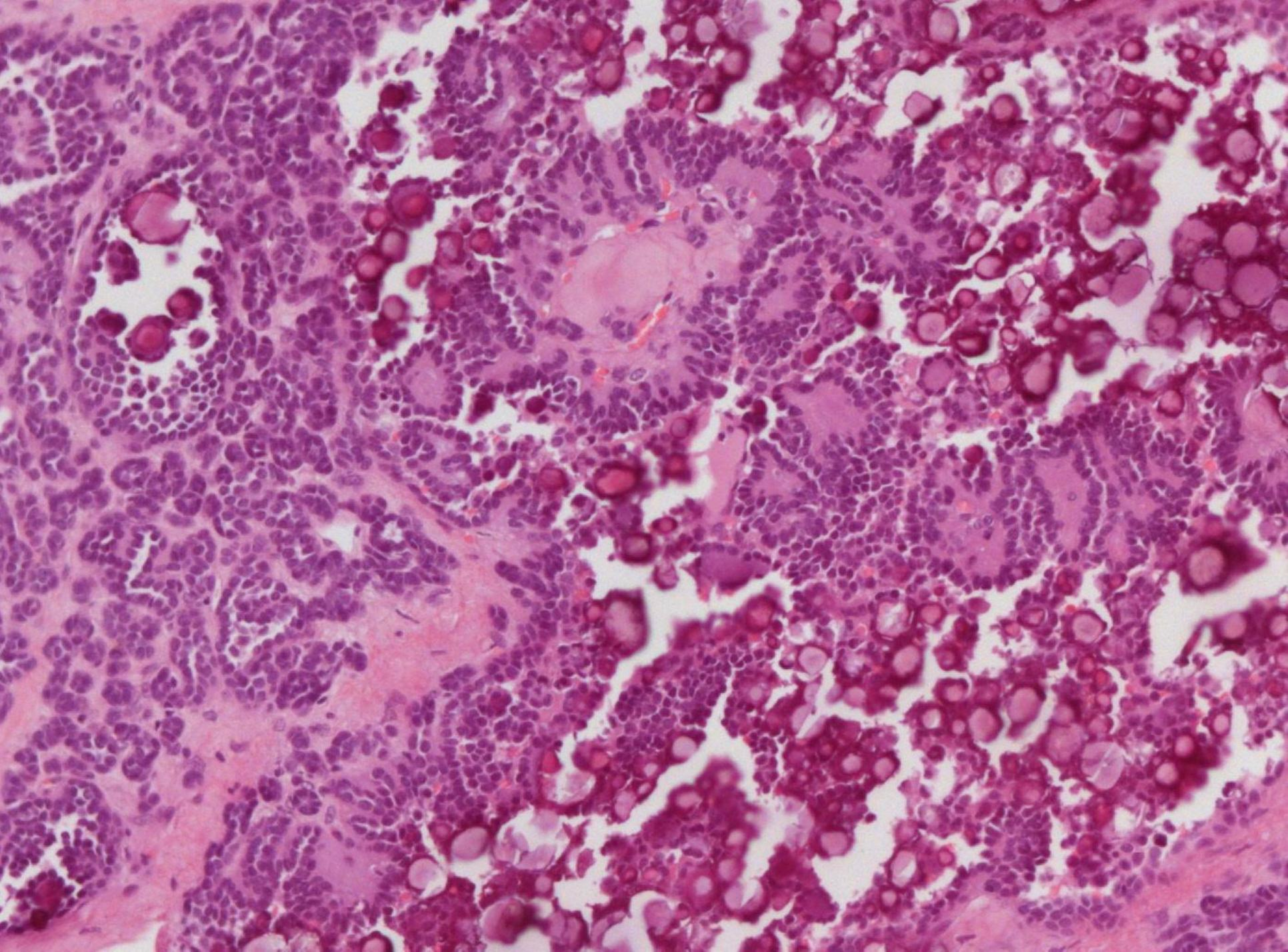

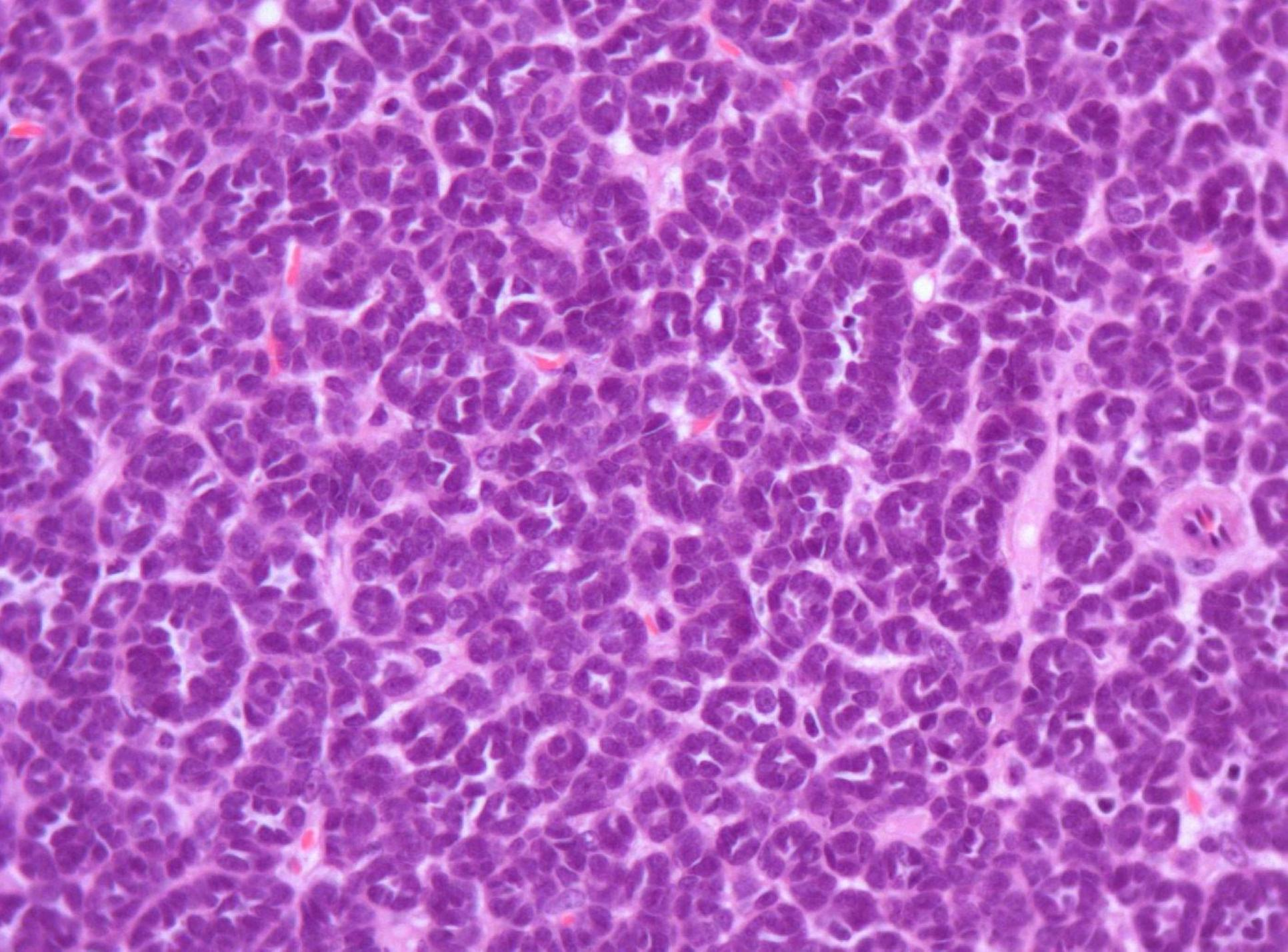

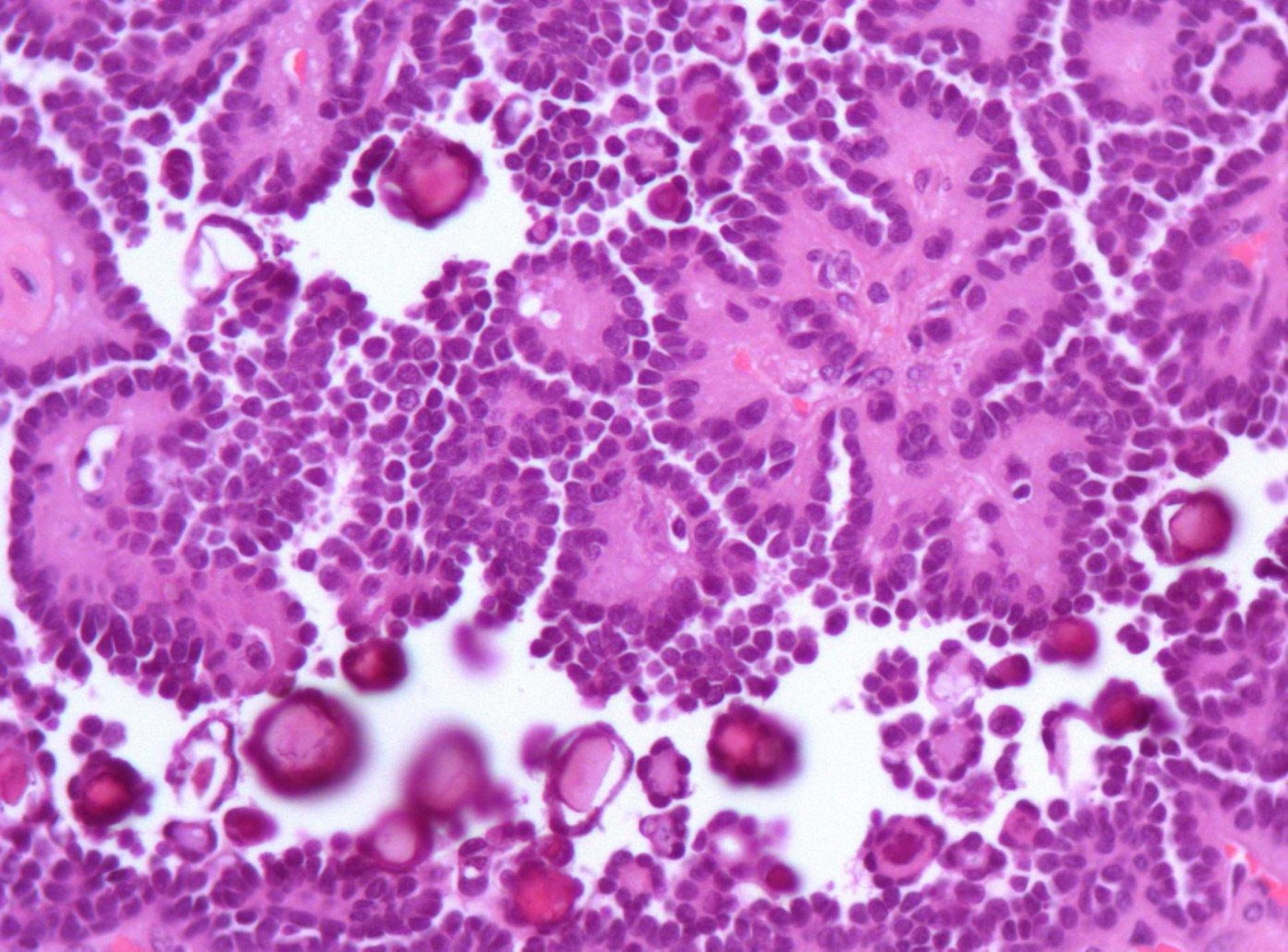

Sociedade Brasileira de Patologia

**Com base nos achados  
morfológicos, qual o seu  
diagnóstico?**