Sociedade Brasileira de Patologia



Leandro L L Freitas
lluizfreitas@uol.com.br

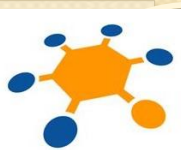

Caso II (9592-15):AVM, 71 anos, fem

A) **Tiroidectomia total** (10g):
Nódulos tireoidianos bilaterais de
1,5 e 1,3 cm.

B) “**Parótida esquerda**”: nódulos
de até 3,0cm, sem aspecto de
glândula parótida











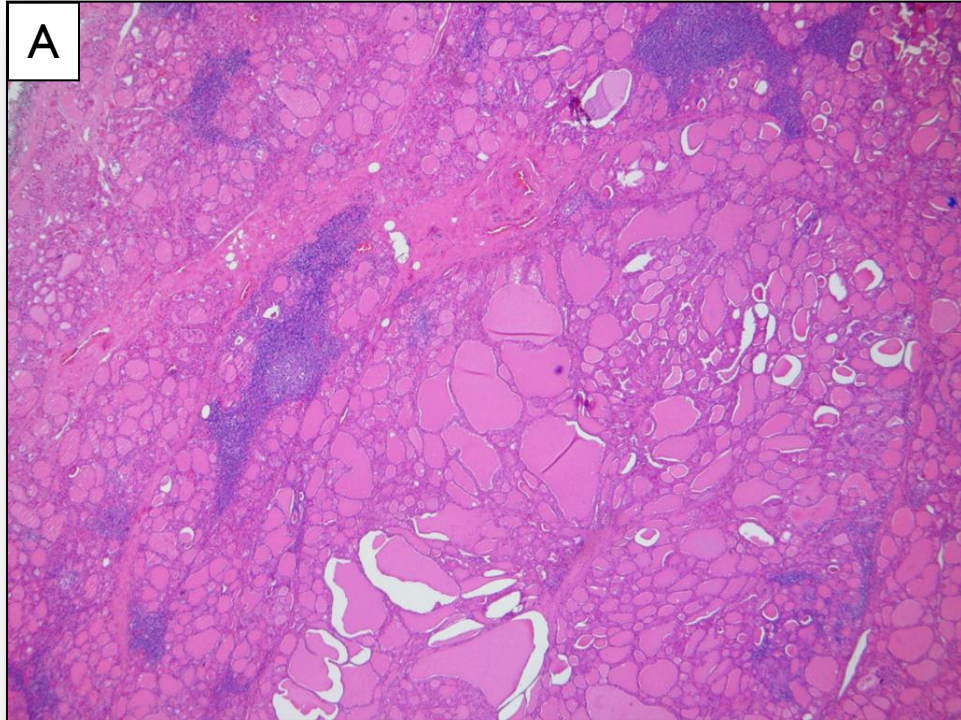

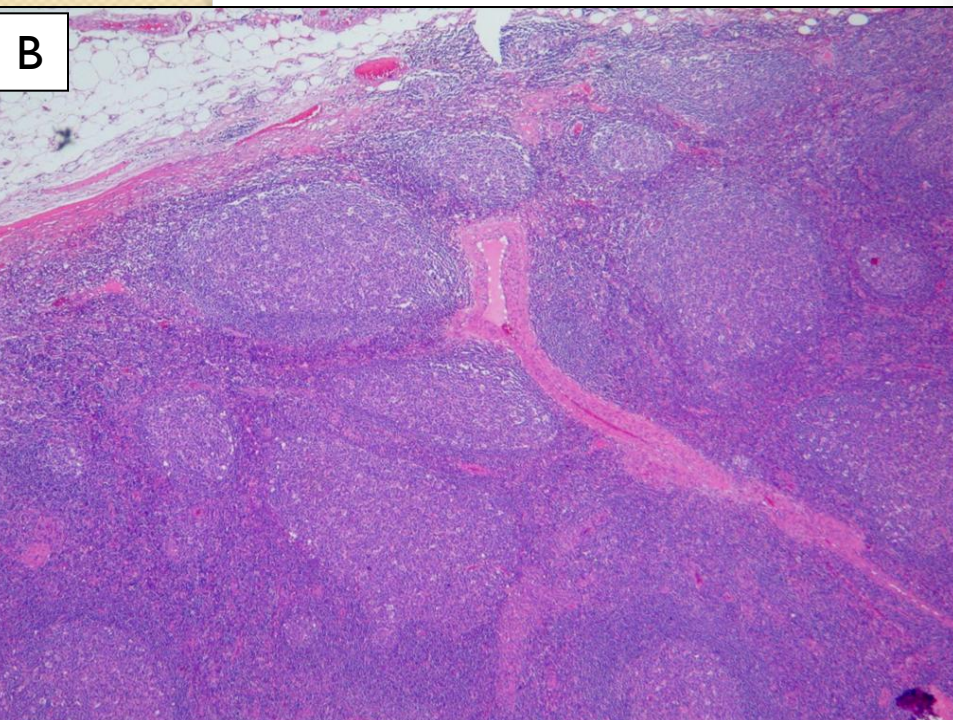

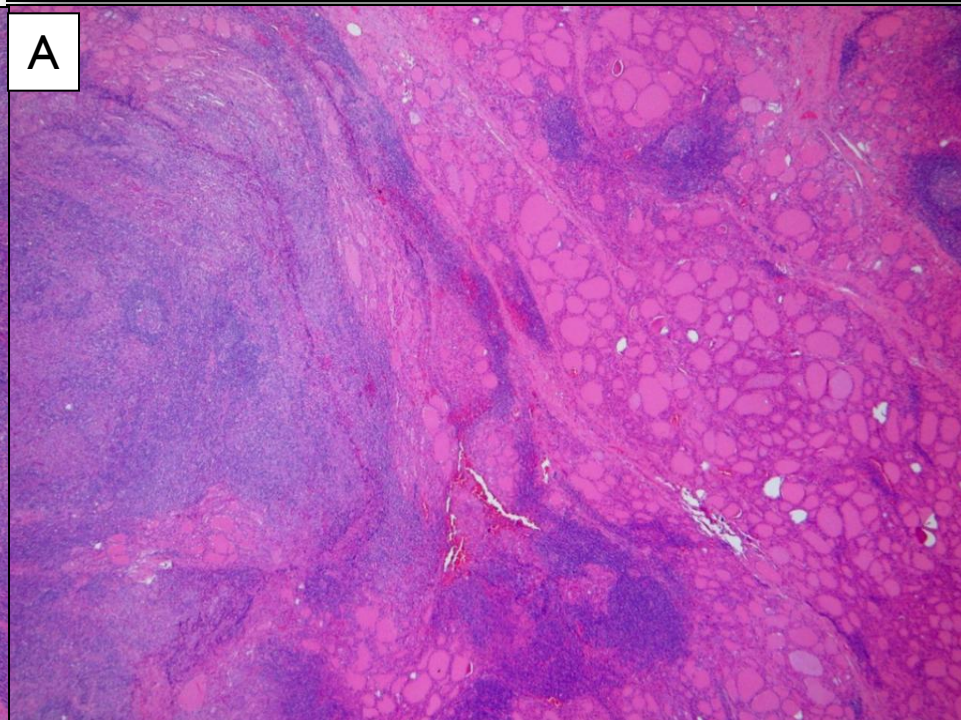

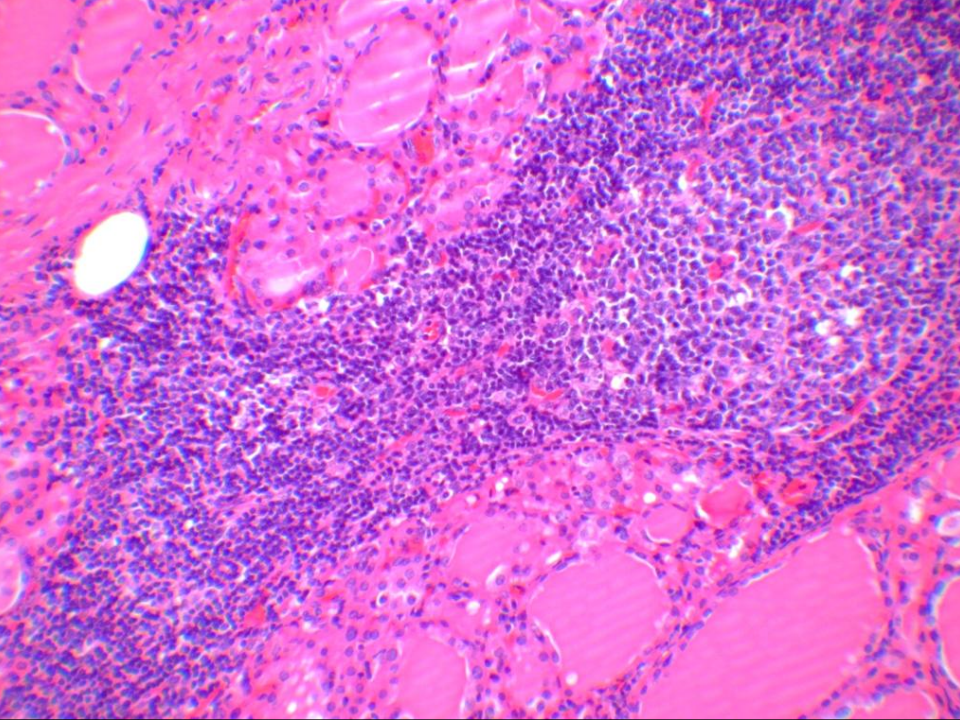

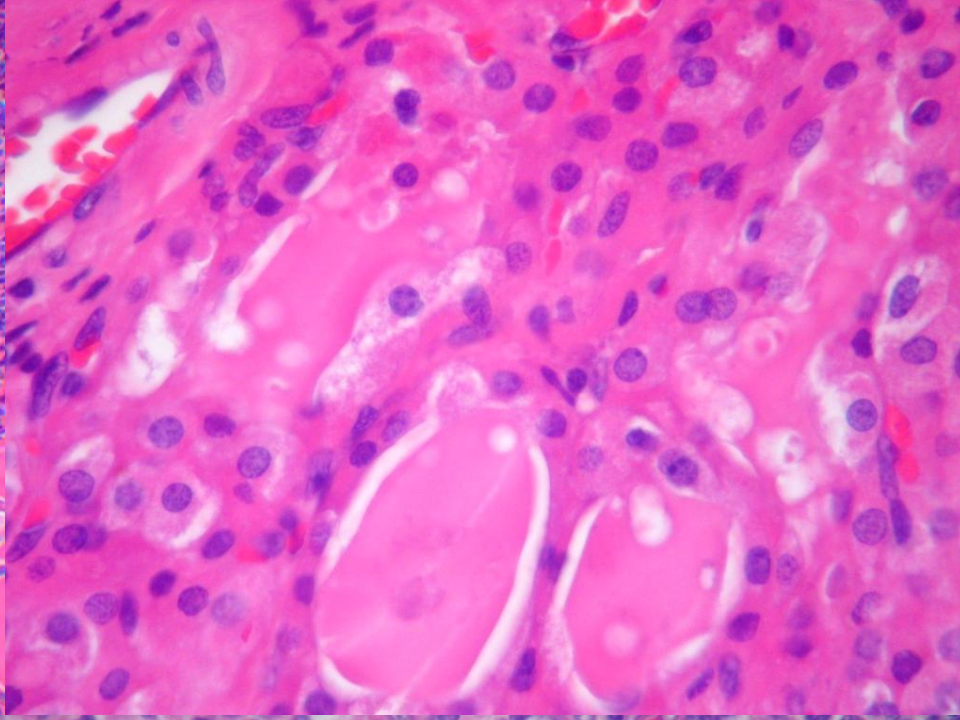

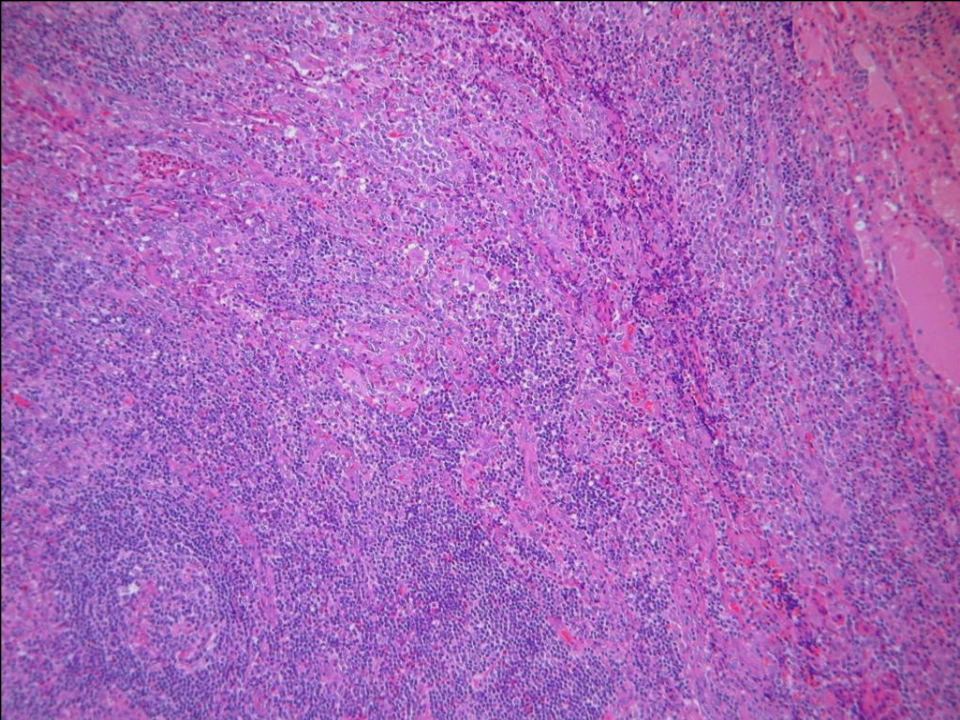

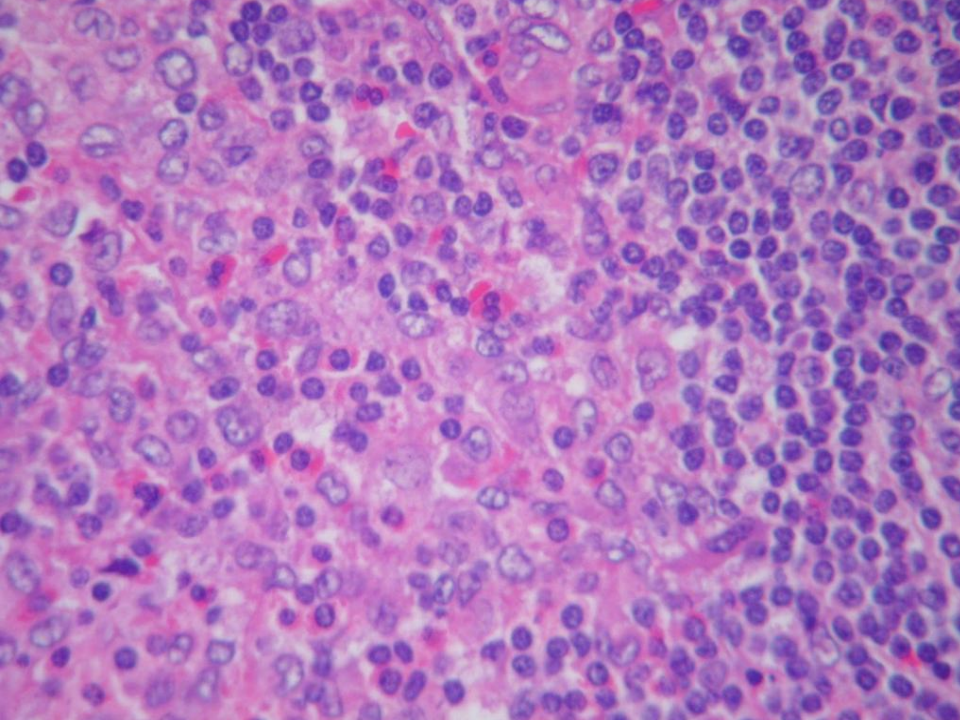

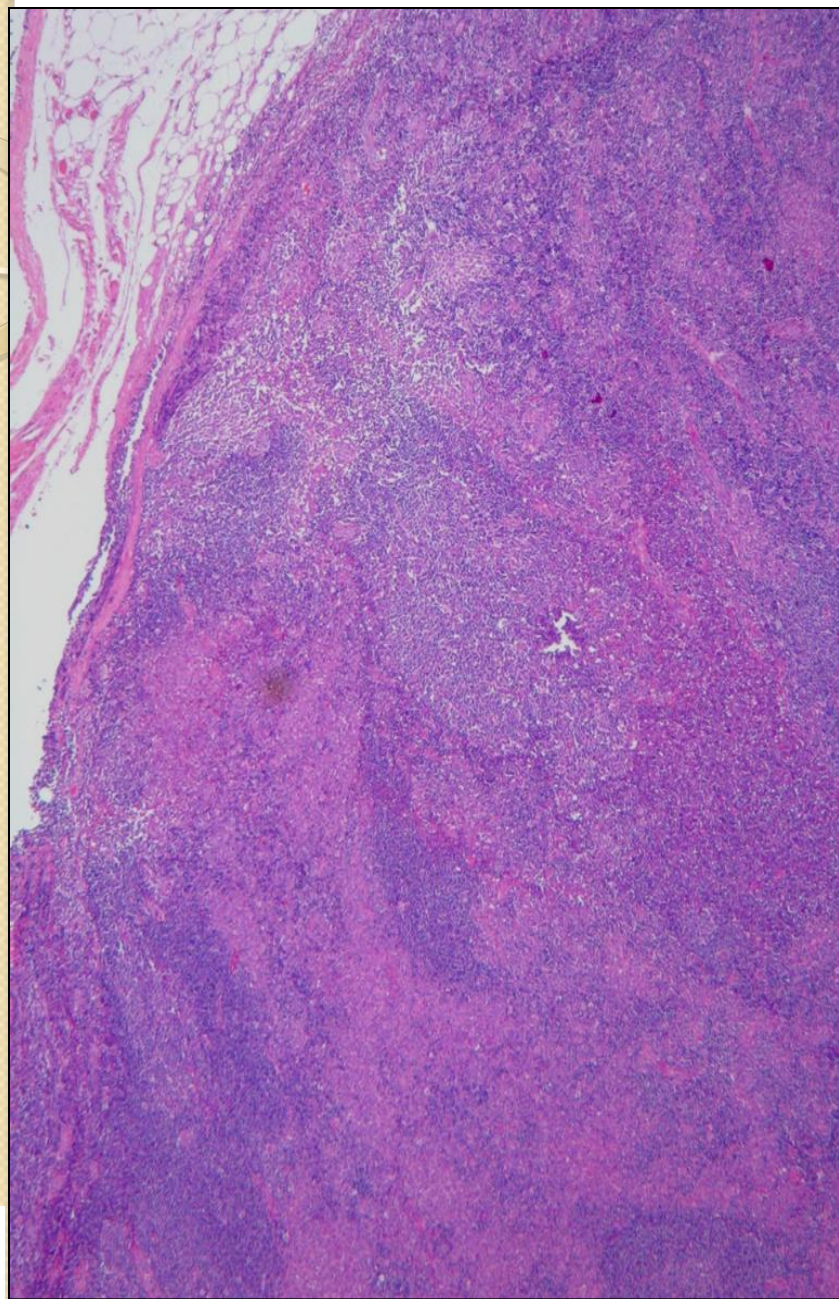

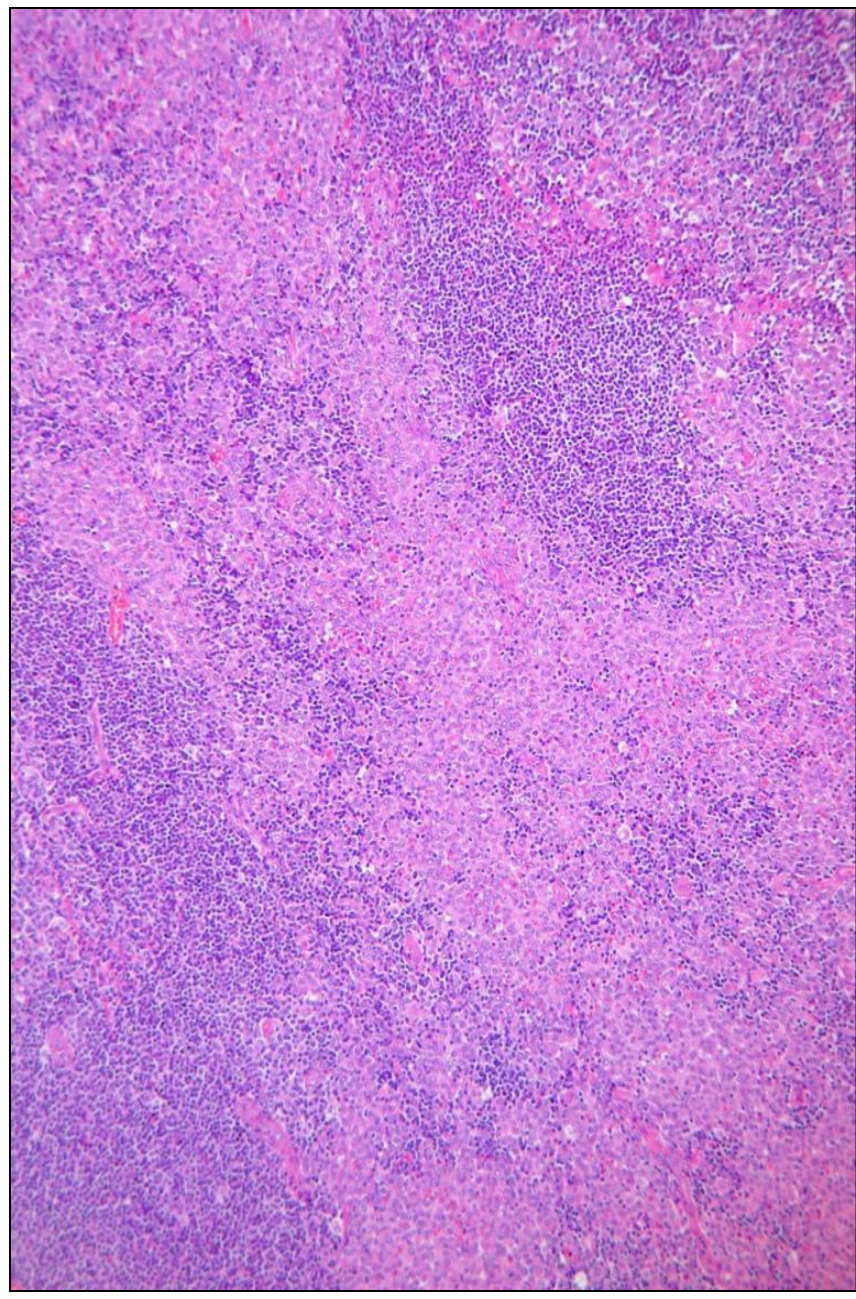

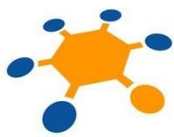

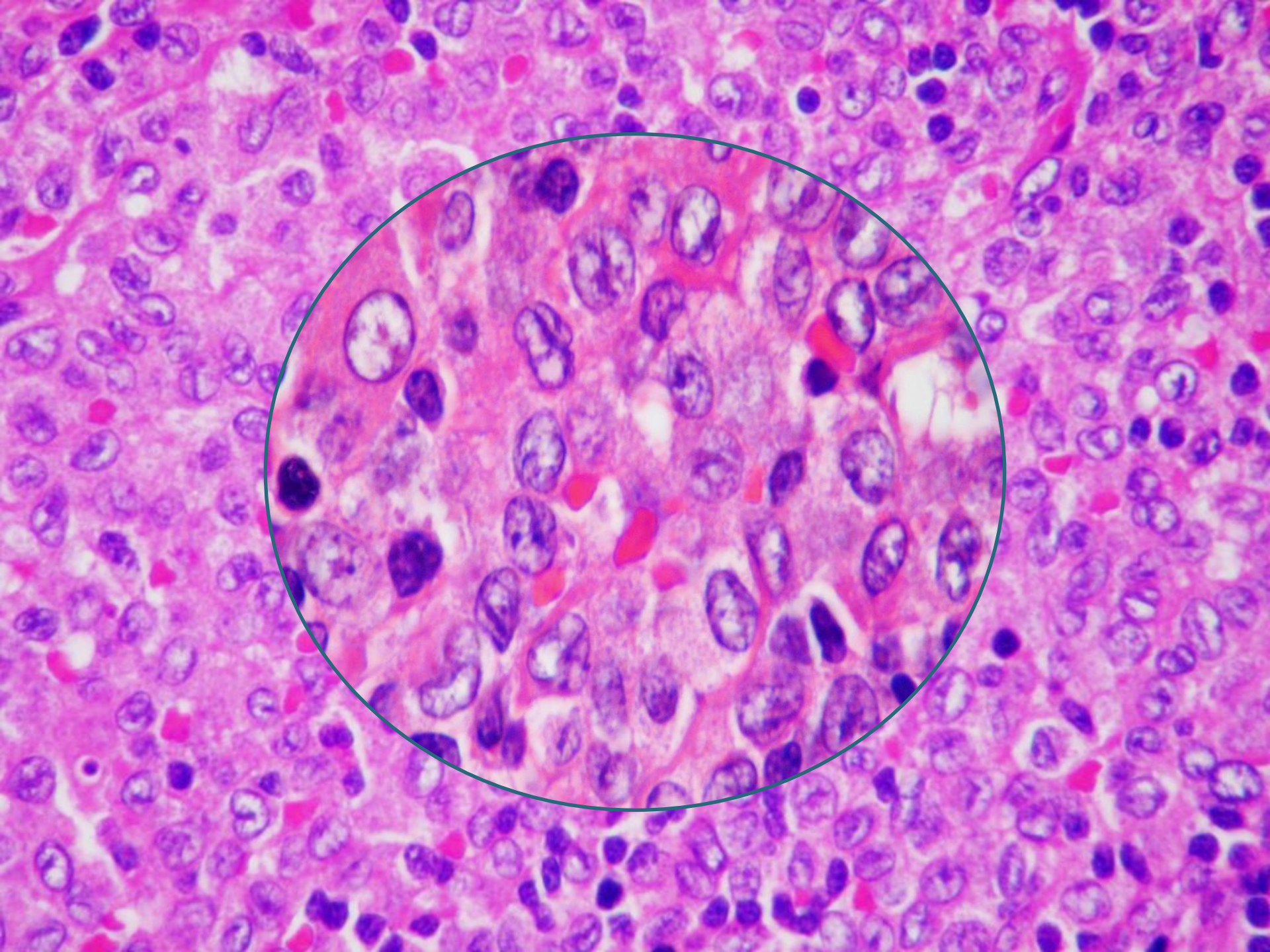

Sociedade Brasileira de Patologia

**Com base nos achados
morfológicos, qual o seu
diagnóstico?**