



Sociedade Brasileira de Patologia



Prof. Dr. Luiz Carlos da Silva
Faculdade de Medicina de Marília
Hospital de Clínicas de Marília

**15/736 – Homem de 65 anos com
dor óssea no quadril. História de
adenocarcinoma gástrico operado
há um ano**



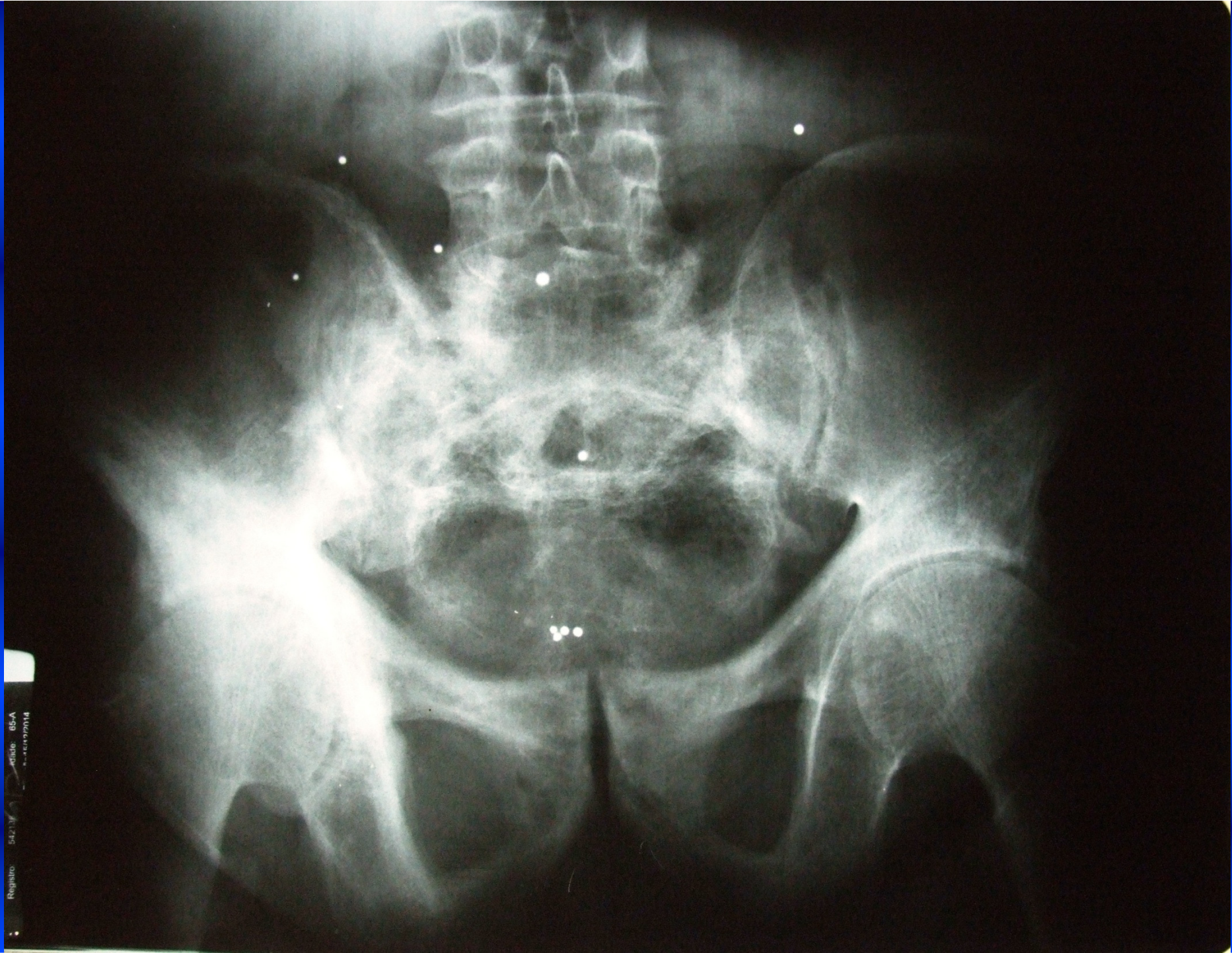

Registrazione: 542737
Data: 05-A
01-11-1971

23269 TEC 01 M/63Y
301-23 ABD S/C
342.5 mm

Philips, Brilliance 6 23
7 Nov, 2012 8:39:54.94 30
120 kV 3
SC 396.0 mm
SW 7.00 mm
Z 1.44

R

10 cm

A

F

P

C 35
W 280

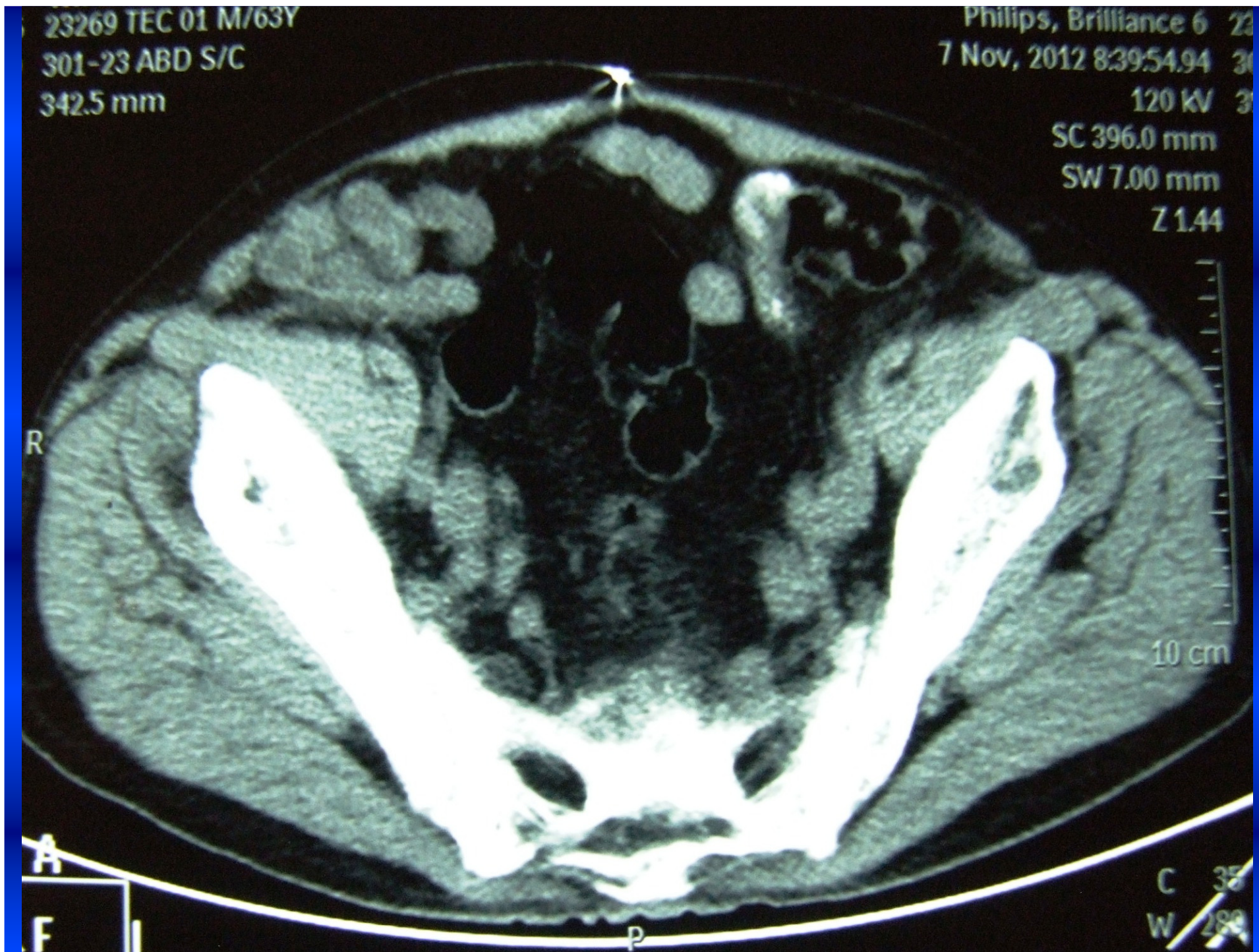

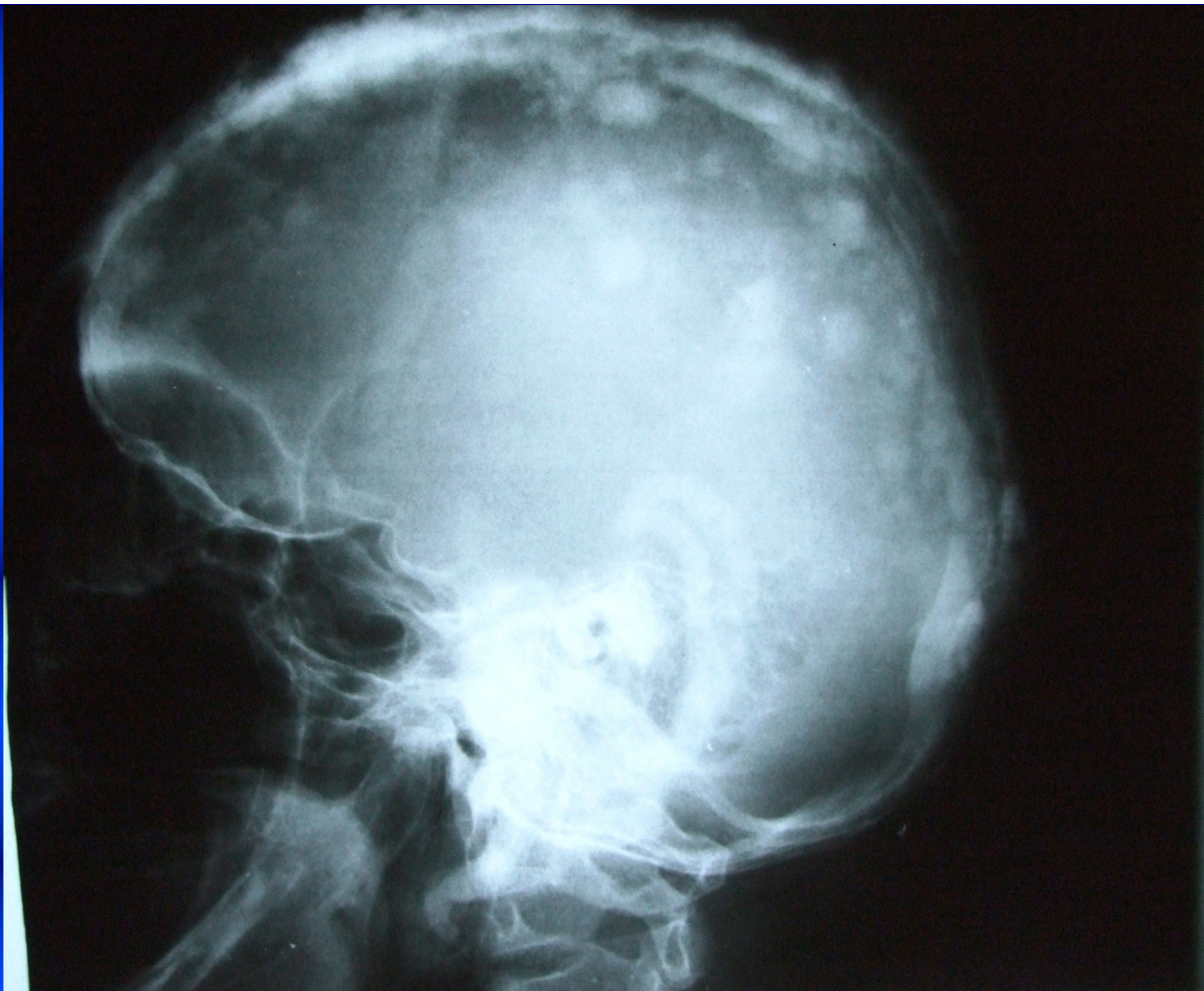

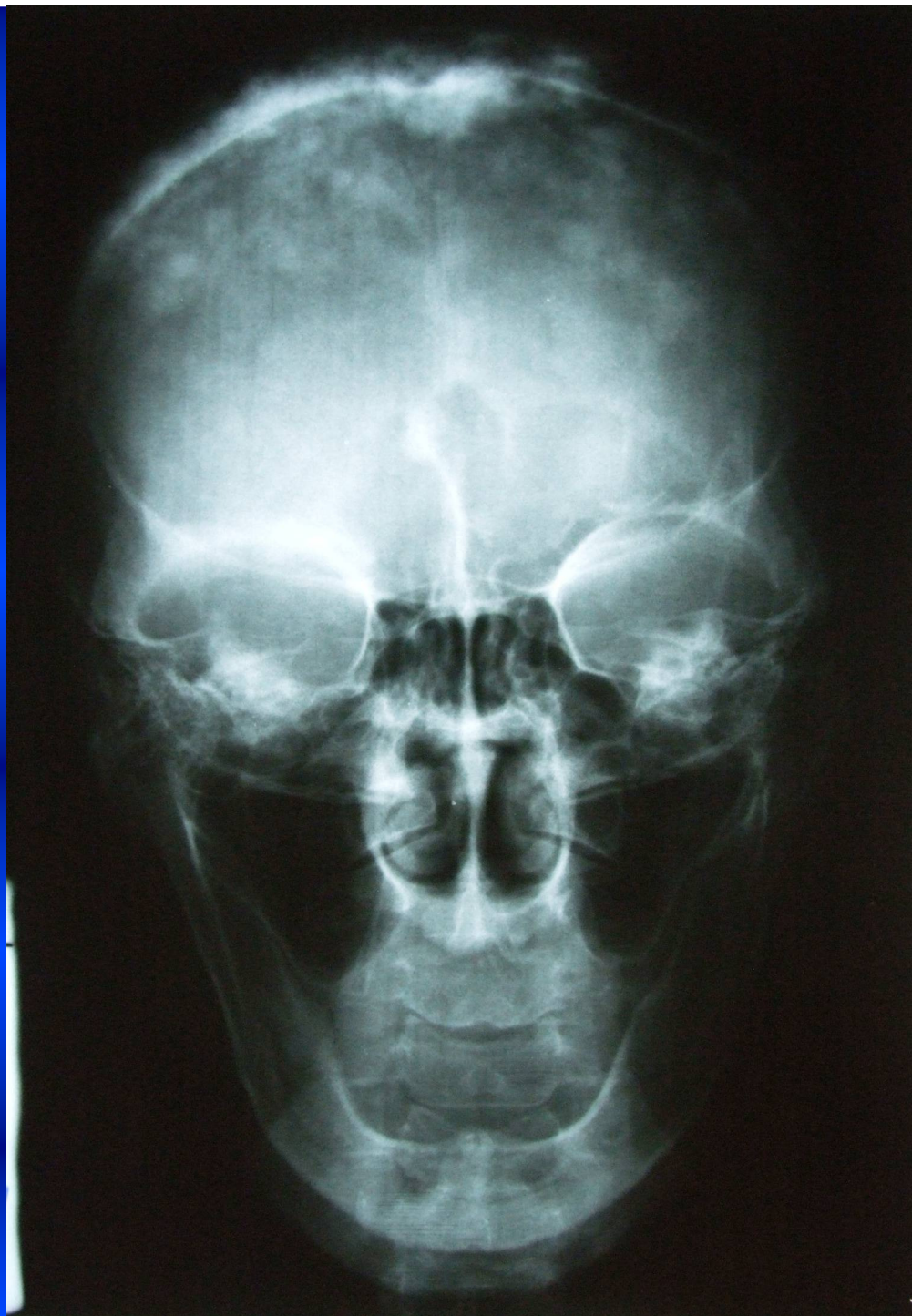

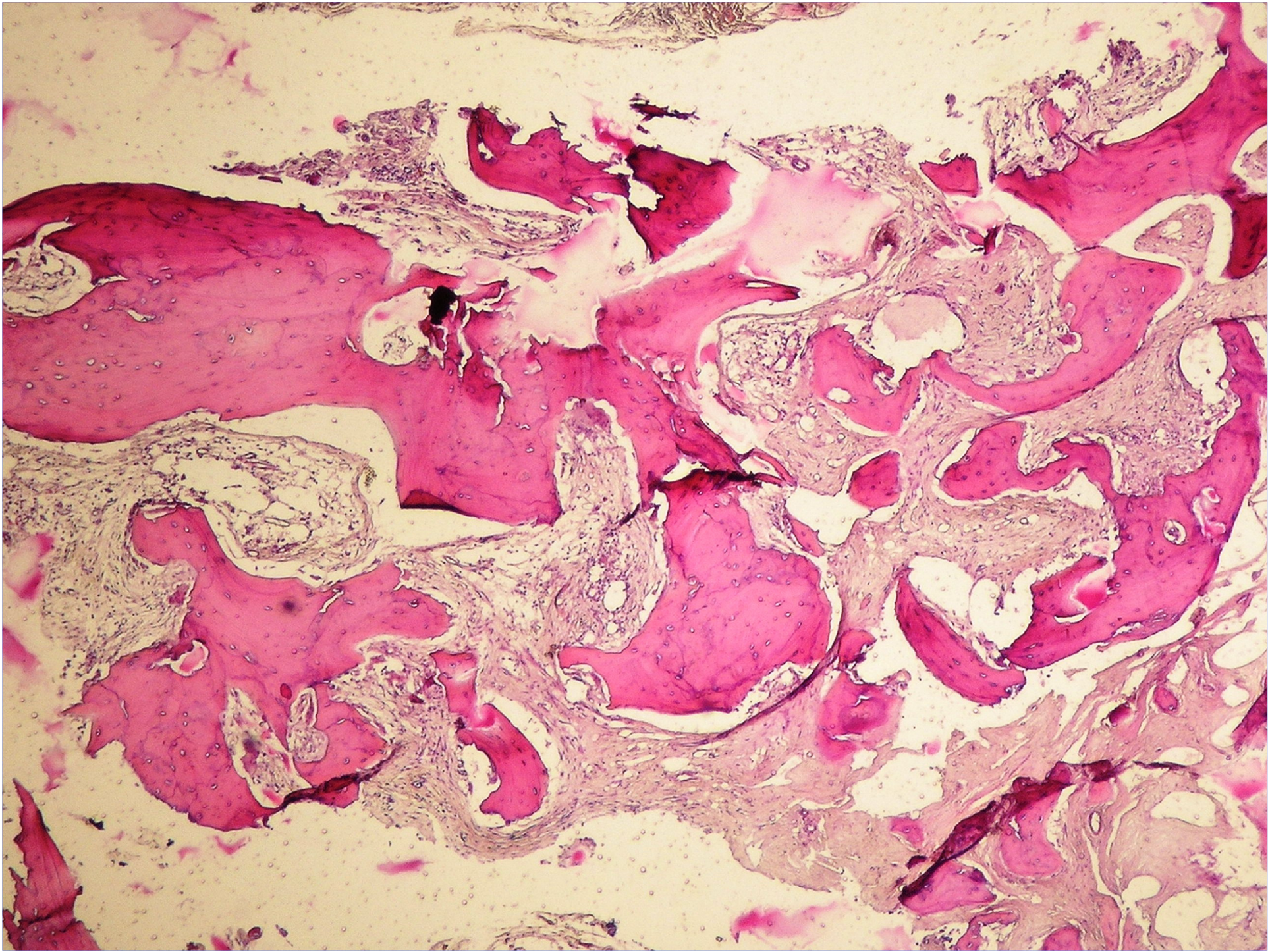

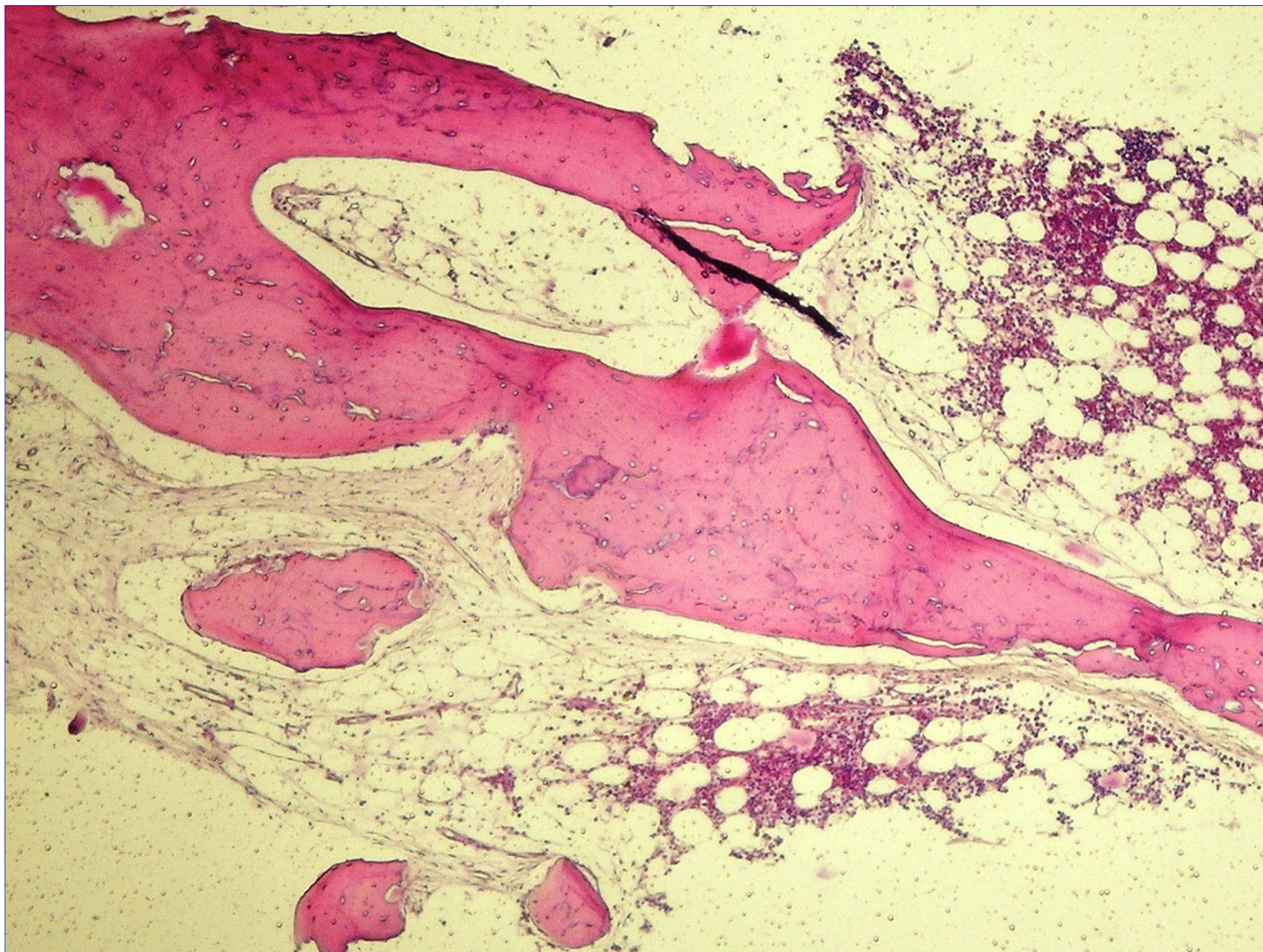

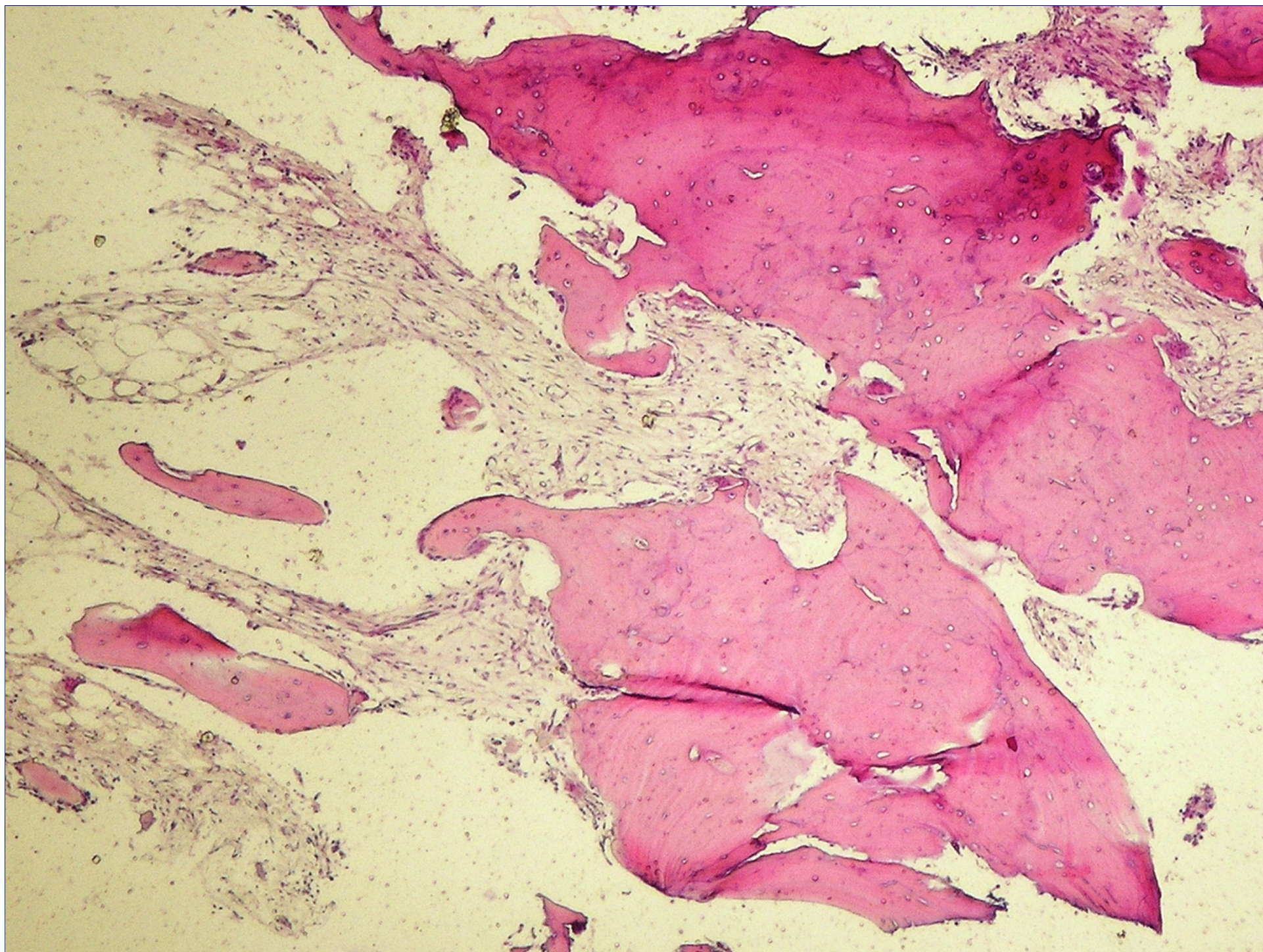

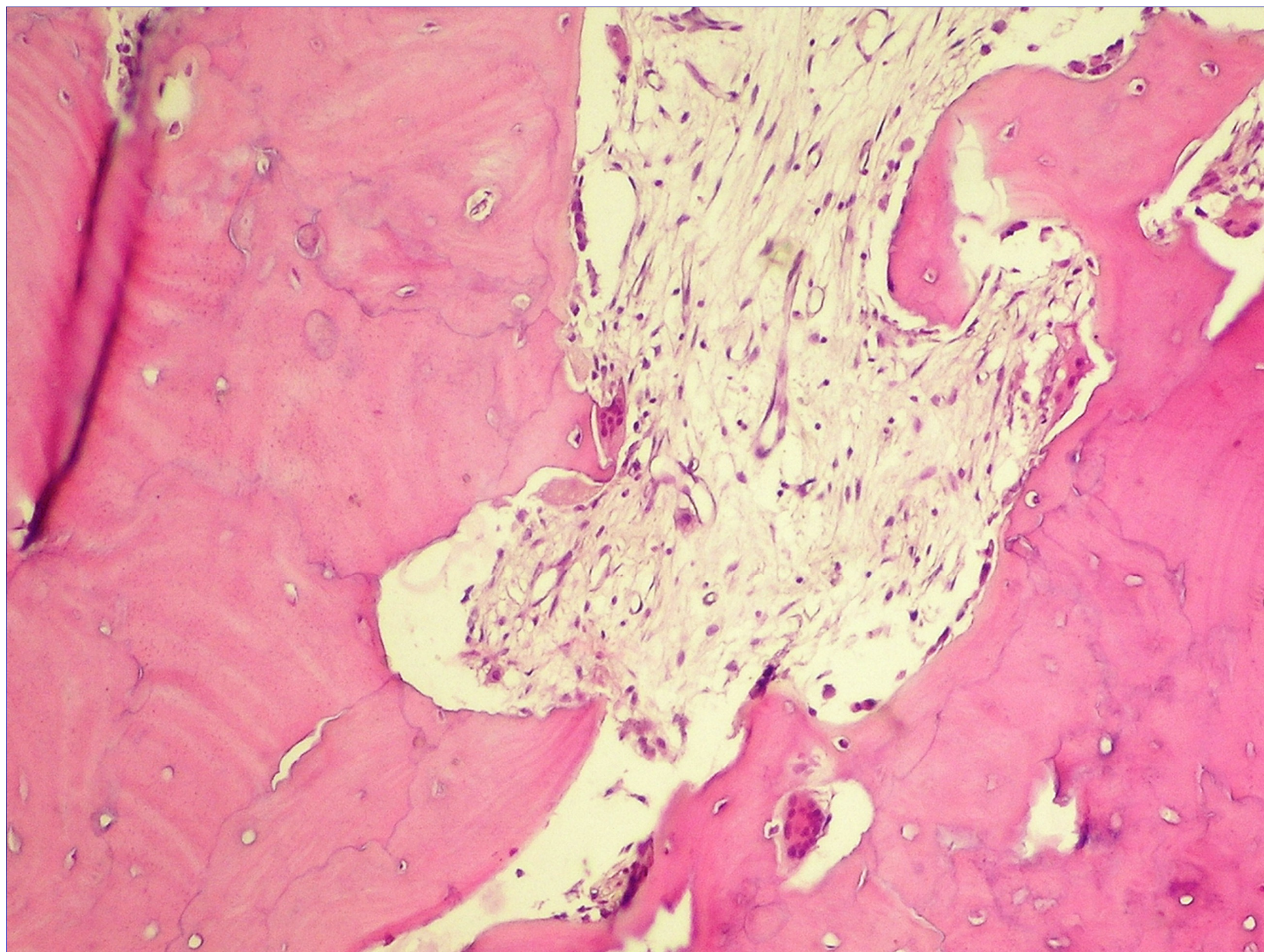

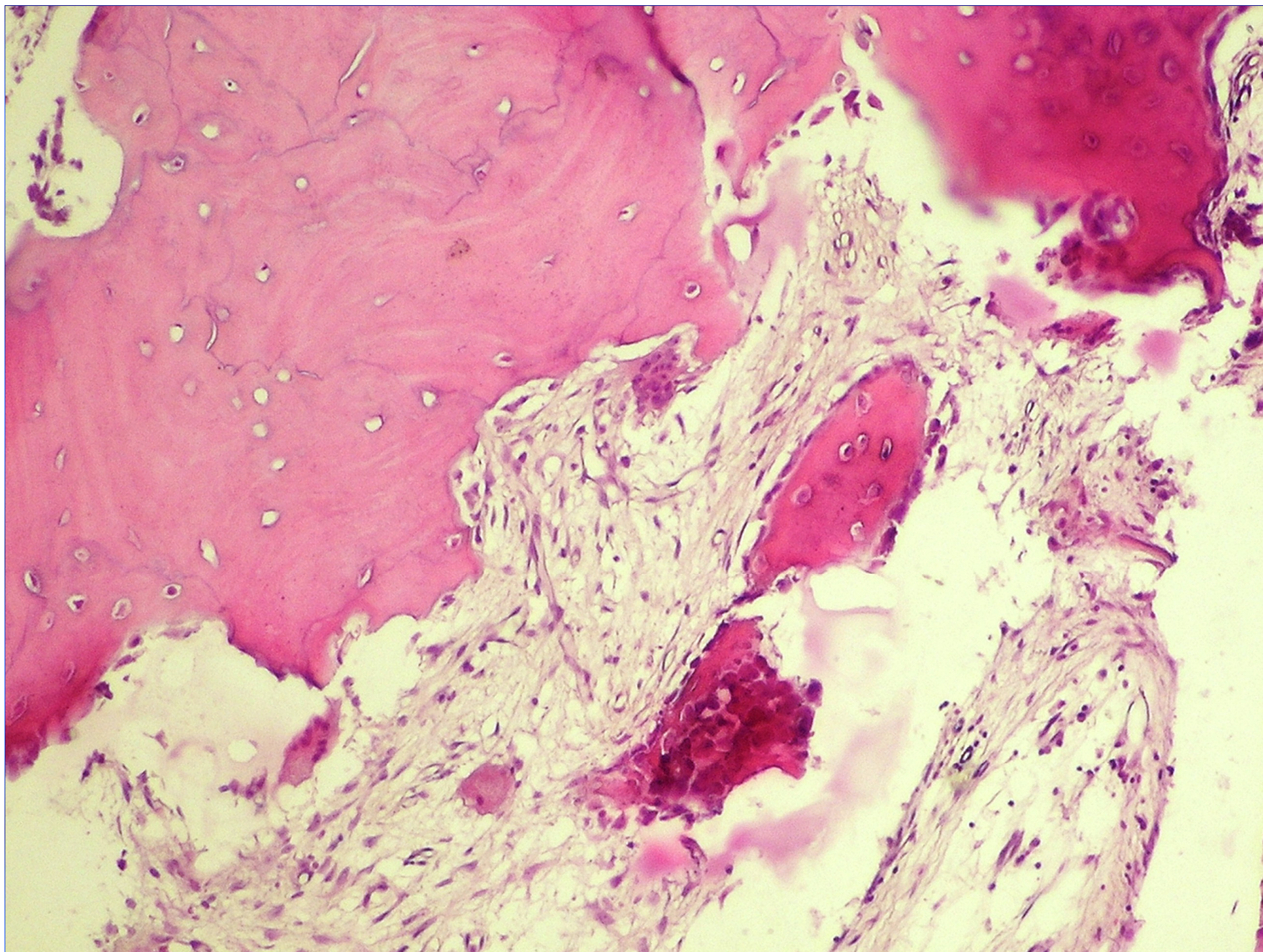

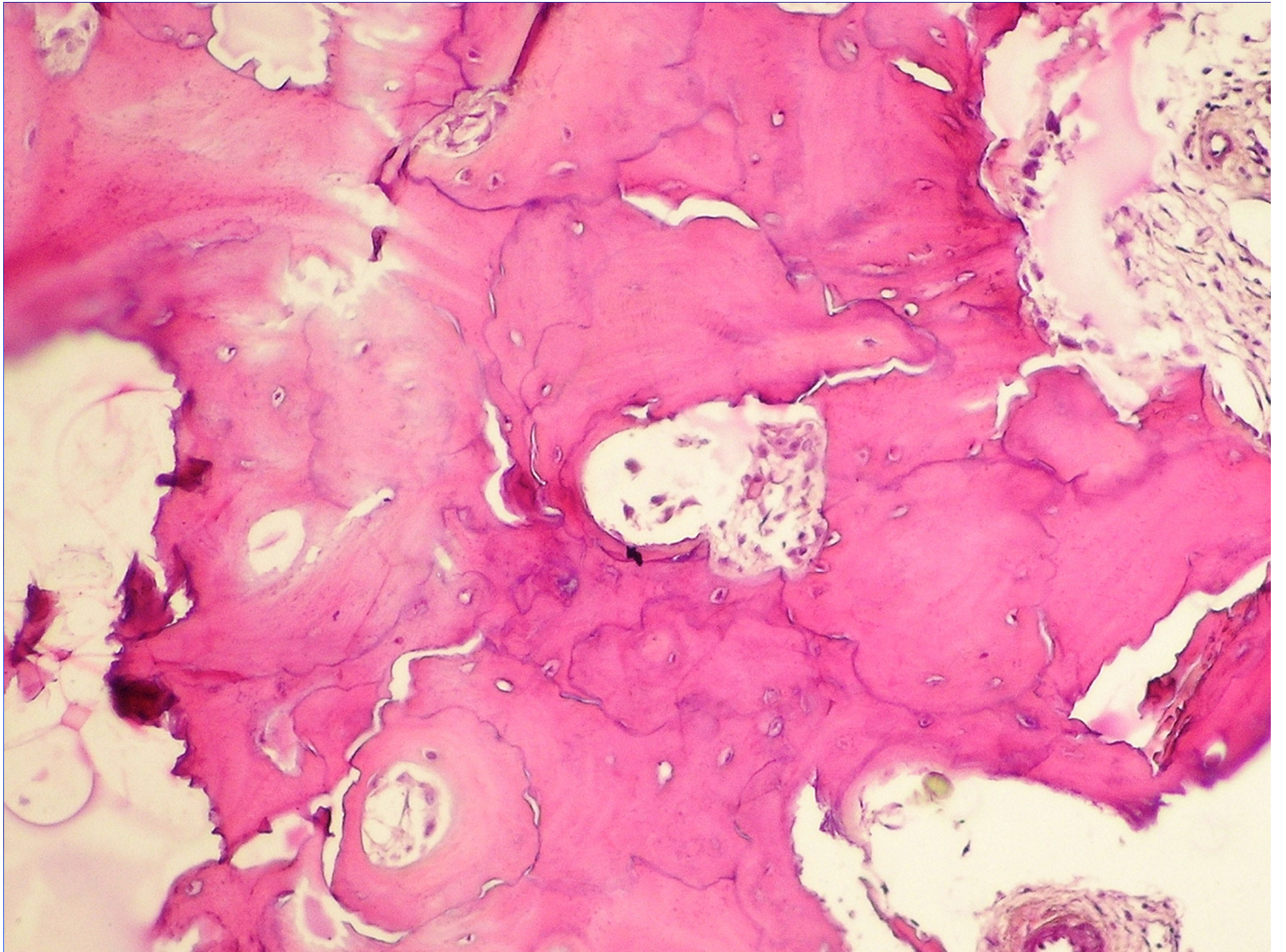

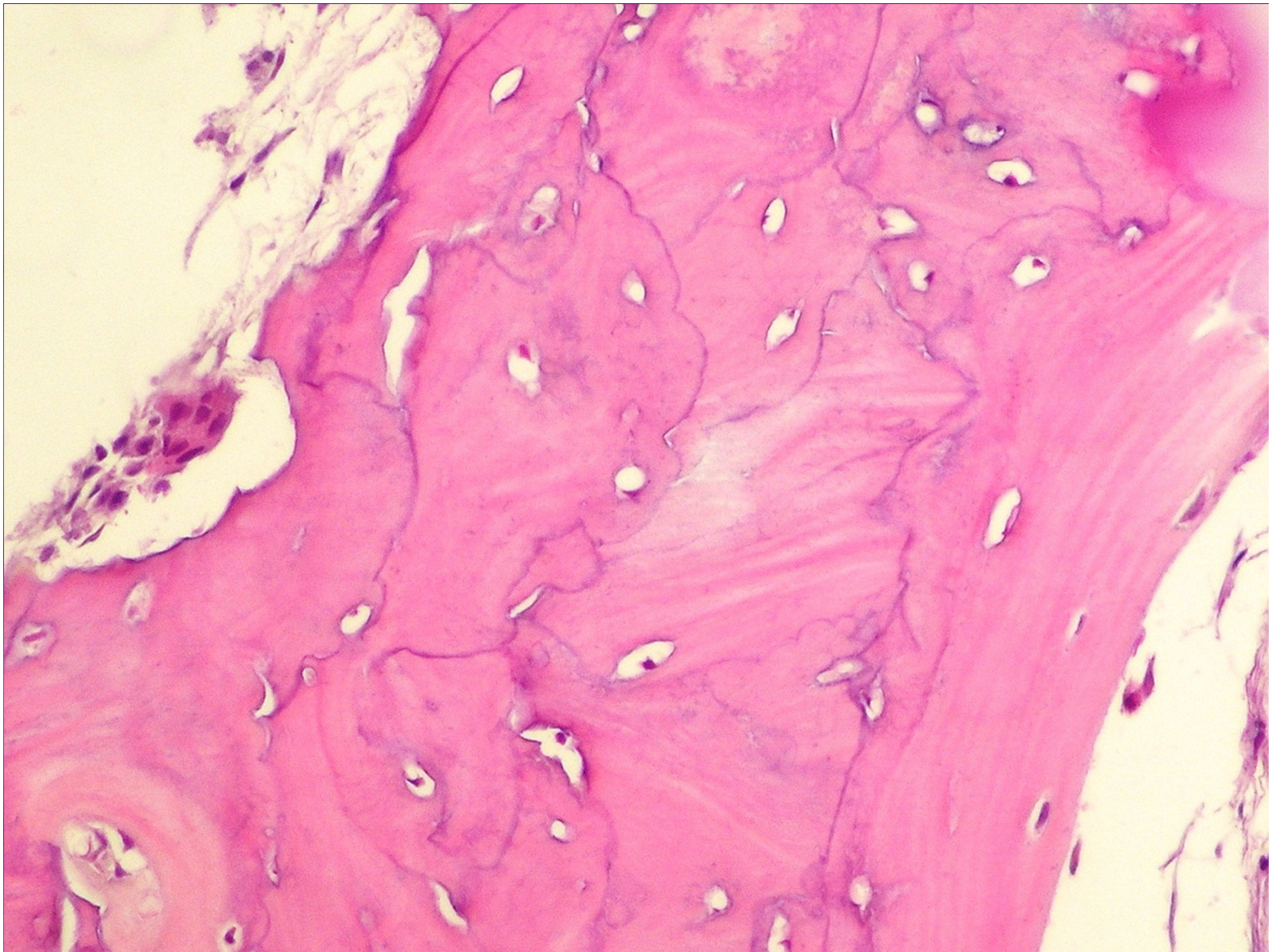

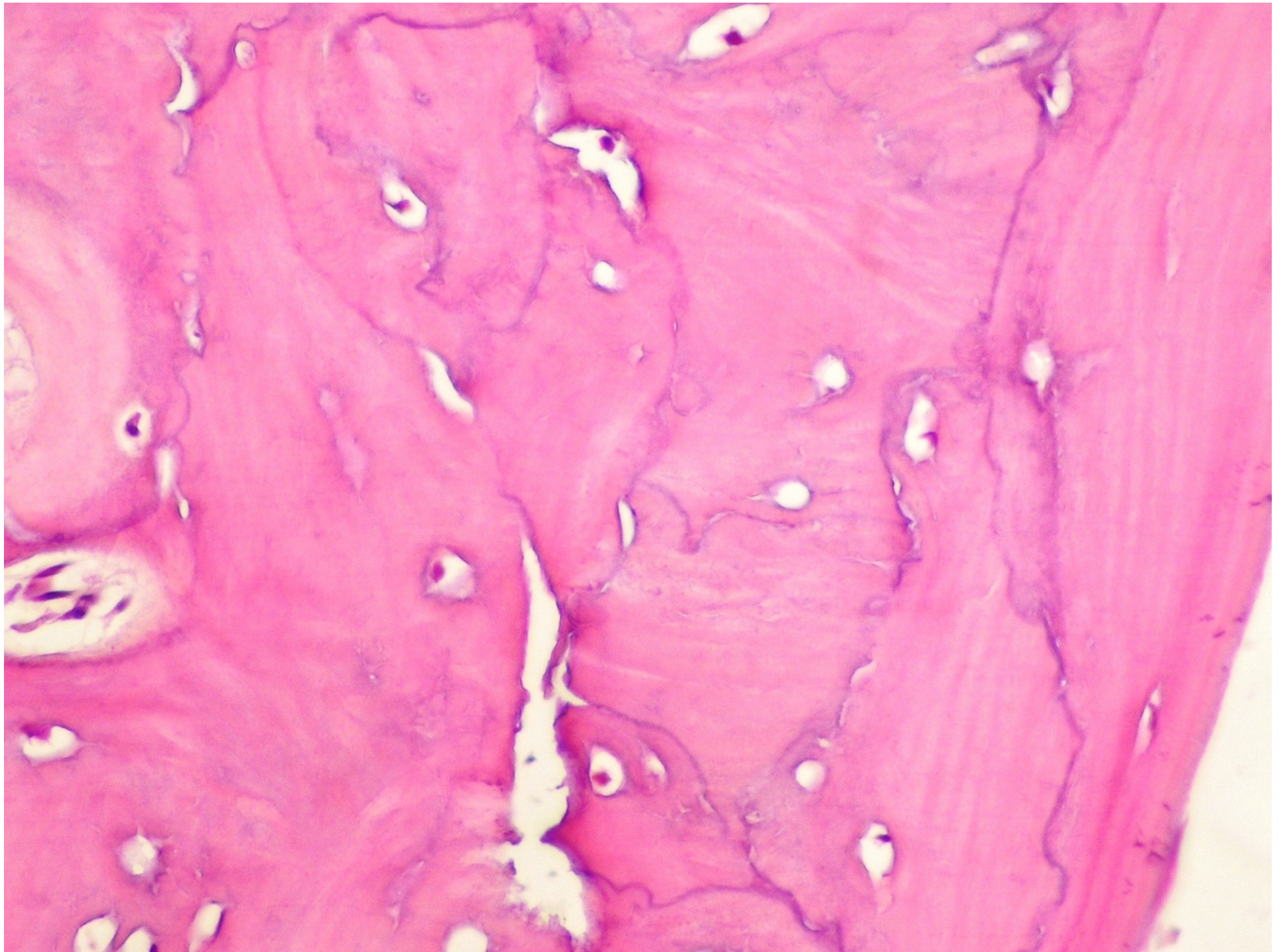

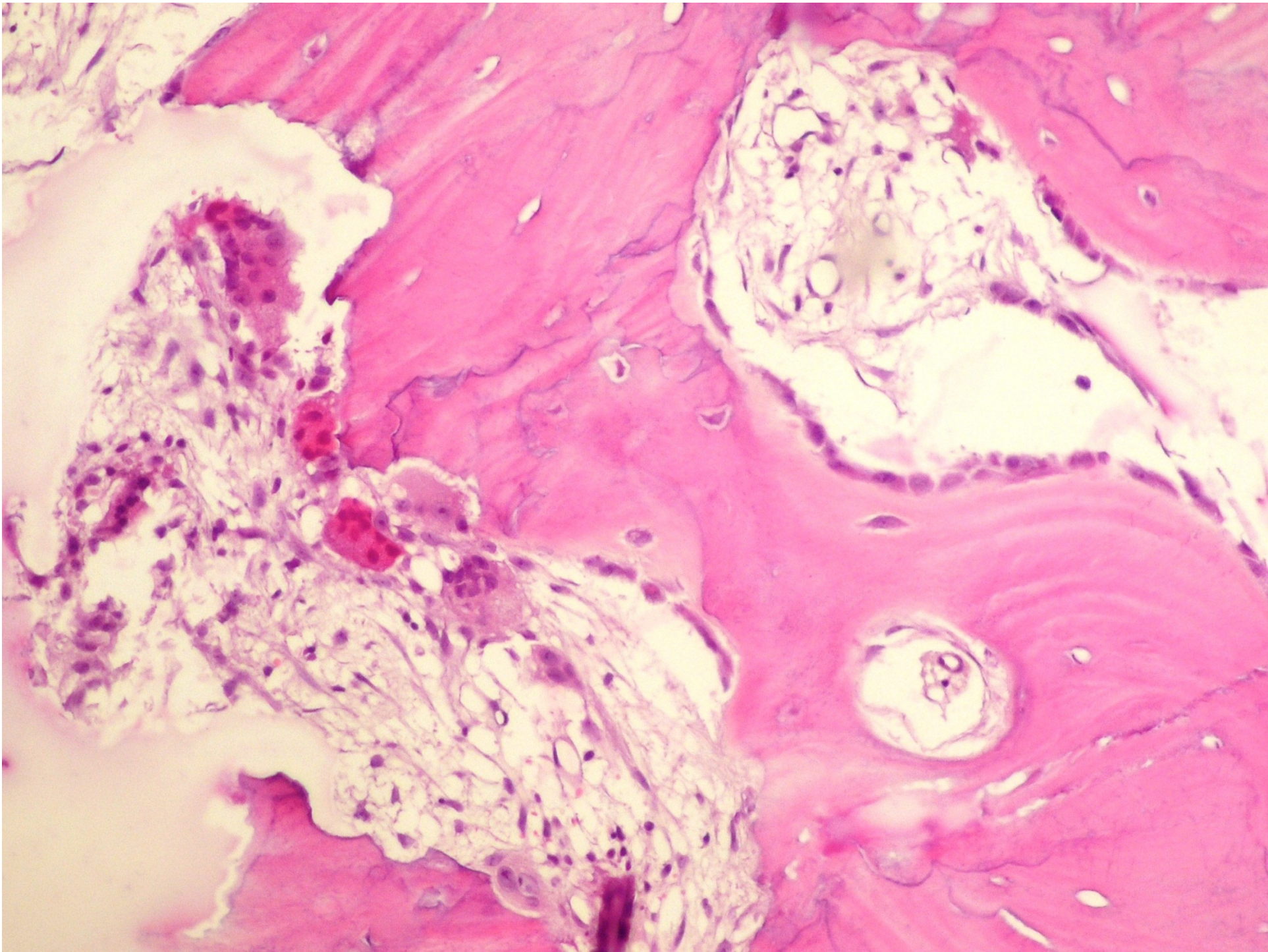

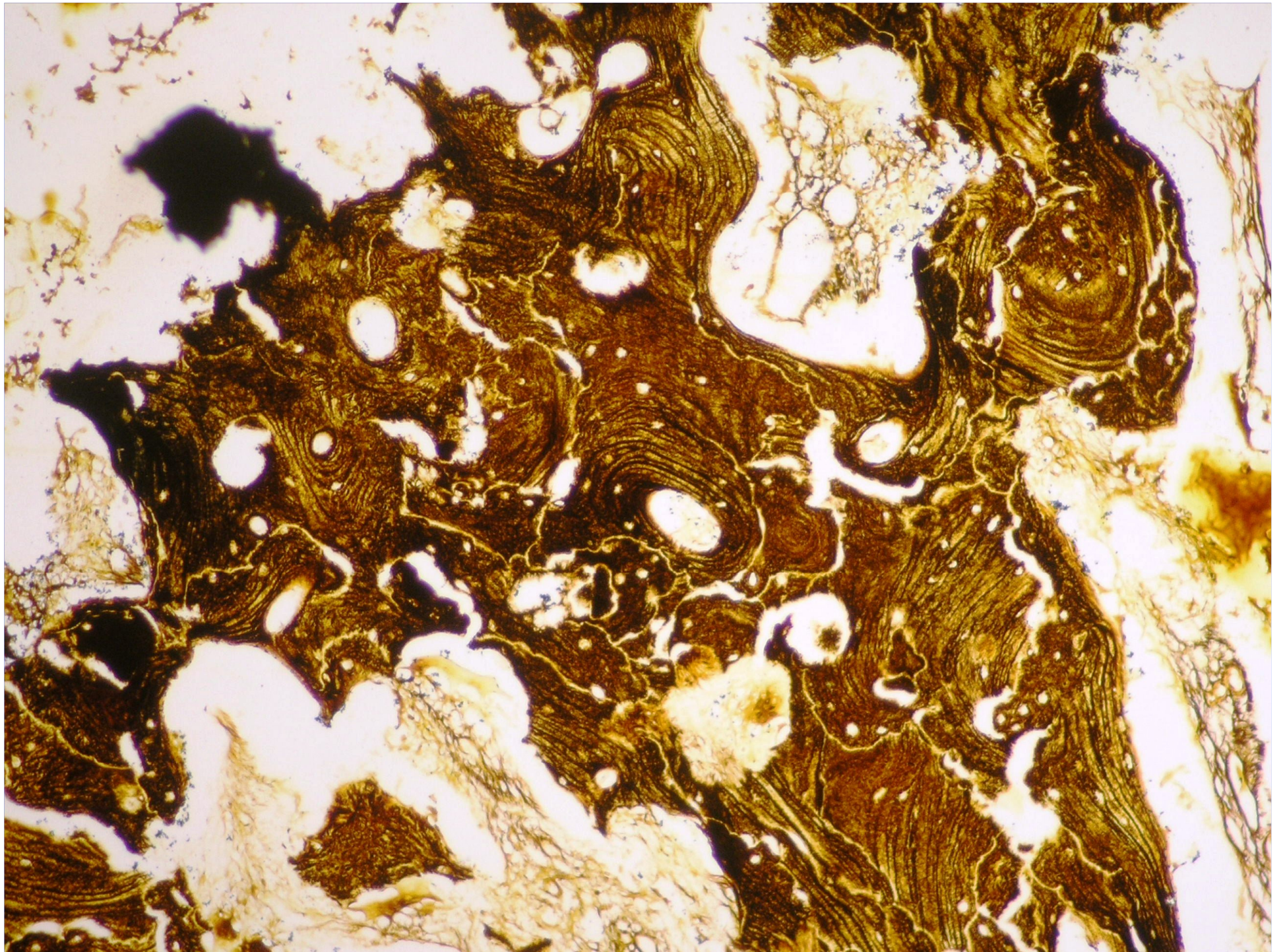

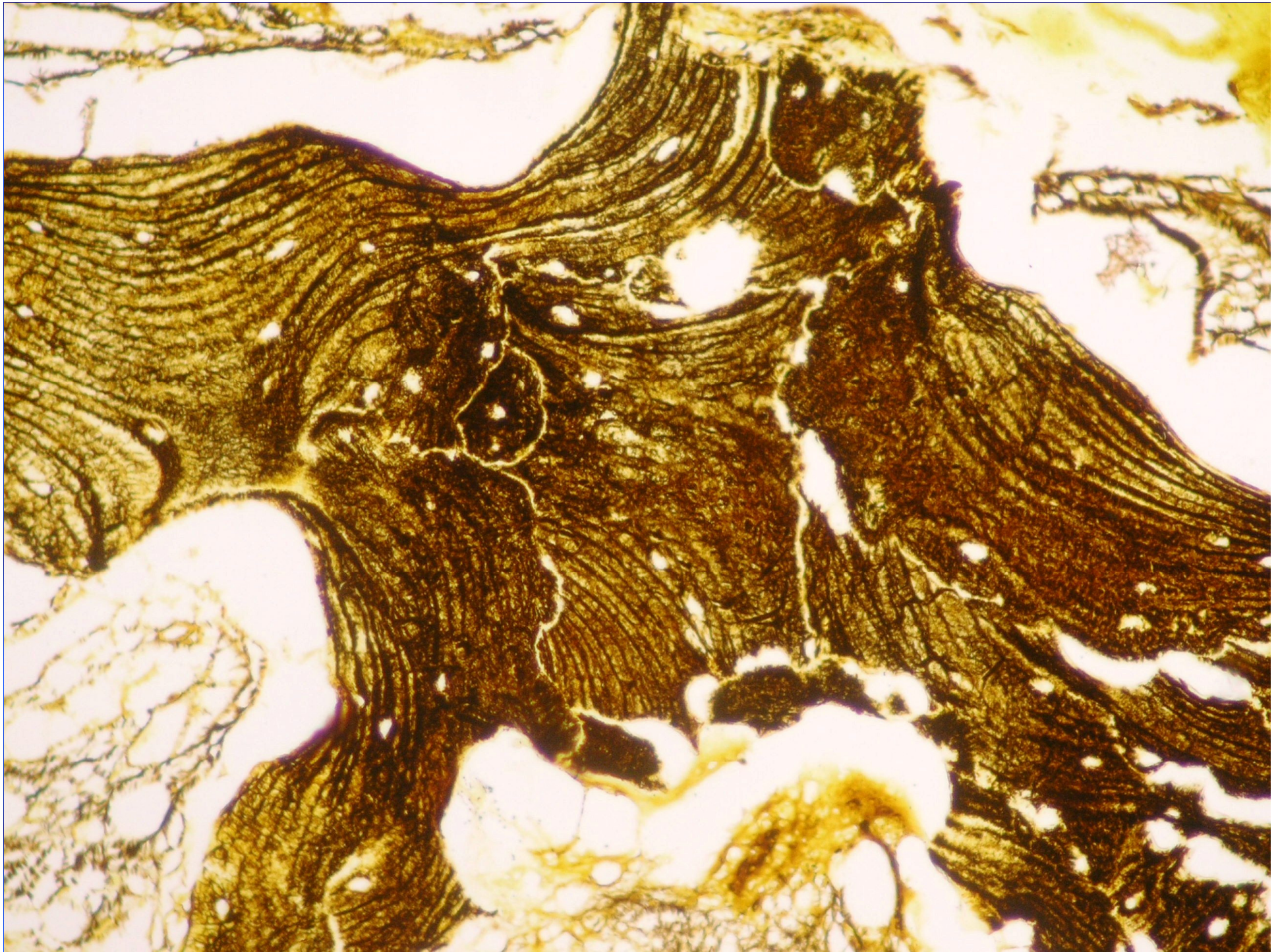

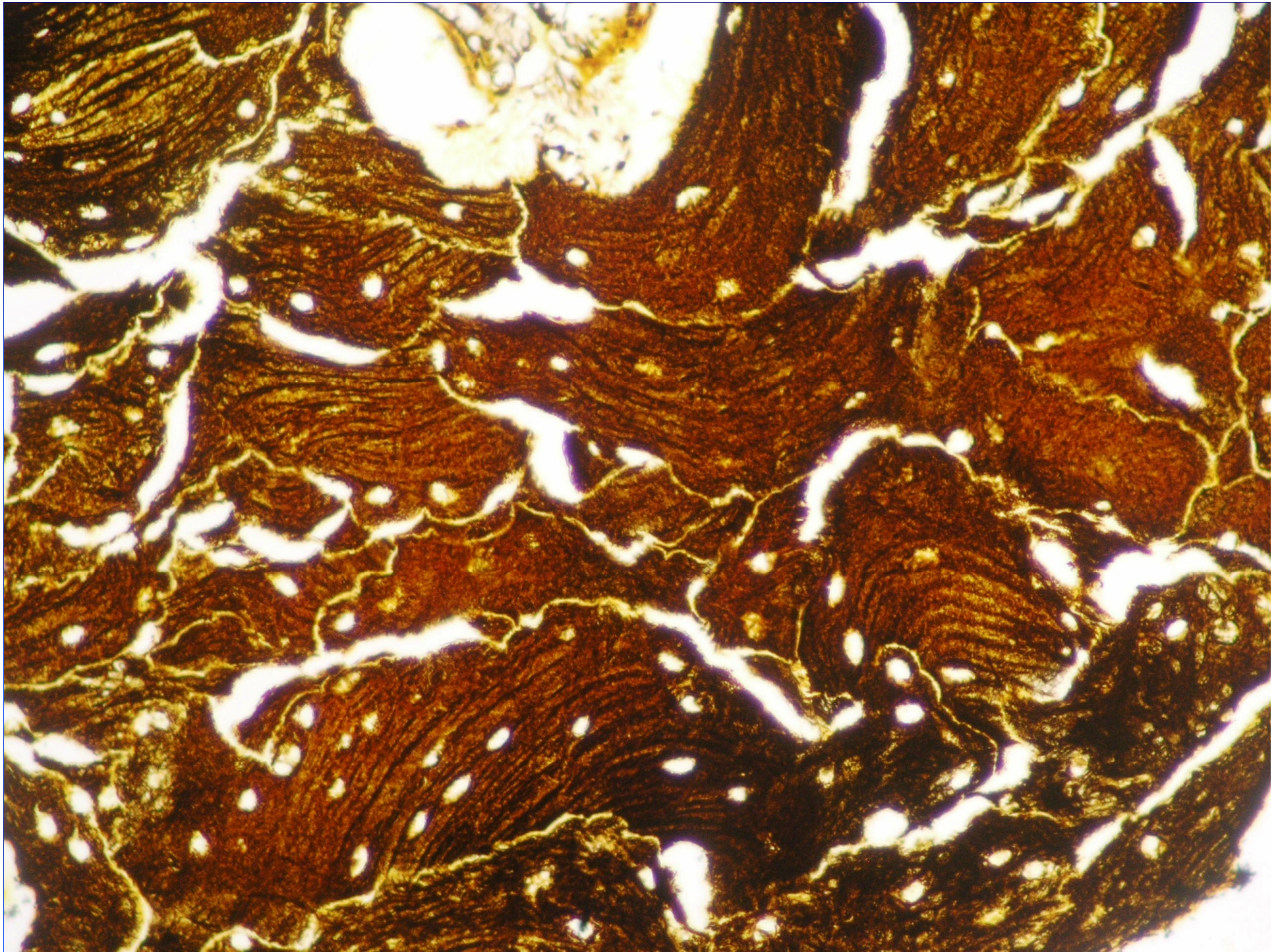

Sociedade Brasileira de Patologia

Qual o seu diagnóstico?

