



Sociedade Brasileira de Patologia

Lilian Elizabeth Giménez González
Departamento de Anatomia Patológica



A.C. Camargo
Cancer Center

Zerone



Feminino, 42 anos

Ressecção de tumoração maxilar

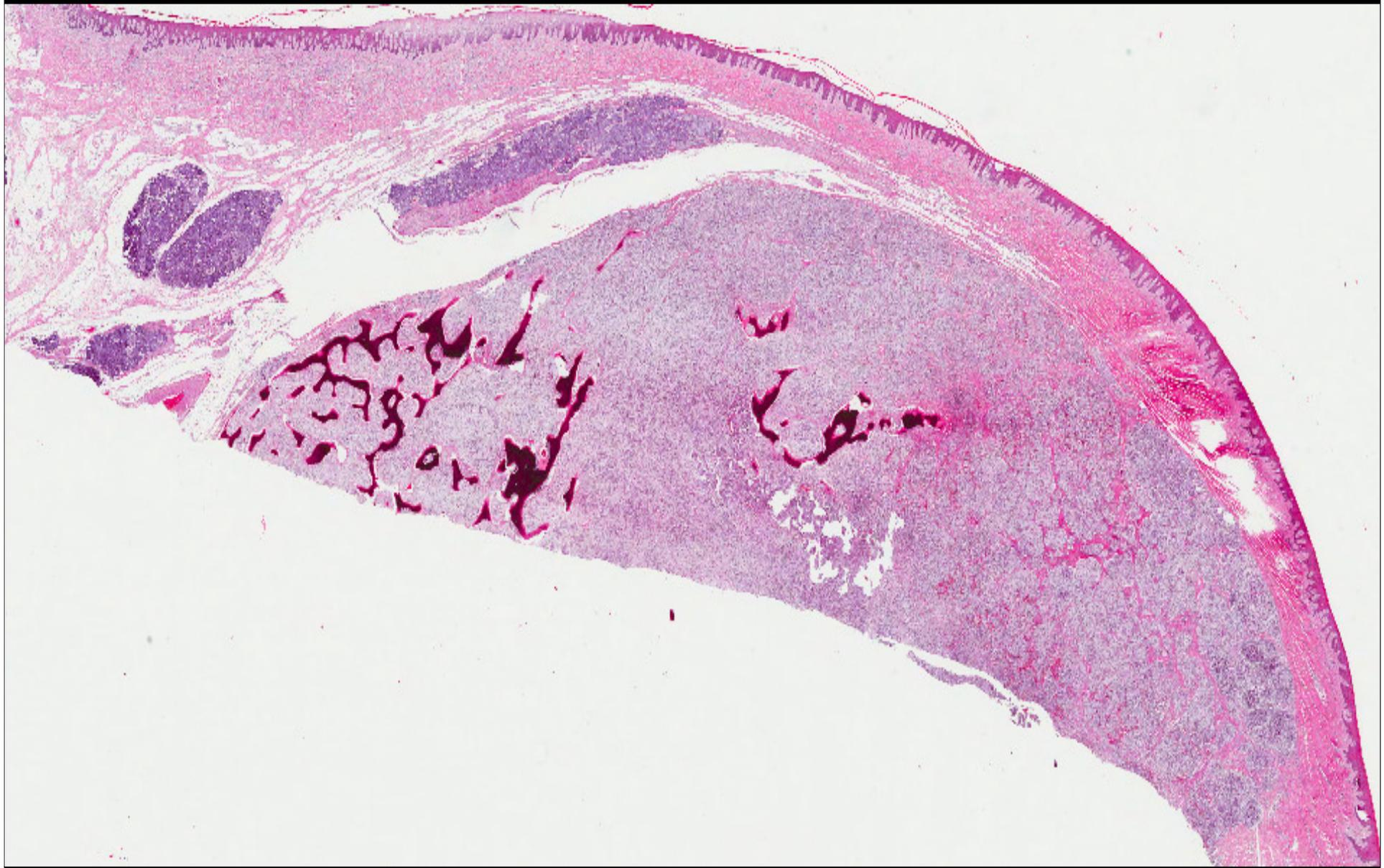

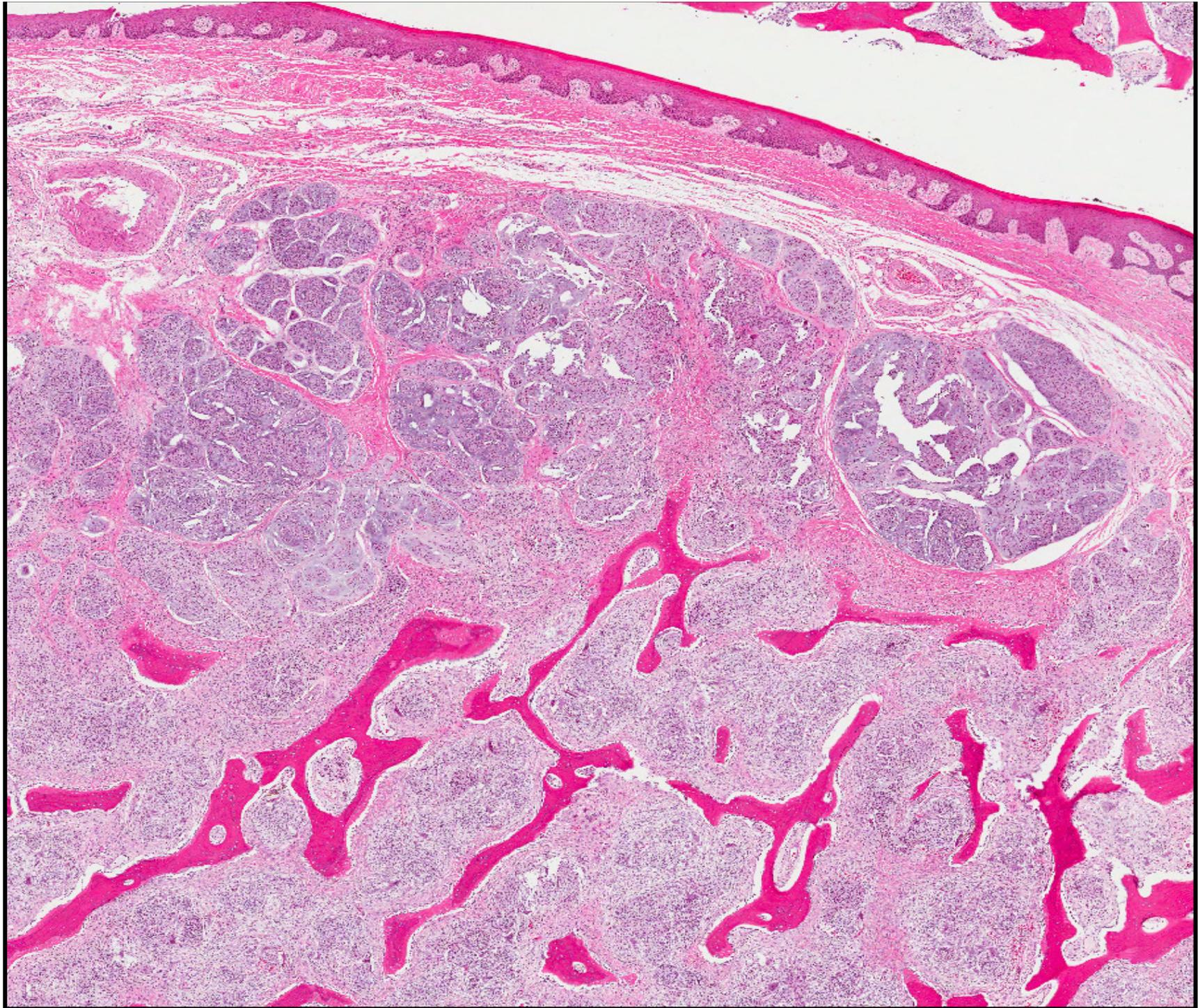

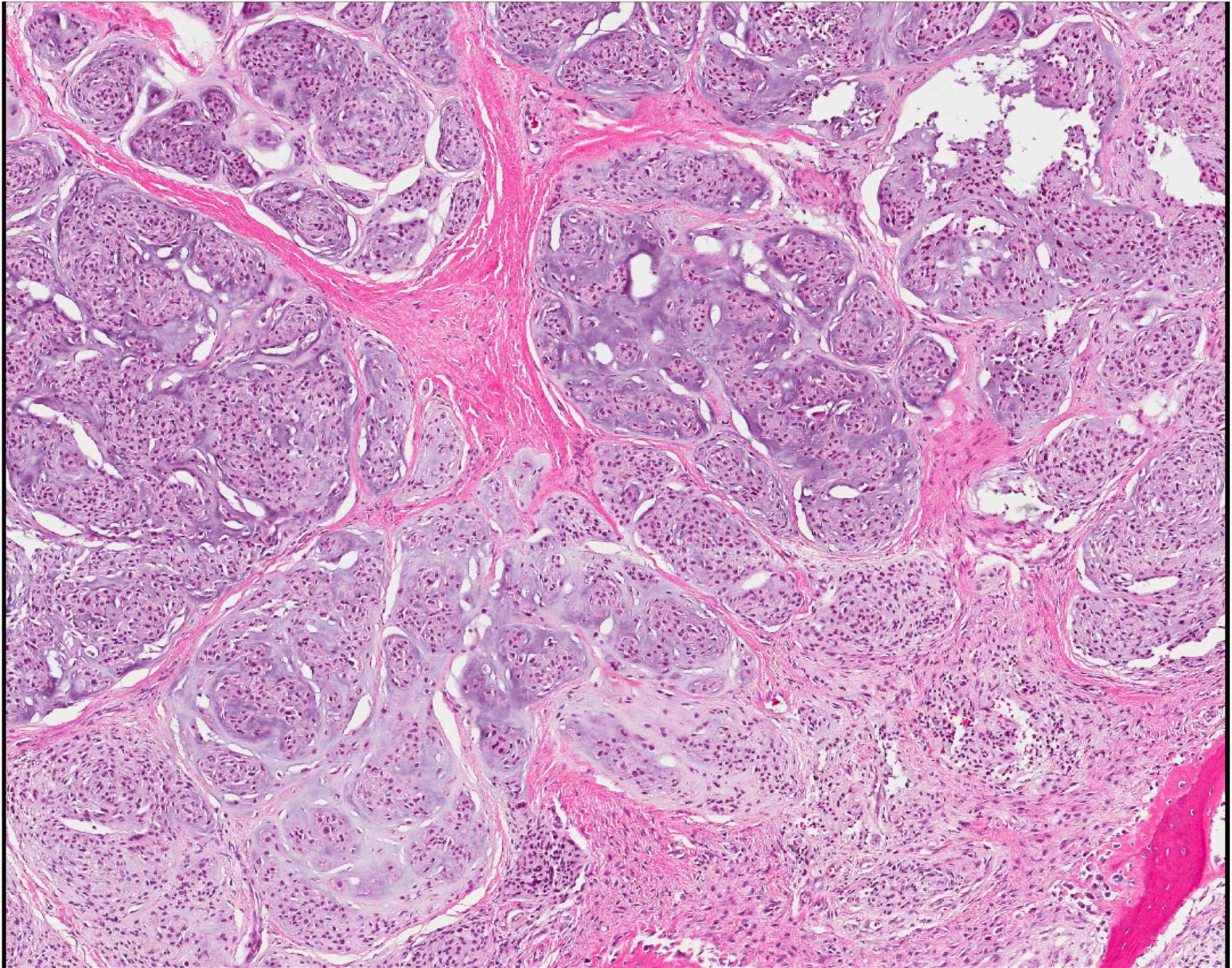

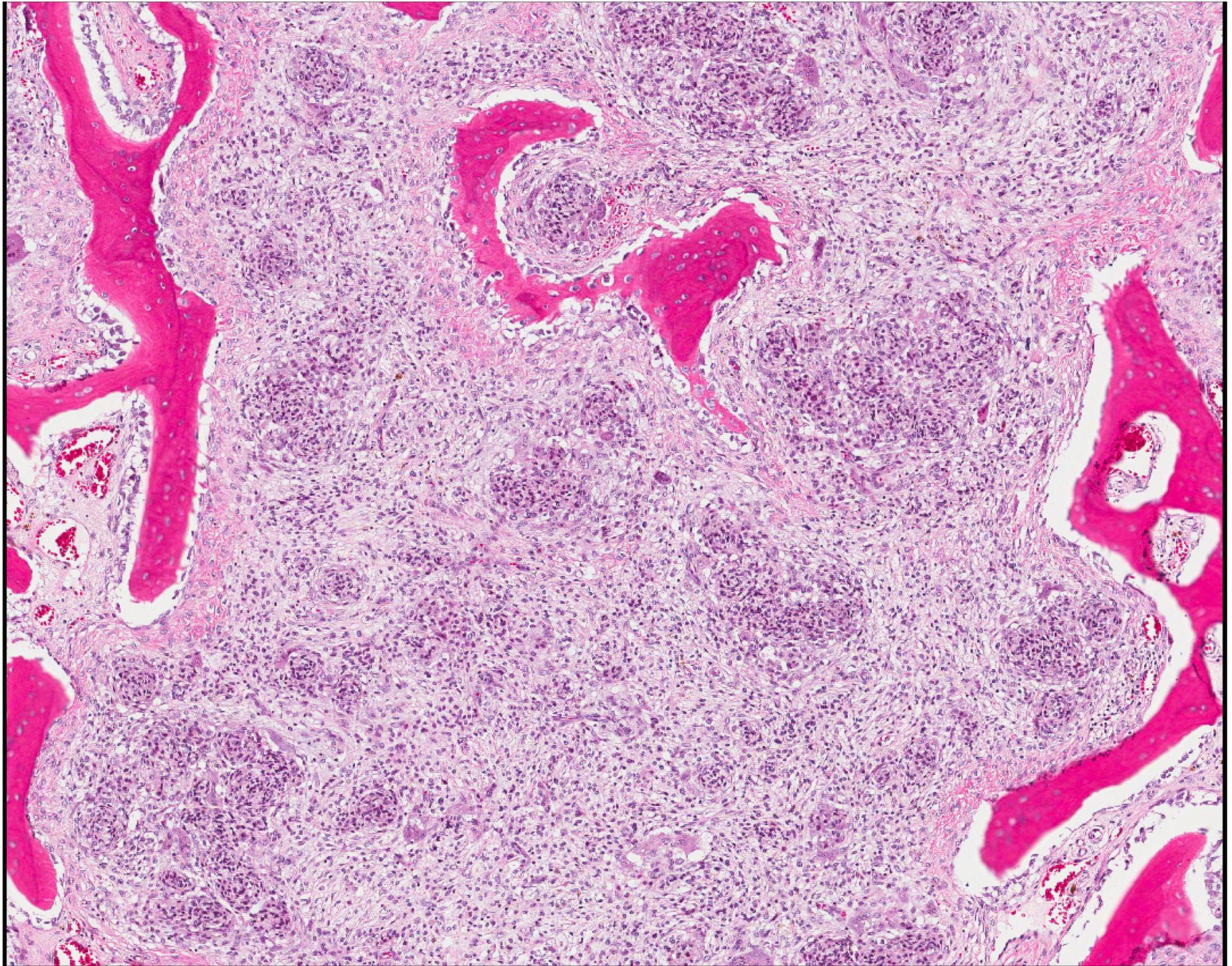

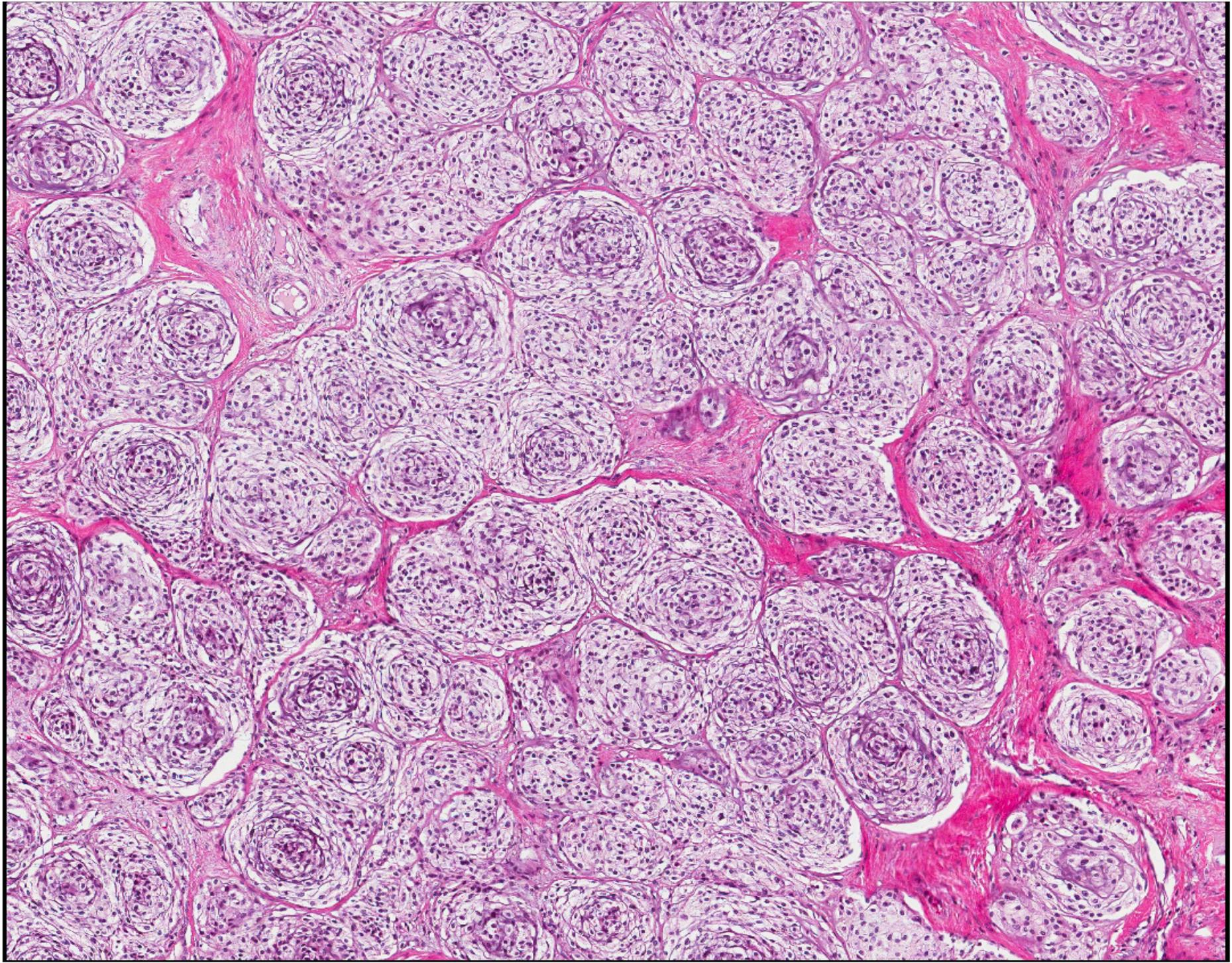

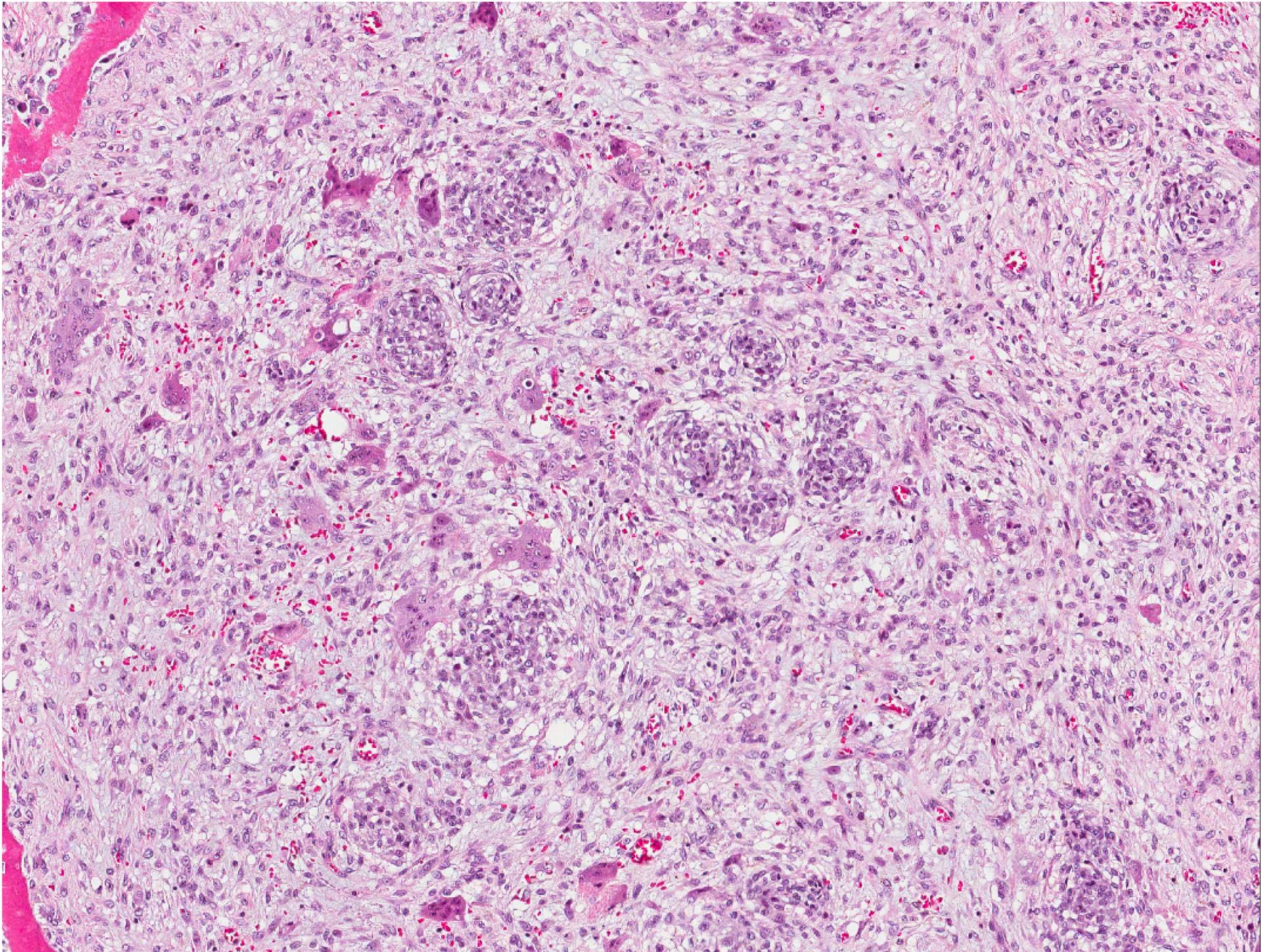

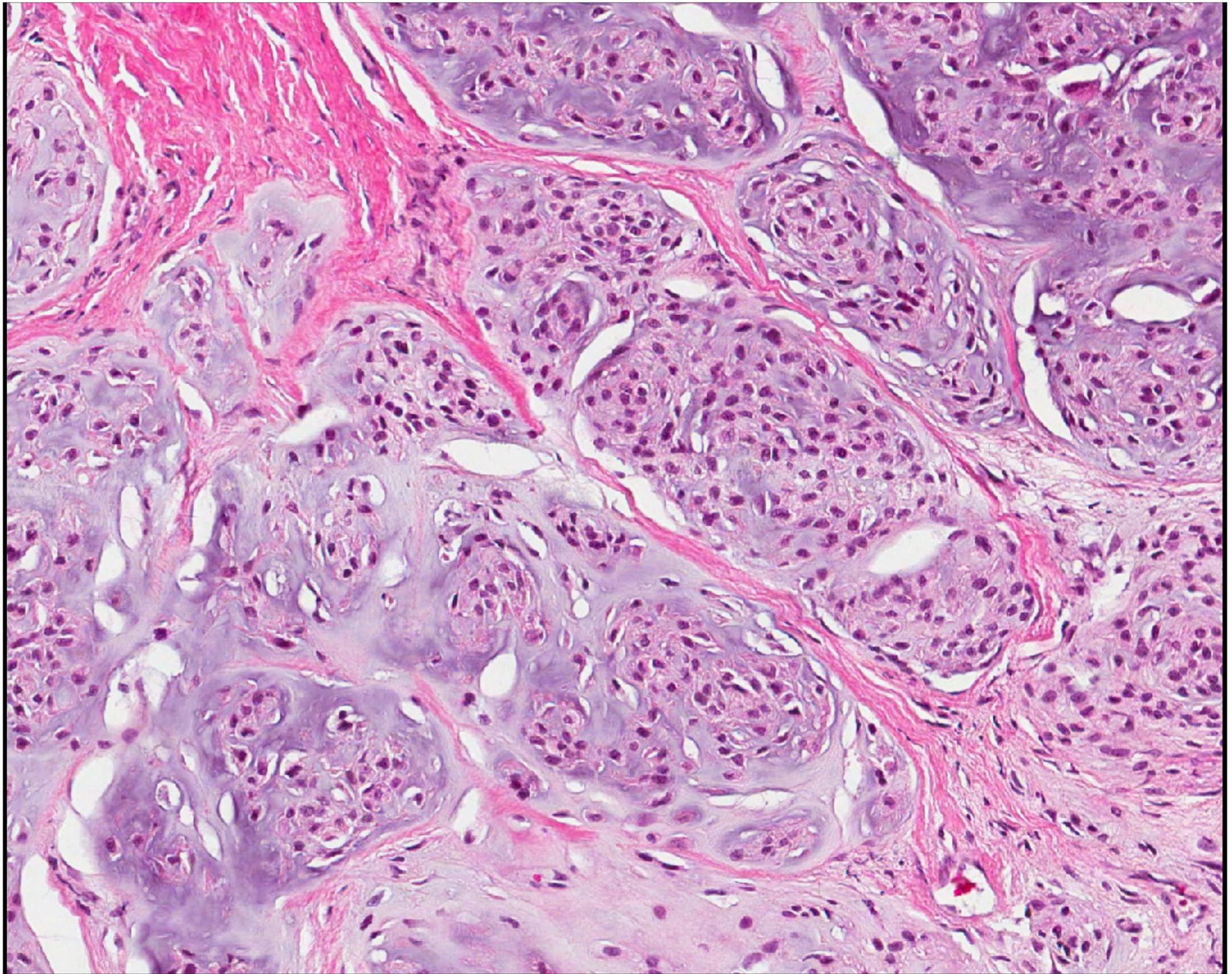

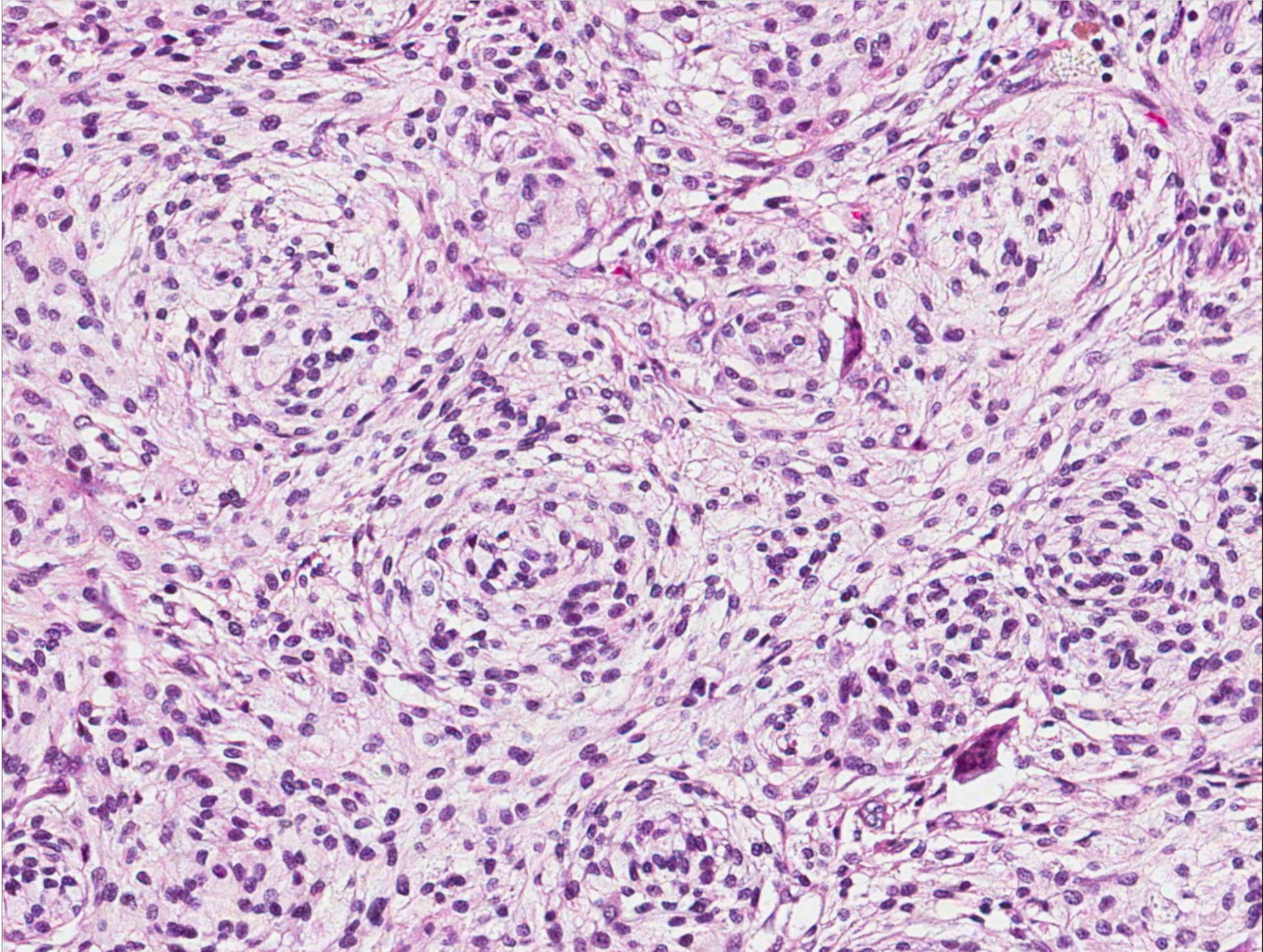



Qual o seu diagnóstico?