

CASO DO MÊS

SOCIEDADE BRASILEIRA DE PATOLOGIA

Residente: Melissa L. Fugimori

Docente: Dr Julio Defaveri

- ♀, 26 a, branca, solteira, ex-tabagista (parou há 3 anos)
- QC: Pneumonia de repetição: 4 episódios nos últimos 3 anos;
- RX: Imagem para-hilar D
- TC: Atelectasia segmento VI do LID

- Broncoscopia: lesão vegetante ocluindo completamente o óstio do segmento 6 (LID)
- Biópsia brônquica (B 2084/09):



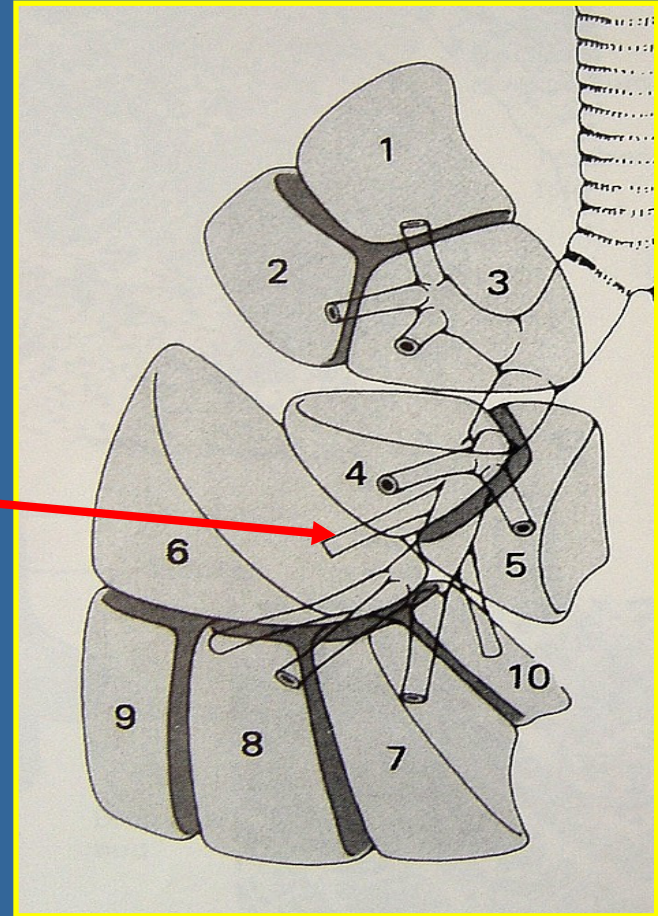

MICROSCOPIA

B 2084 / 09

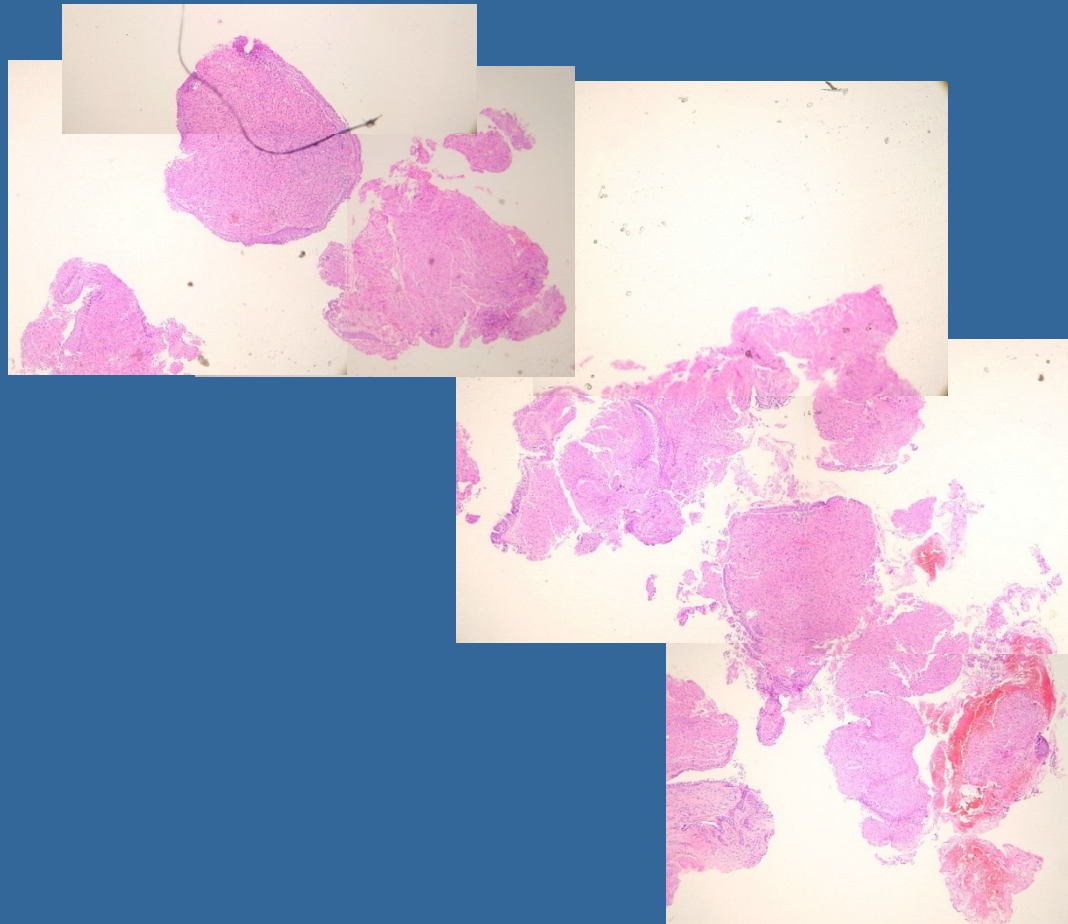

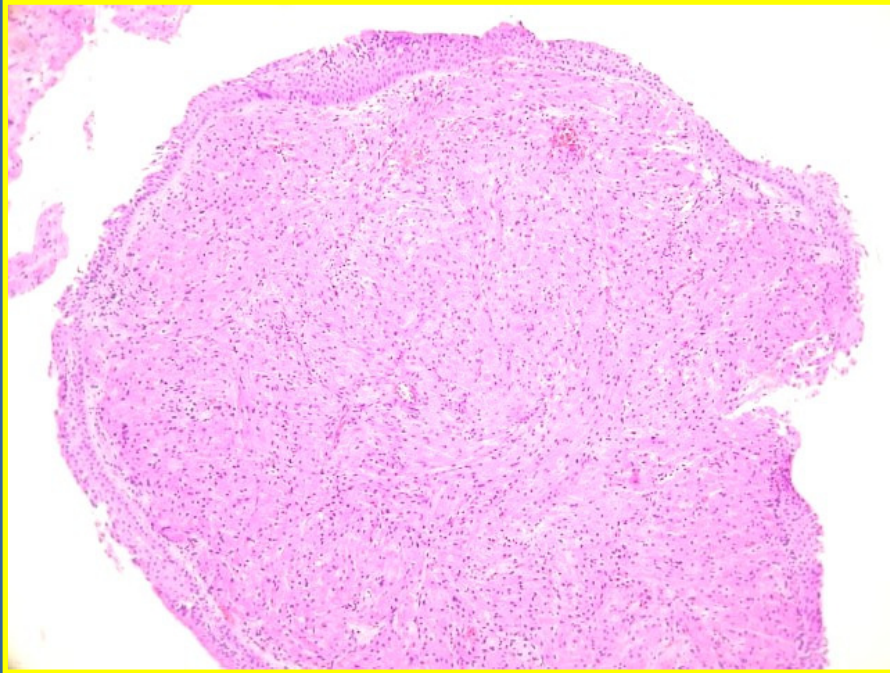

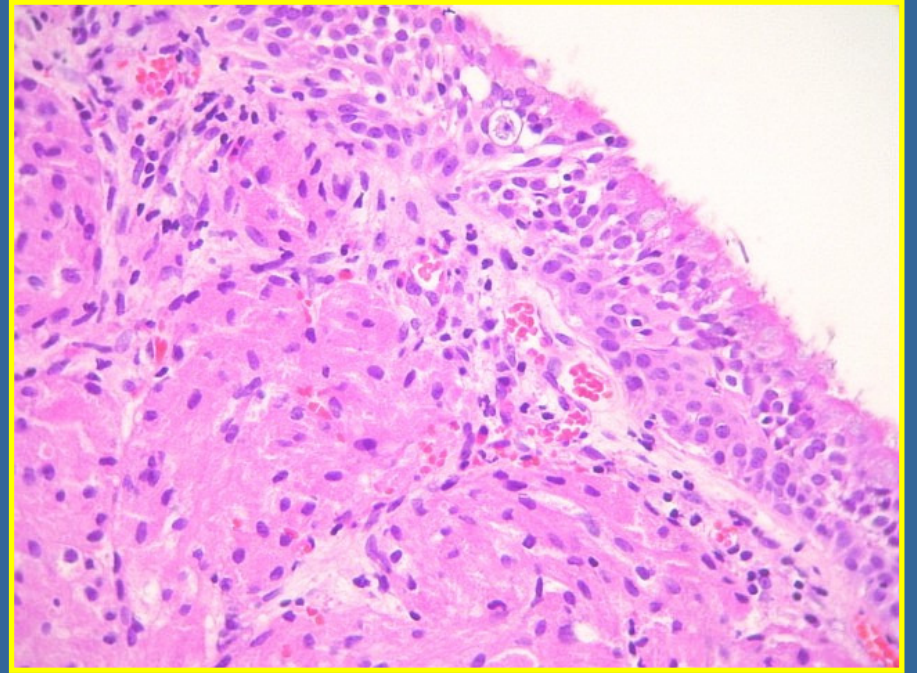

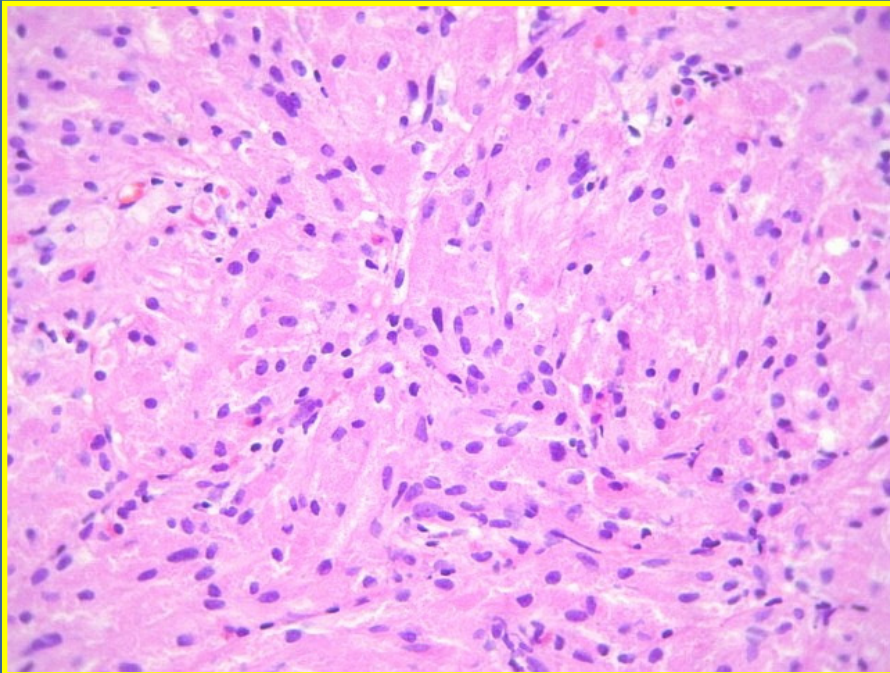

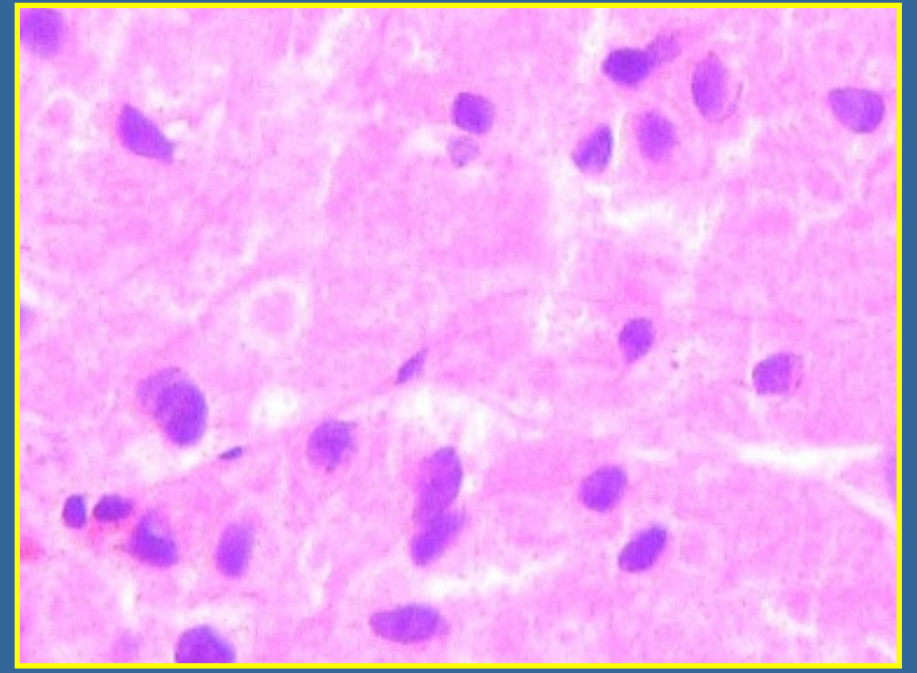

B2084/09

IMUNOHISTOQUÍMICA

- AE1 / AE3 negativo
- CD 68 positivo
- S 100 positivo
- Enolase neurônio específico (NSE) positivo



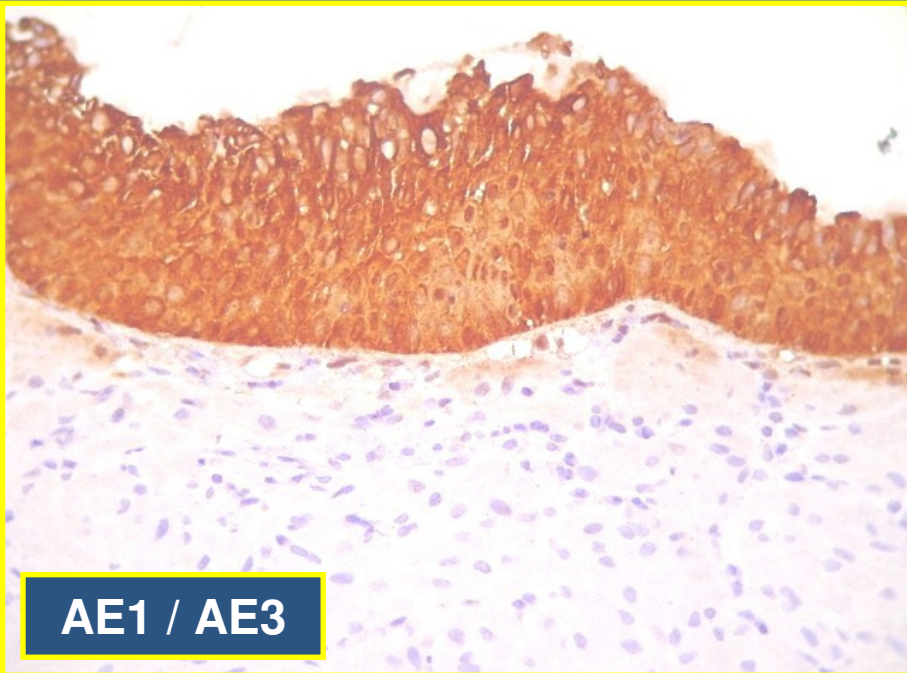

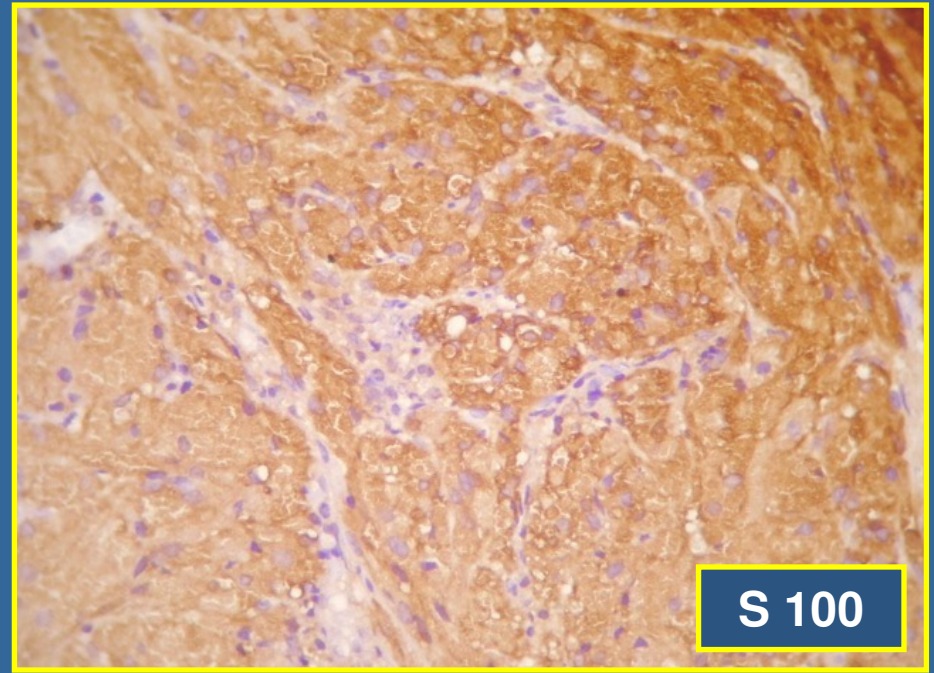

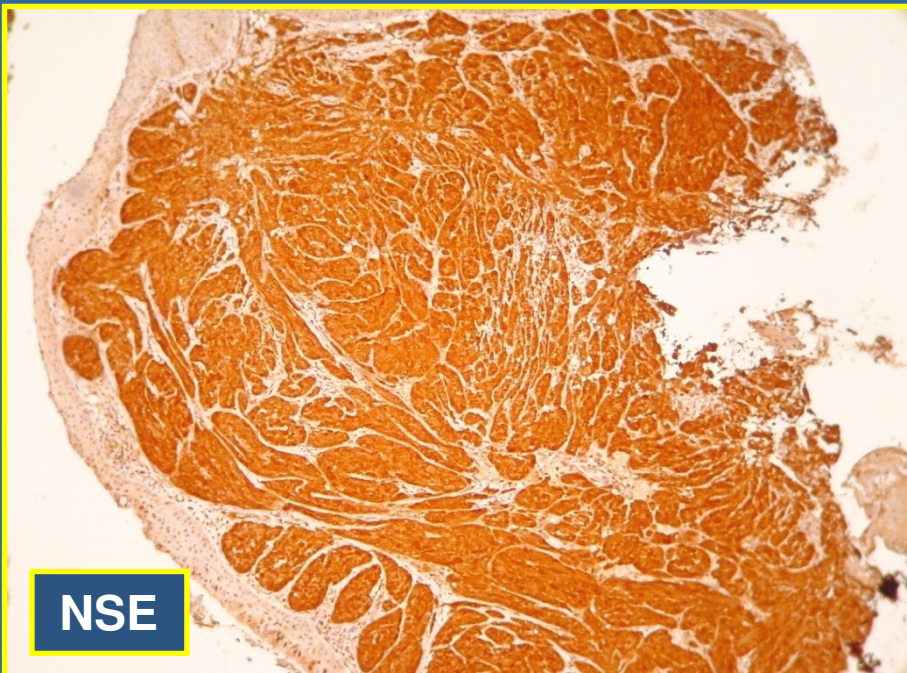

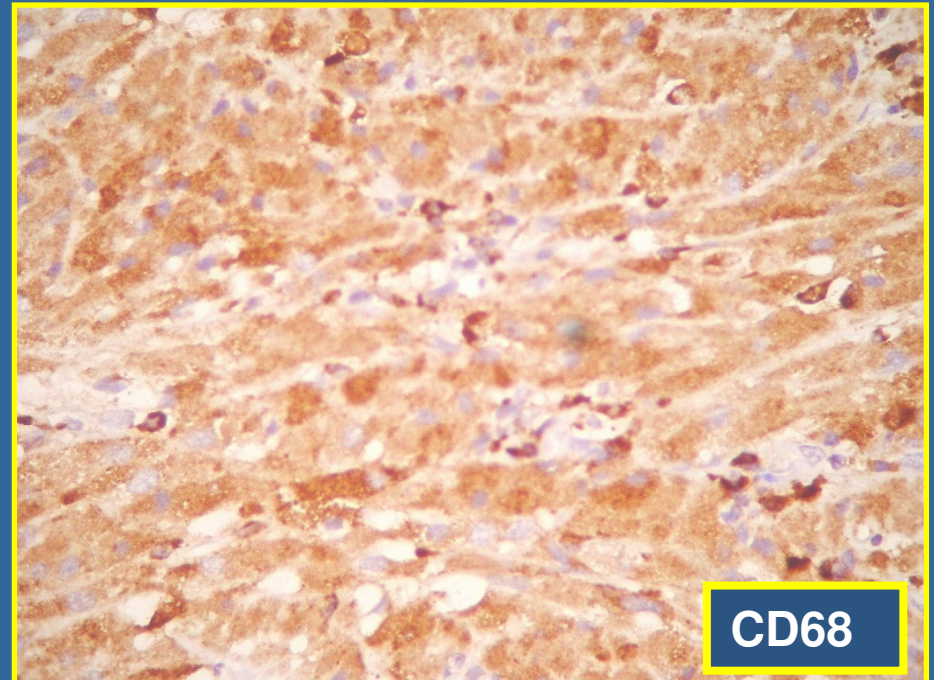

Qual é o diagnóstico?