

CASO DO MÊS

João Henrique do Amaral e Silva

Paciente do sexo masculino,
61 anos.

Tumor de partes moles em
região torácica.

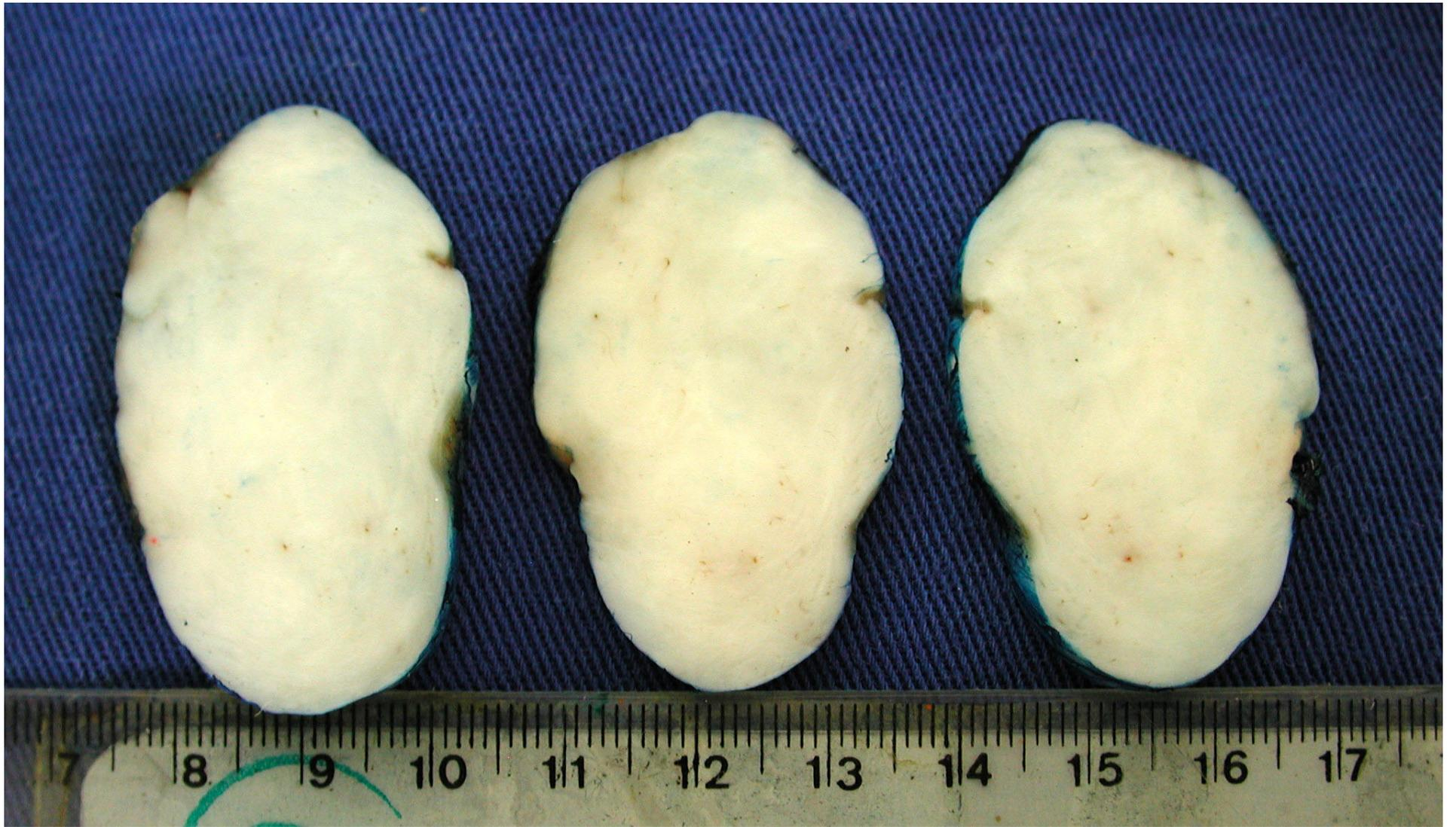

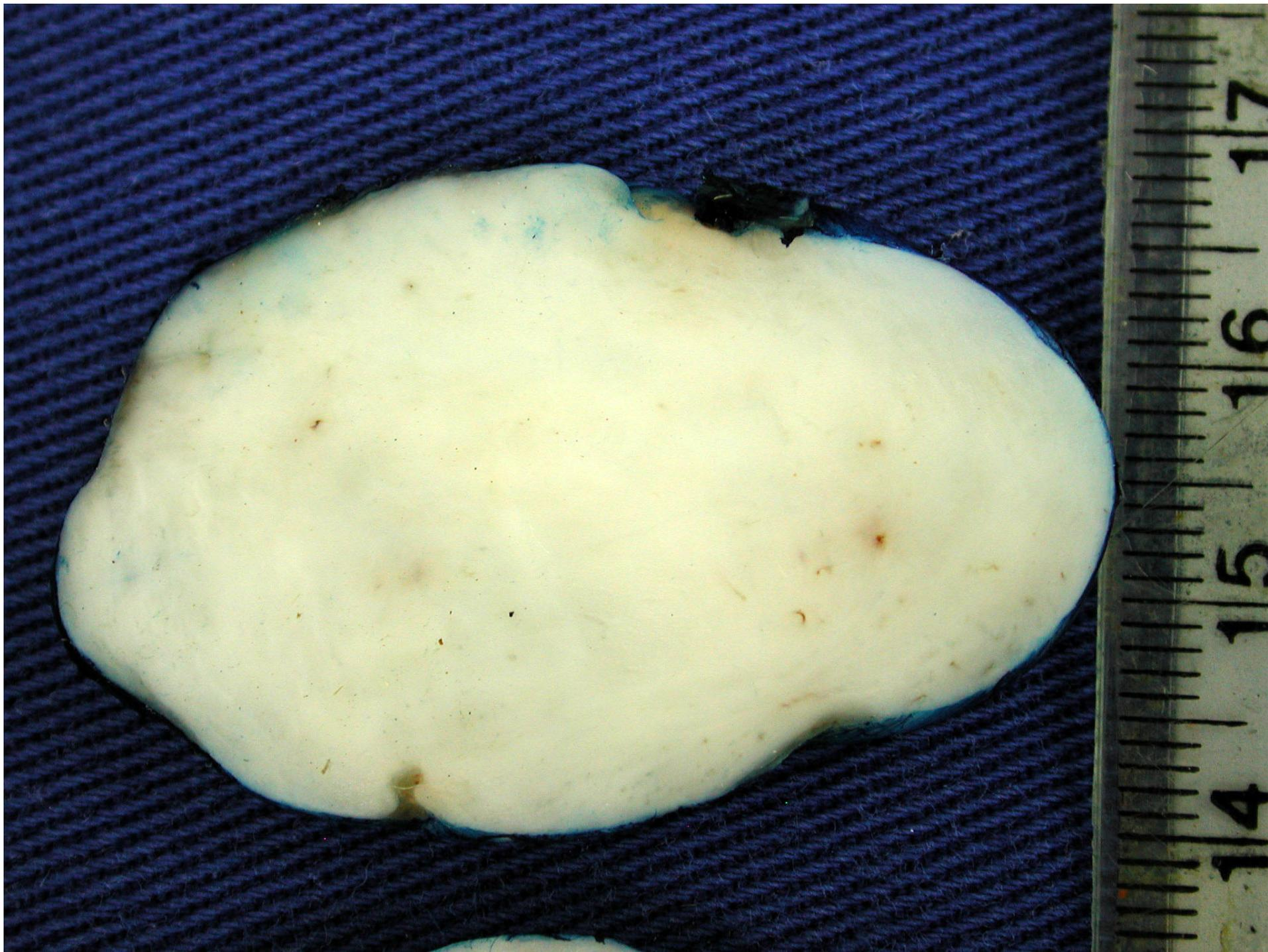

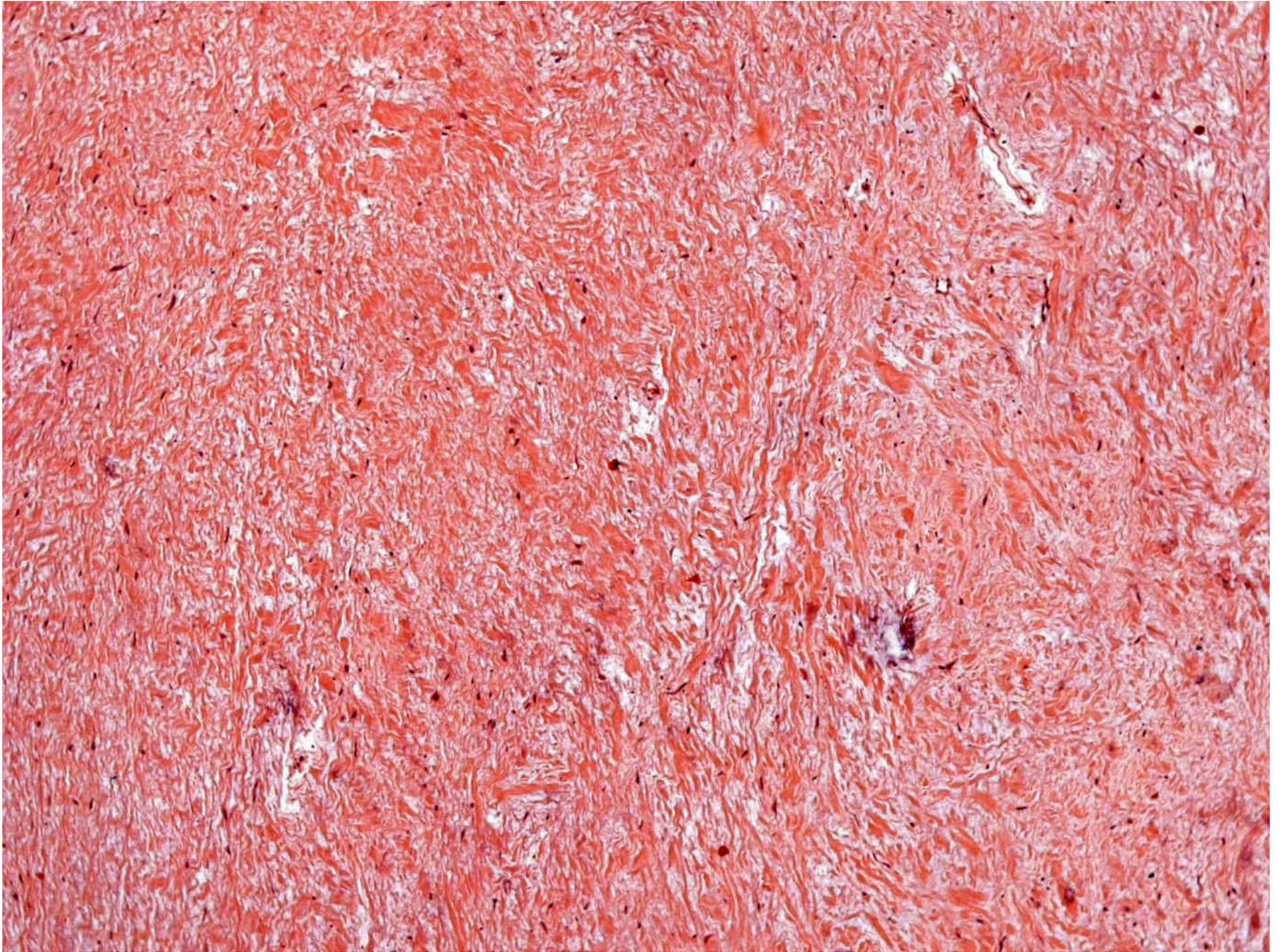

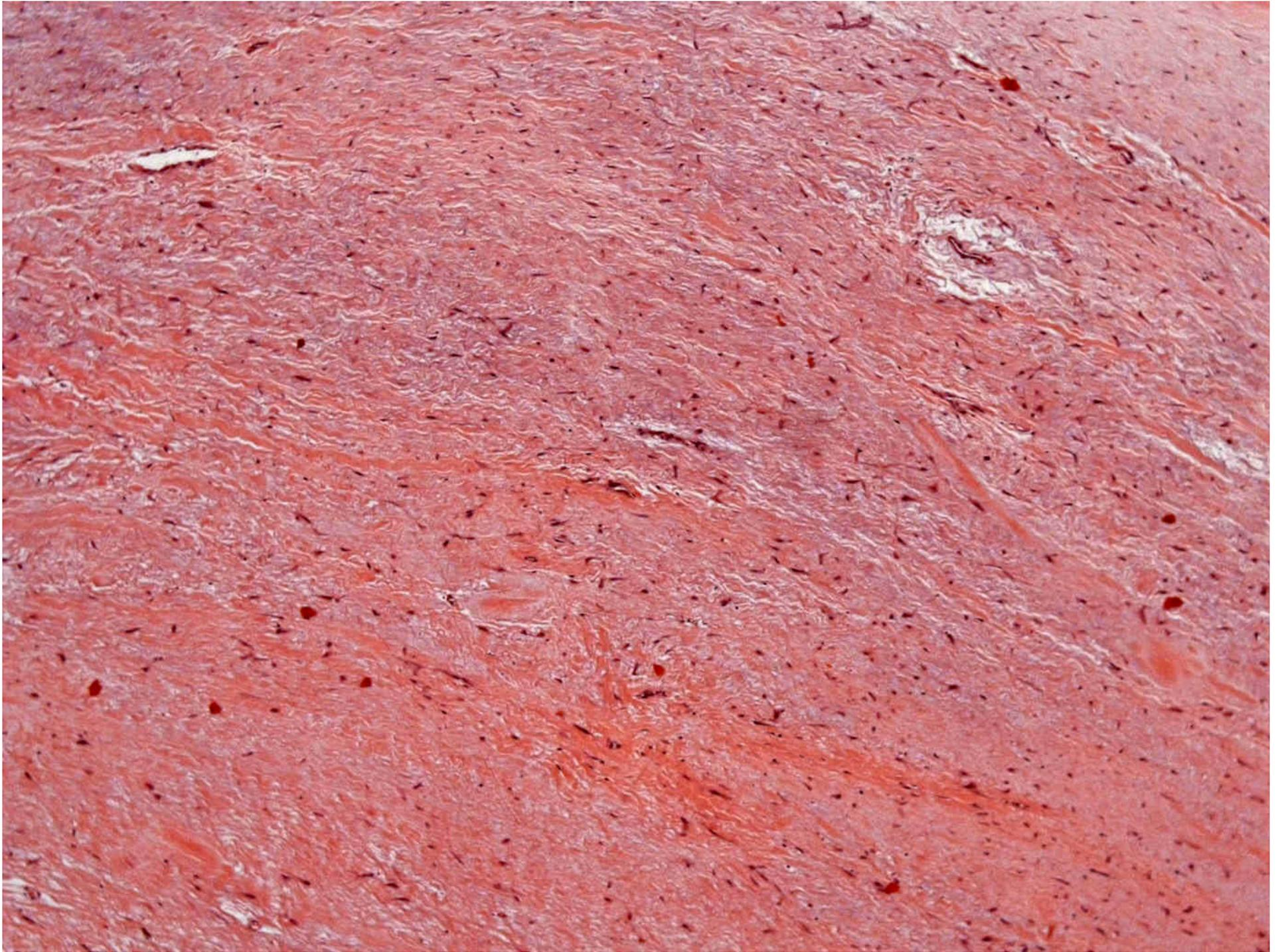

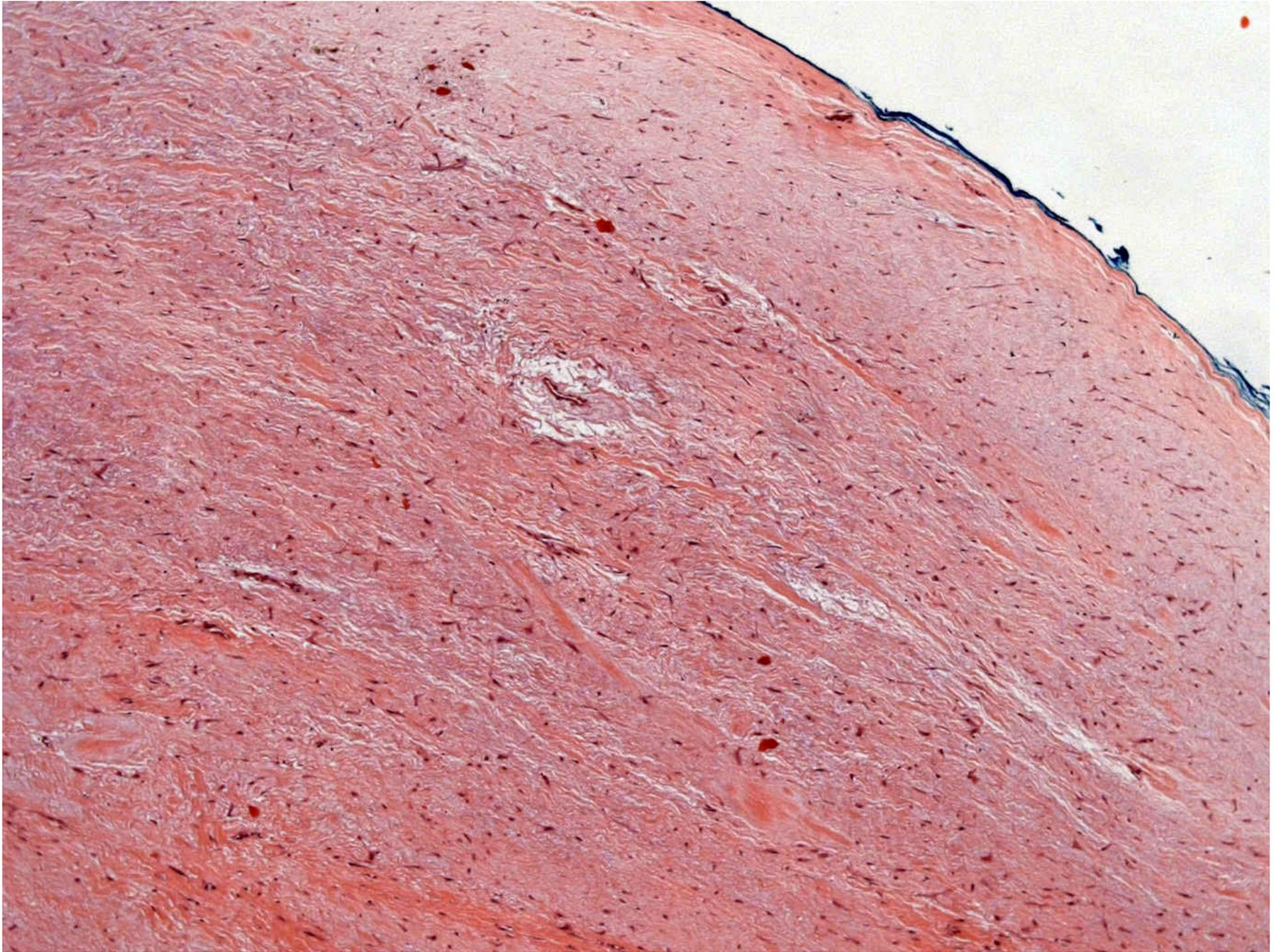

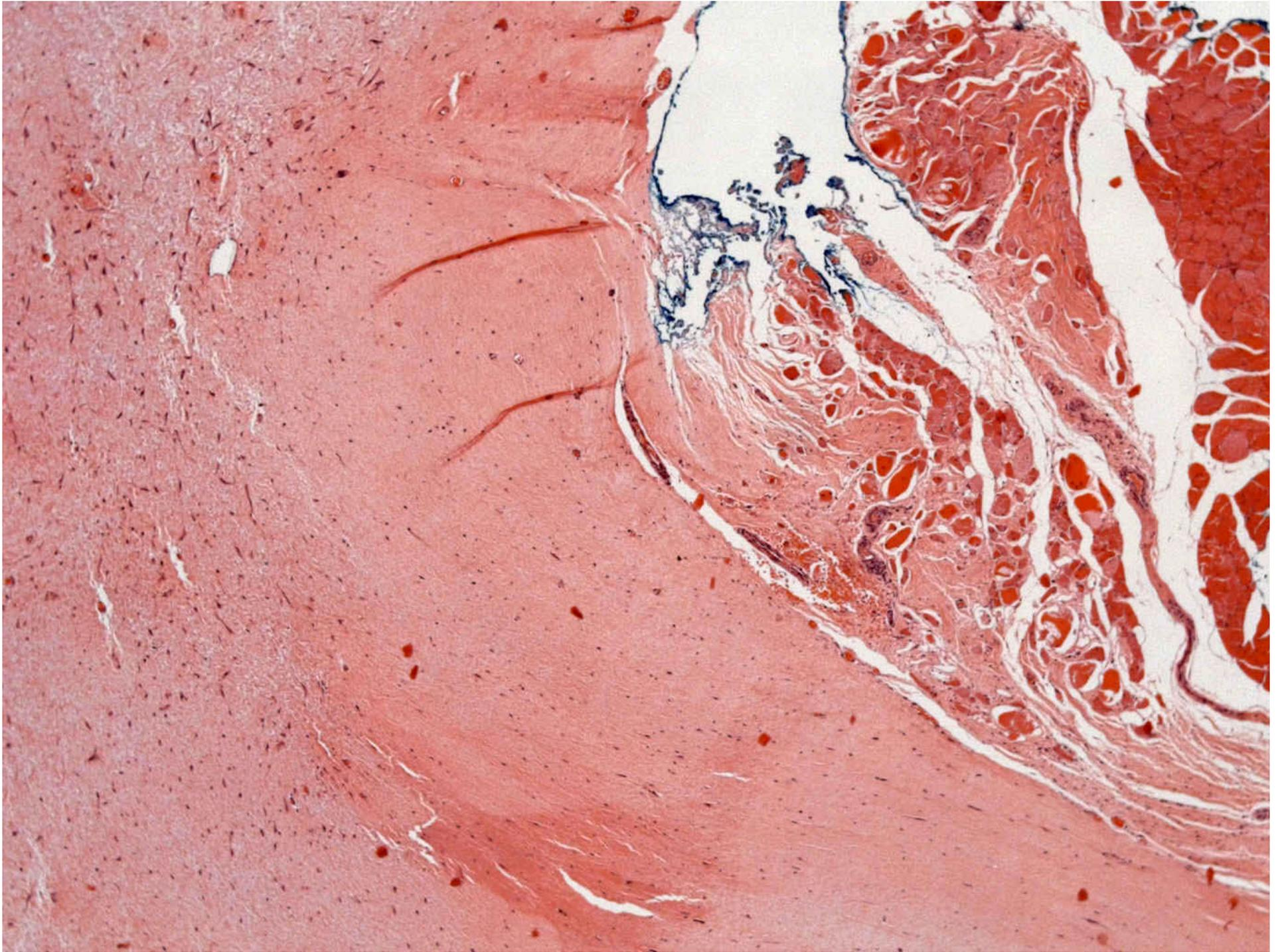

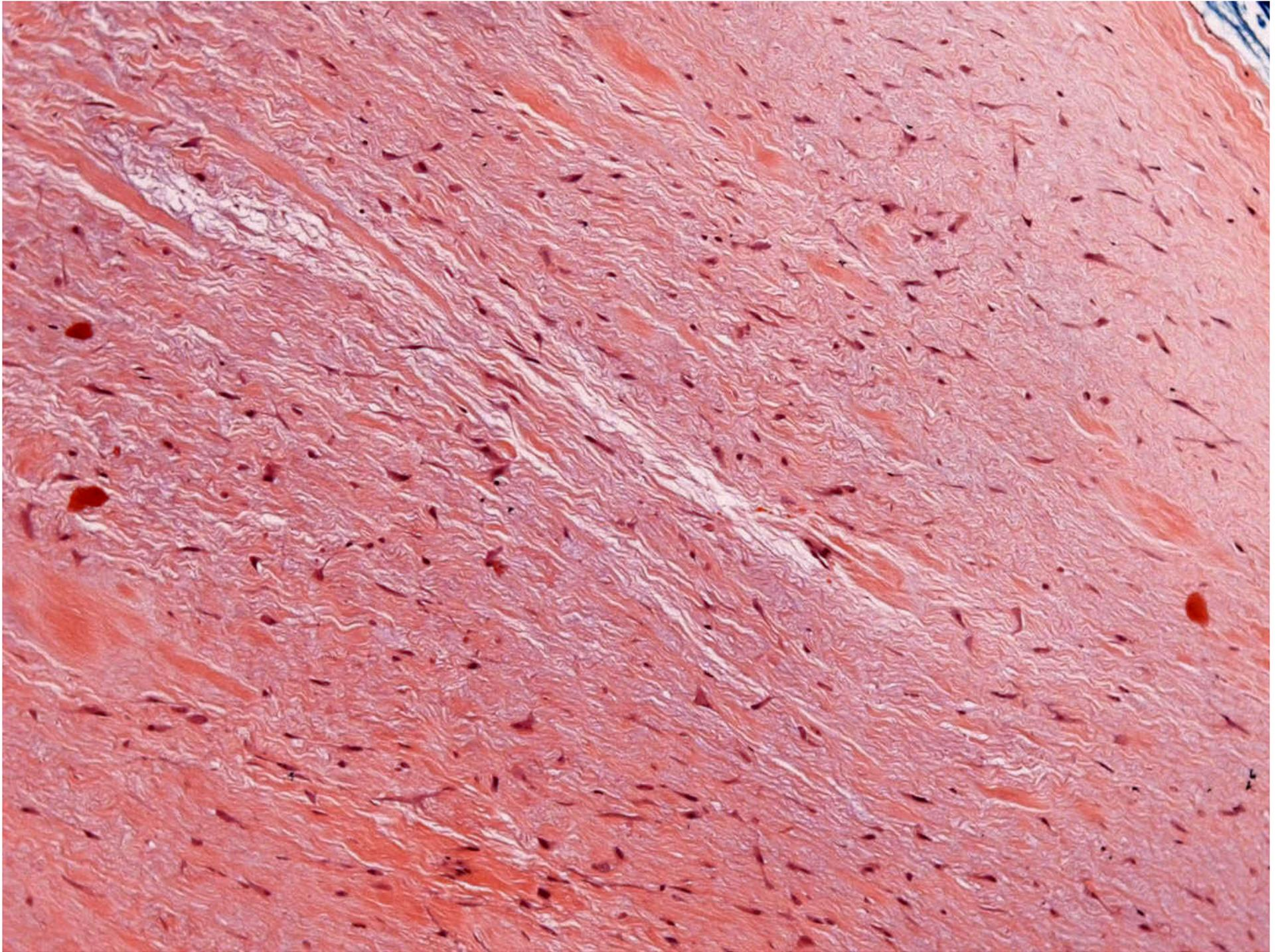

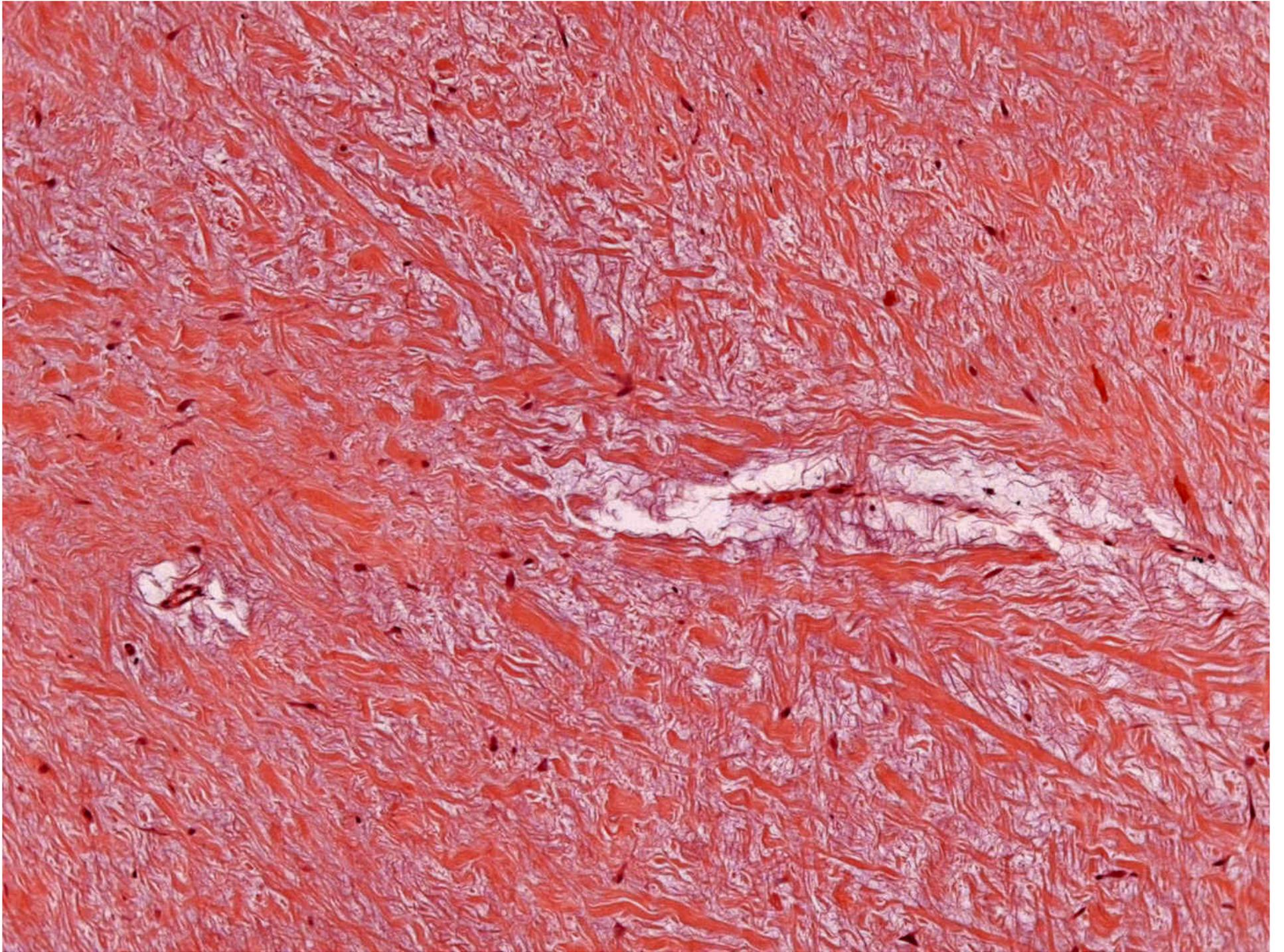

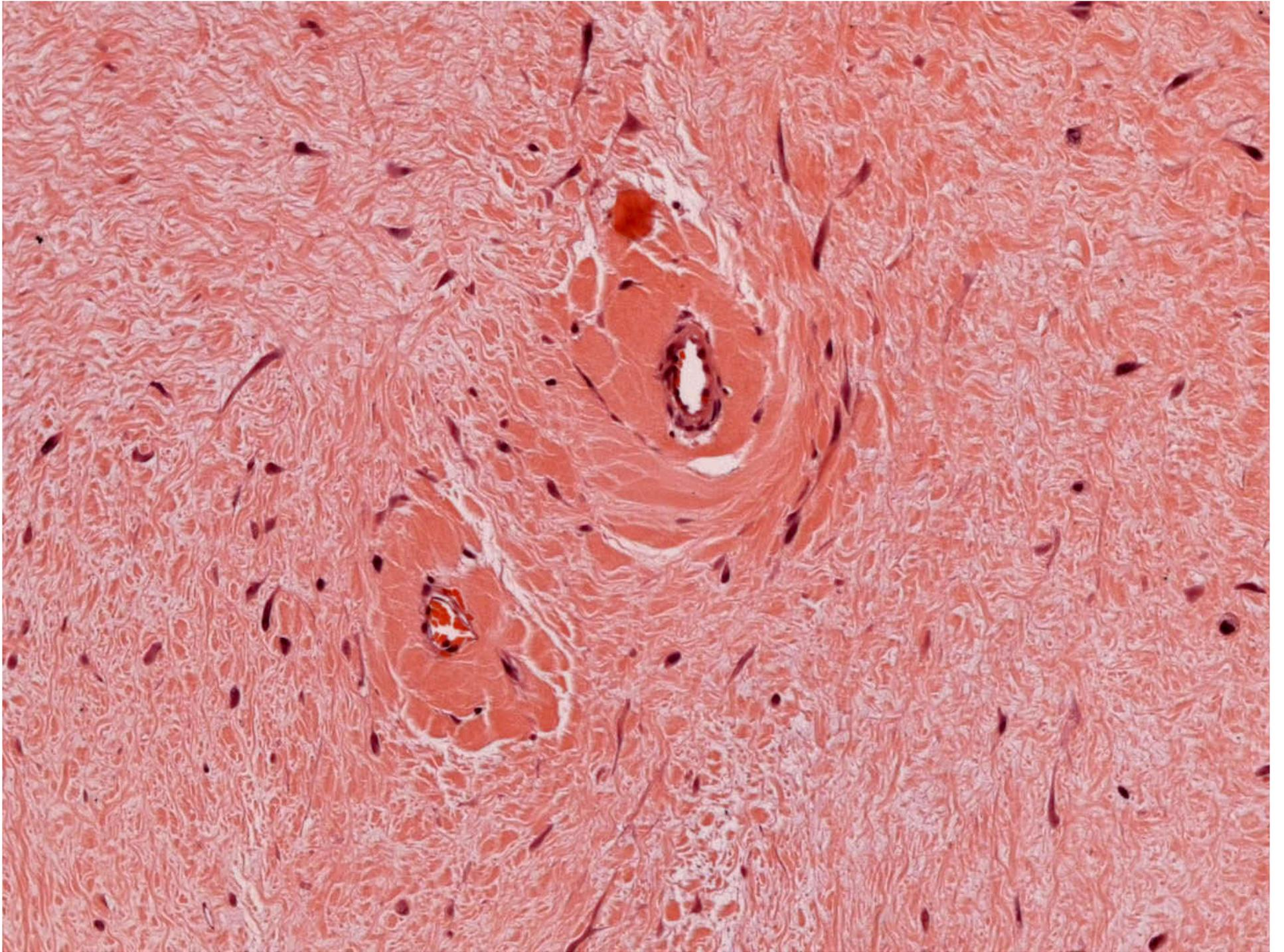

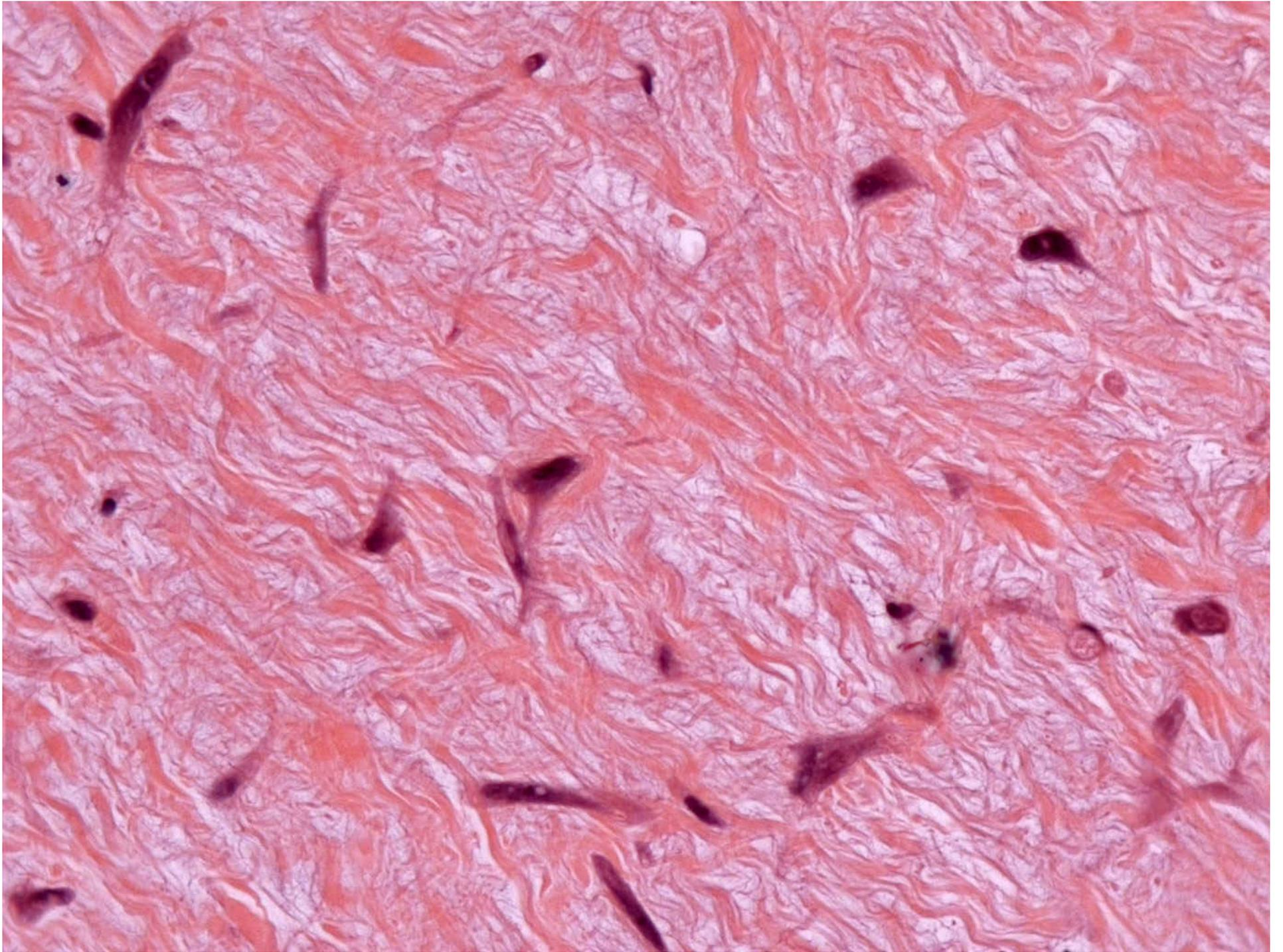

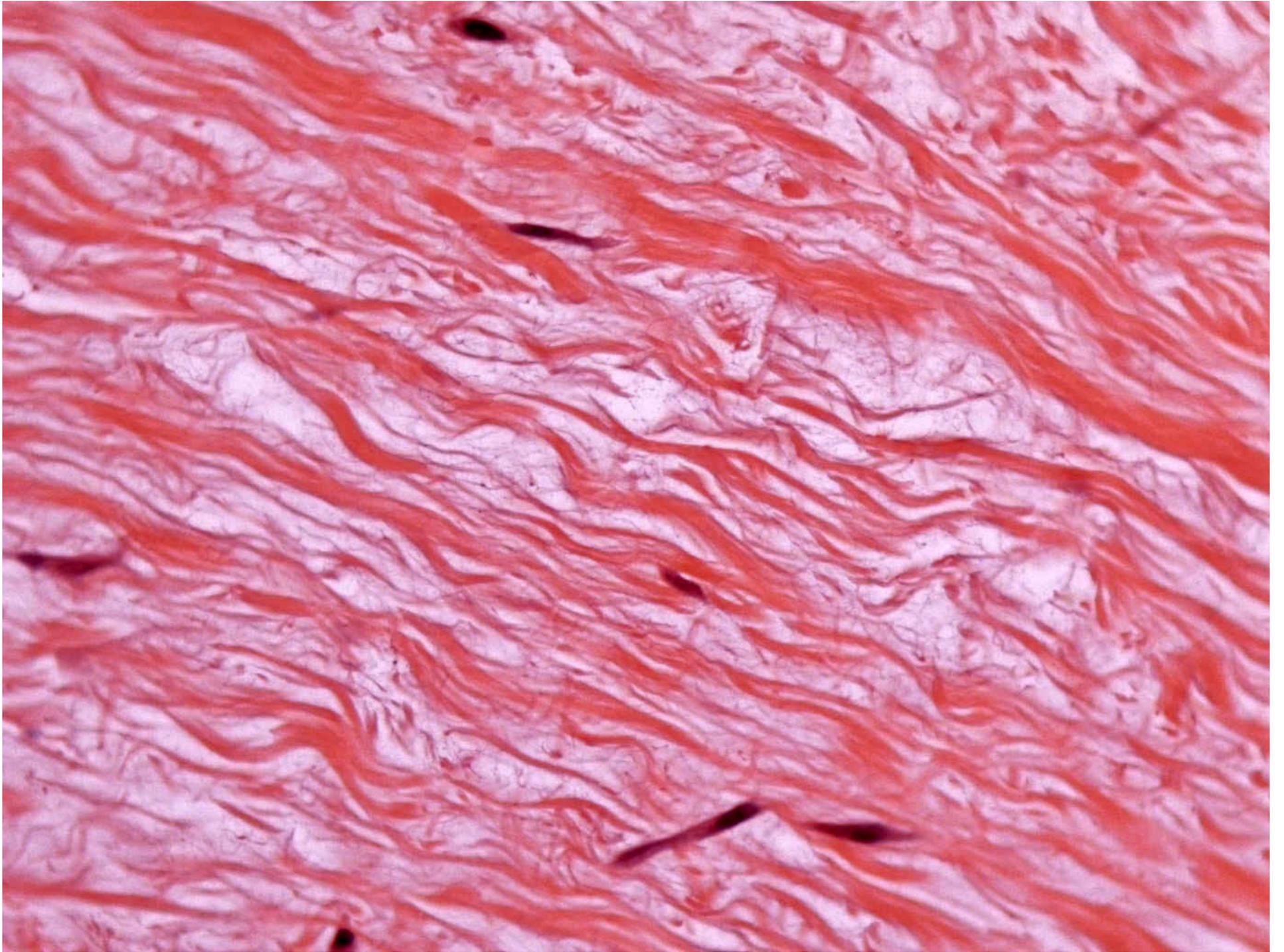

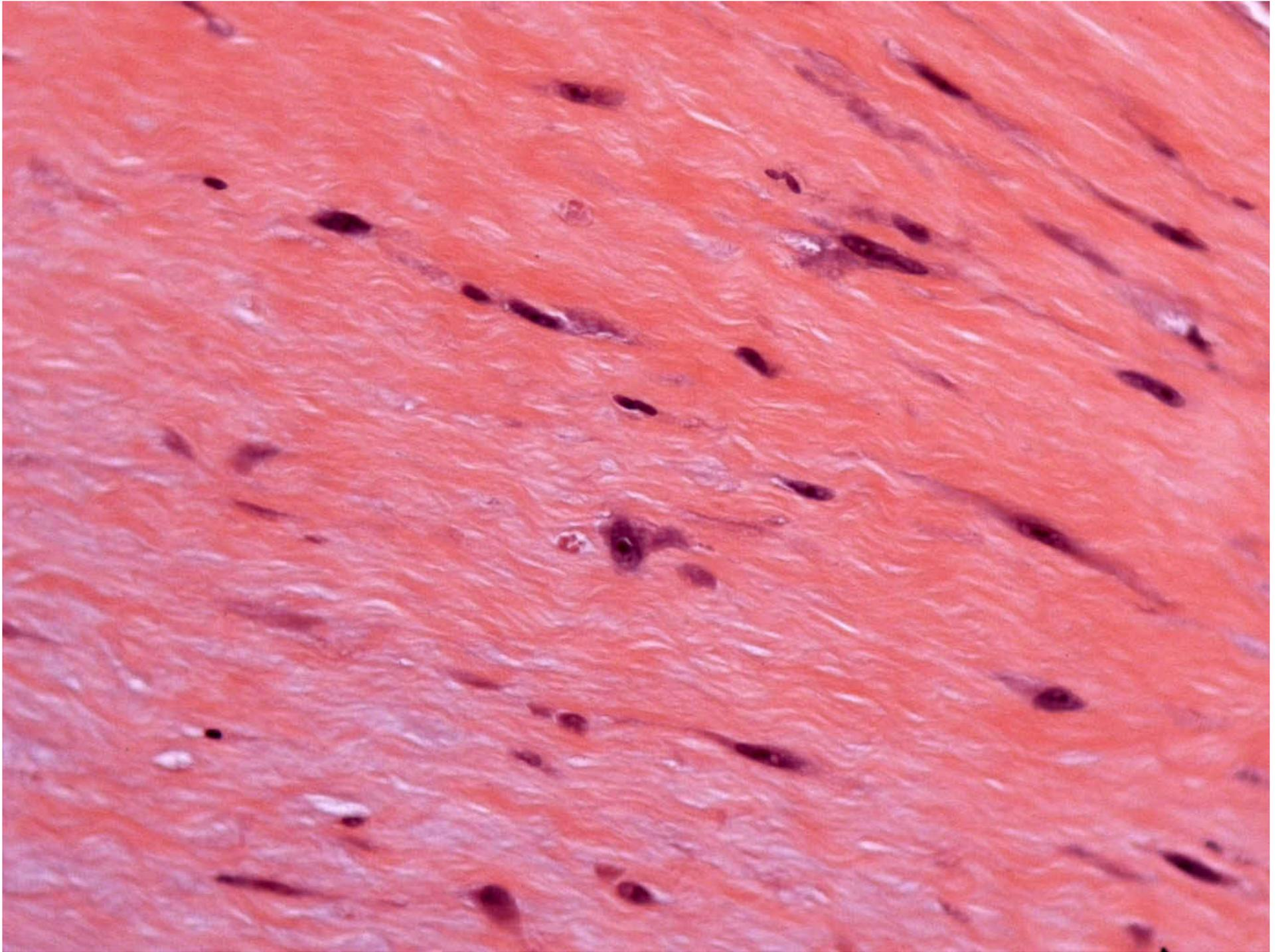

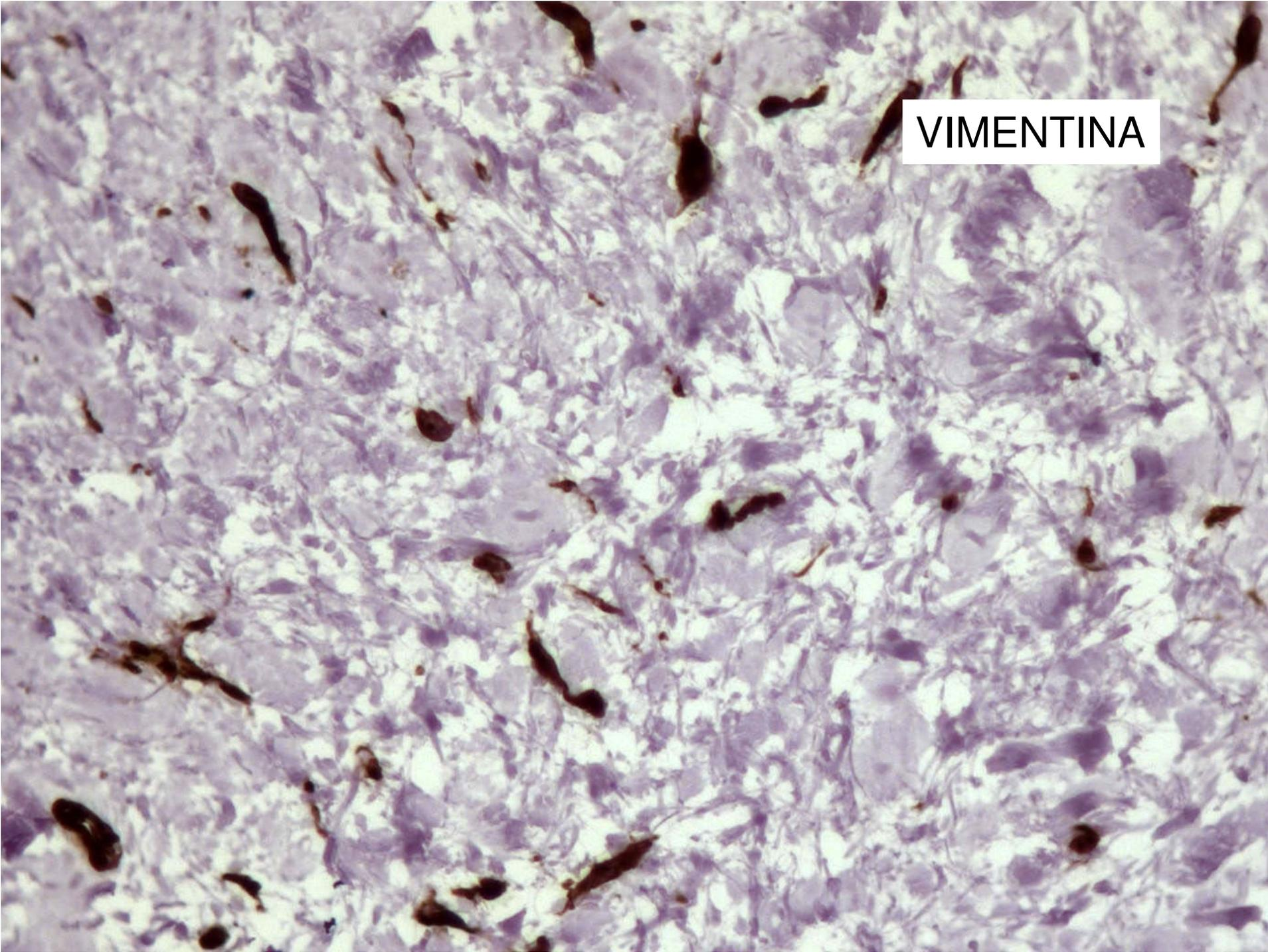

VIMENTINA

1A4



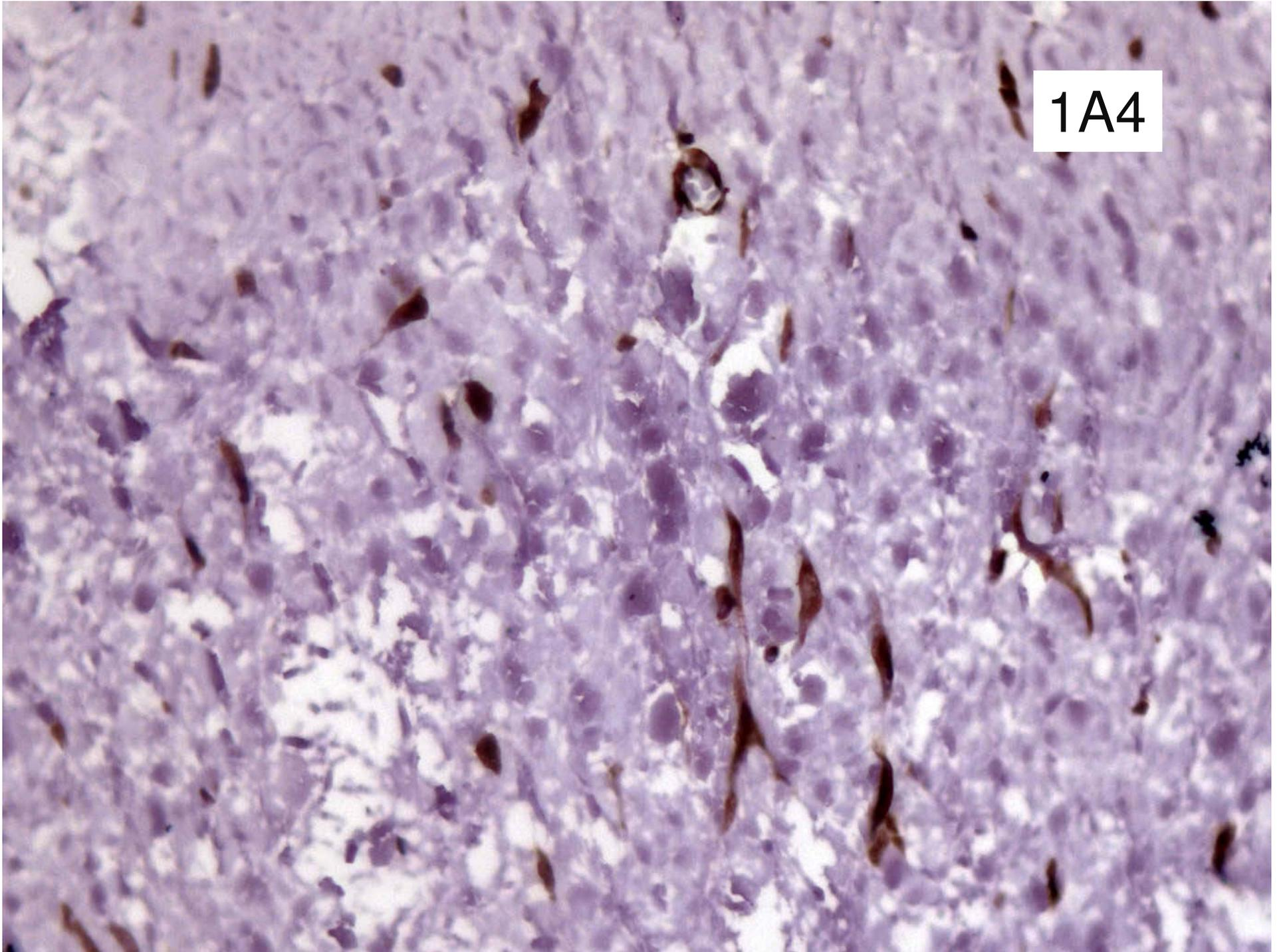

Outros marcadores

- ◆ Proteína S-100 neg.
- ◆ CD 34 neg.
- ◆ HHF-35 neg.
- ◆ HMB-45 neg.

DIAGNÓSTICO ?

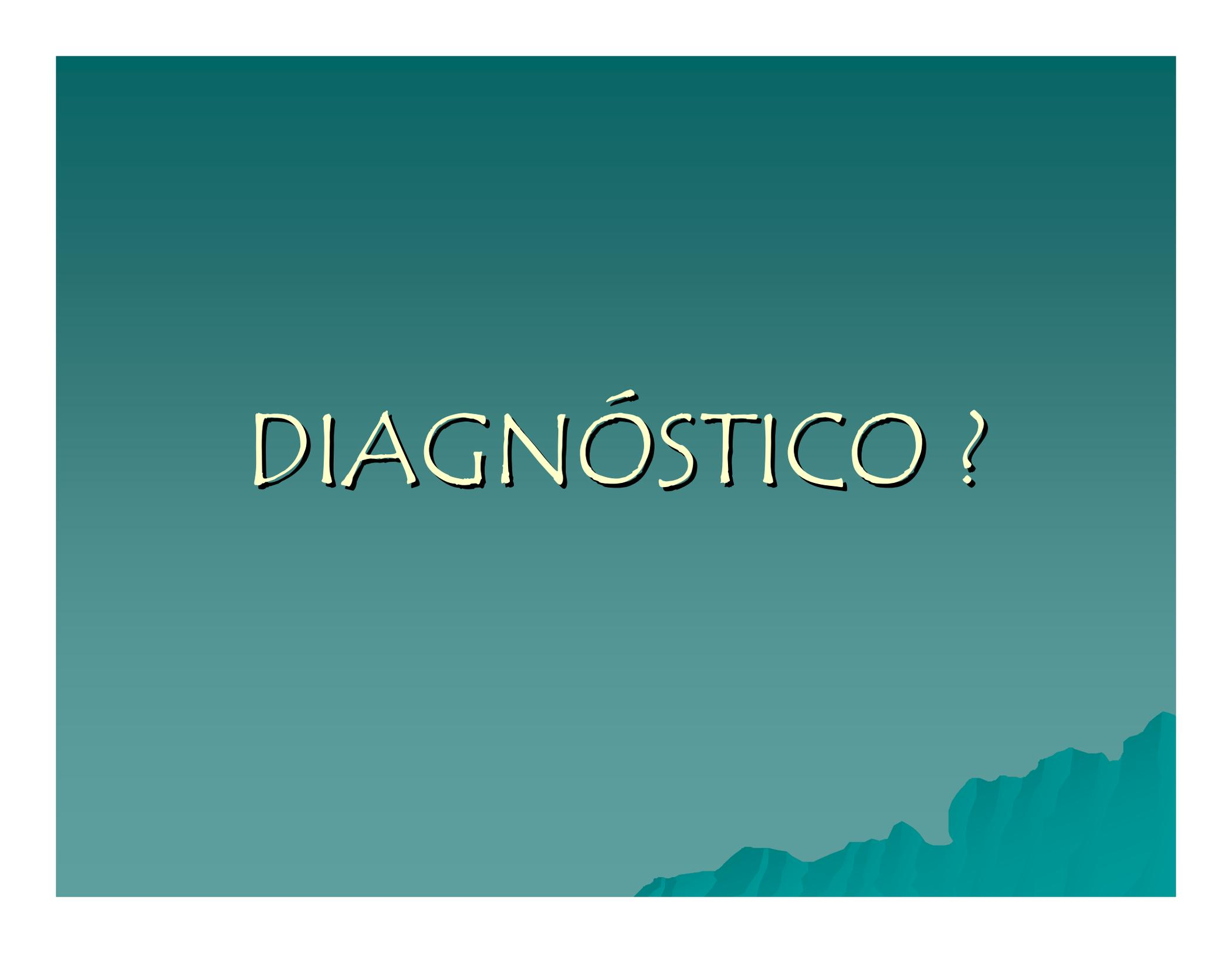

The image features a solid teal background. In the center, the word "DIAGNÓSTICO ?" is written in a light yellow, serif font with a subtle drop shadow. At the bottom right corner, there is a dark teal silhouette of a mountain range.

CASO DO MÊS

Agradecemos a sua participação.

