

# Caso do Mês

**SOCIEDADE BRASILEIRA DE  
PATOLOGIA**

# História clínica

---

**Mulher 35 anos com nódulo de 3,0 cm na tireoide**

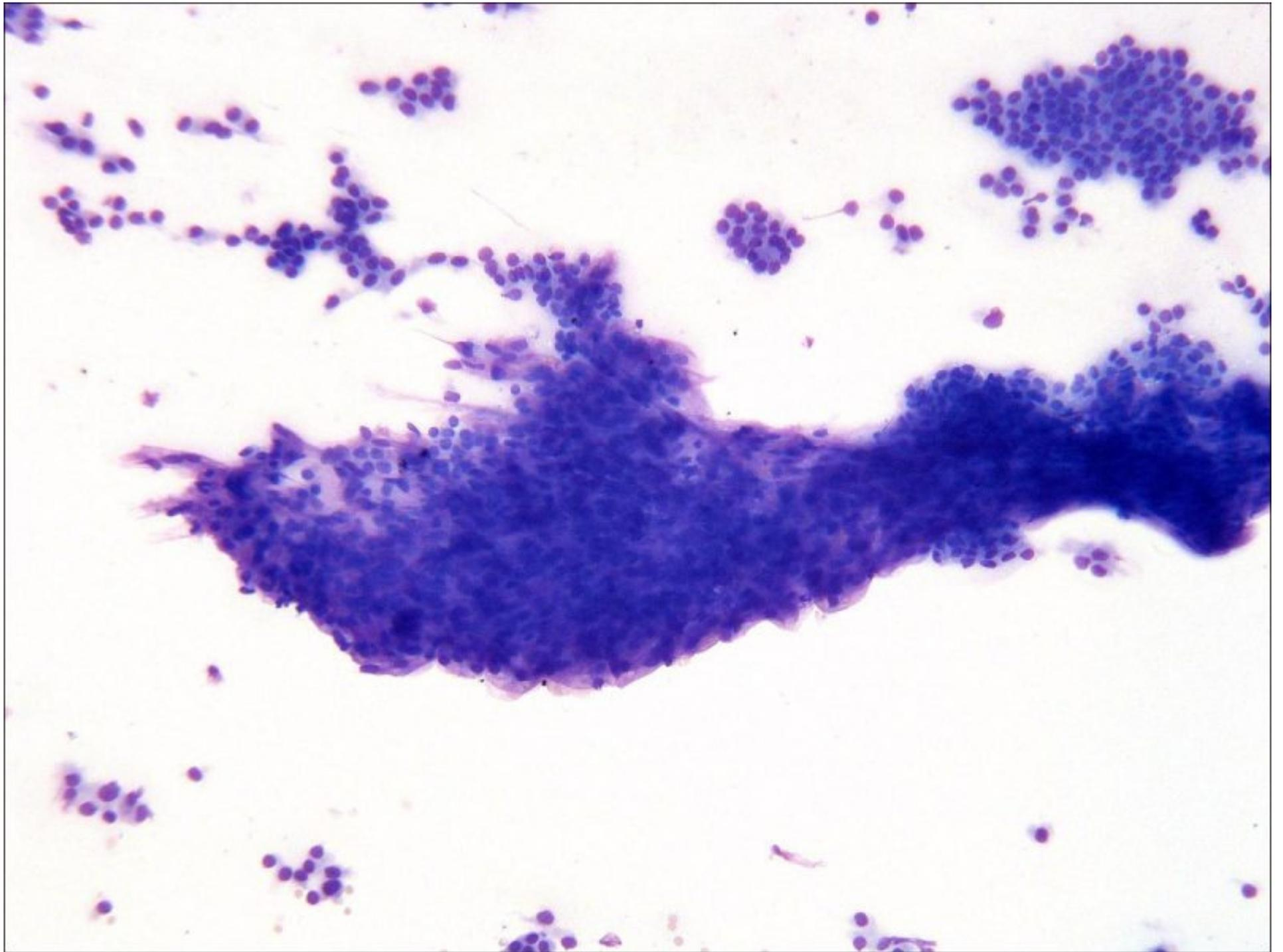

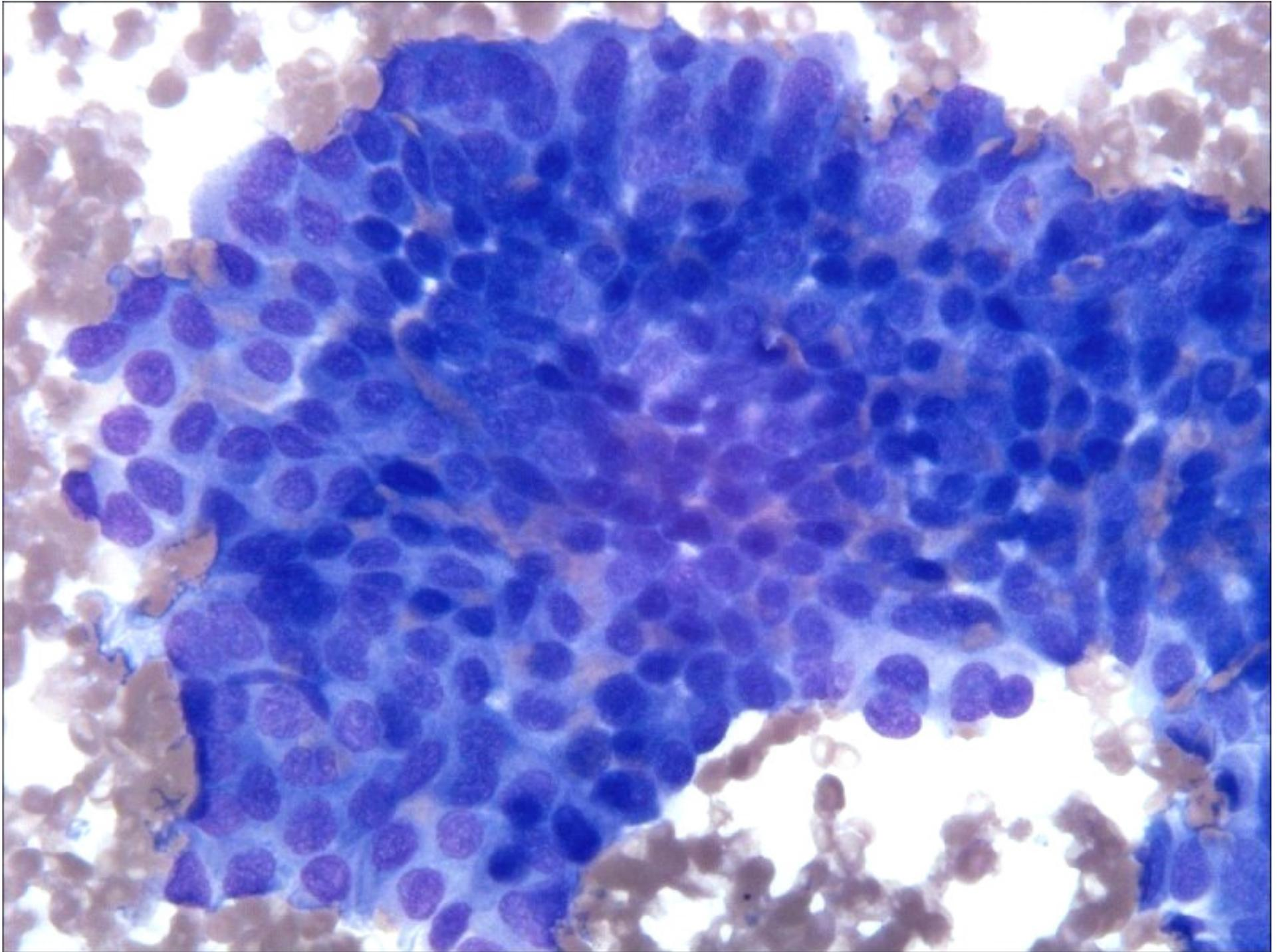

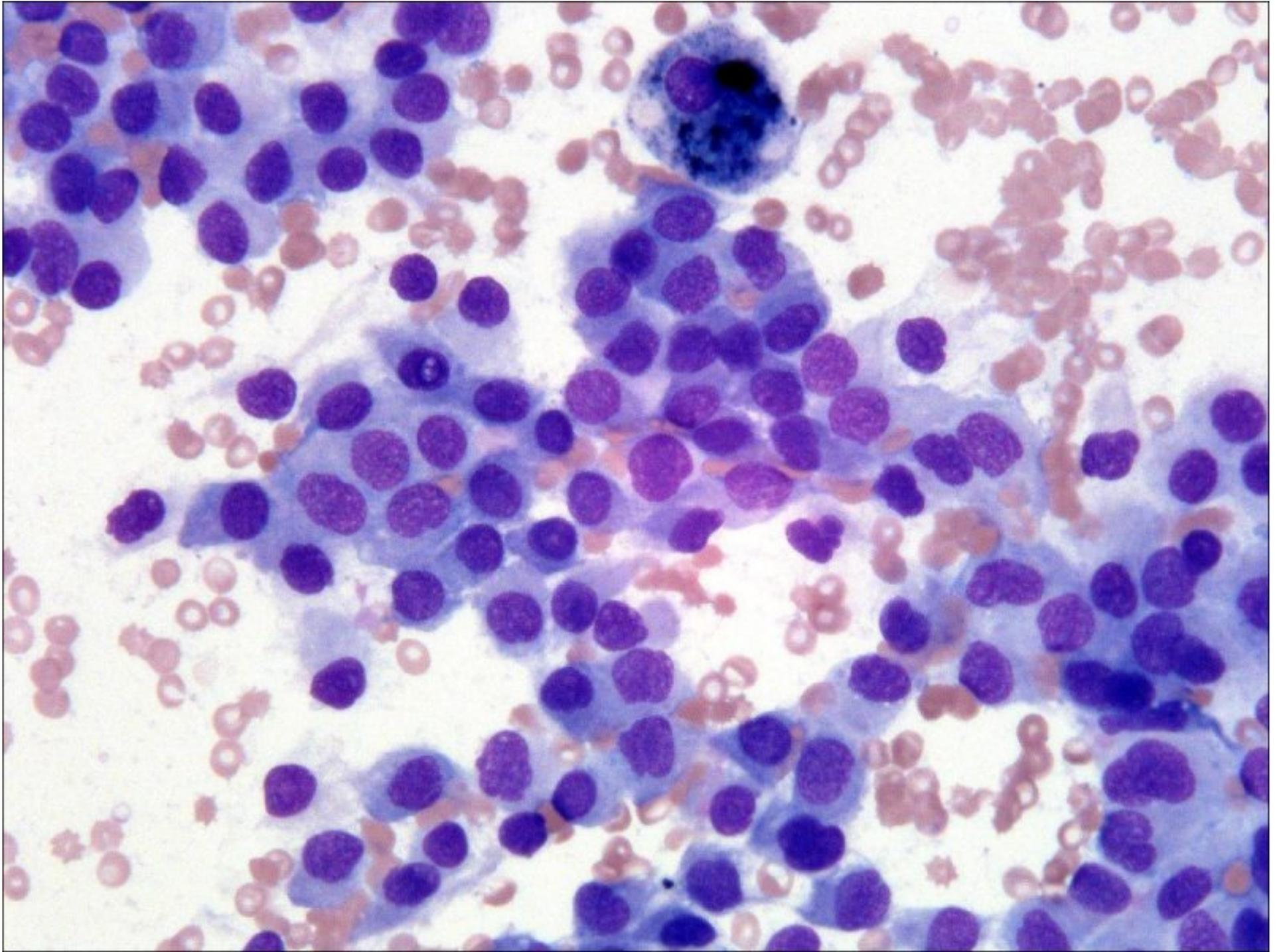

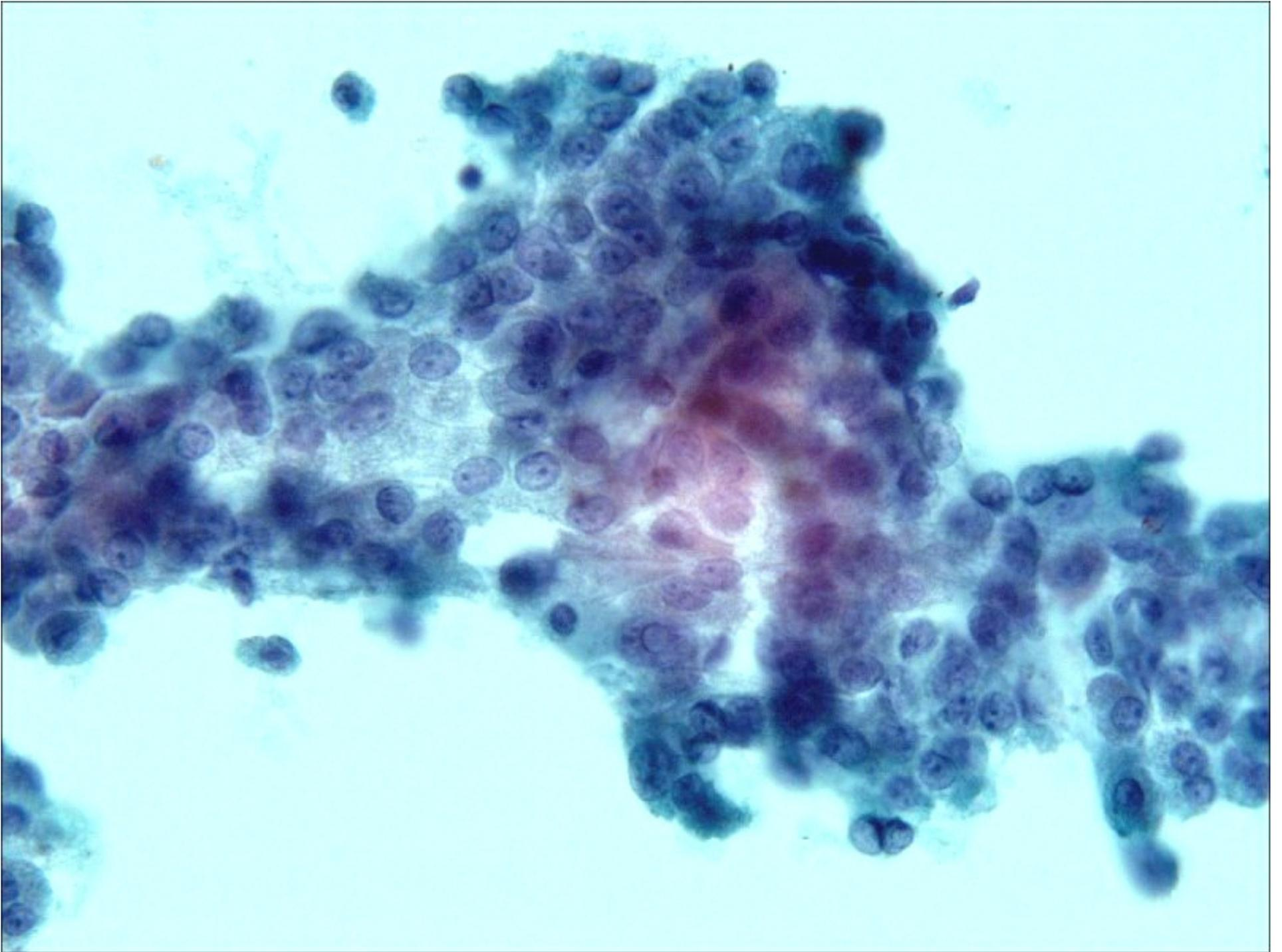

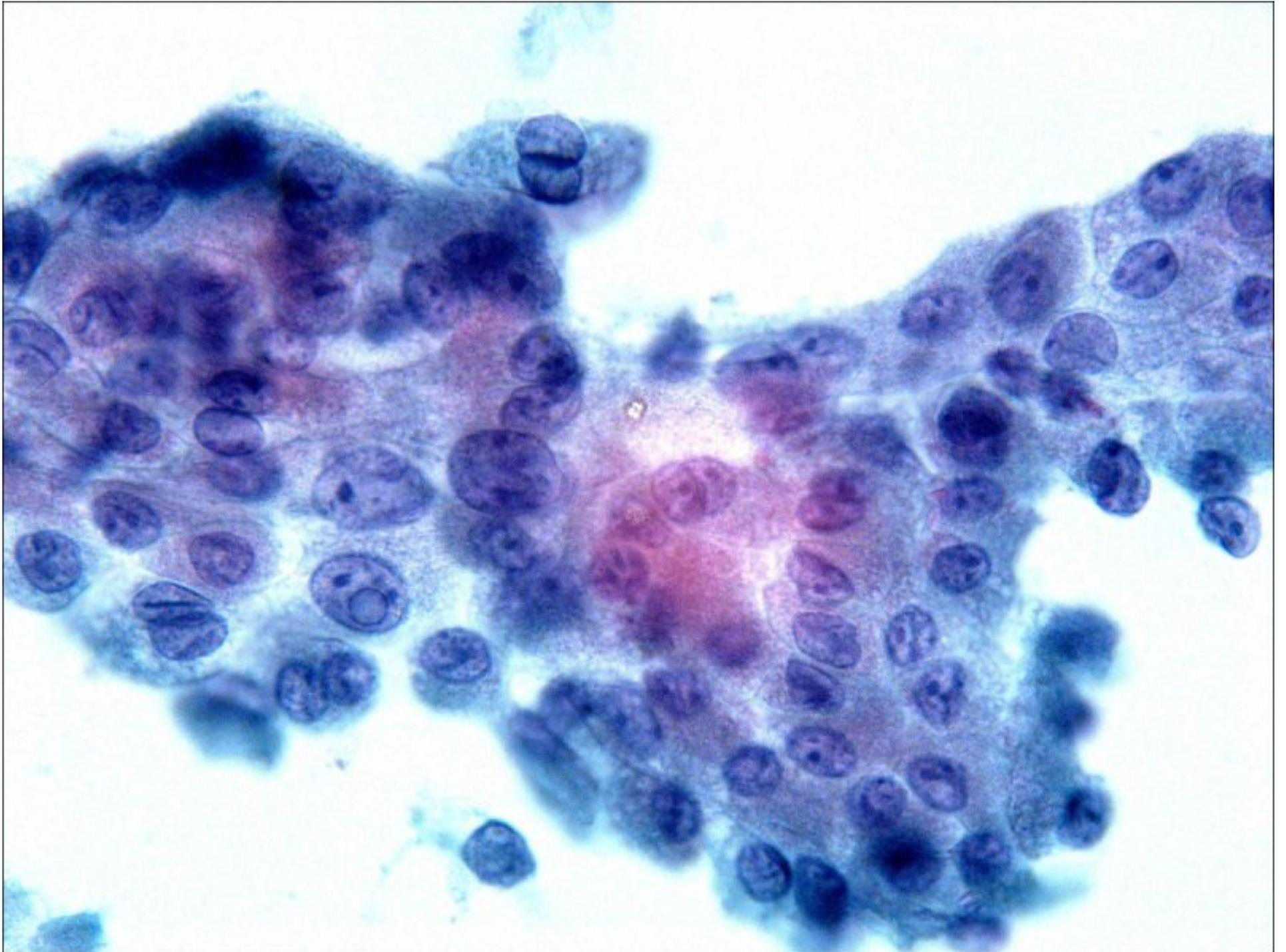

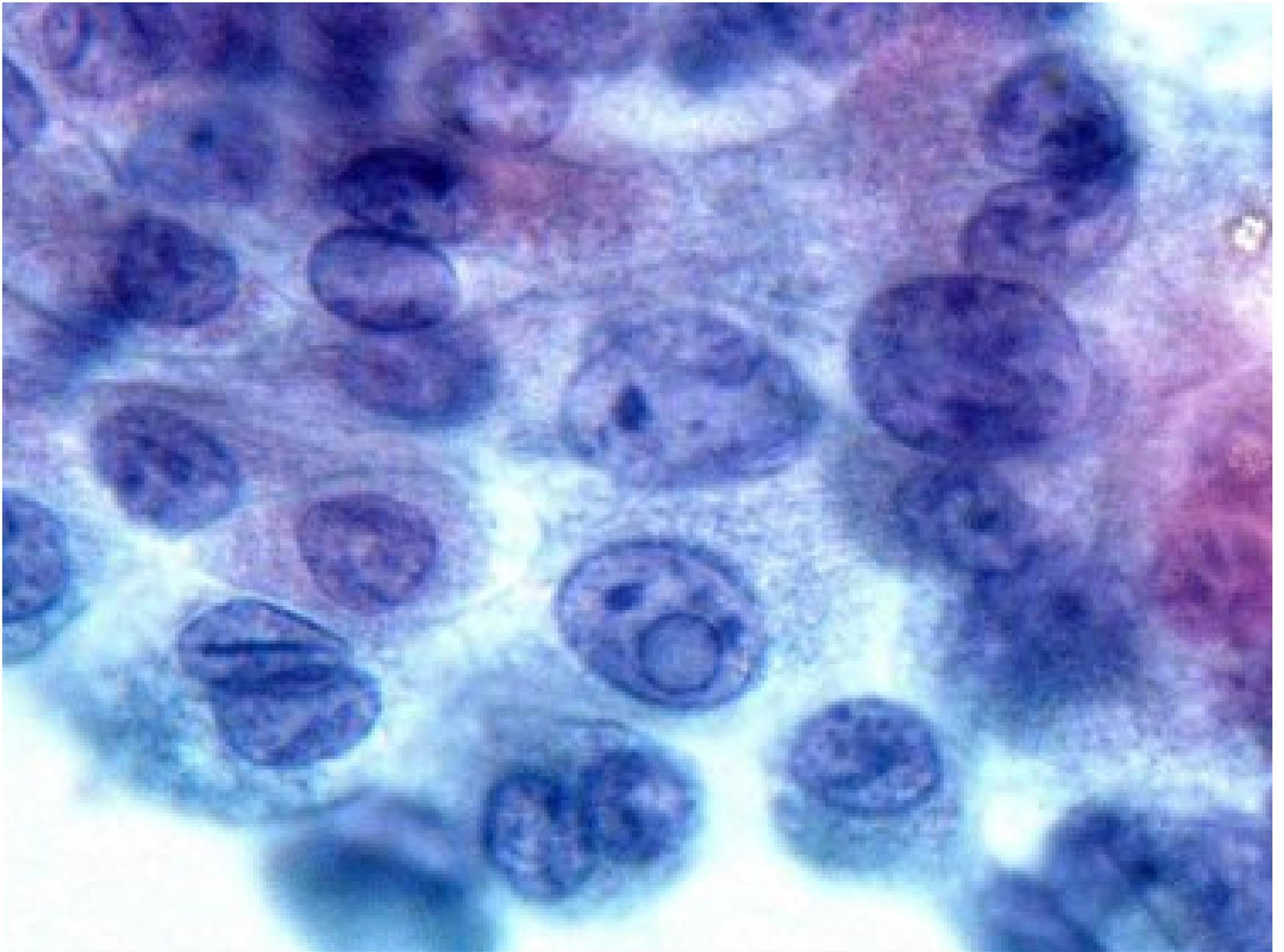

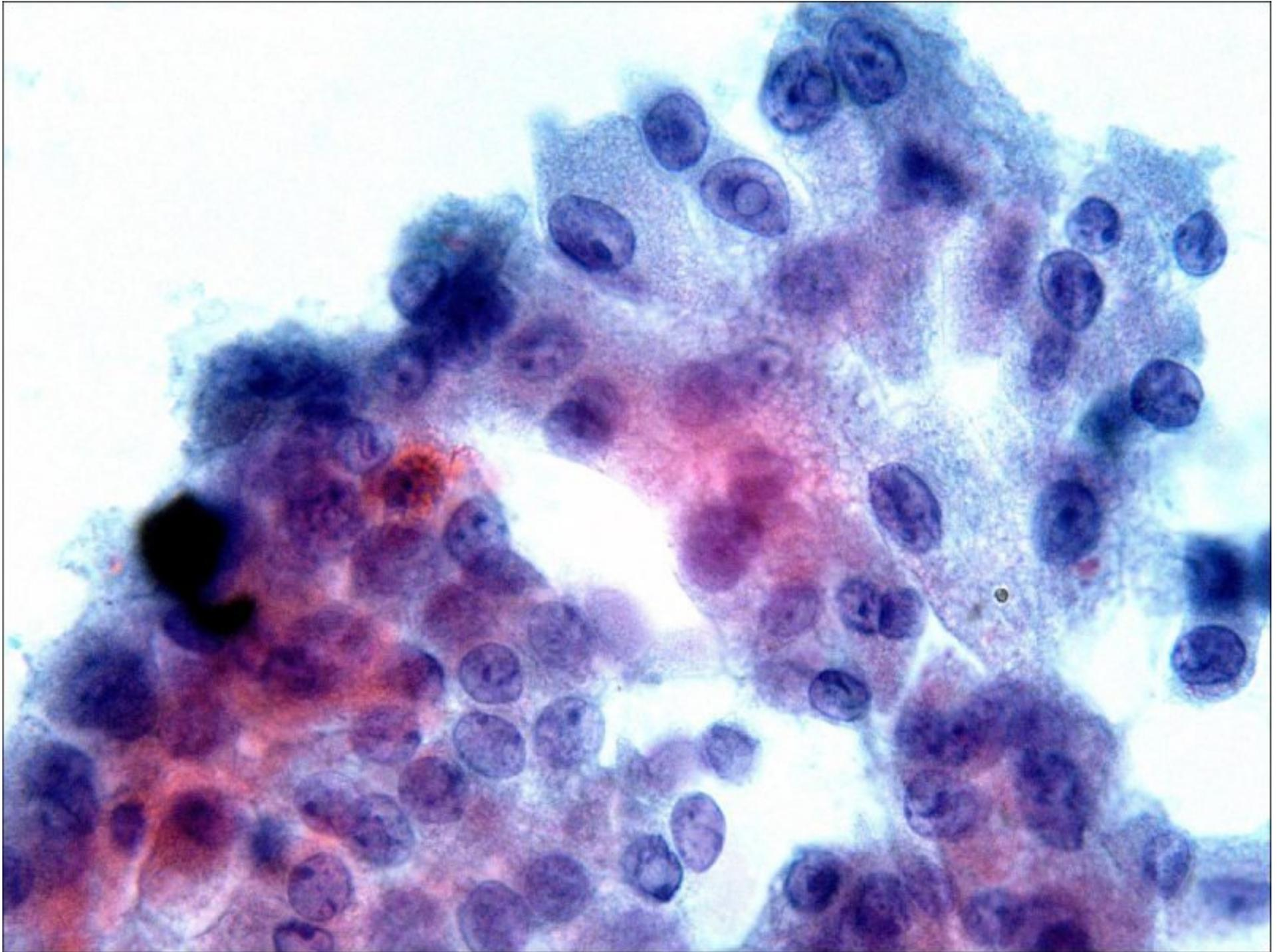

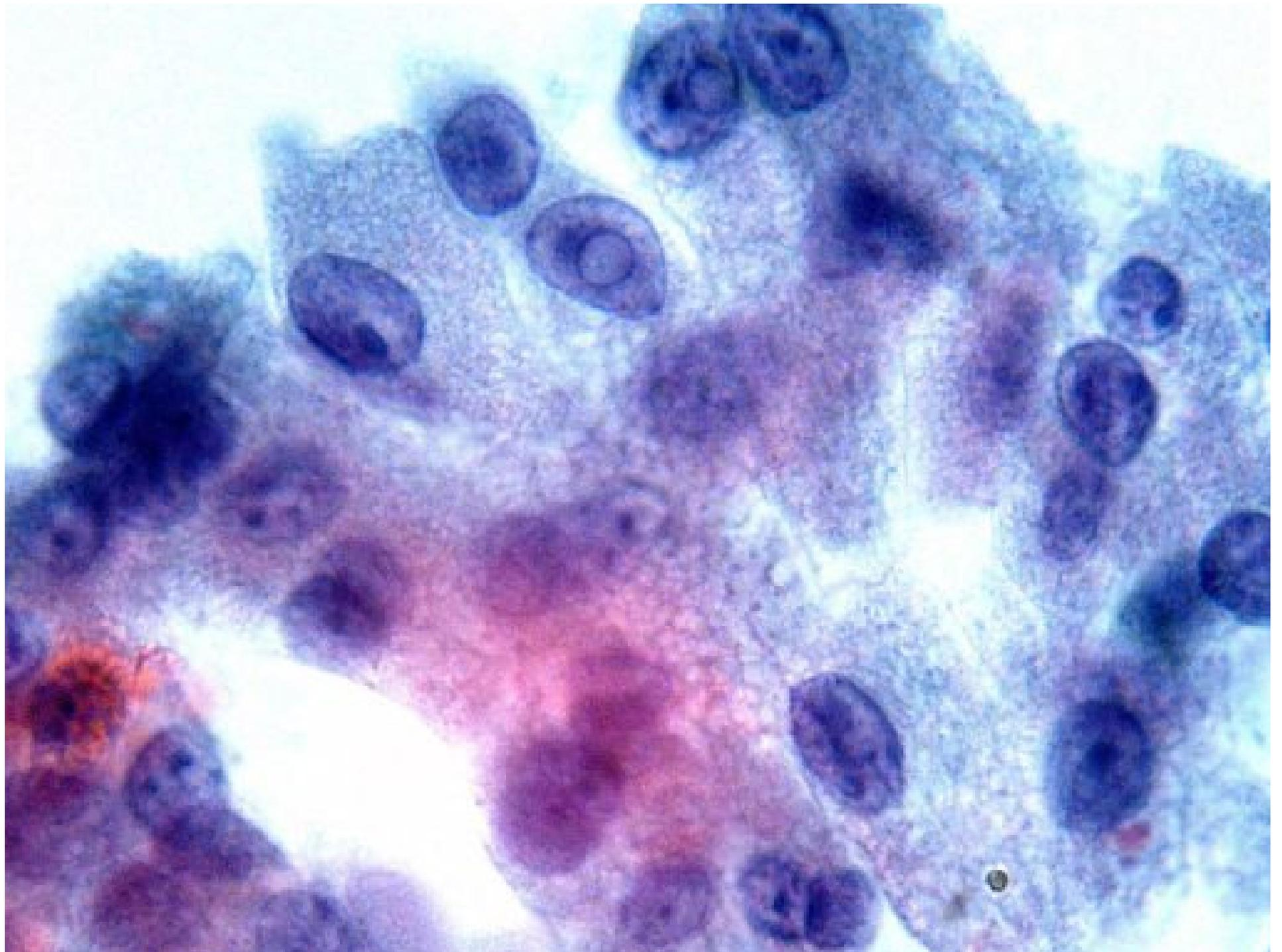

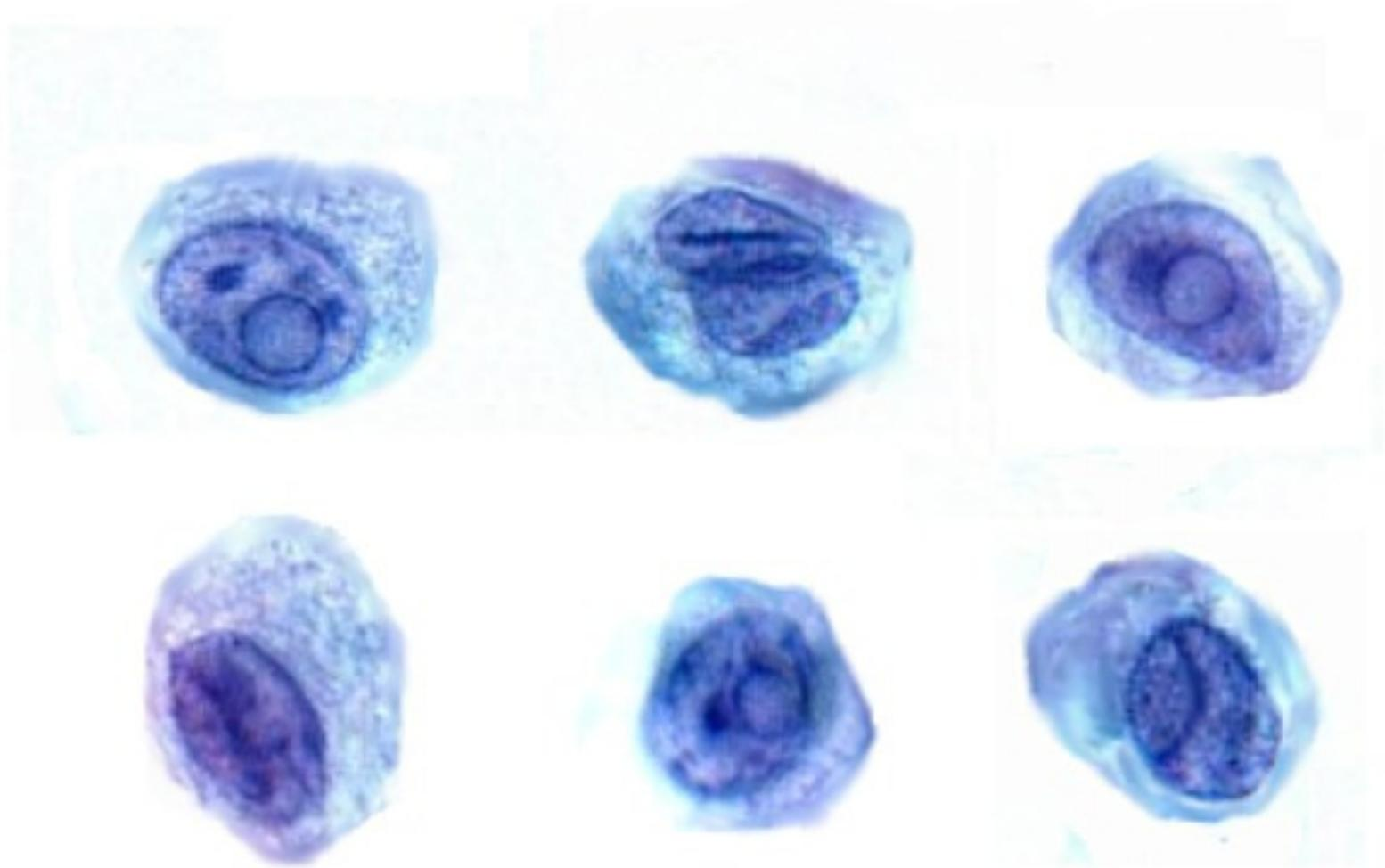

Qual é o diagnóstico?

# Caso do Mês

---

A Sociedade Brasileira de Patologia agradece a  
sua participação

