**Mariangela Marques**  
**Depto Patologia**  
**FM Botucatu - UNESP**

# HISTORIA CLINICA

- Sexo feminino, 68 anos com lesão pigmentada plantar há um ano, plana, medindo cerca de 1cm. Crescimento lento.



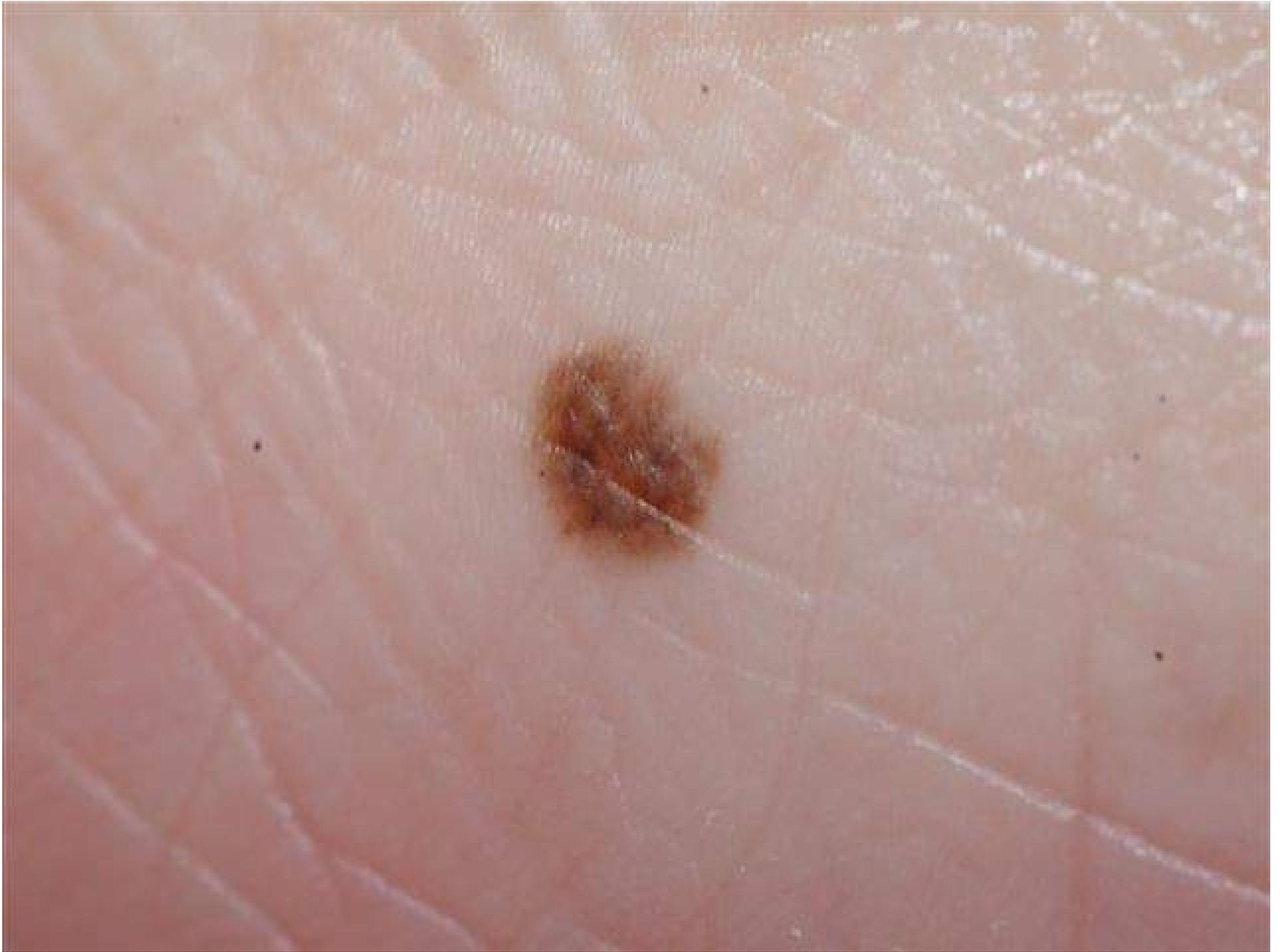

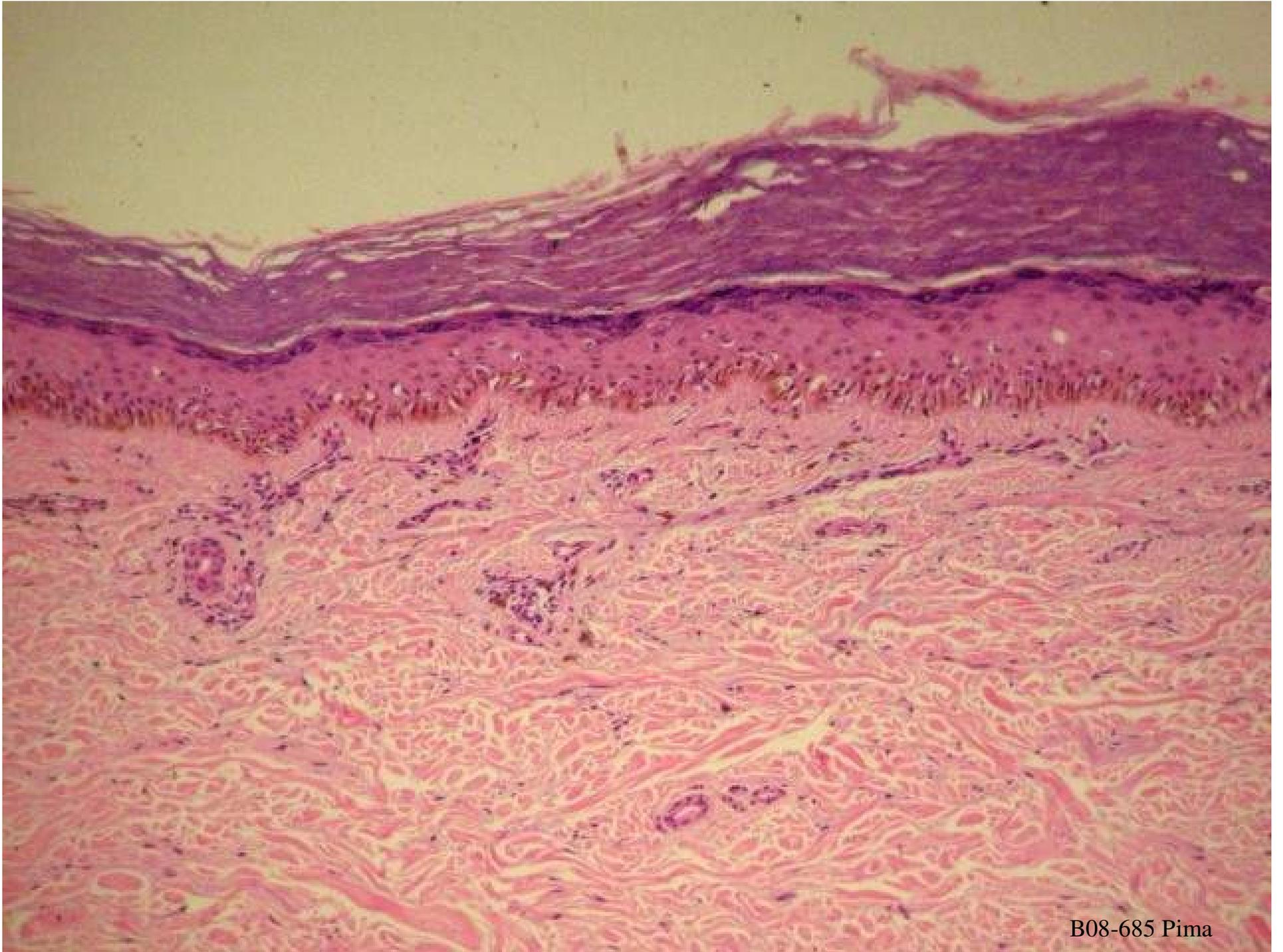

B08-685 Pima



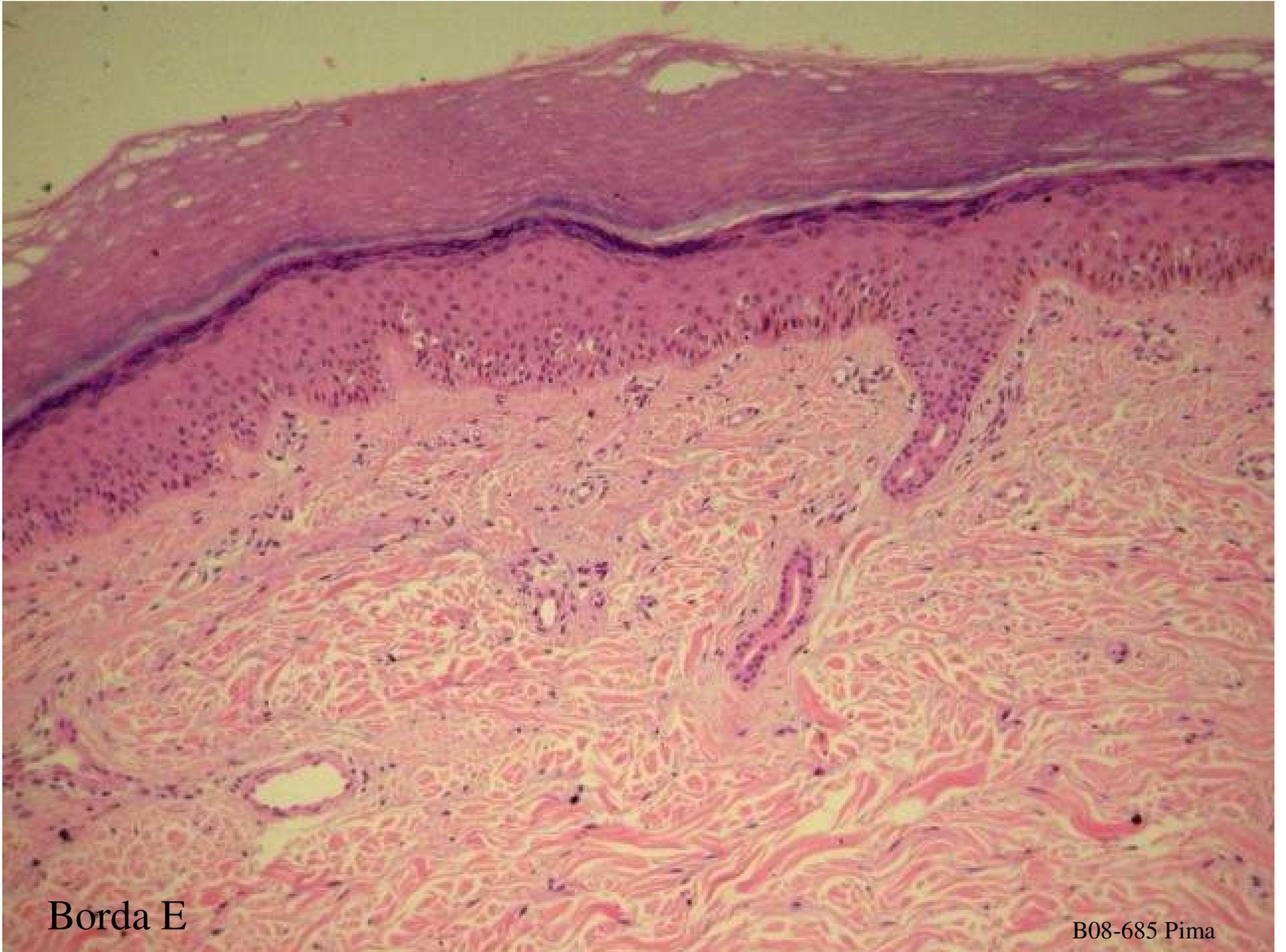

Borda E

B08-685 Pima

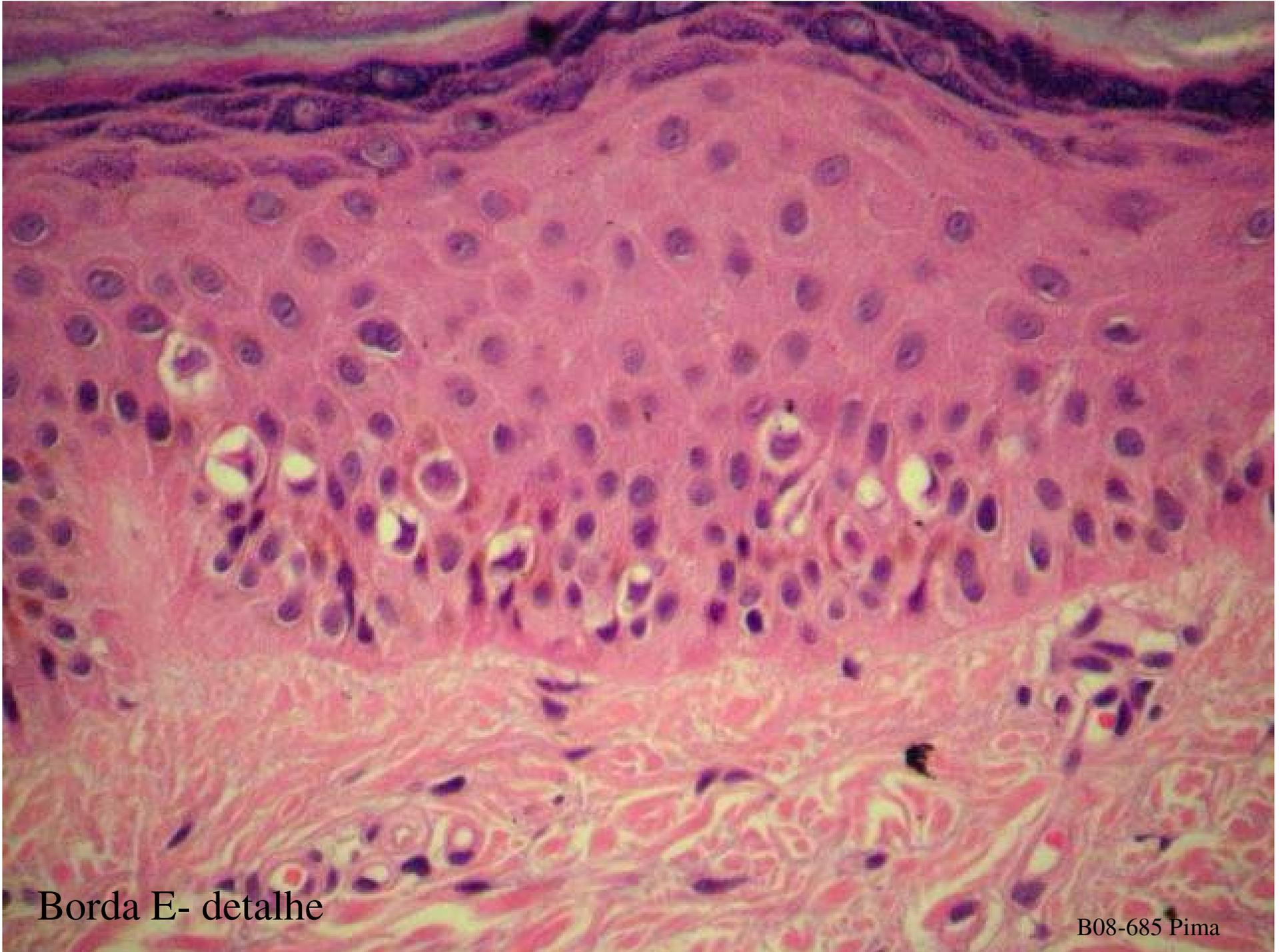

Borda E- detalhe

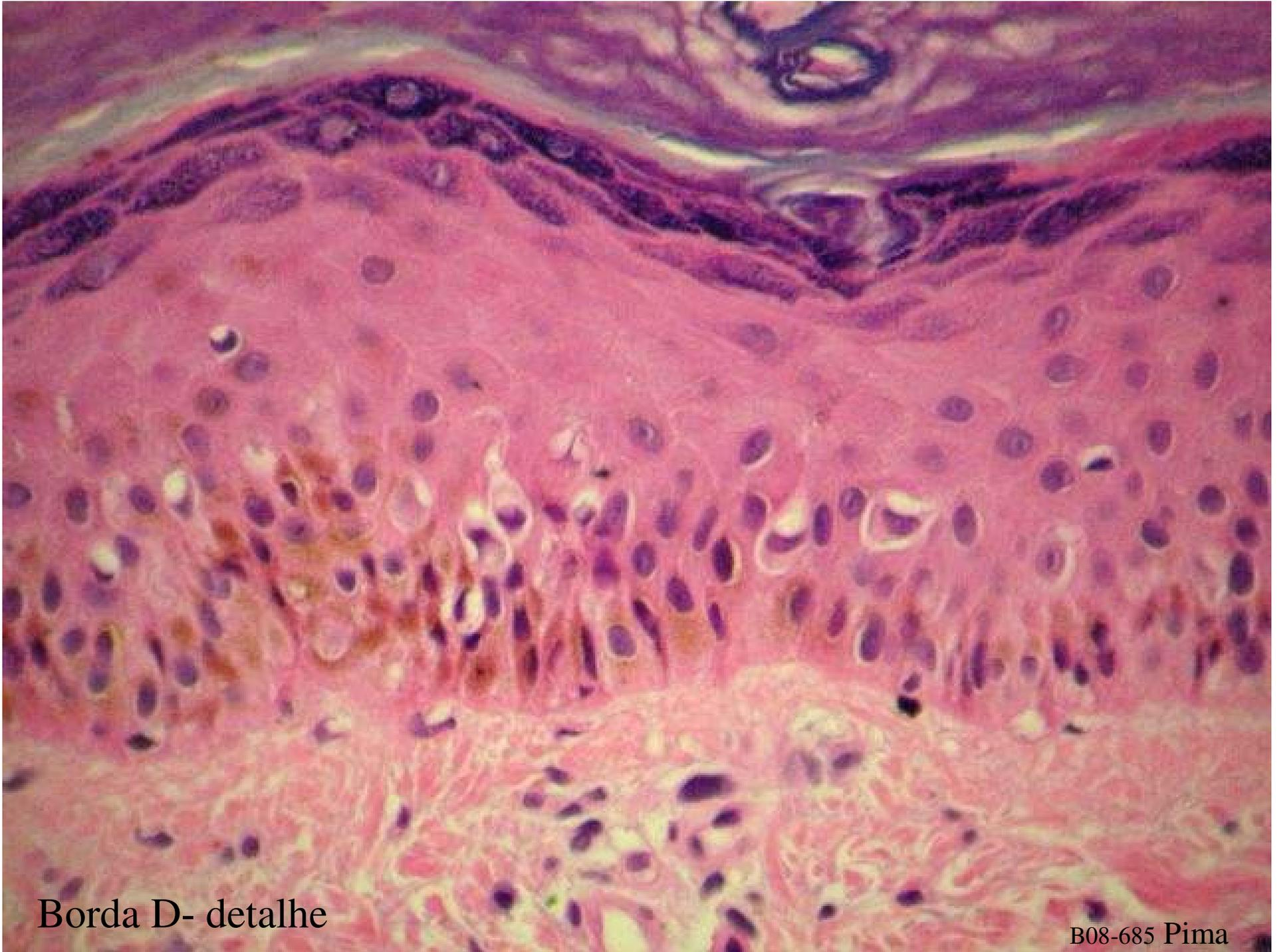

Borda D- detalhe



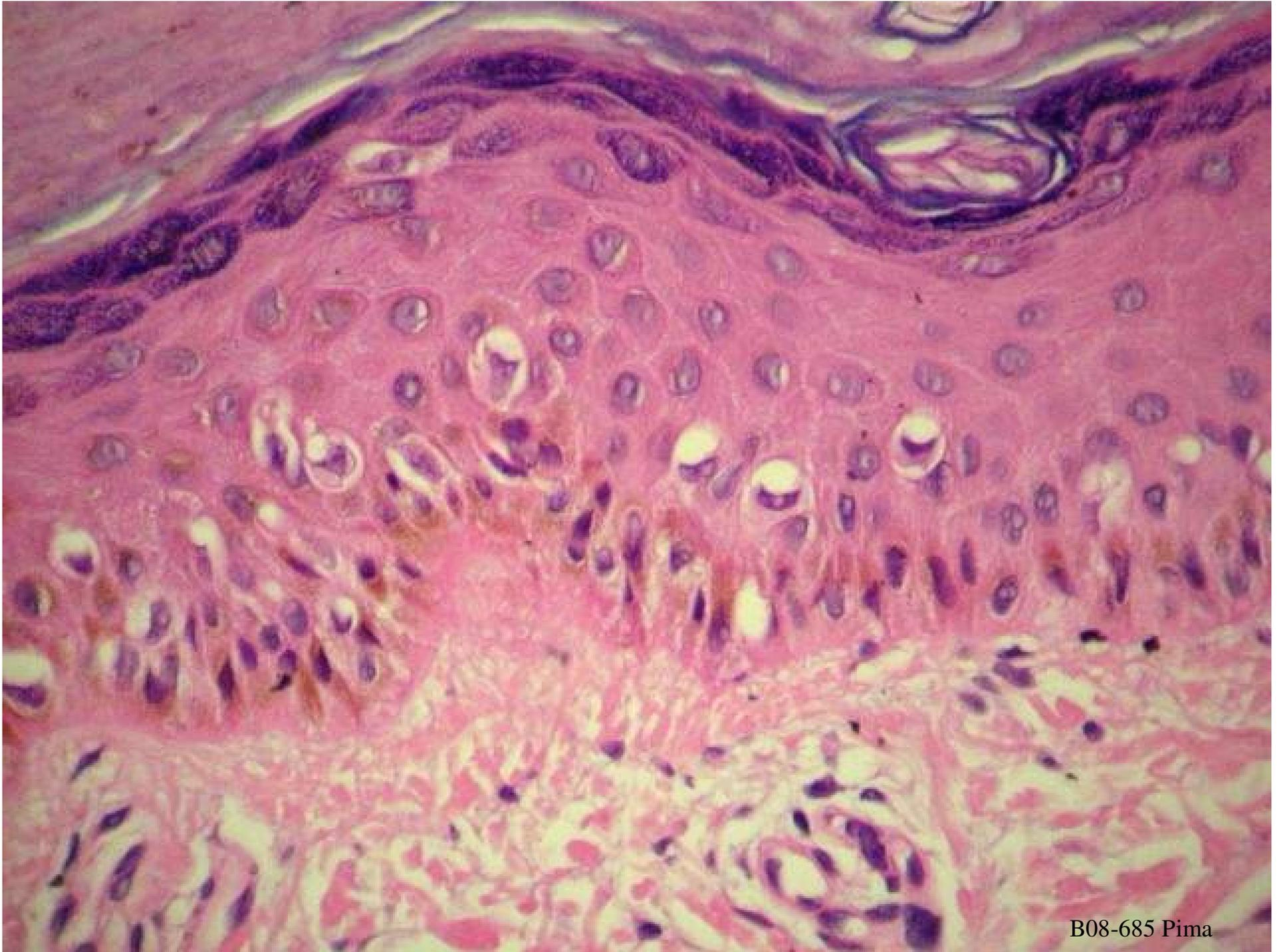

B08-685 Pima



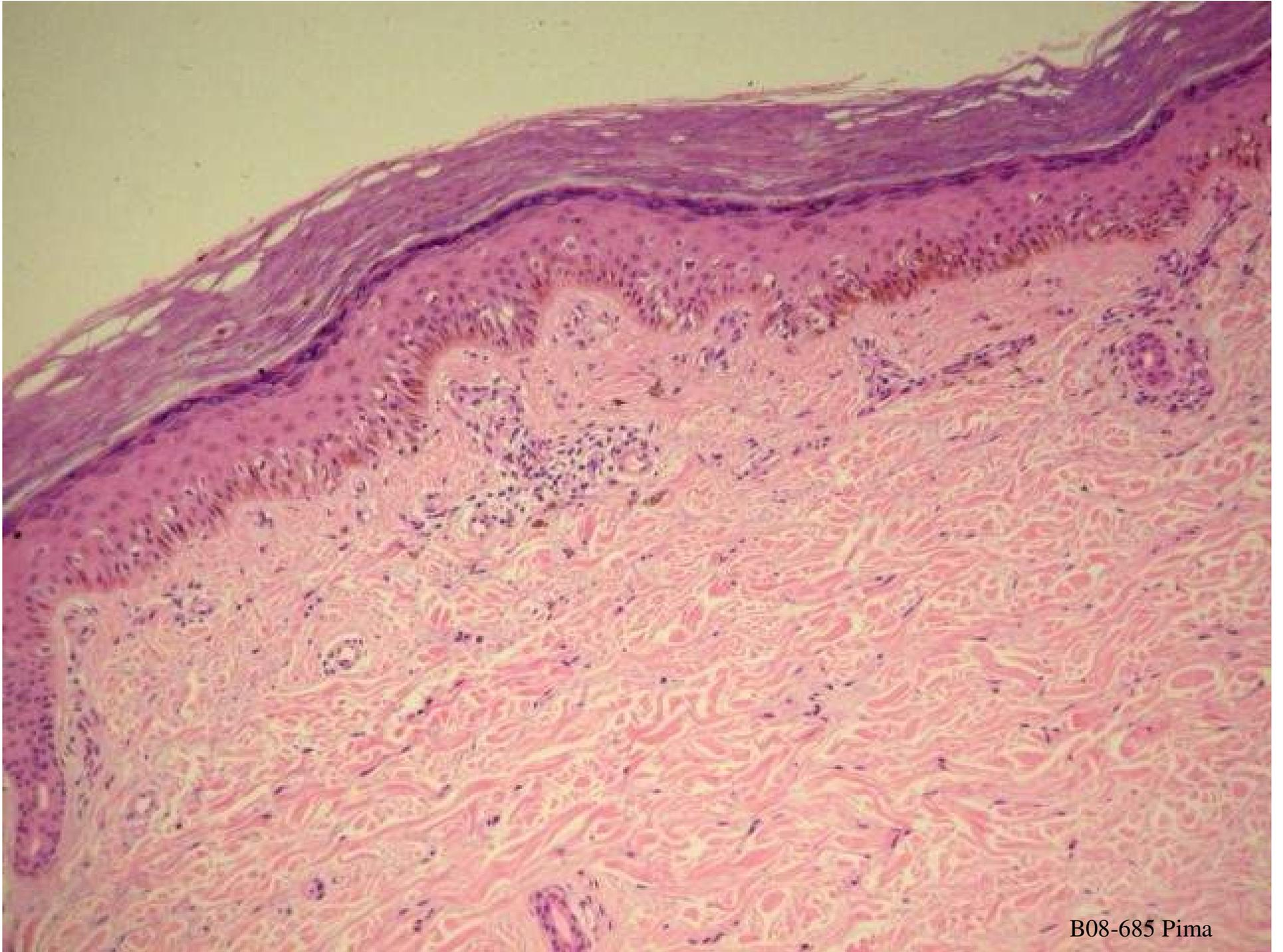

B08-685 Pima



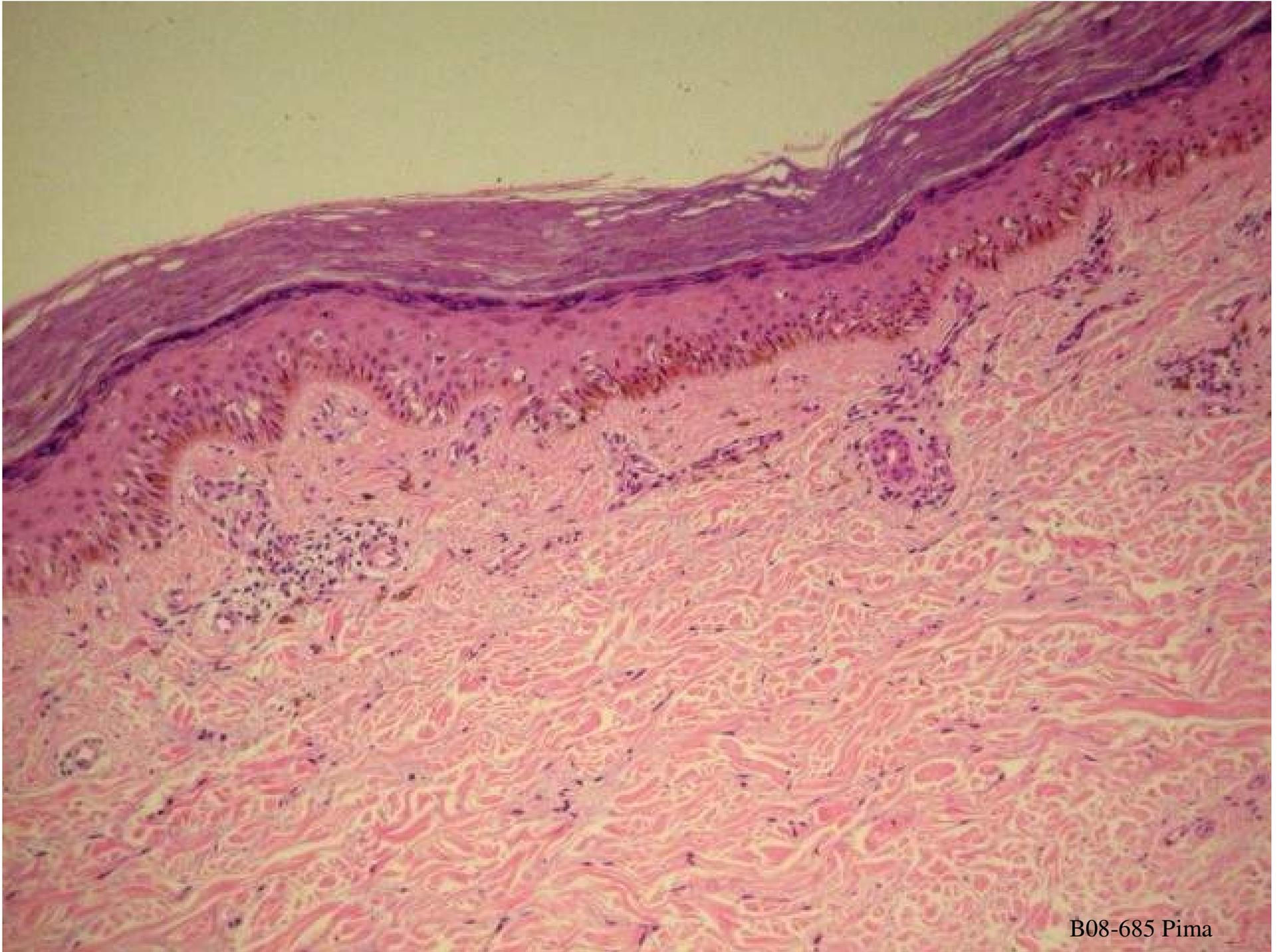

B08-685 Pima



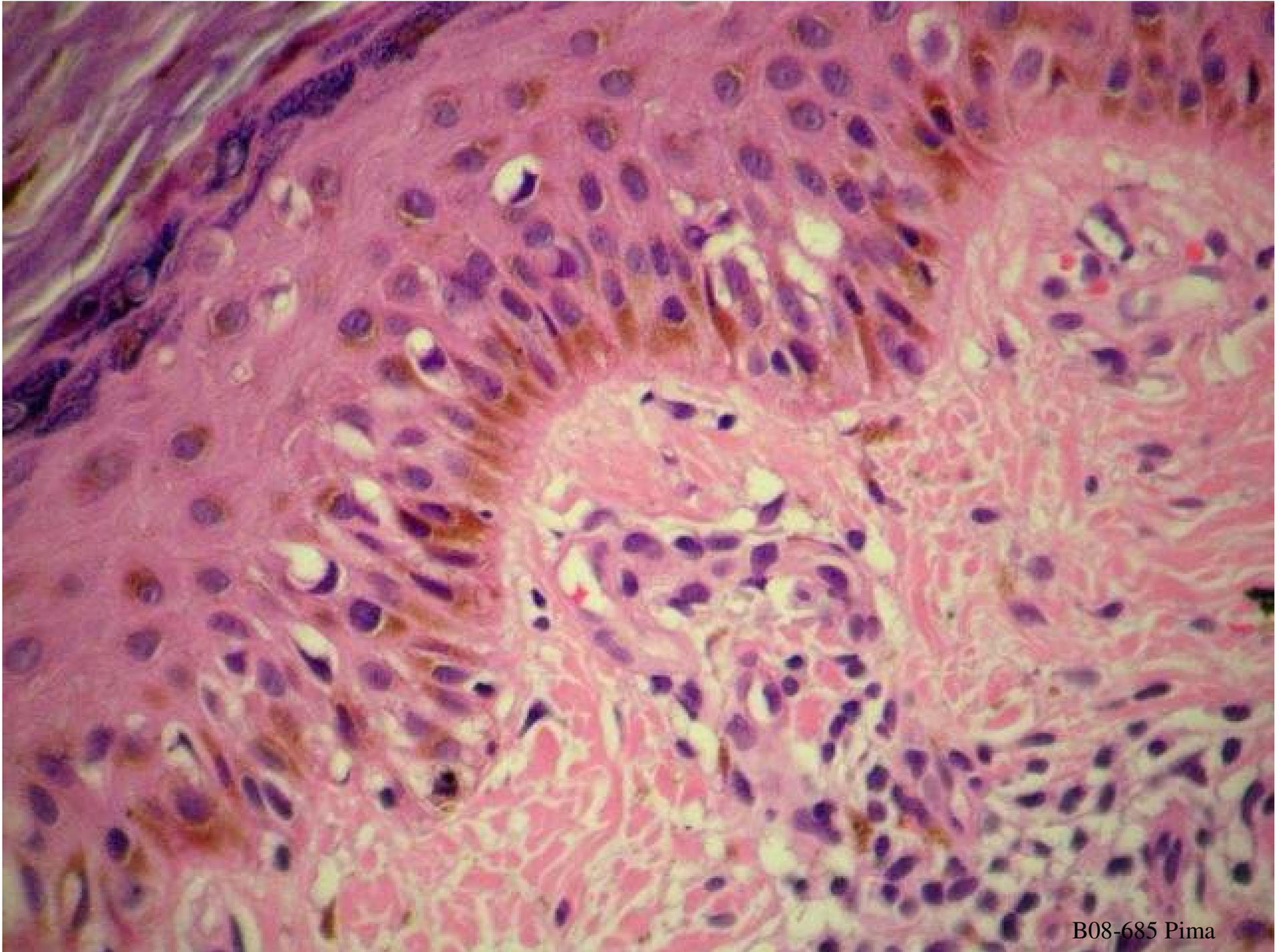

B08-685 Pima

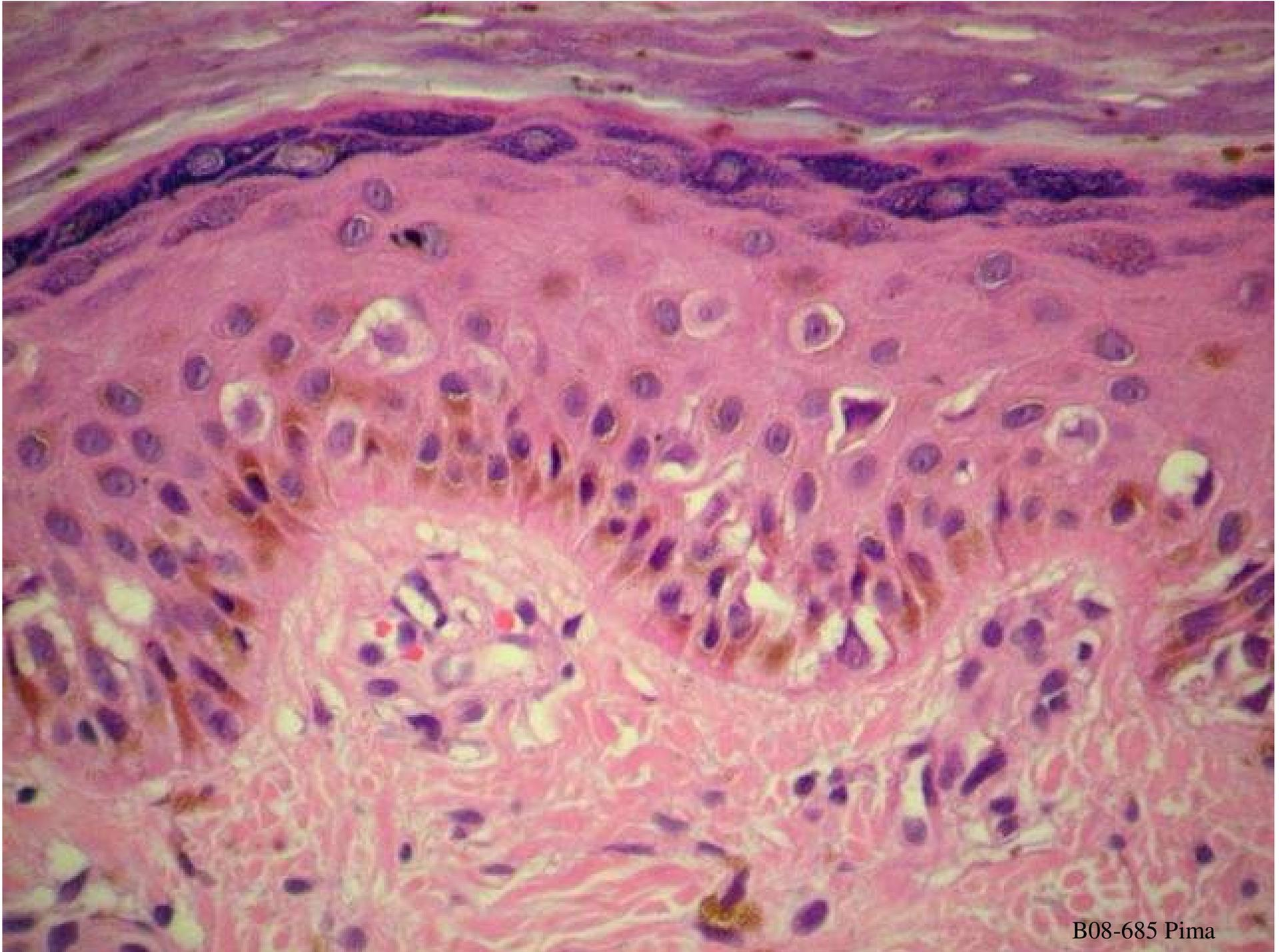

B08-685 Pima



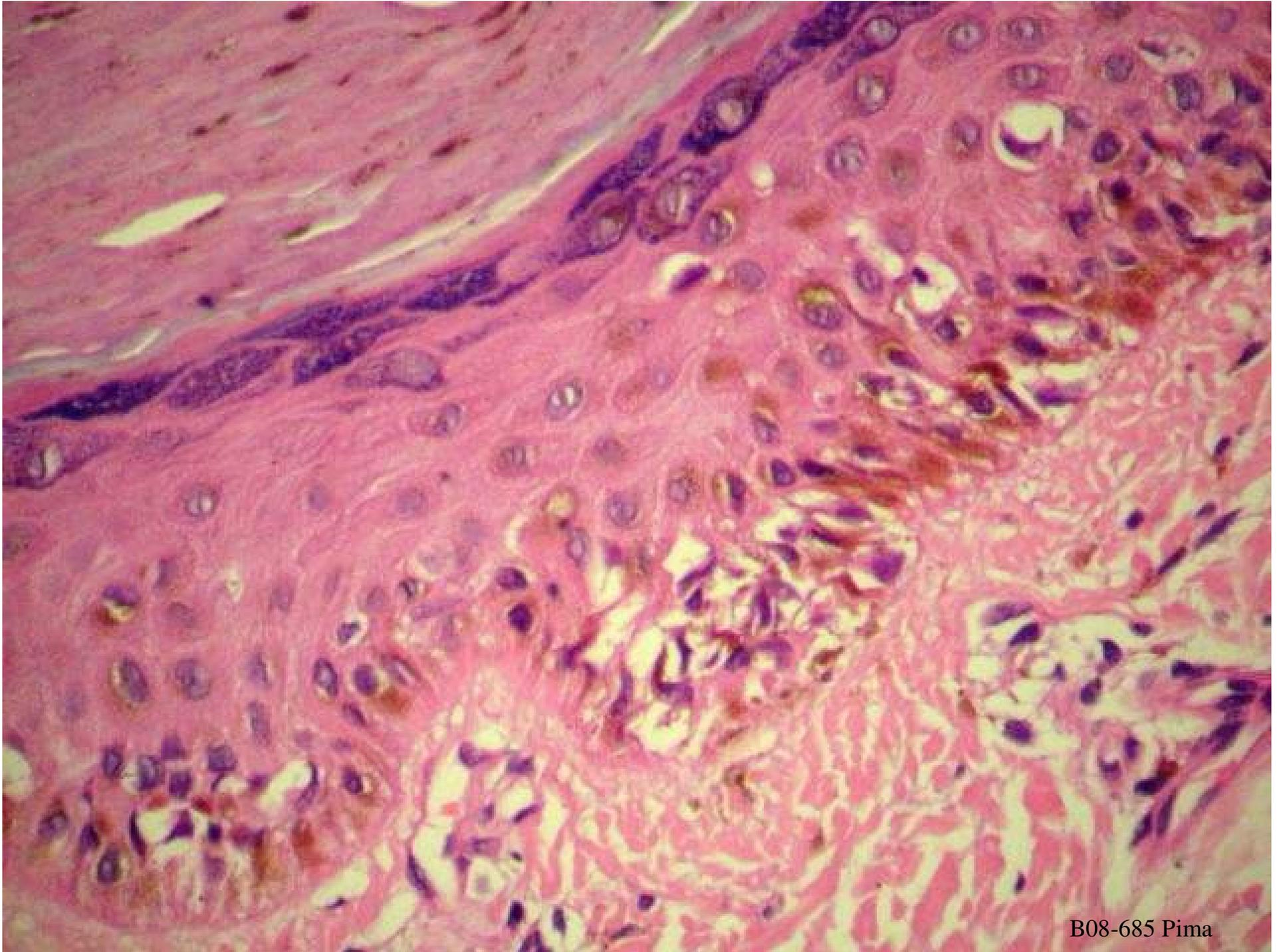

B08-685 Pima





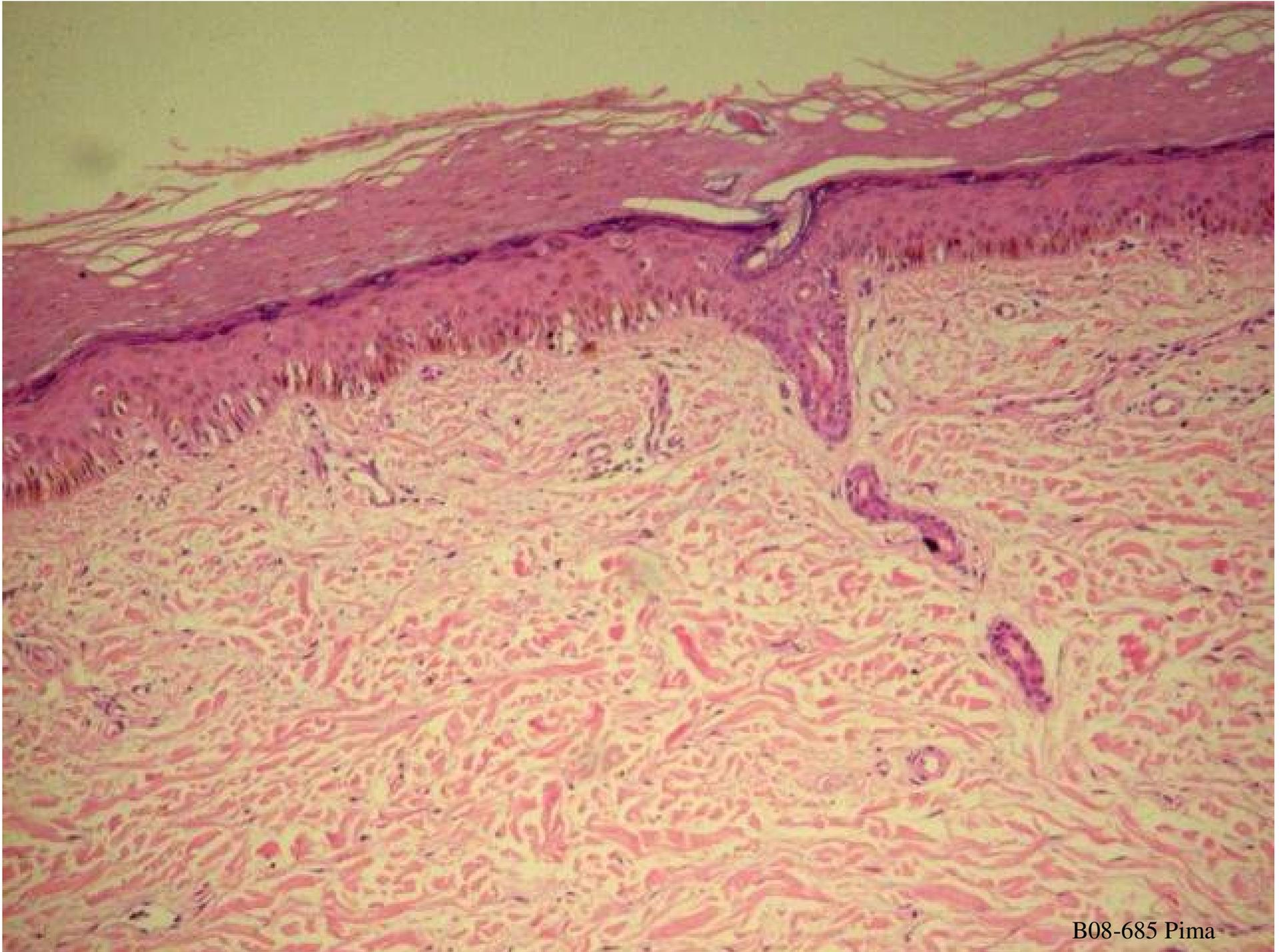

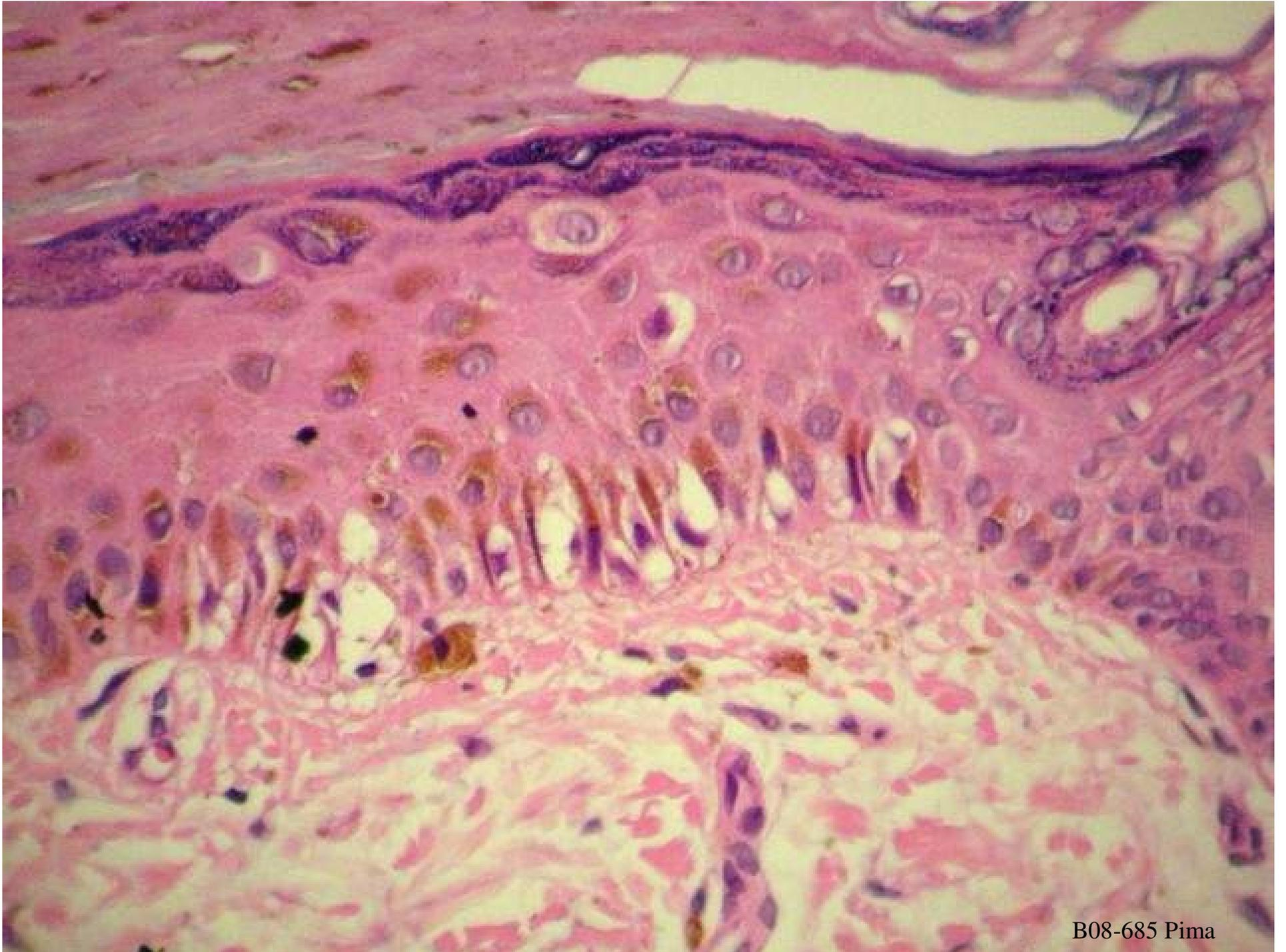

B08-685 Pima

Qual é o diagnóstico?



# Sociedade Brasileira de Patologia

Agradecemos  
a sua  
participação!

