# CASO DO MÊS SBP

---

Isabela Conde Watanabe  
Salomão e Zoppi Medicina Diagnóstica

# HISTÓRIA CLÍNICA

---

- Paciente sexo masculino, 51 anos
- Tumoração de partes moles em região glútea esquerda
- Multinodular, consistência firme-elástica









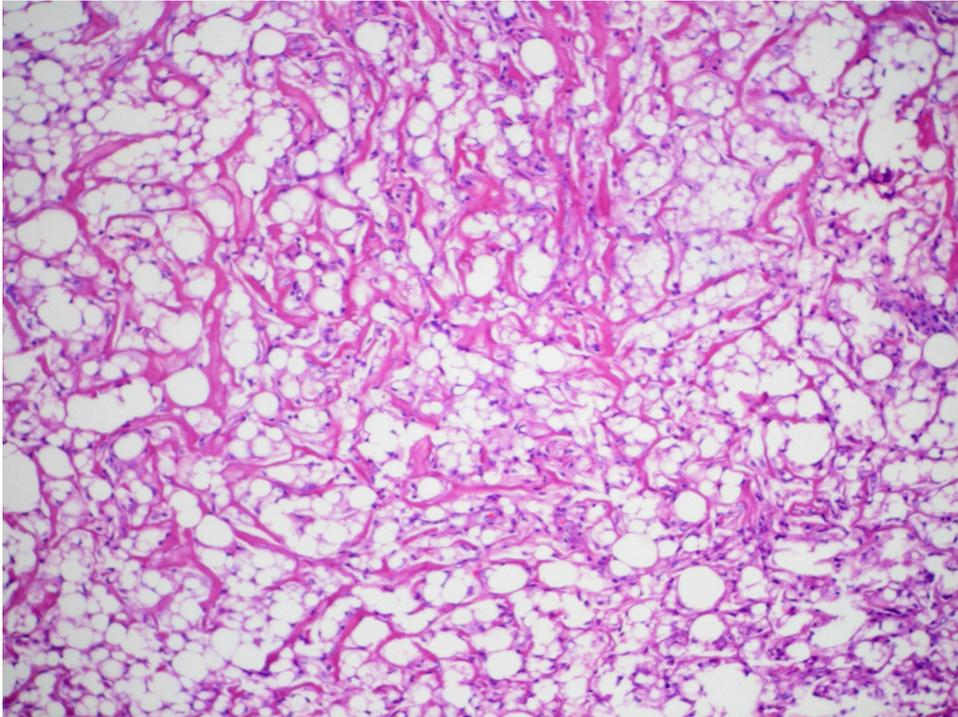

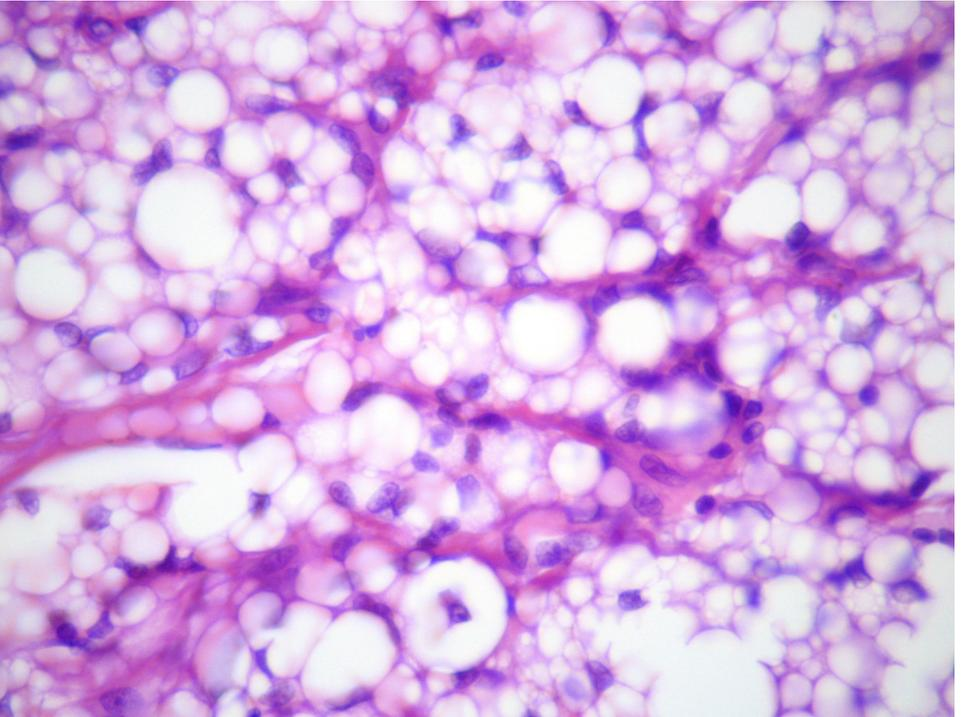

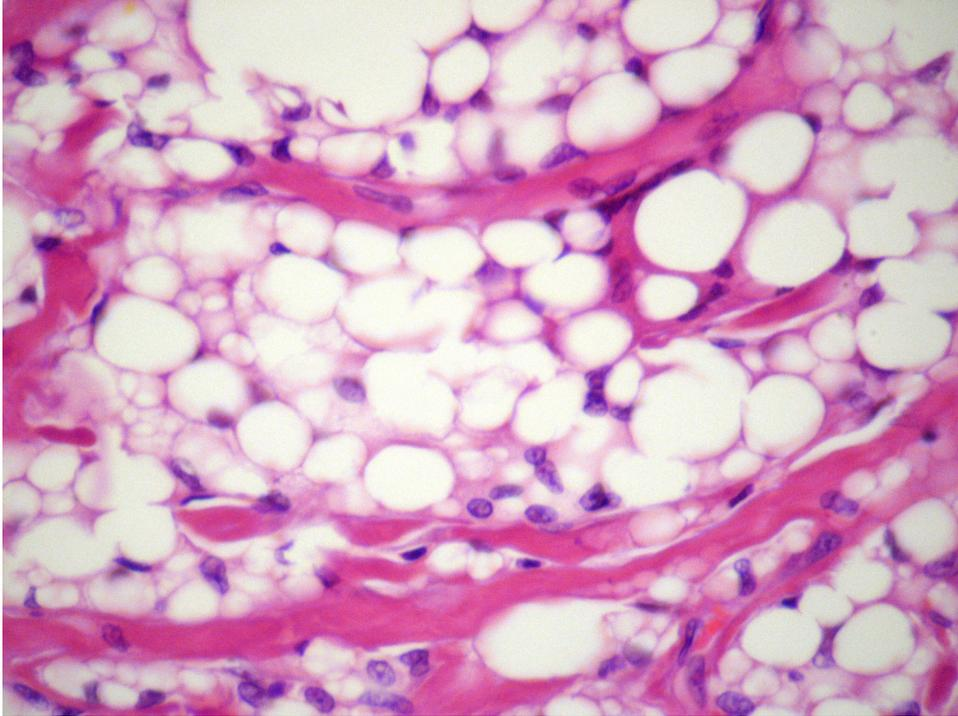

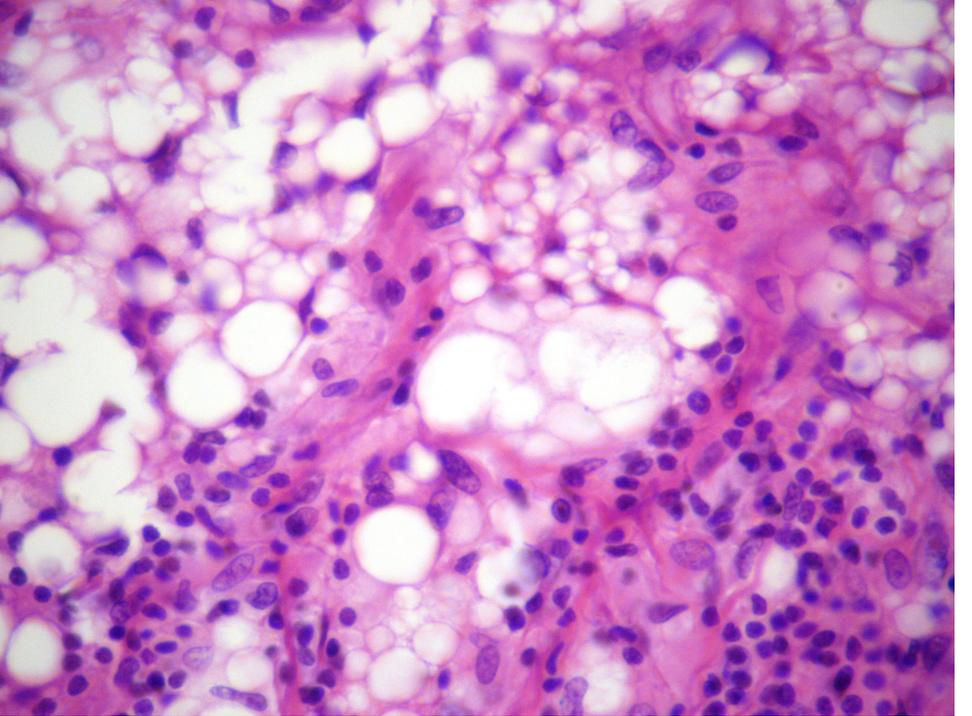

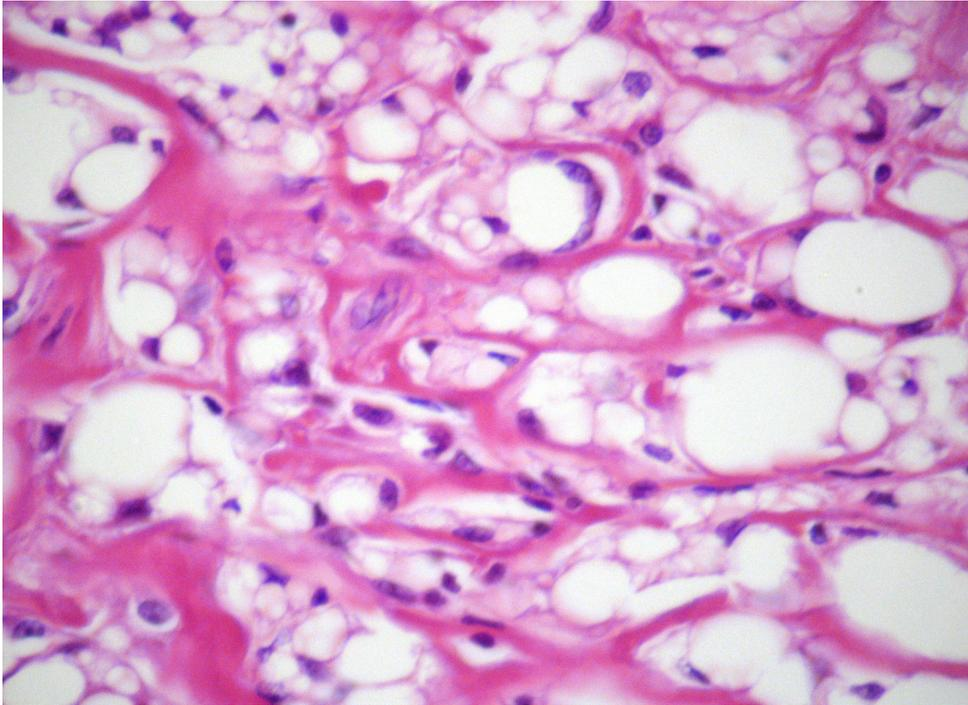

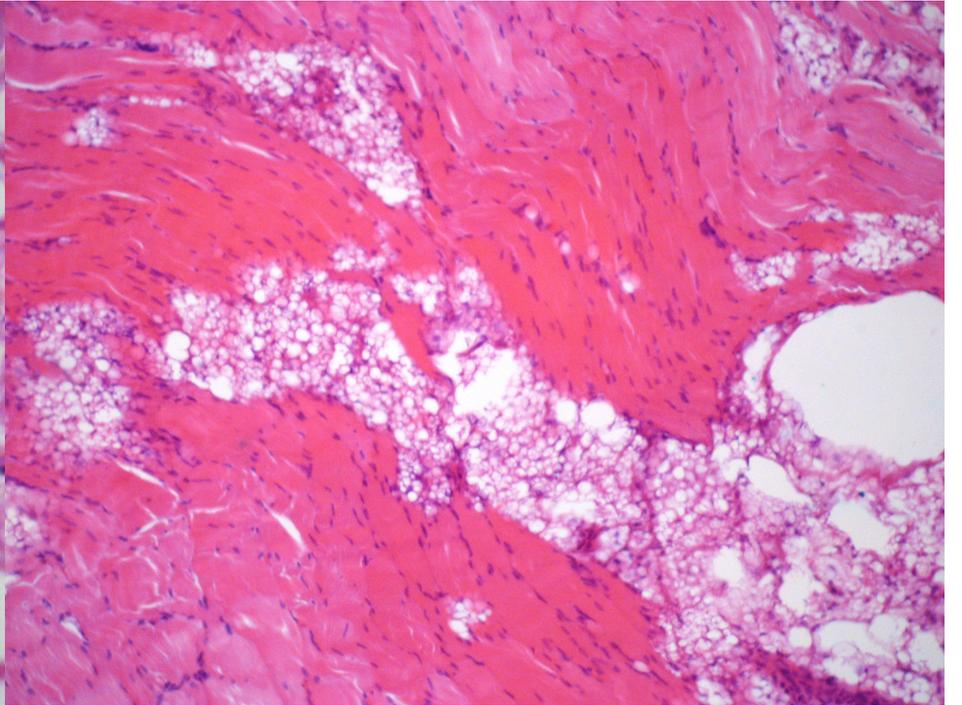

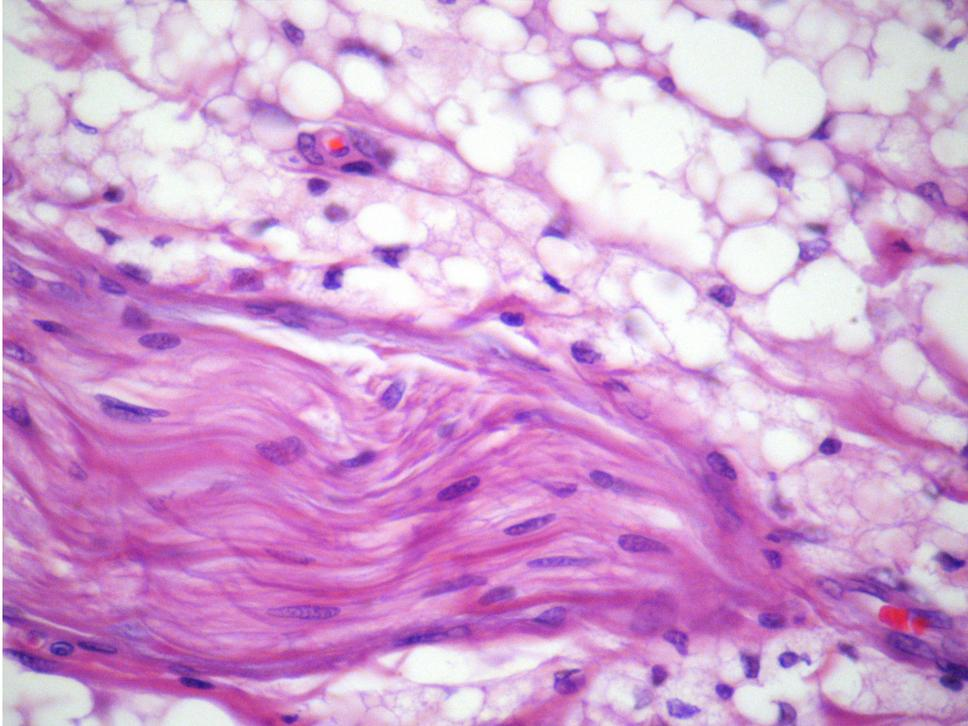

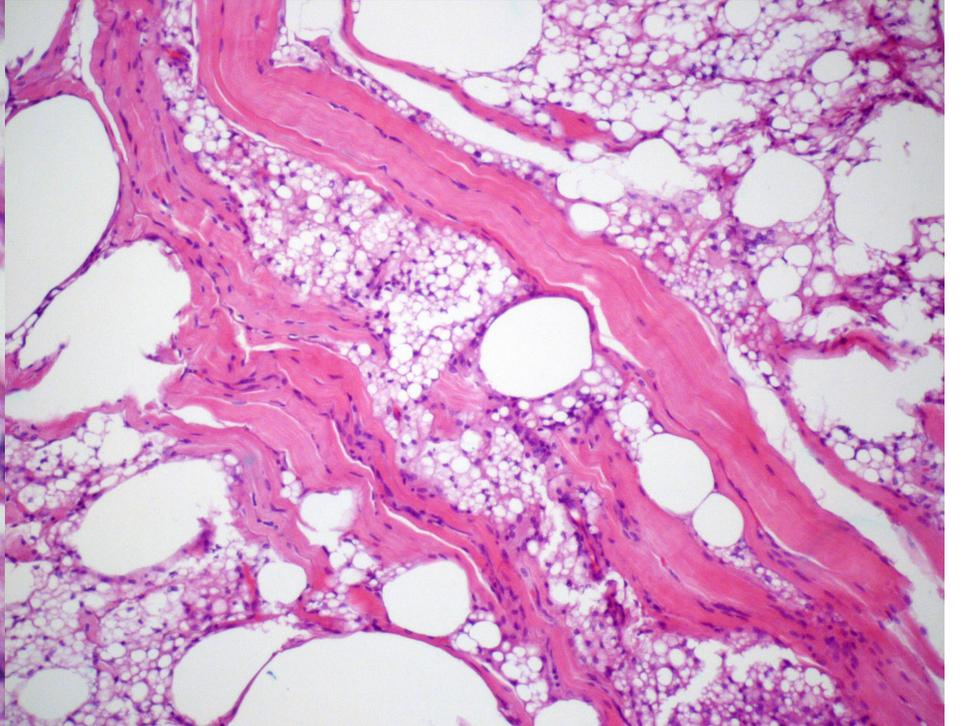

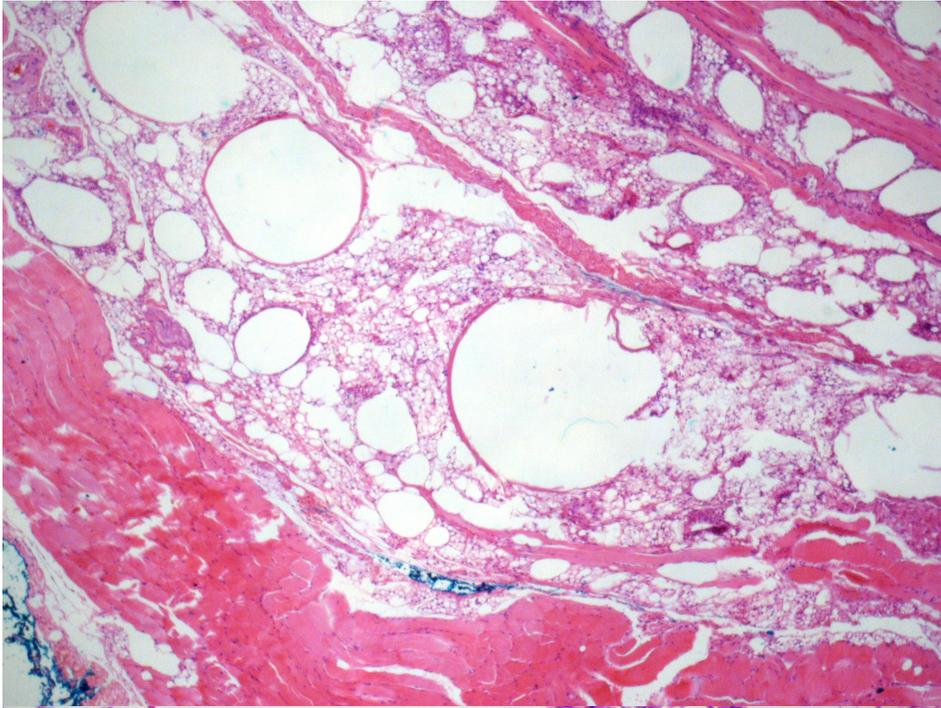

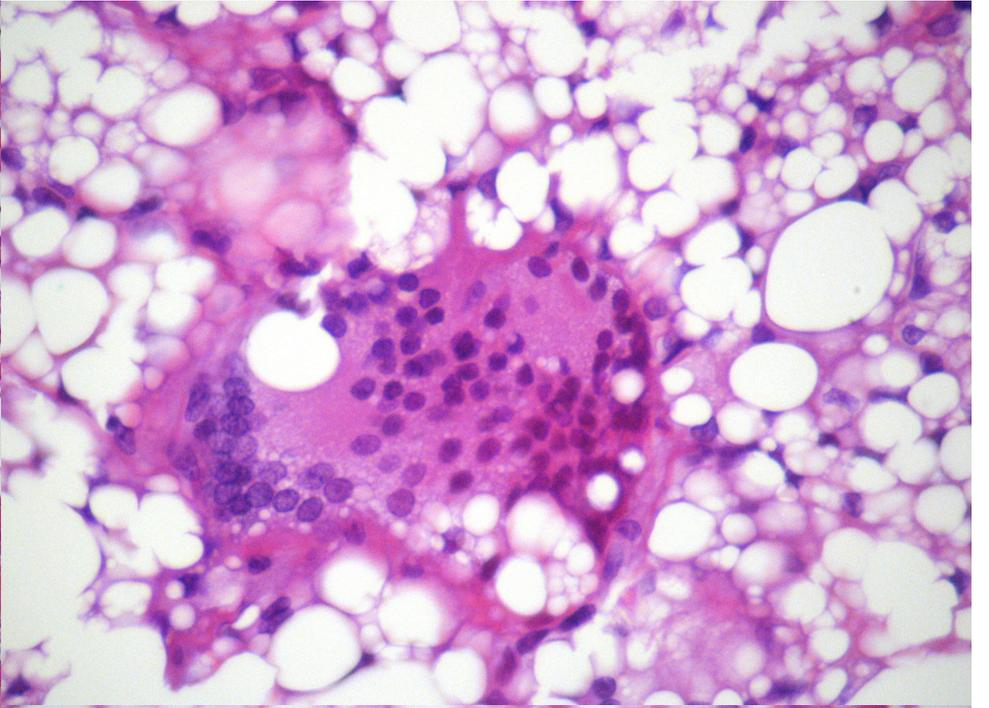

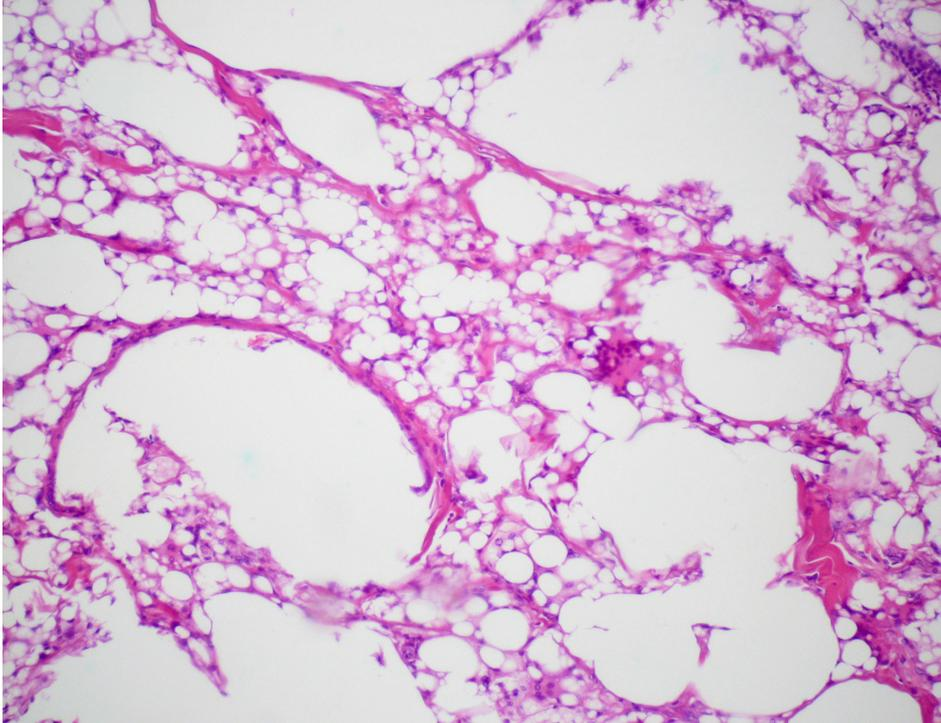

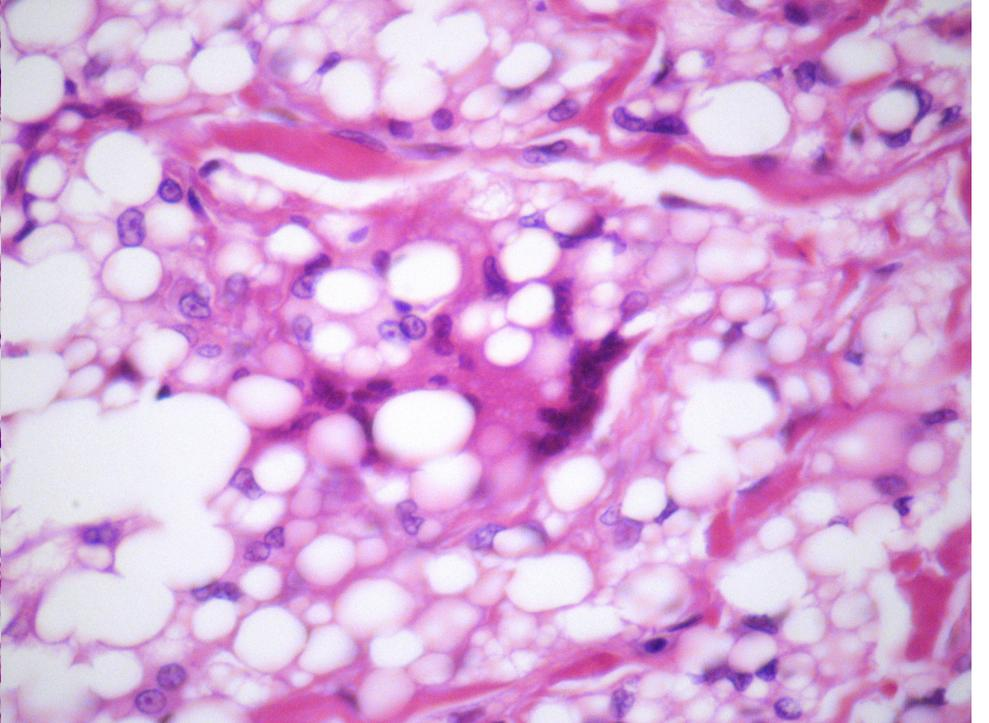

# Escolha o melhor diagnóstico

---

- Lipossarcoma
- Lipoblastoma
- Hibernoma
- Granuloma de silicone

# CASO DO MÊS

---



Muito  
obrigado  
por  
participar.