

CASO DO MÊS SBP

Dr Marco Antônio Dias Filho
Laboratório Anatomia Patologia Diagnóstica – BH

História clínica

Paciente do sexo feminino, 66 anos, com dor e obstrução nasal.

Ao exame físico notou-se hipertrofia e espessamento dos cornetos nasais, assoalho e septo nasal.

Ausência de linfonodos palpáveis.

Material: mucosa naso-sinusal.

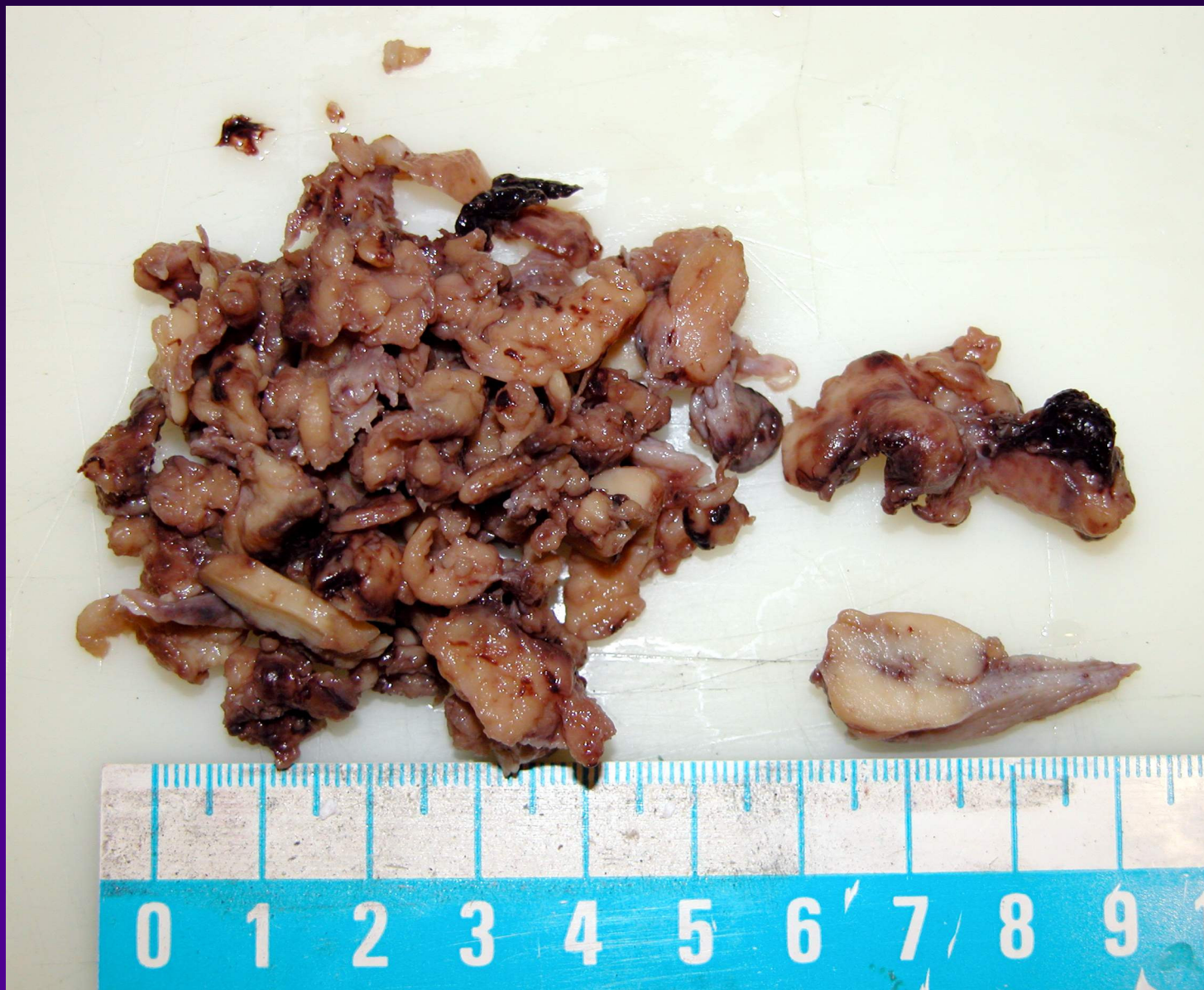

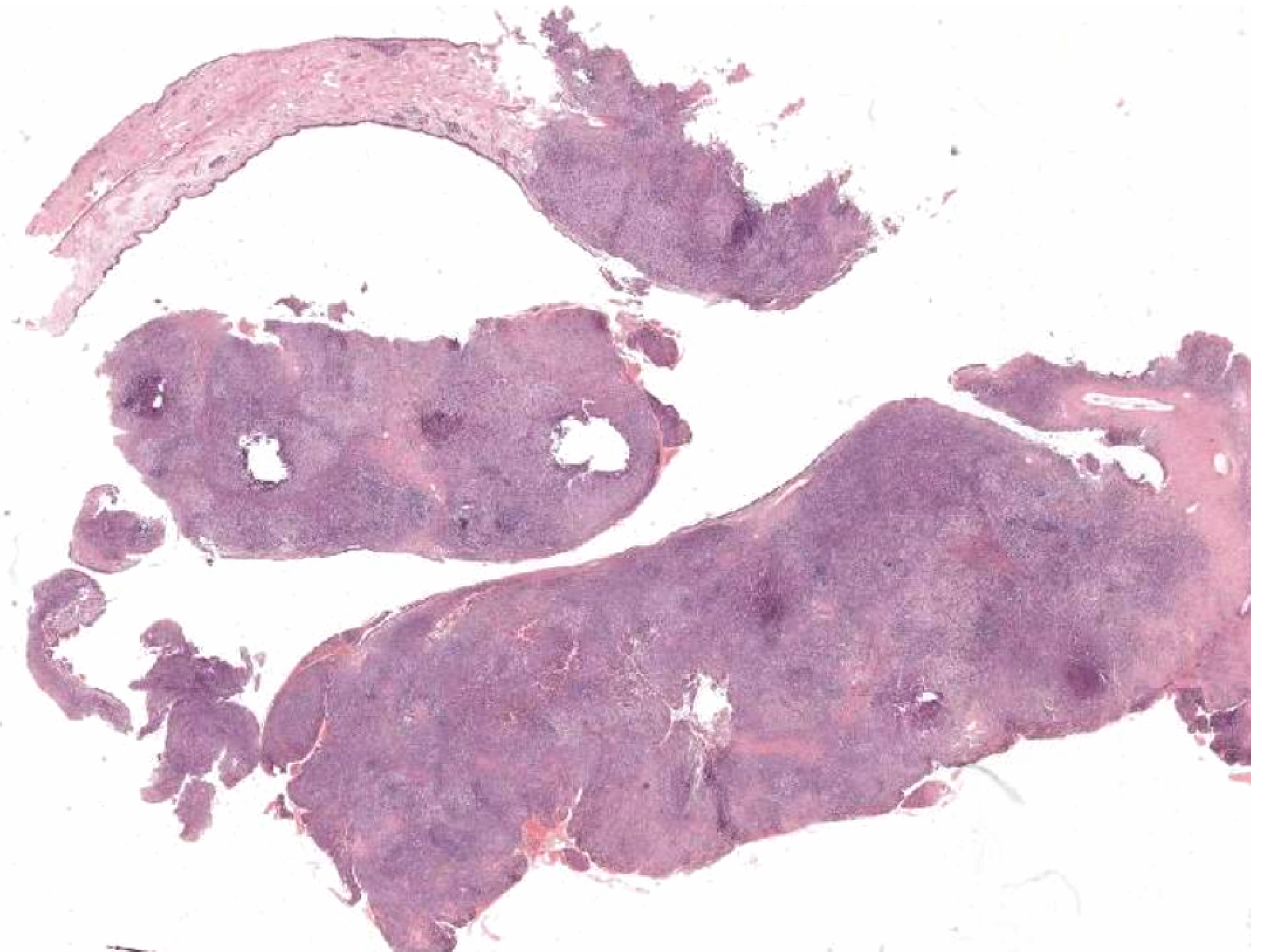

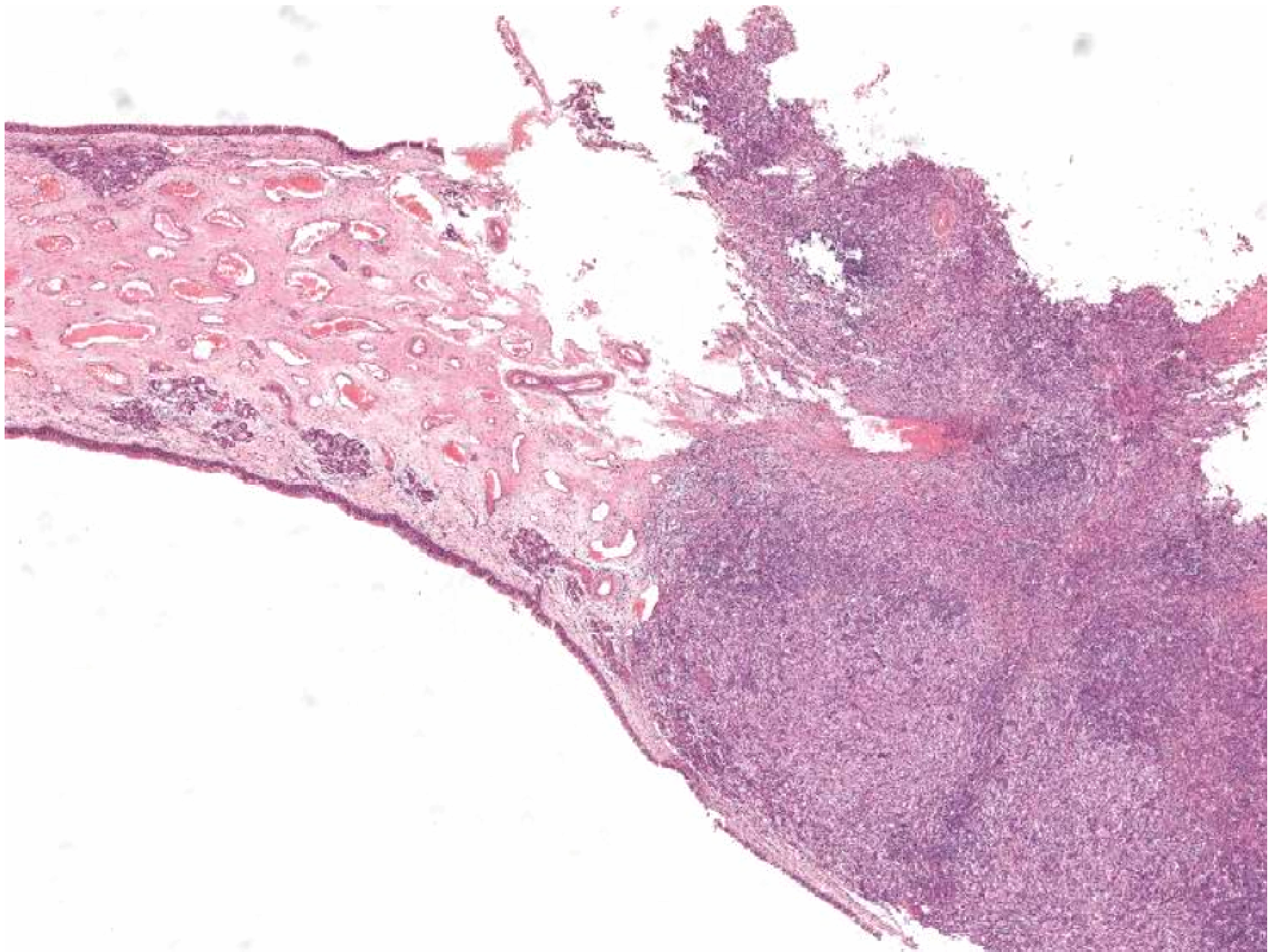

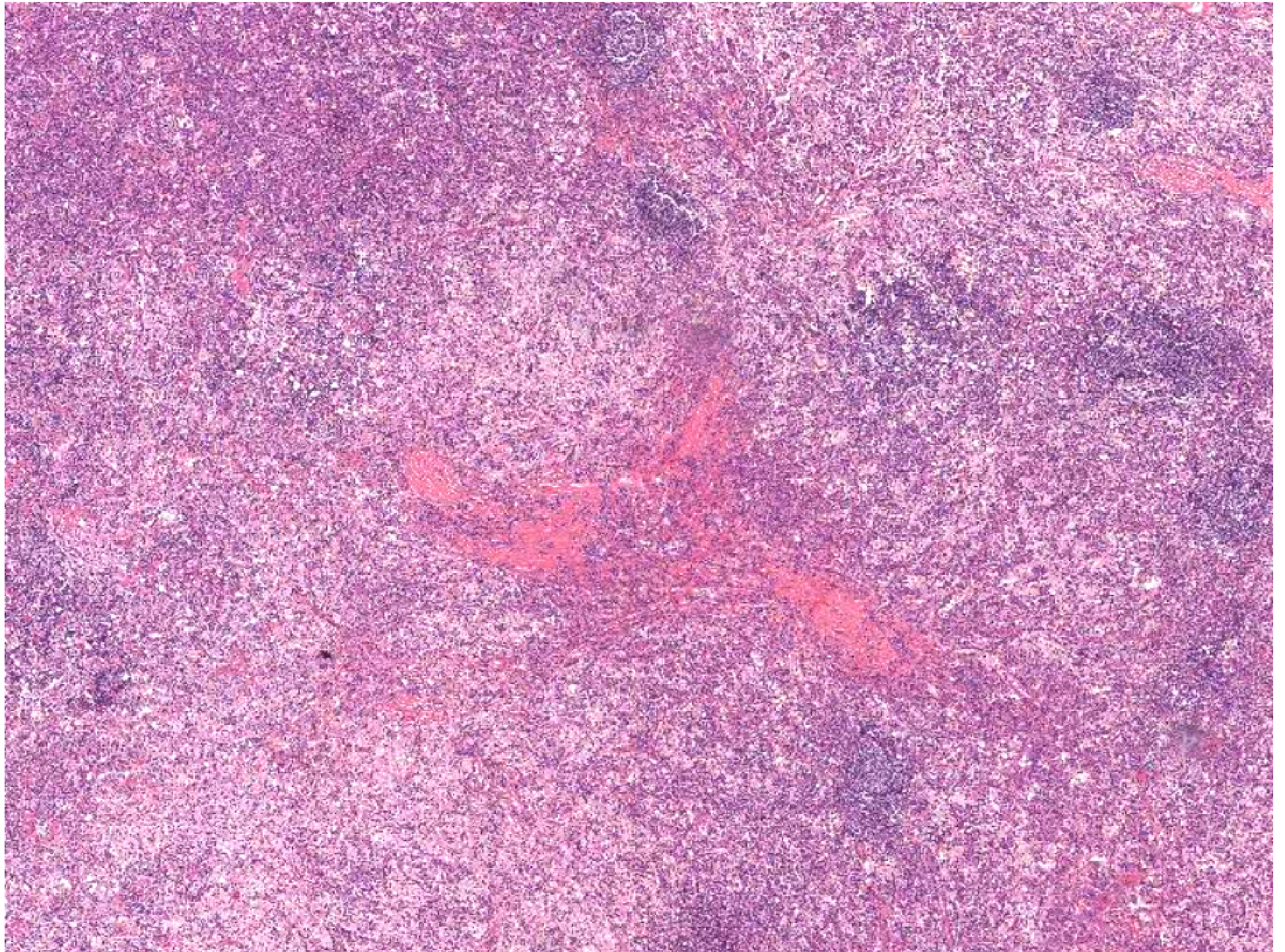

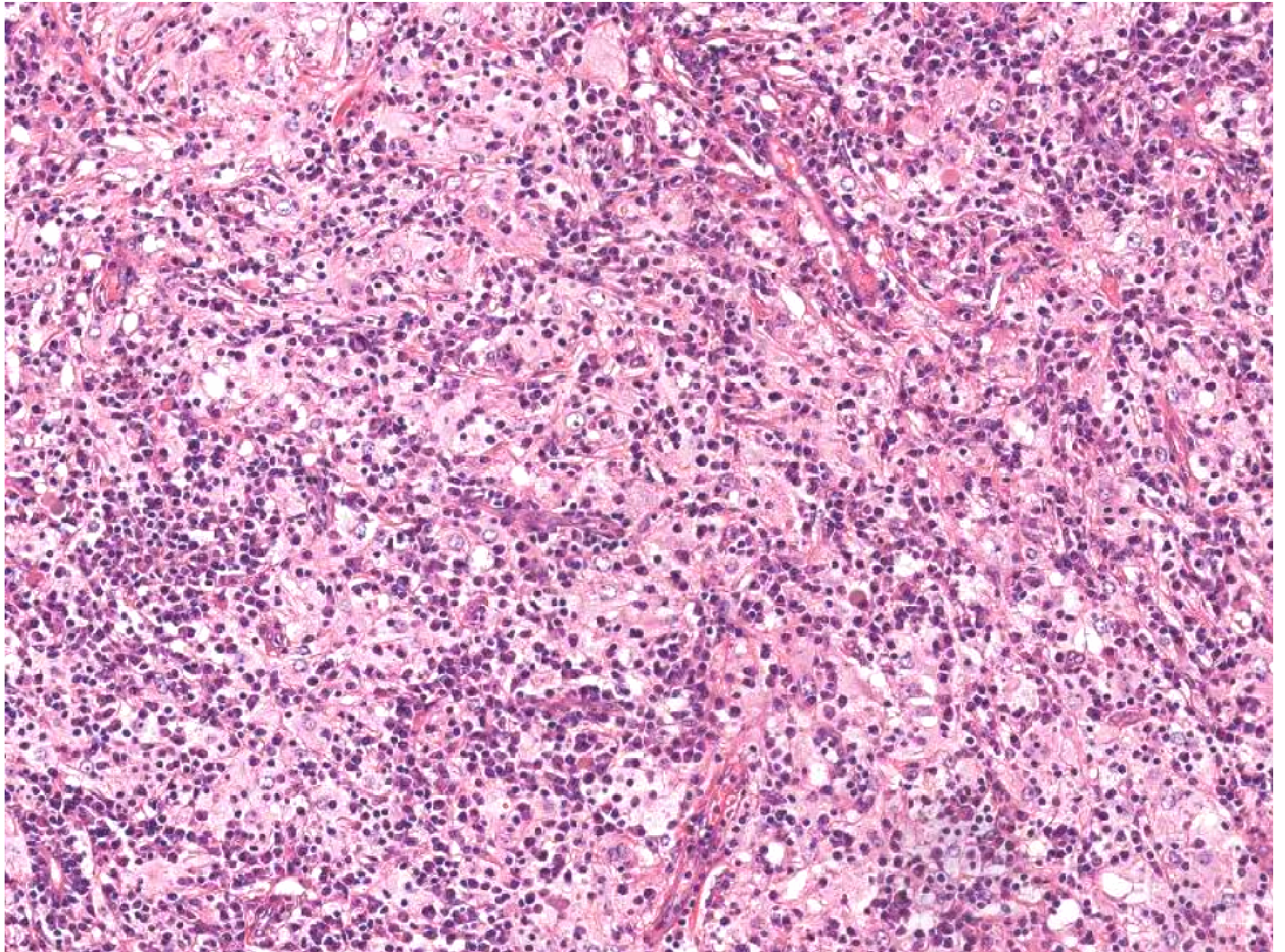

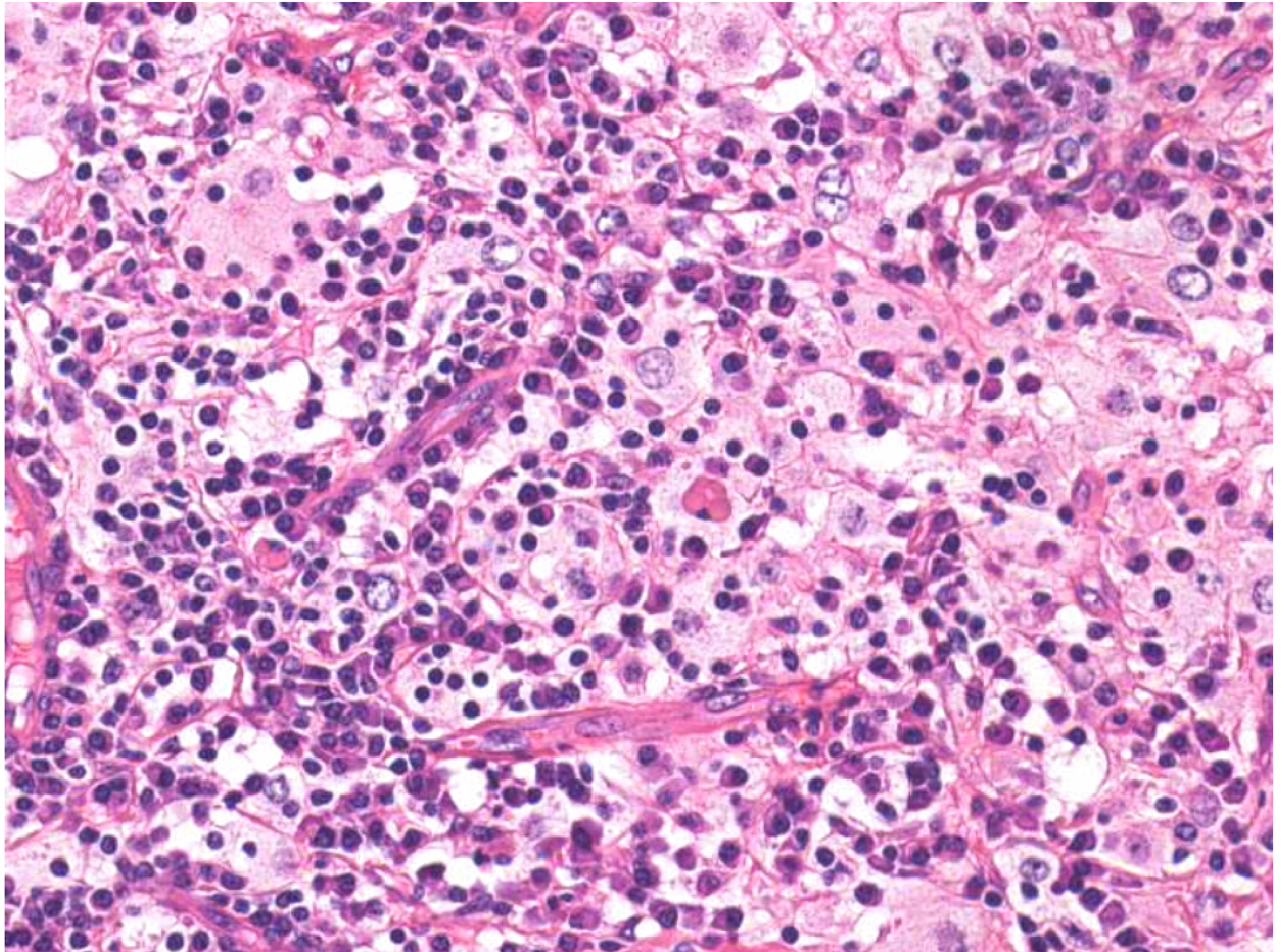

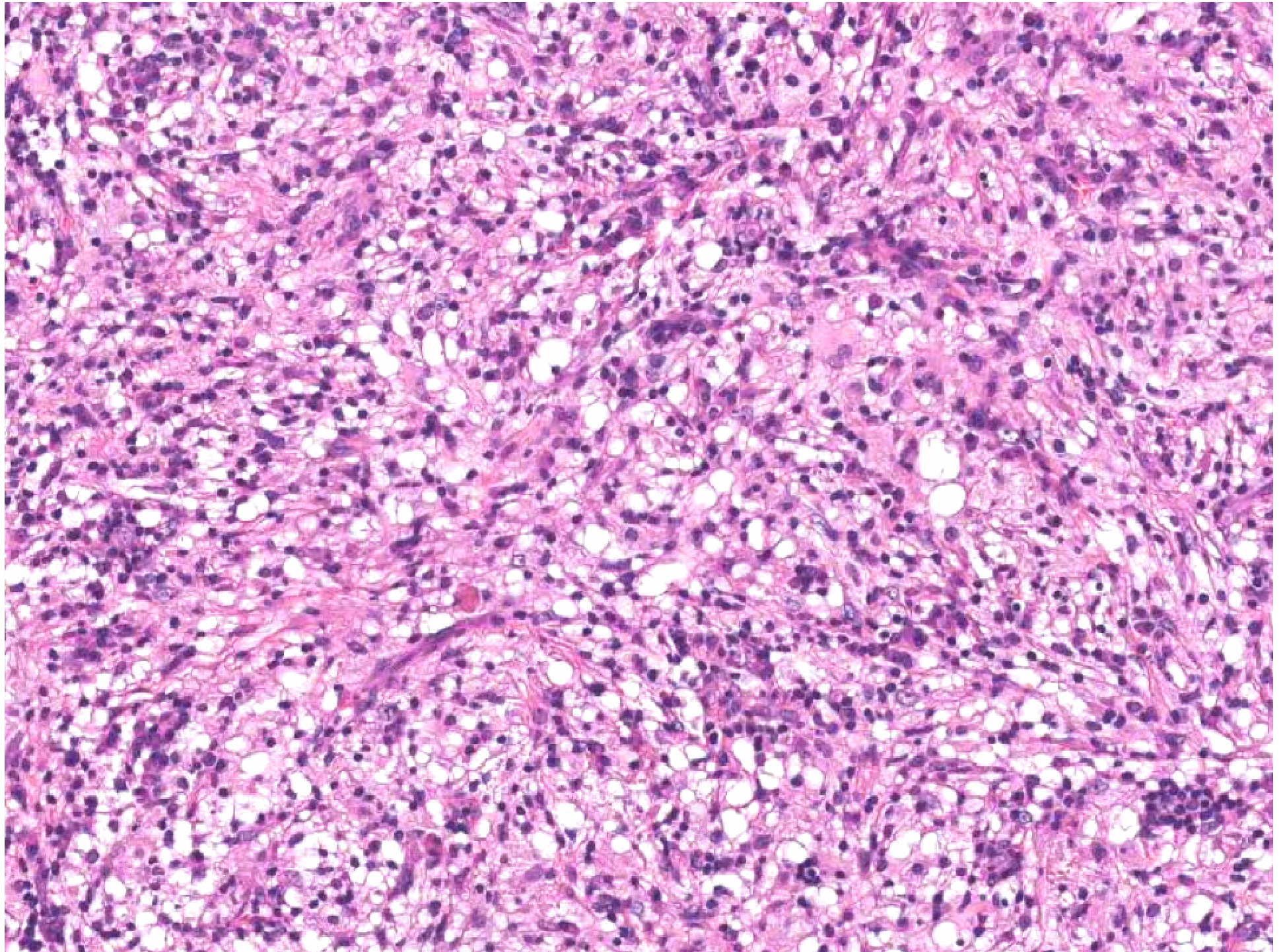

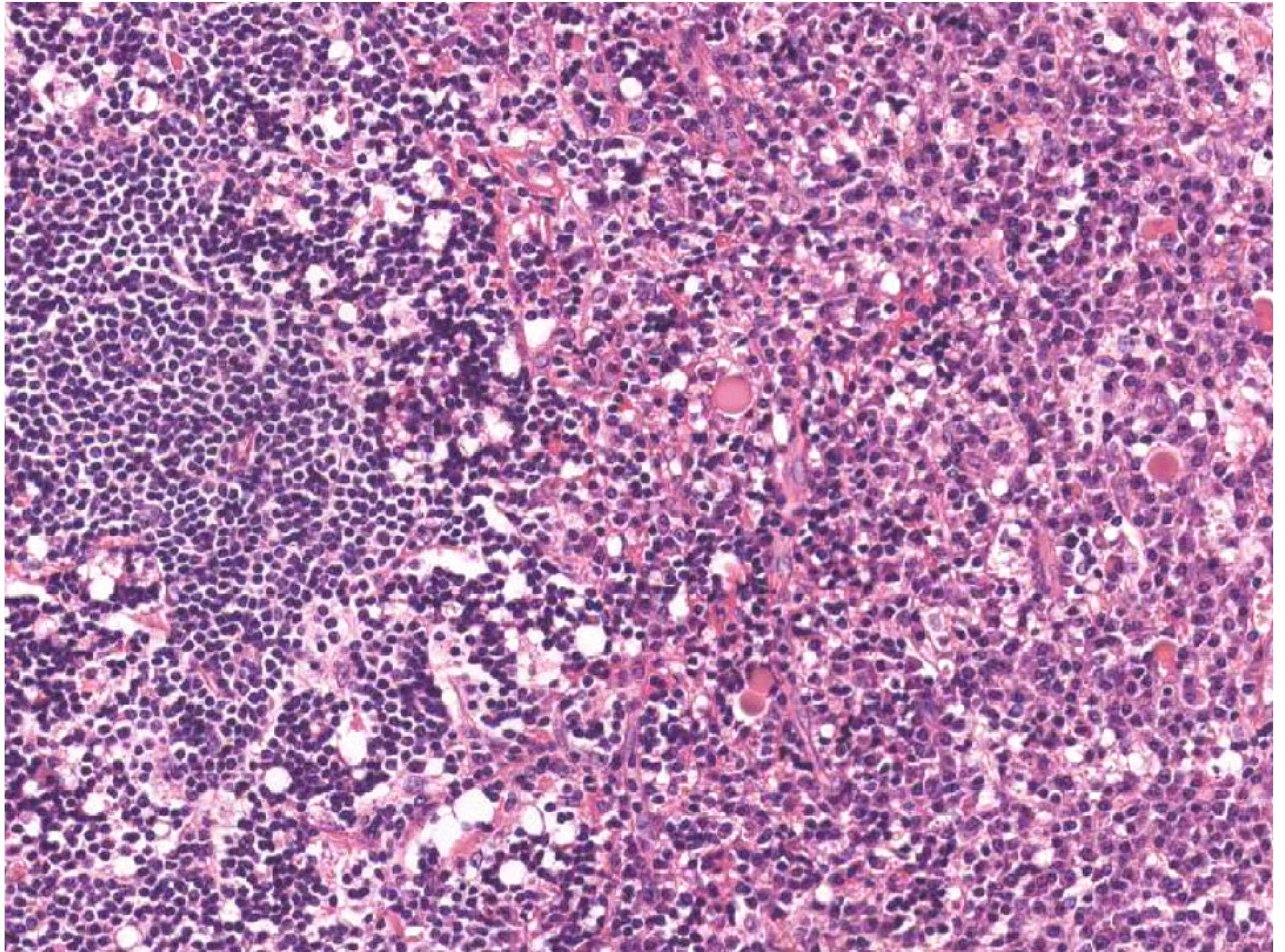

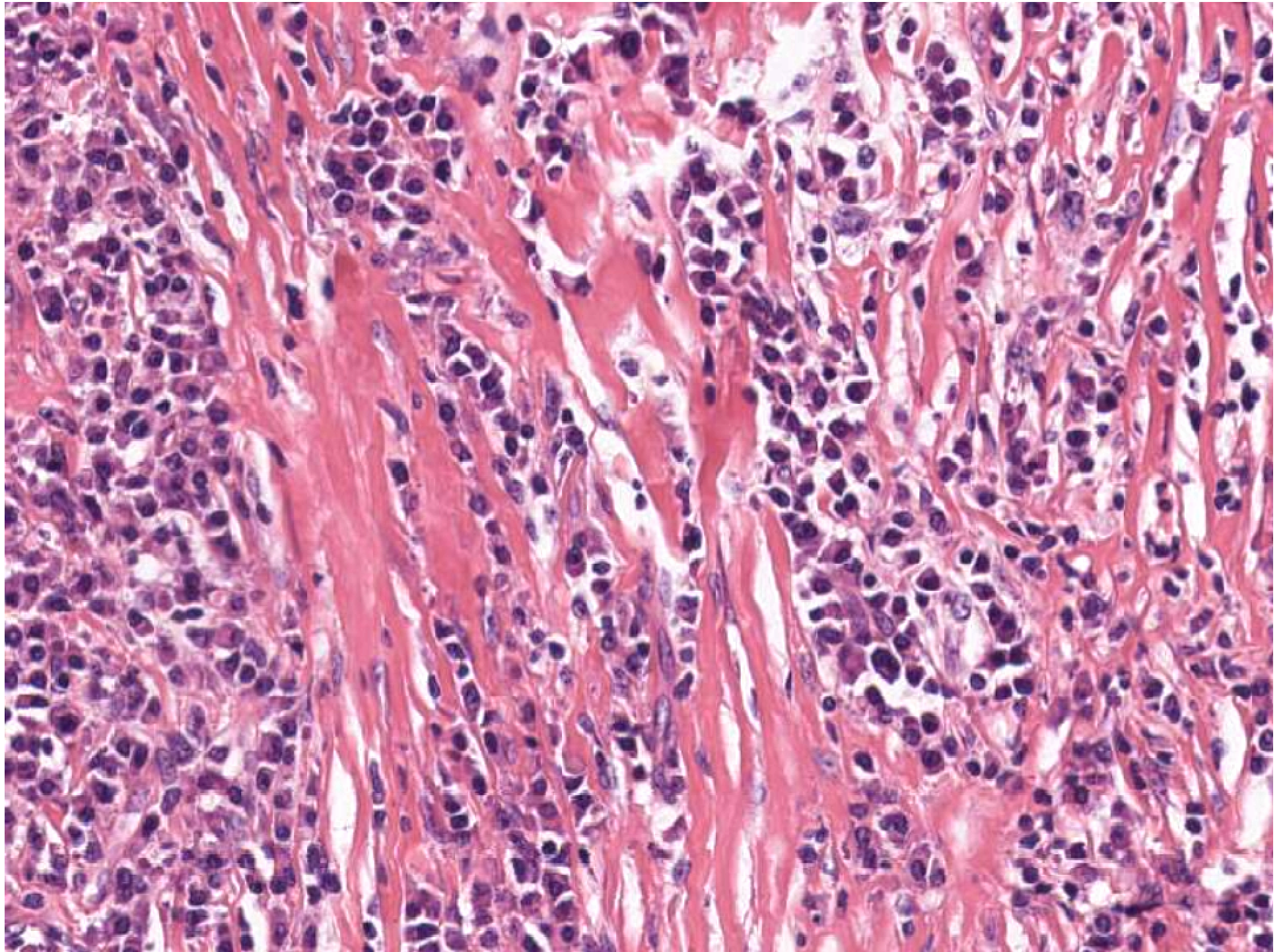

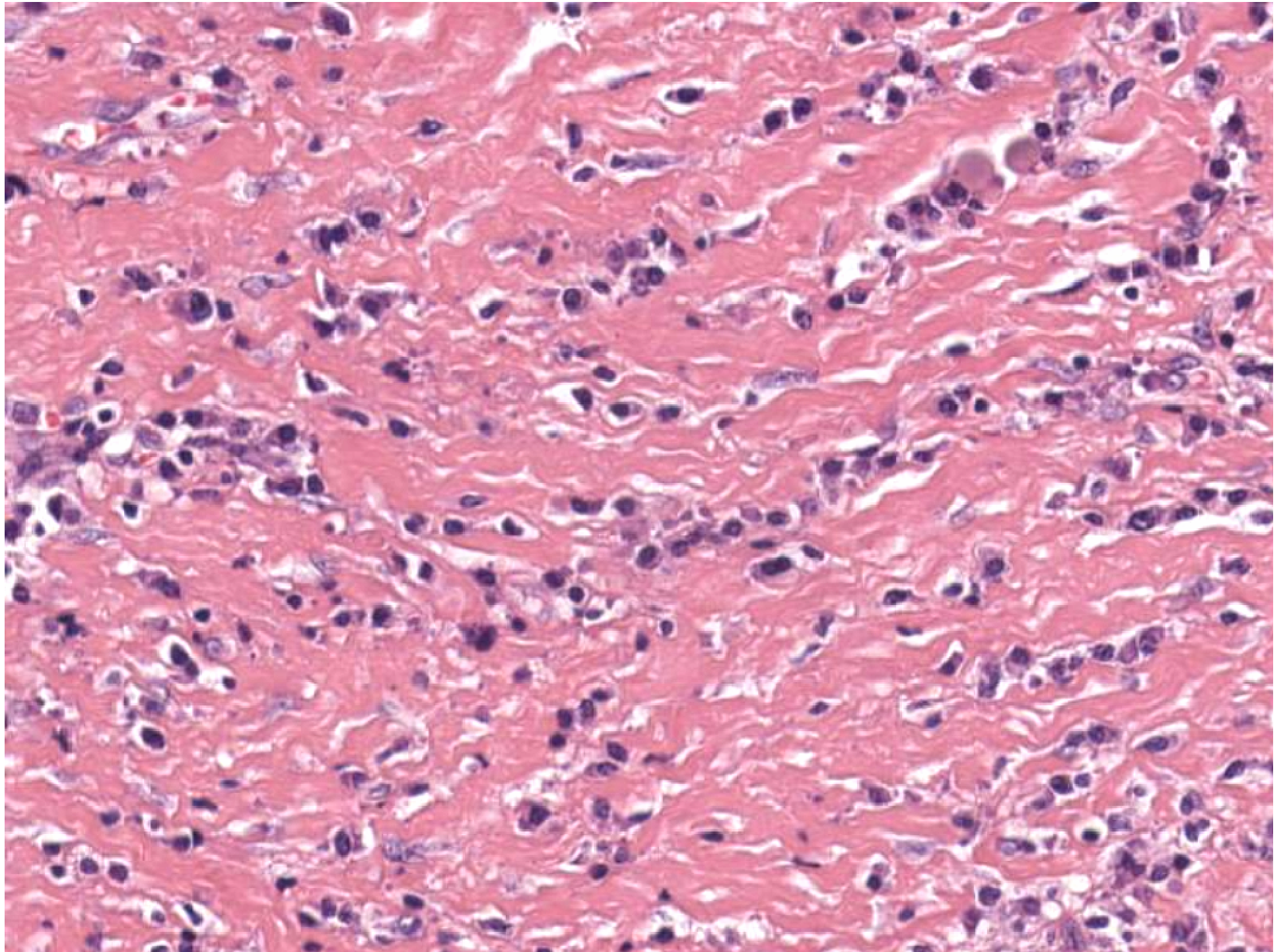

IMUNOISTOQUÍMICA

S100



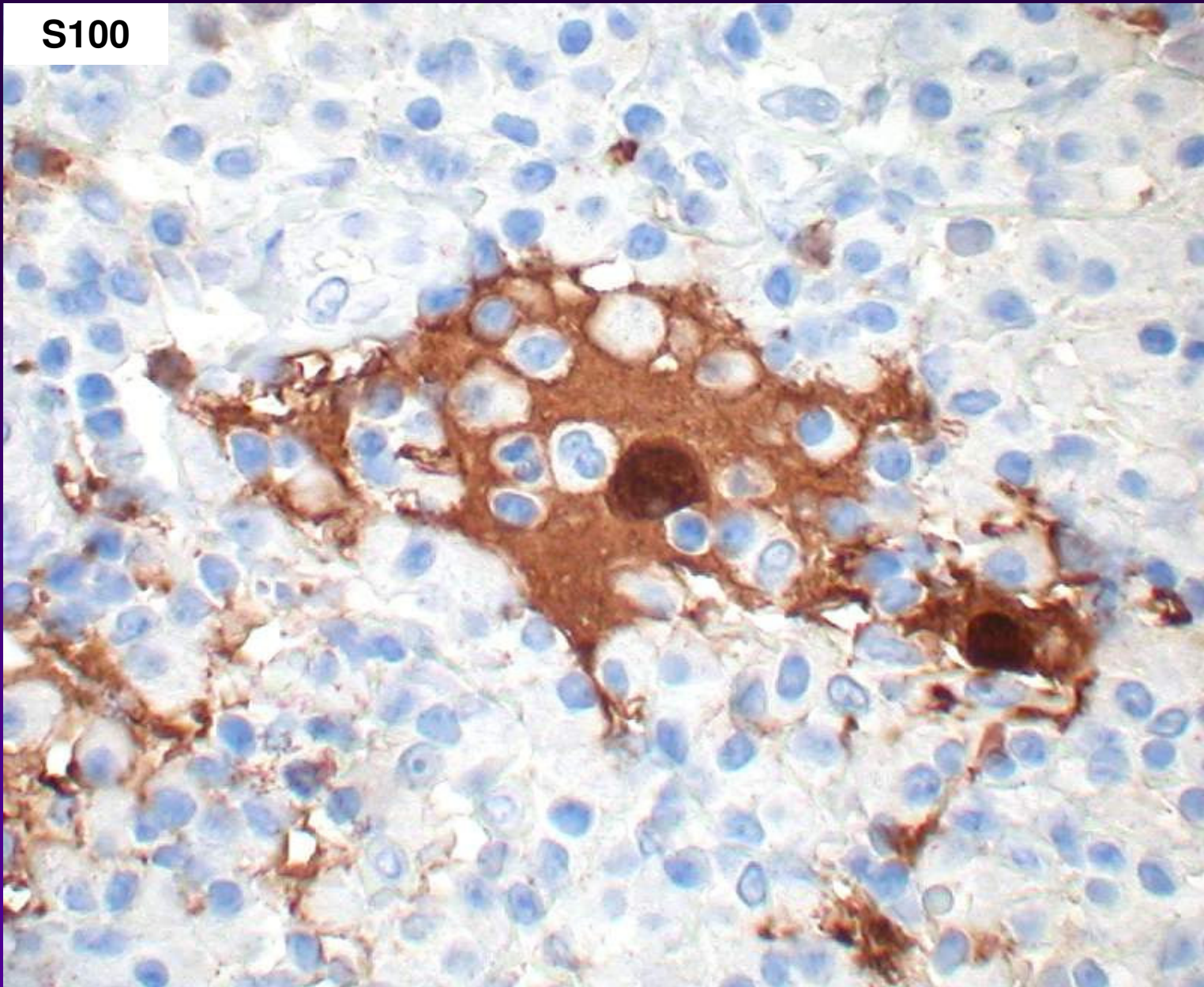

COLORAÇÕES HISTOQUÍMICAS

Não mostraram nenhum agente
etiológico específico

Qual é o seu diagnóstico?

- Linfoma linfoplasmacítico?
- Pseudotumor inflamatório?
- Doença de Rosai-Dorfman?
- Rinoscleroma?
- Sarcoma histocítico?

