CASO DO MÊS SBP

Dr Marco Antônio Dias Filho
Laboratório Anatomia Patologia Diagnóstica – BH

História clínica

Paciente do sexo masculino, 78 anos com linfadenopatia generalizada, massas intra-abdominais e retroperitoneais. Biópsia da massa retroperitoneal.

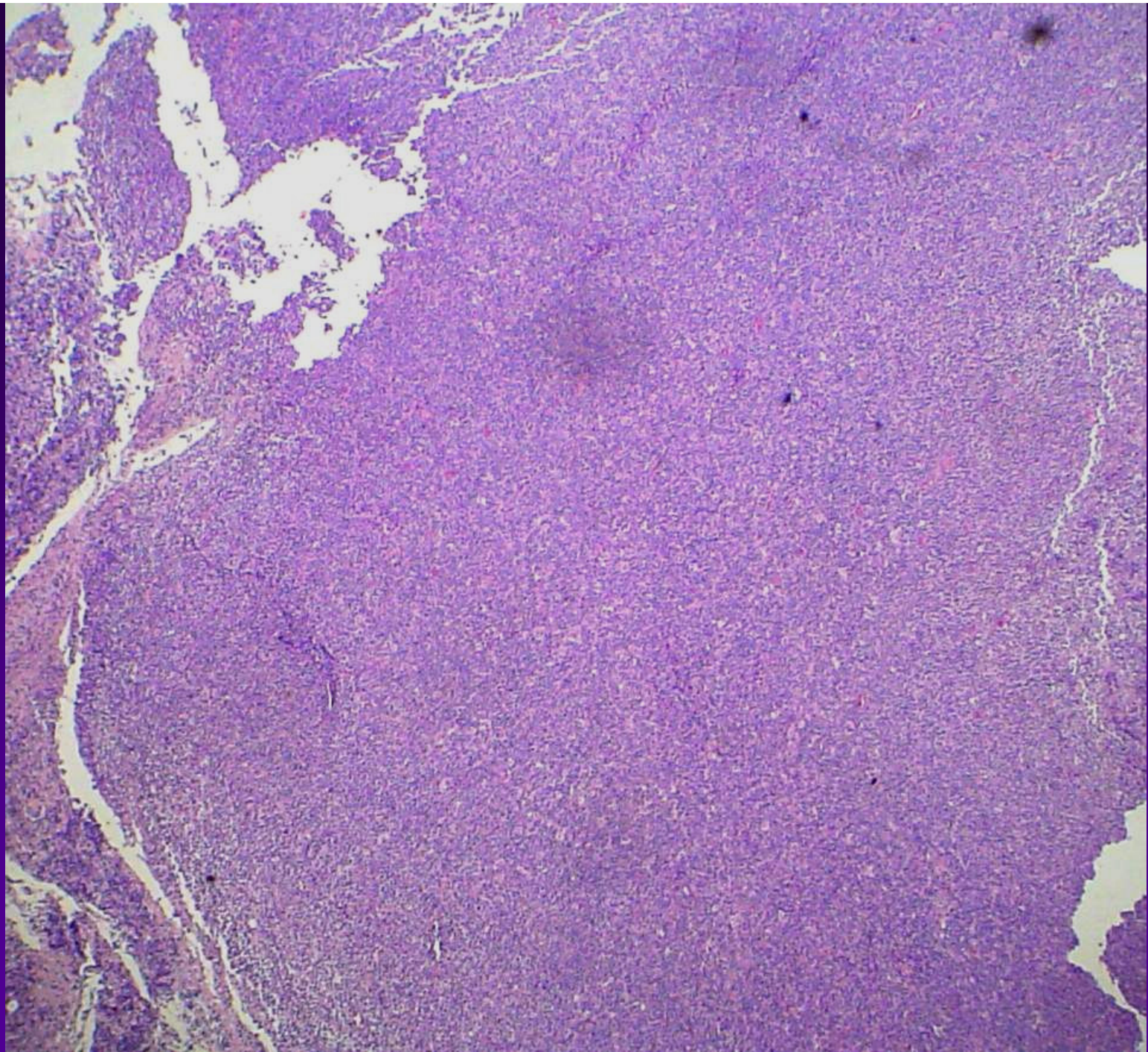

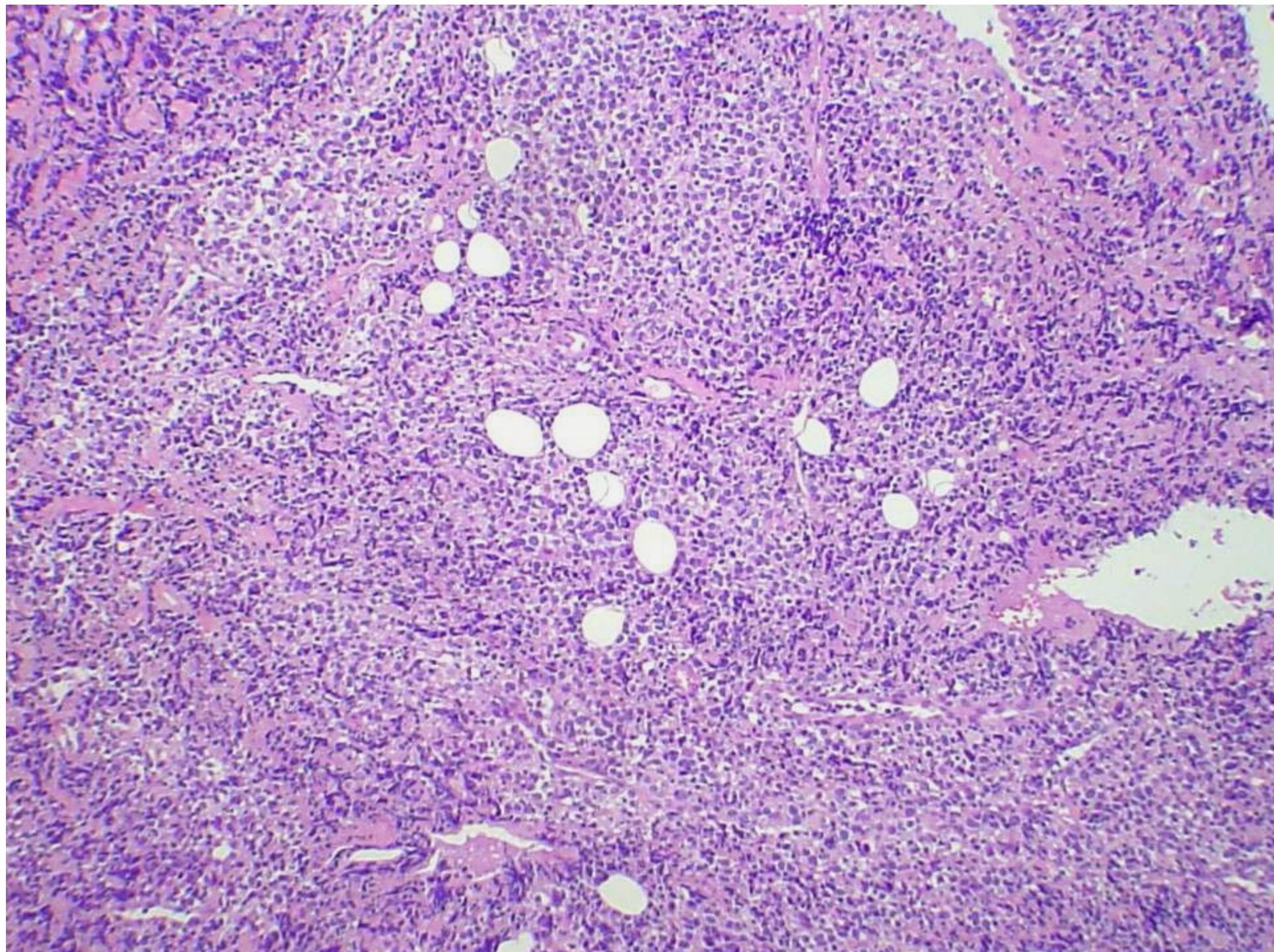

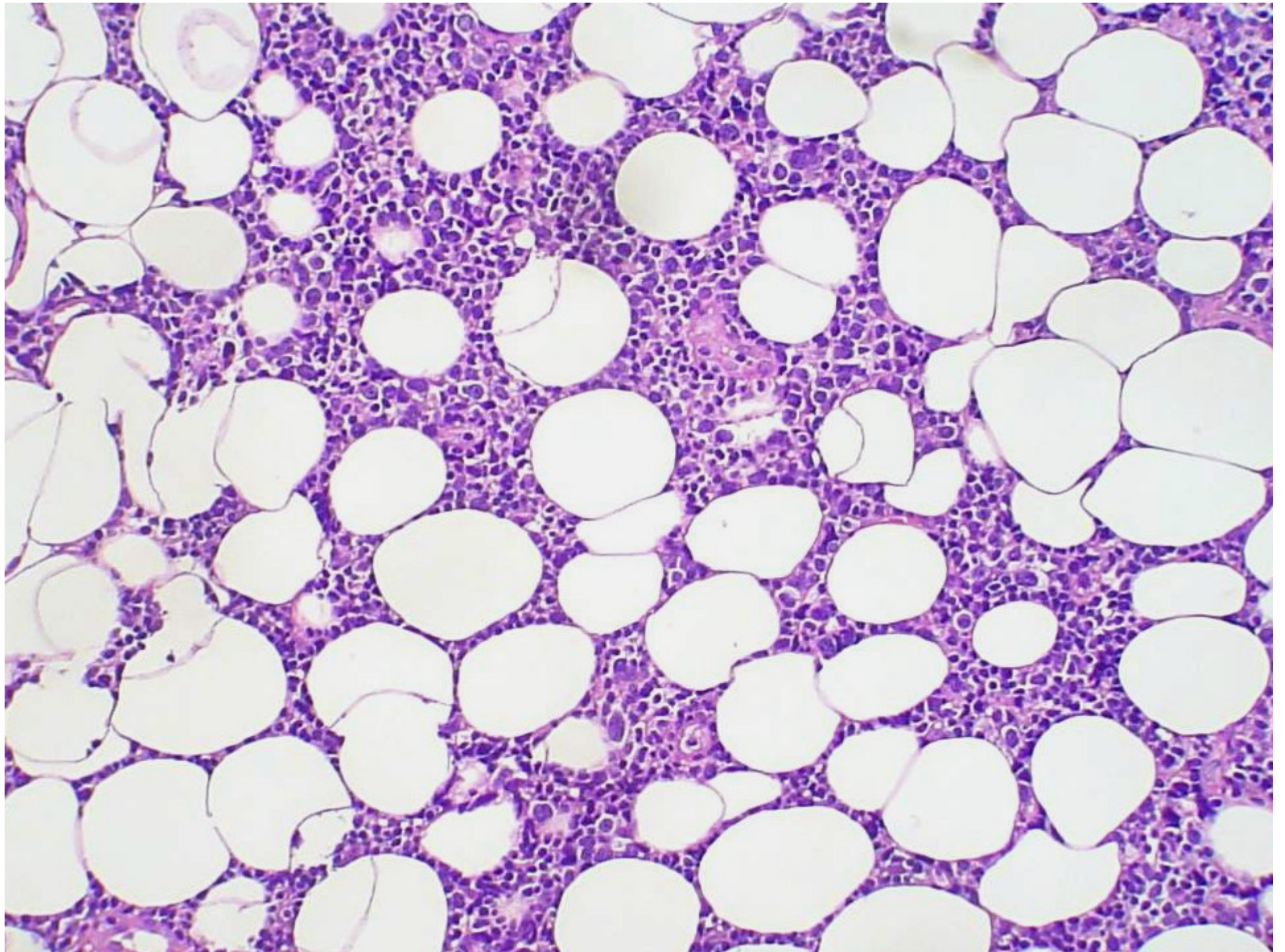

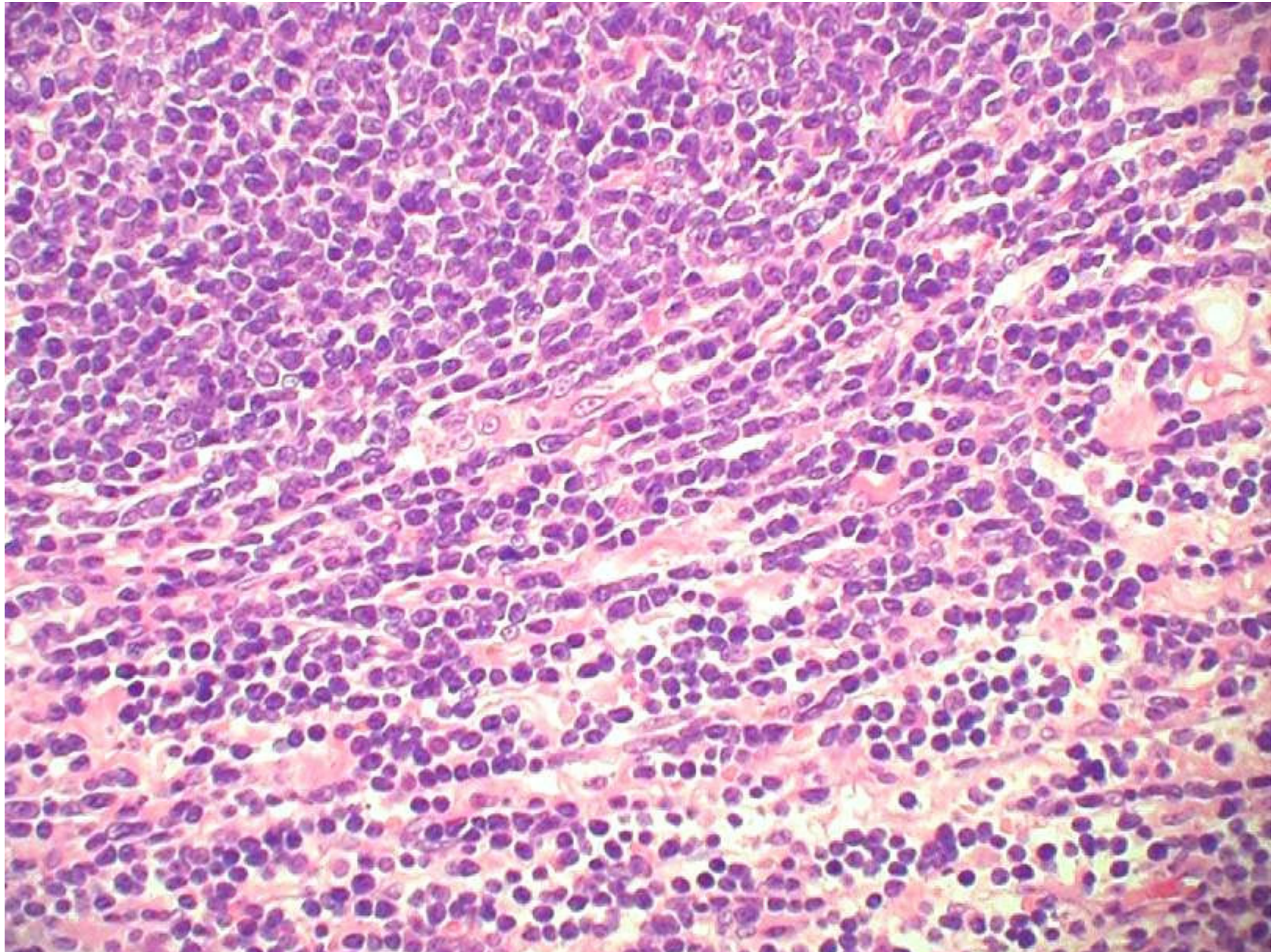

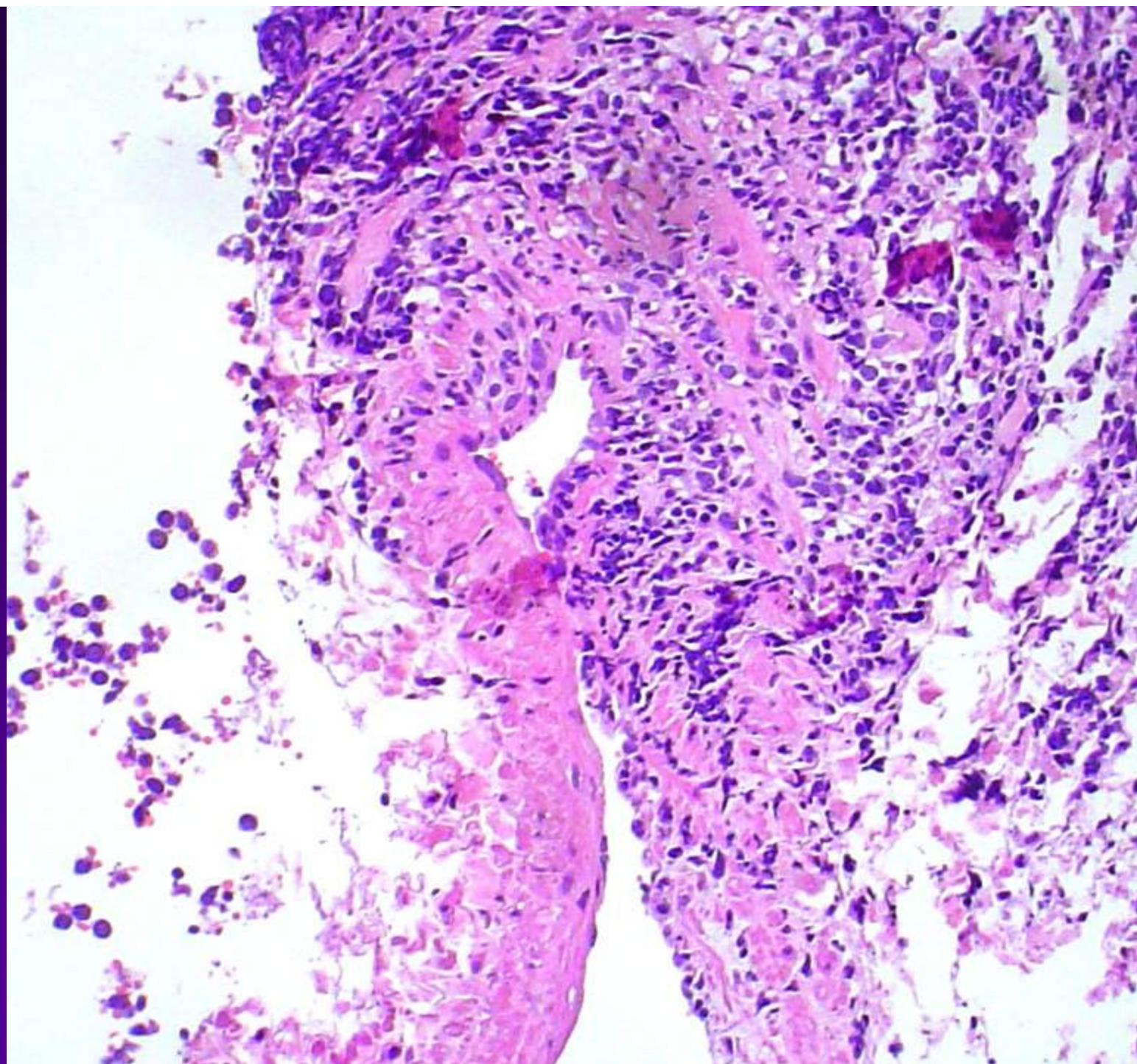

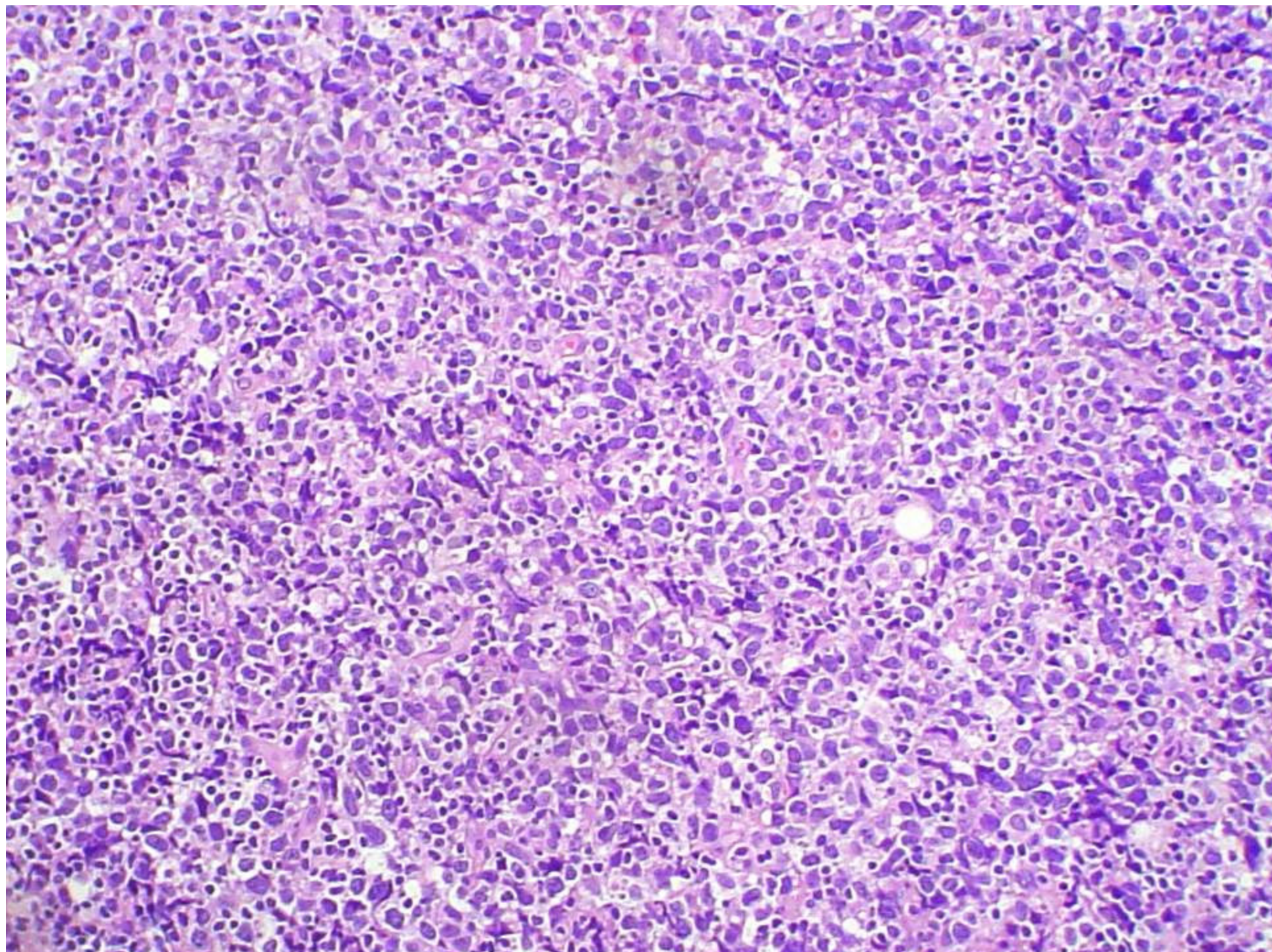

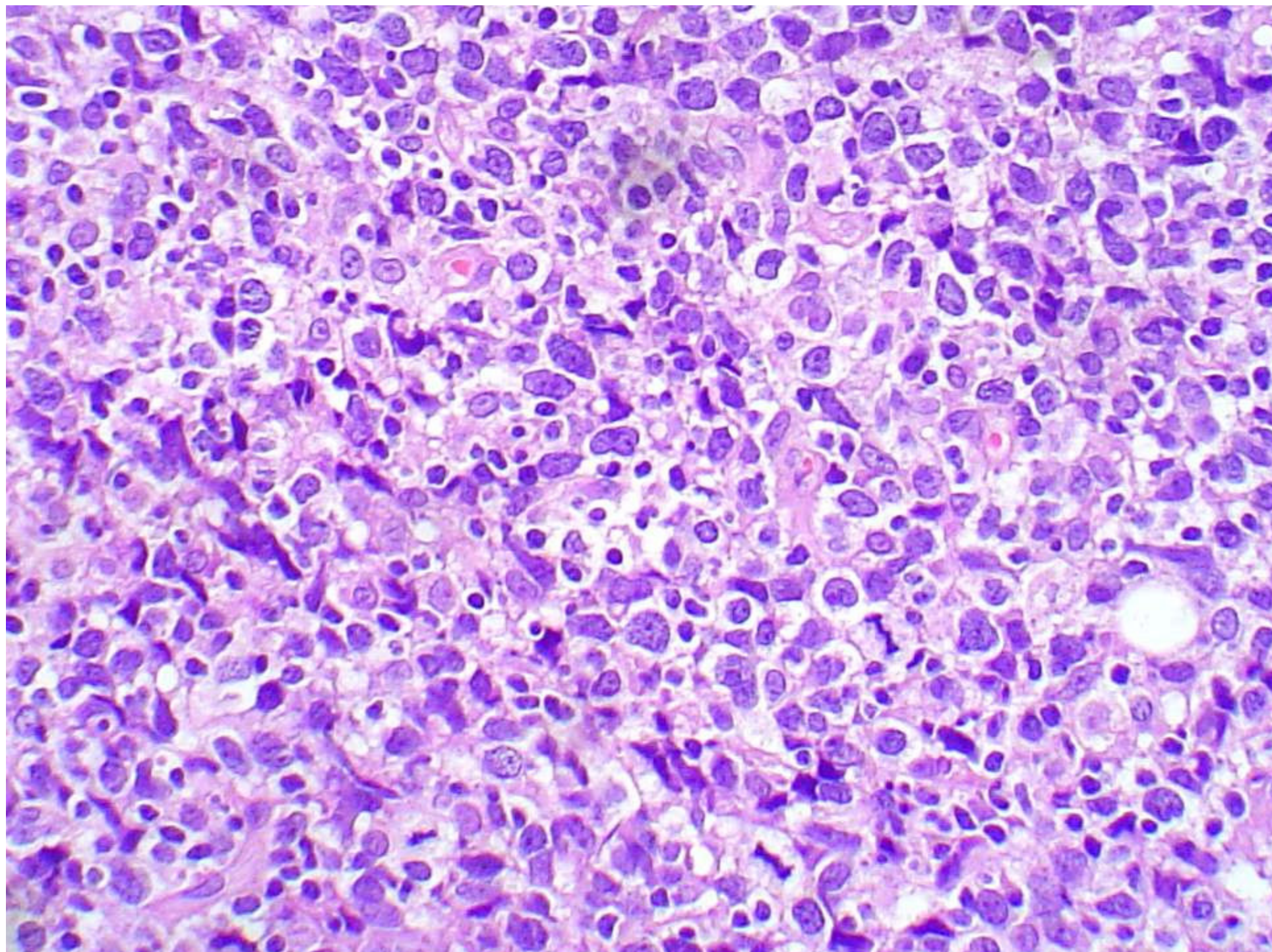

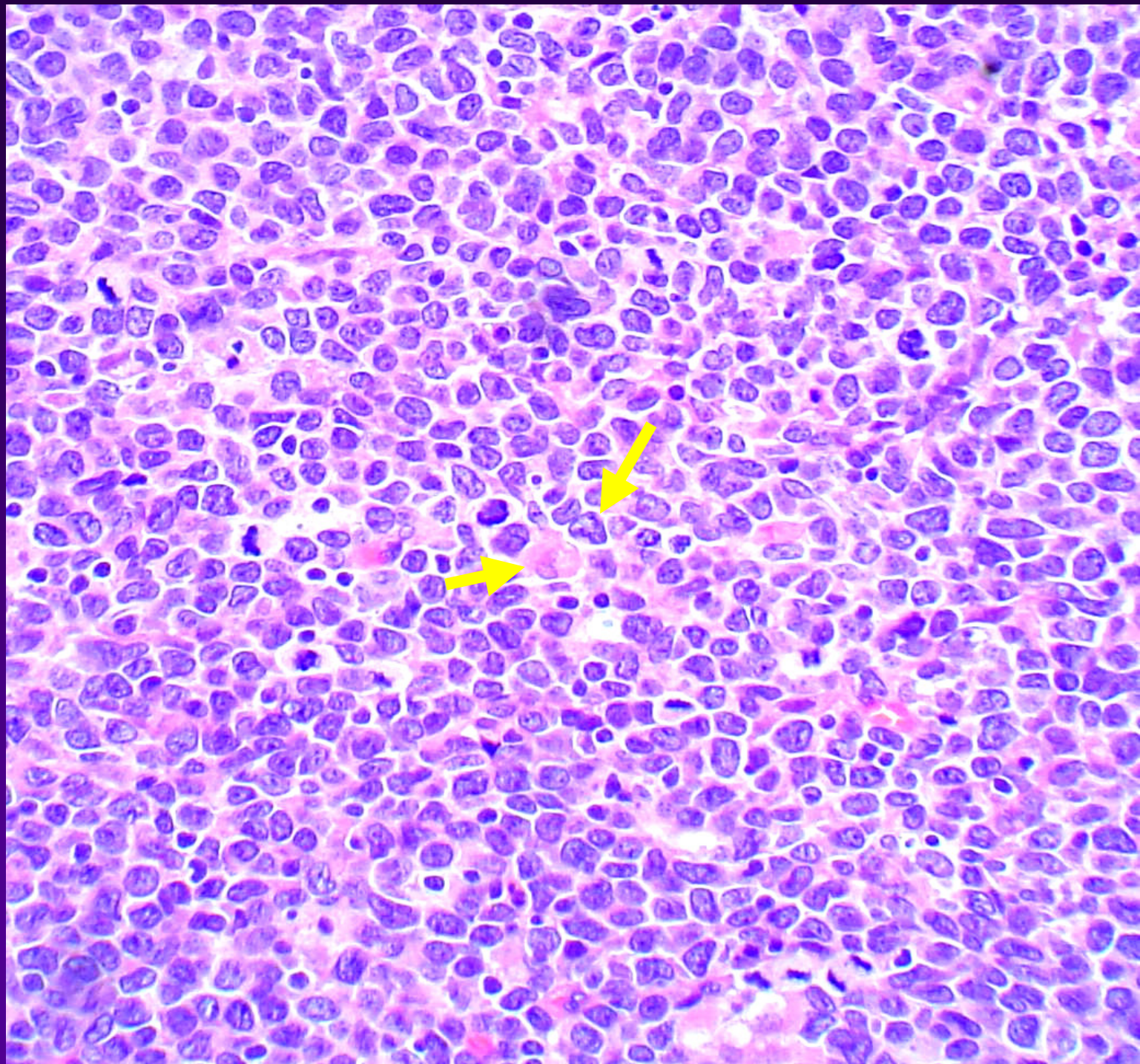

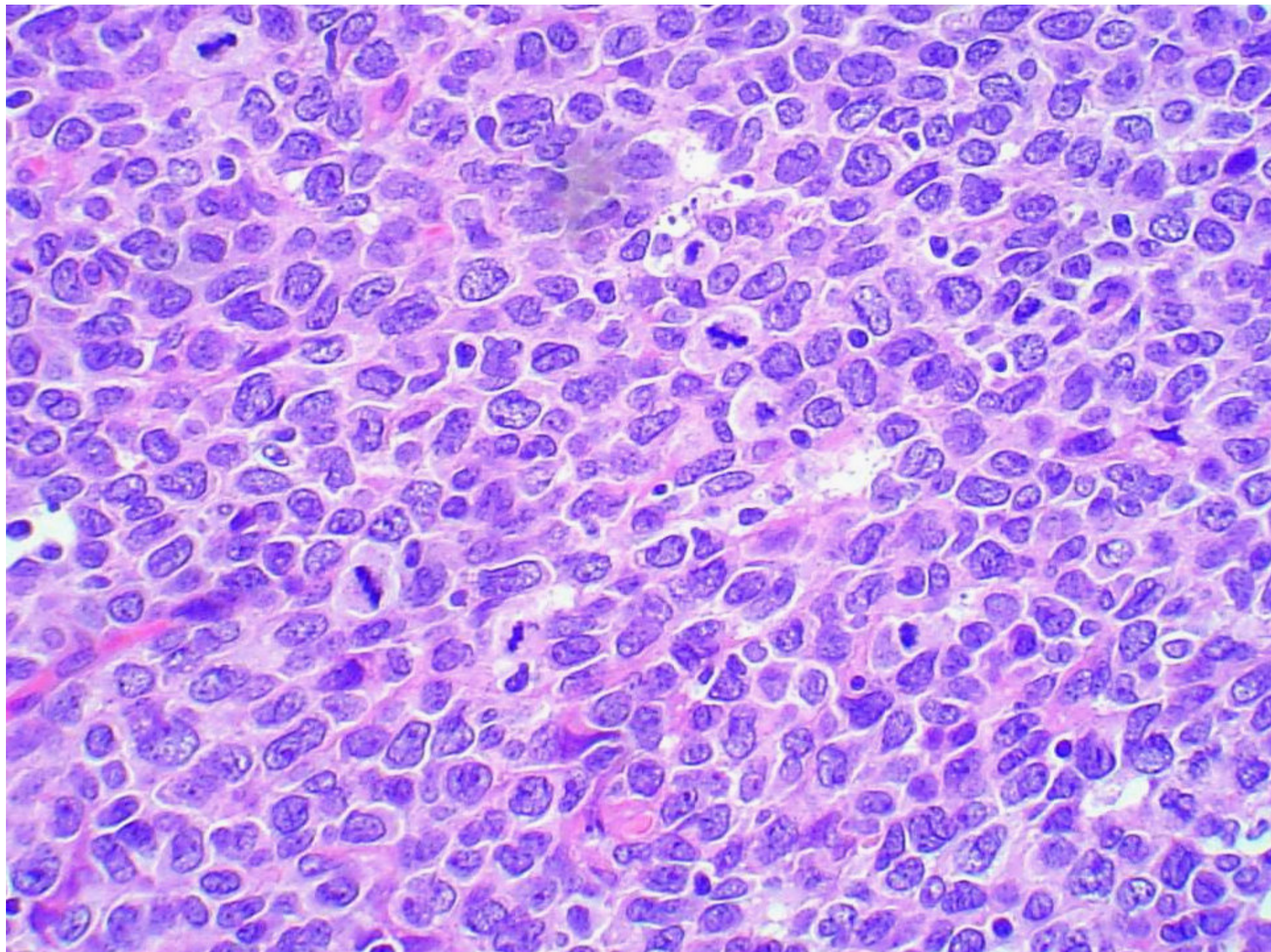

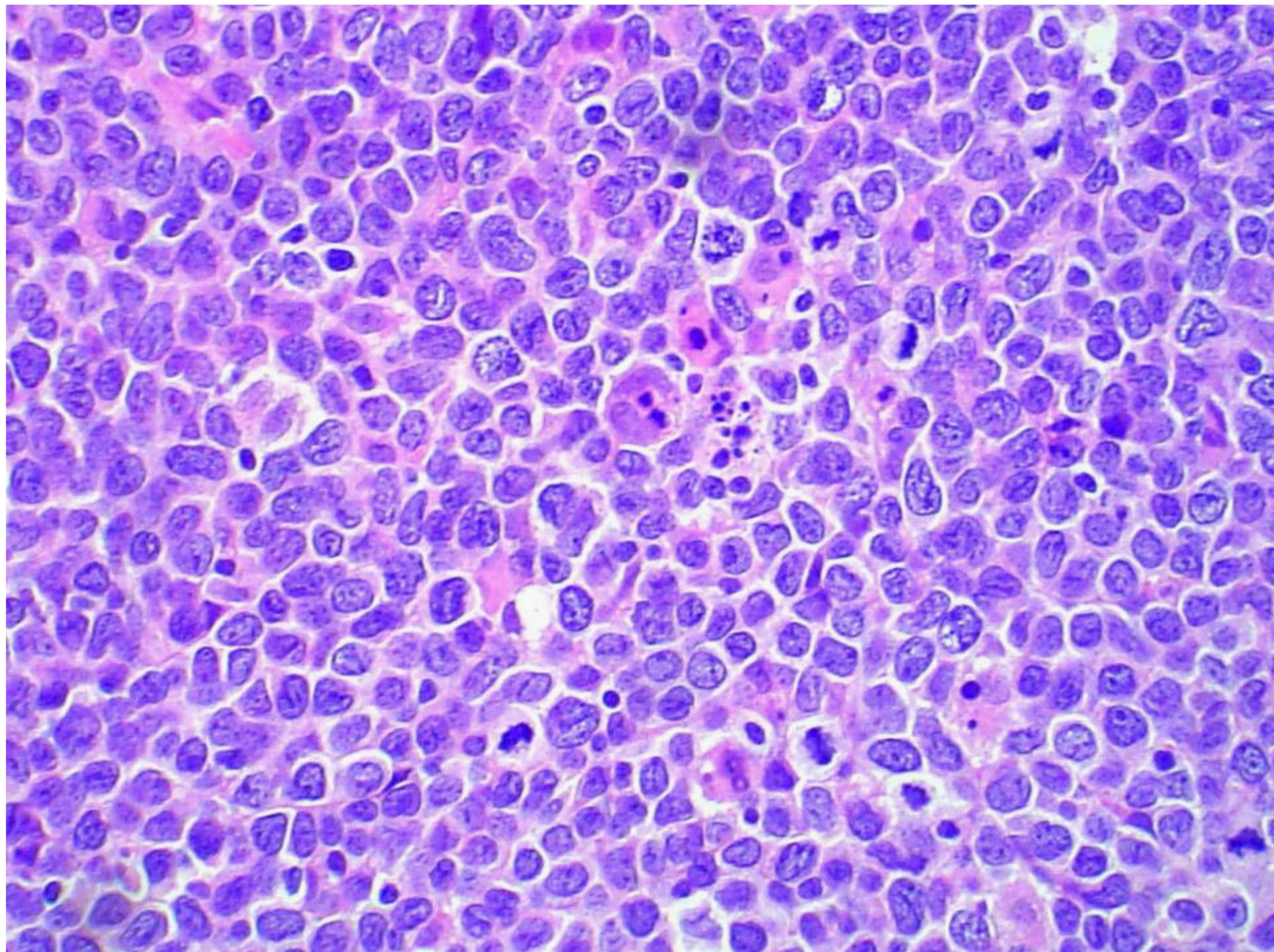

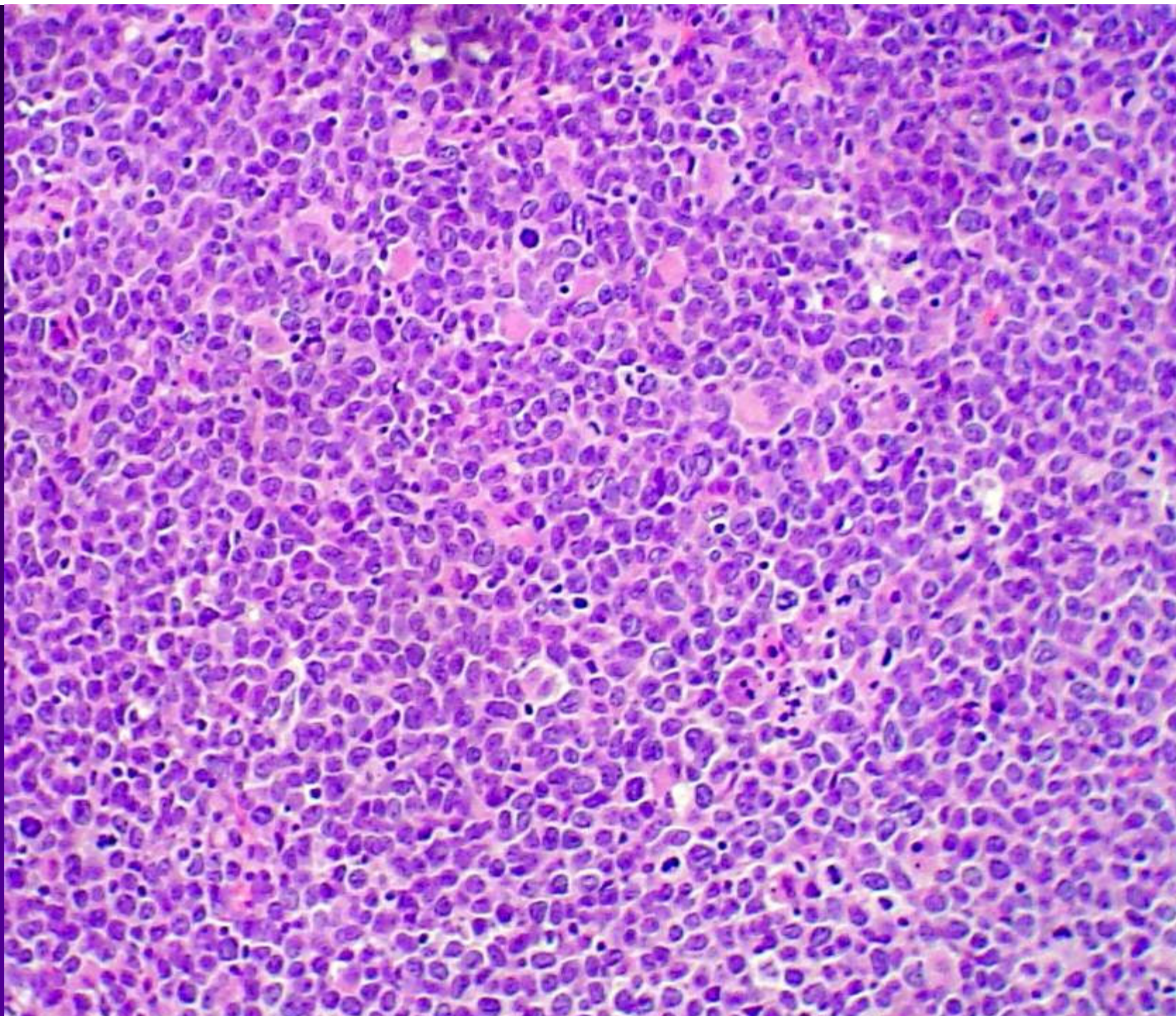

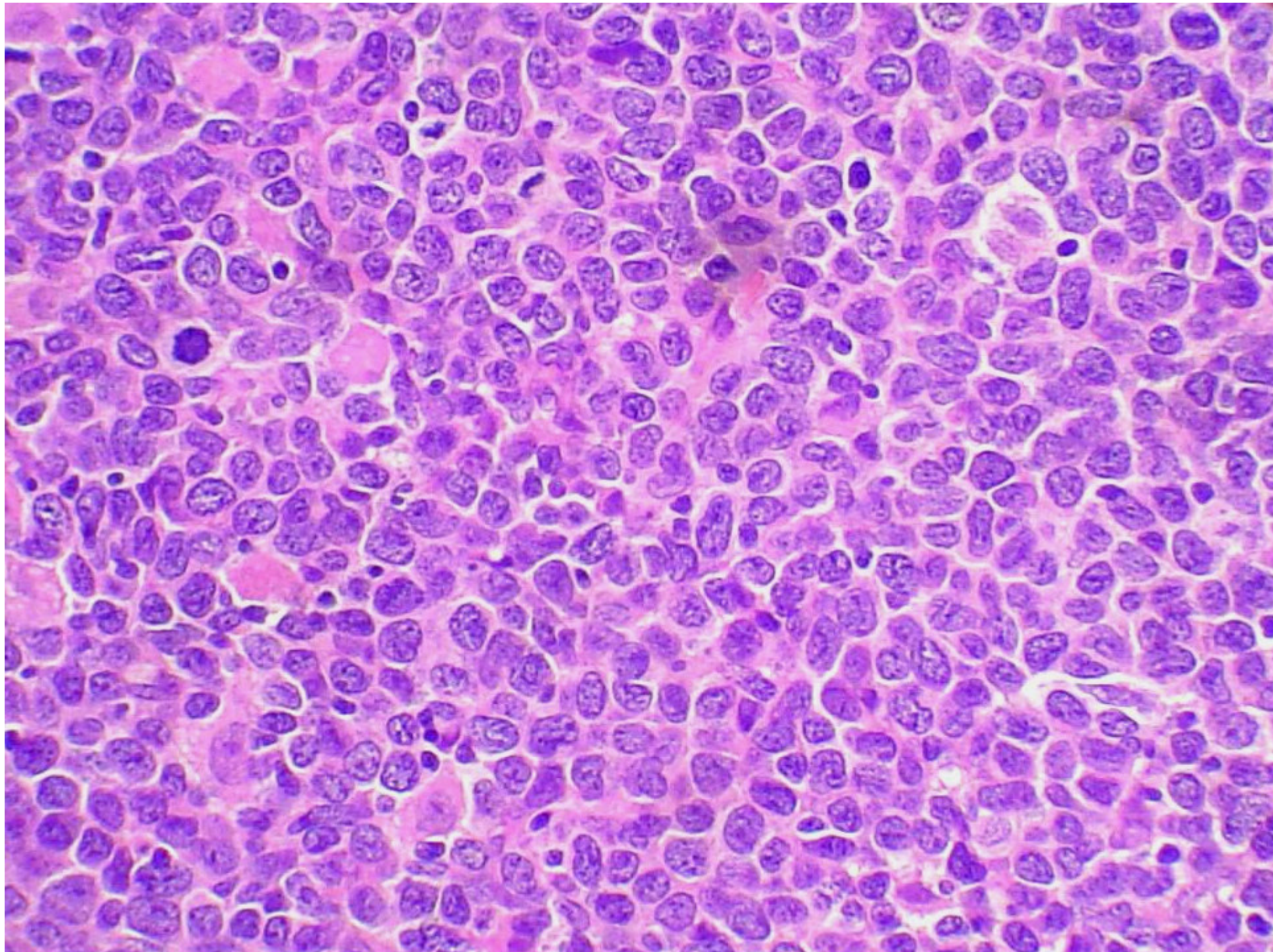

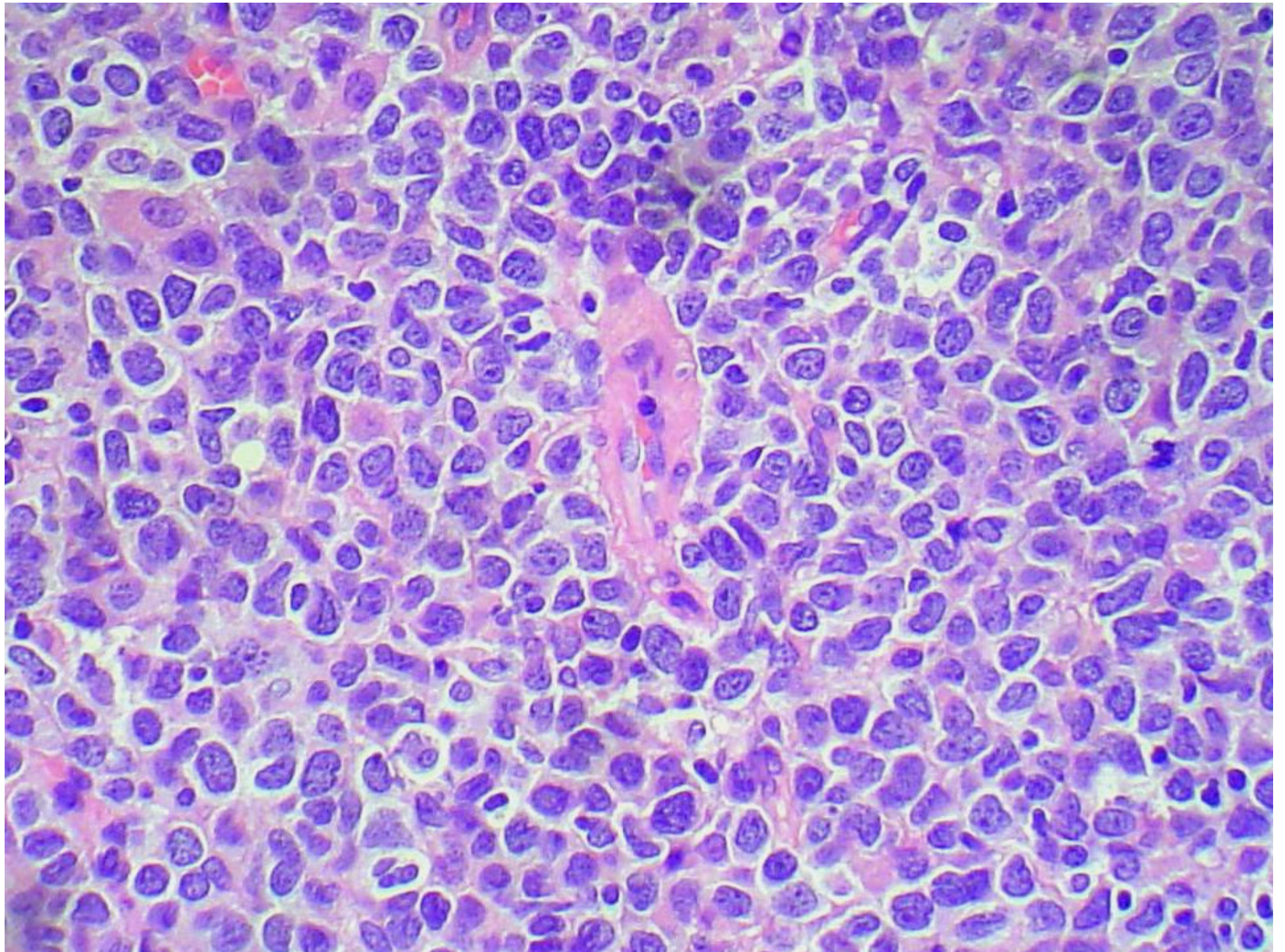

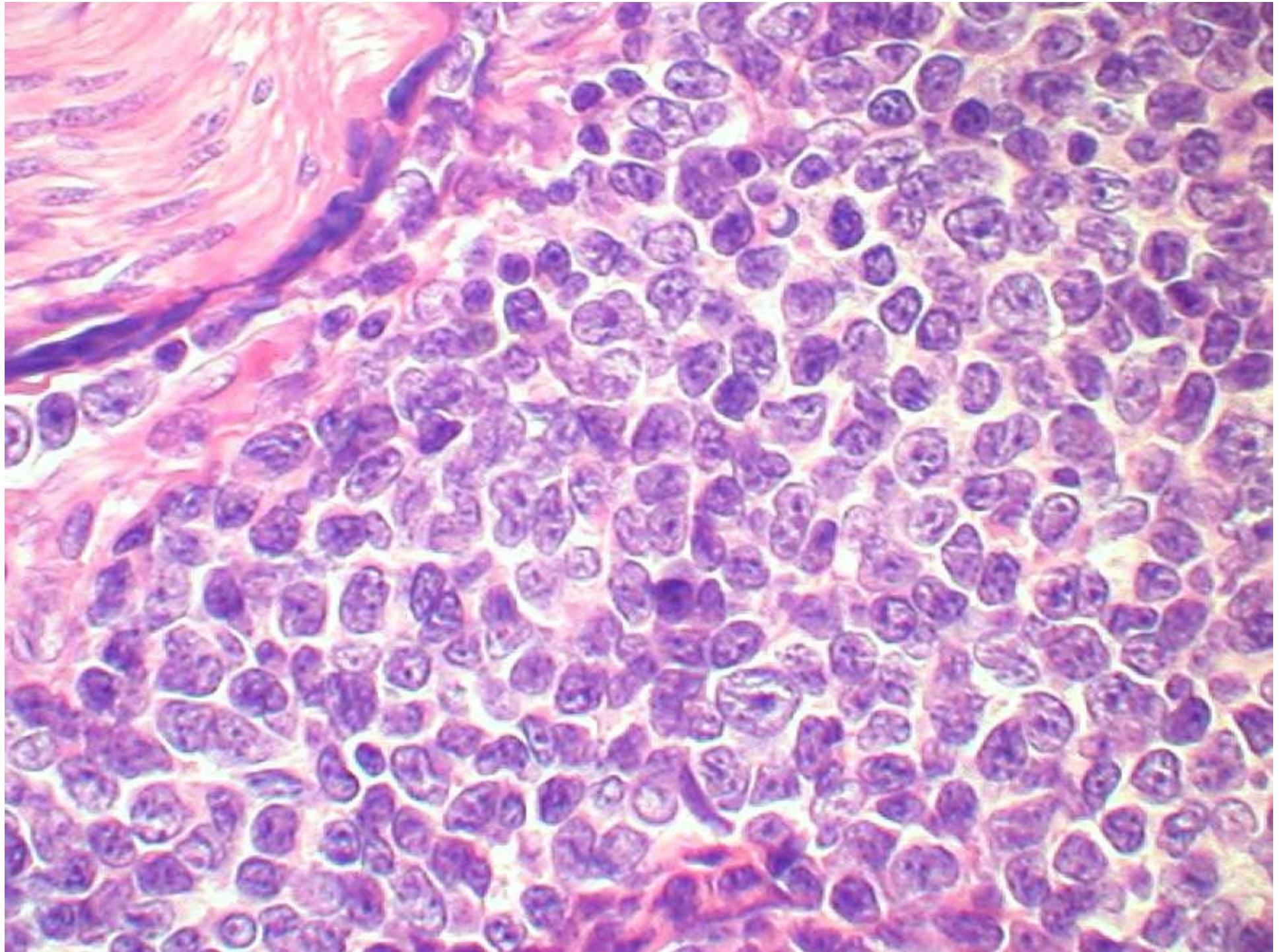

IMUNOHISTOQUÍMICA

CD20



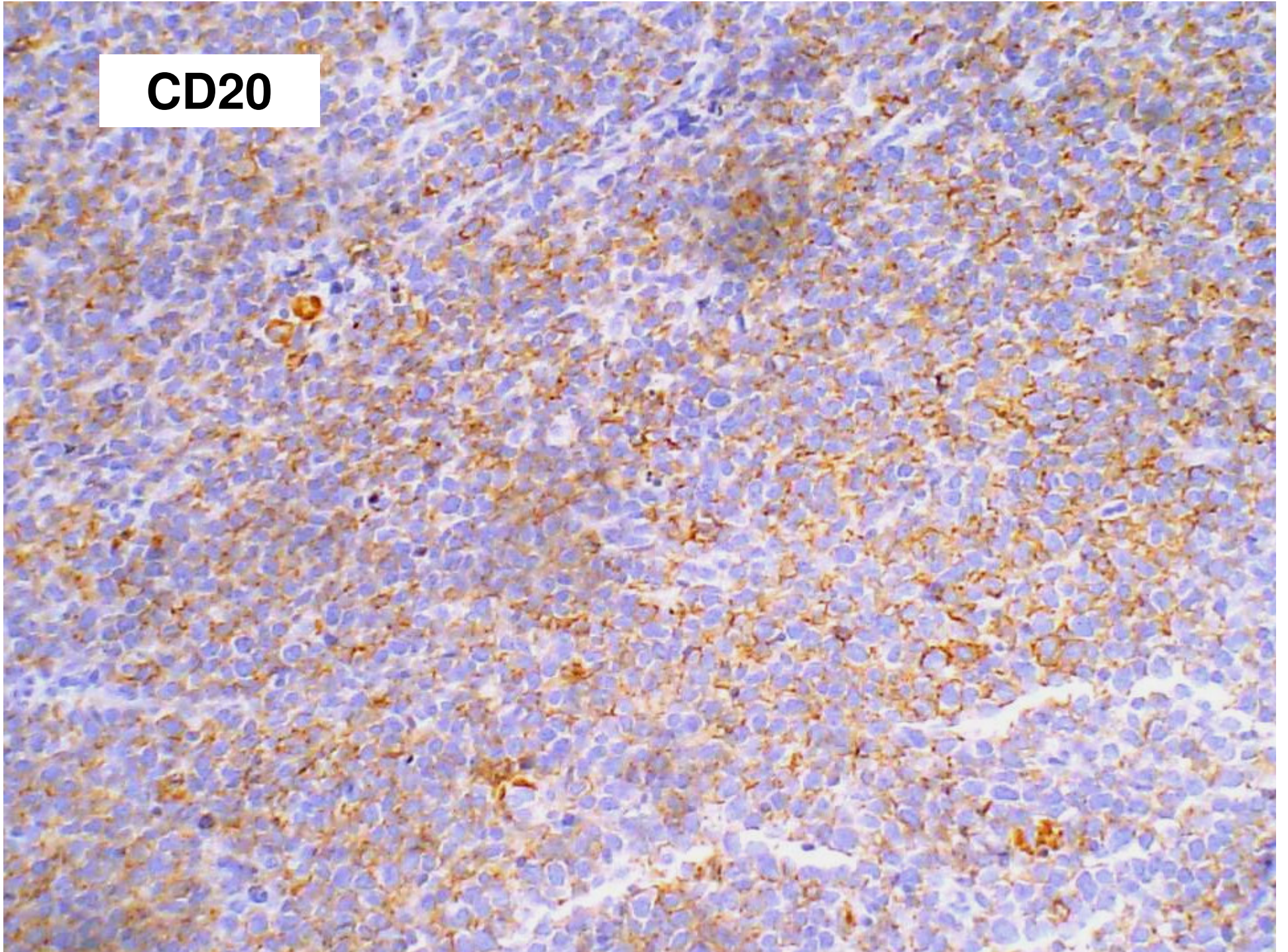

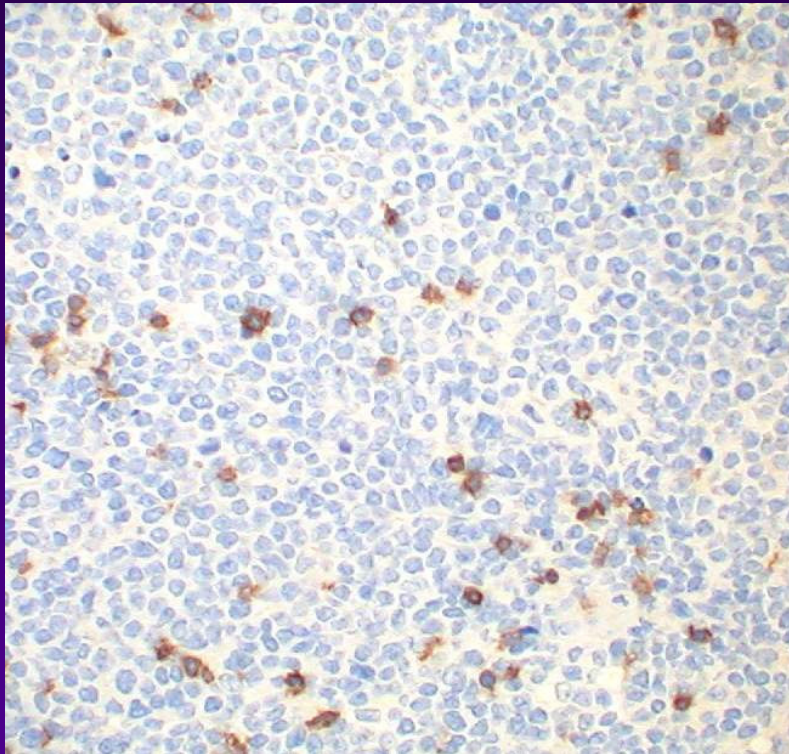

CD3

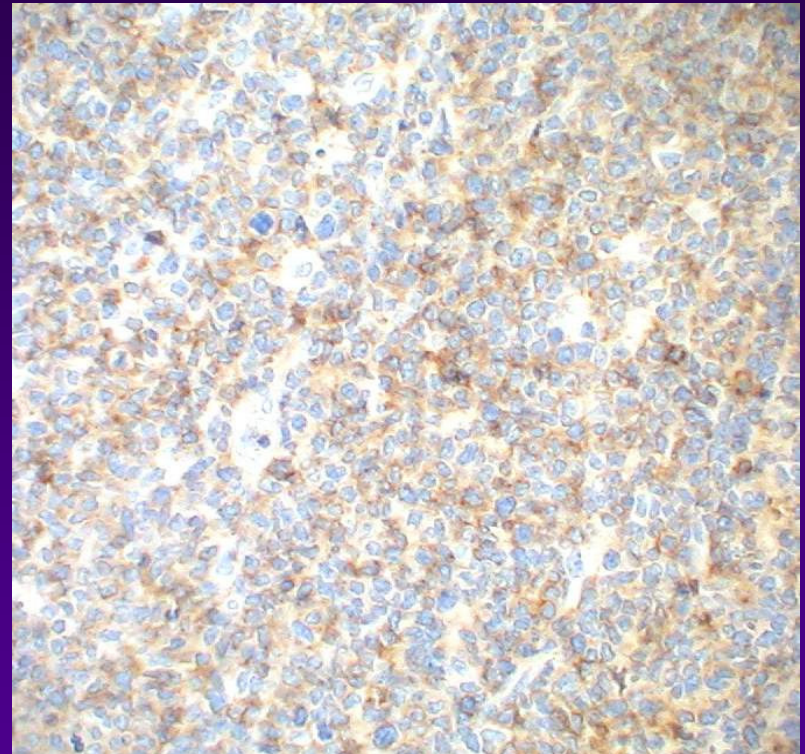

CD5

Ciclina D1 (SP4)







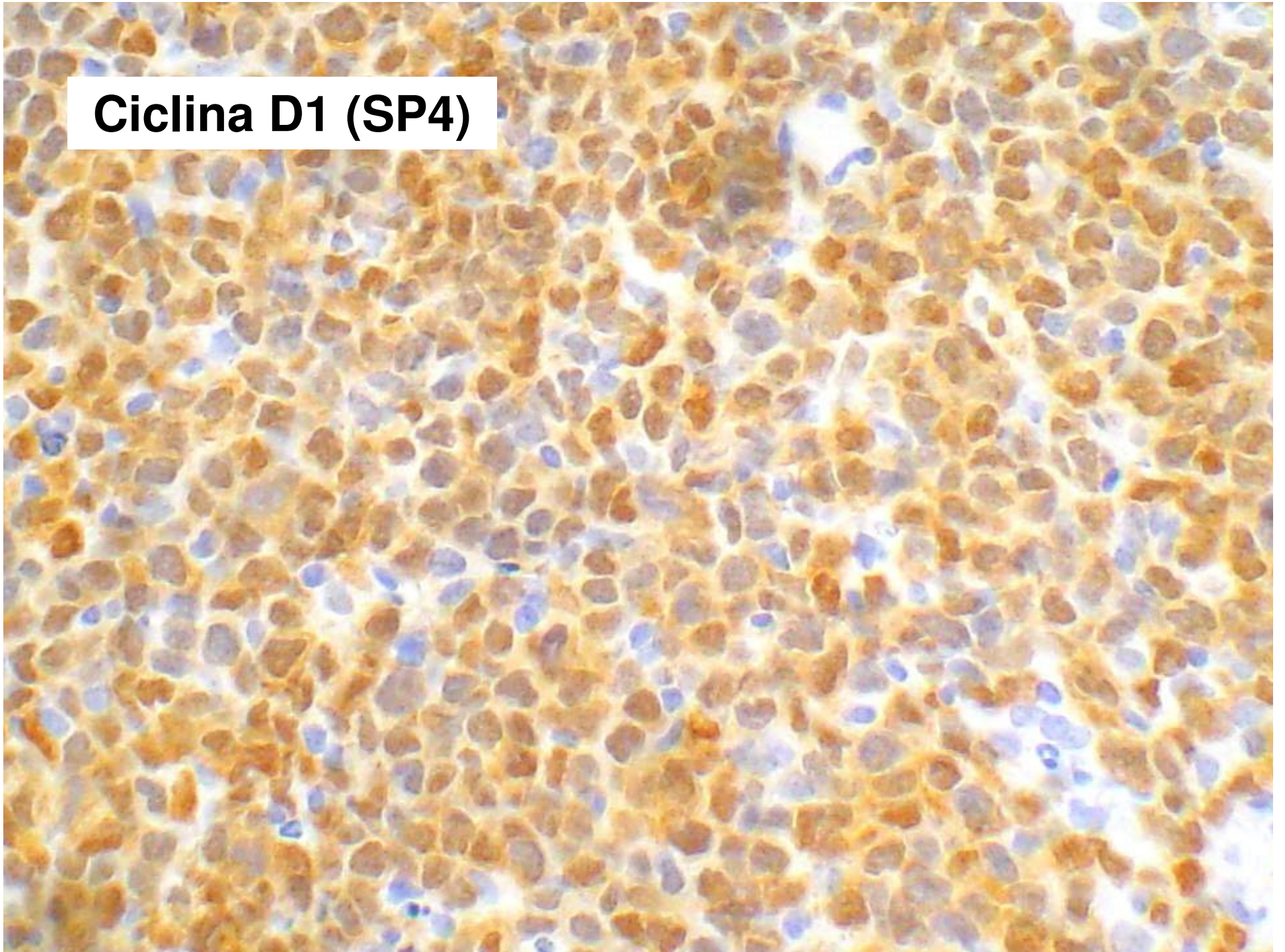

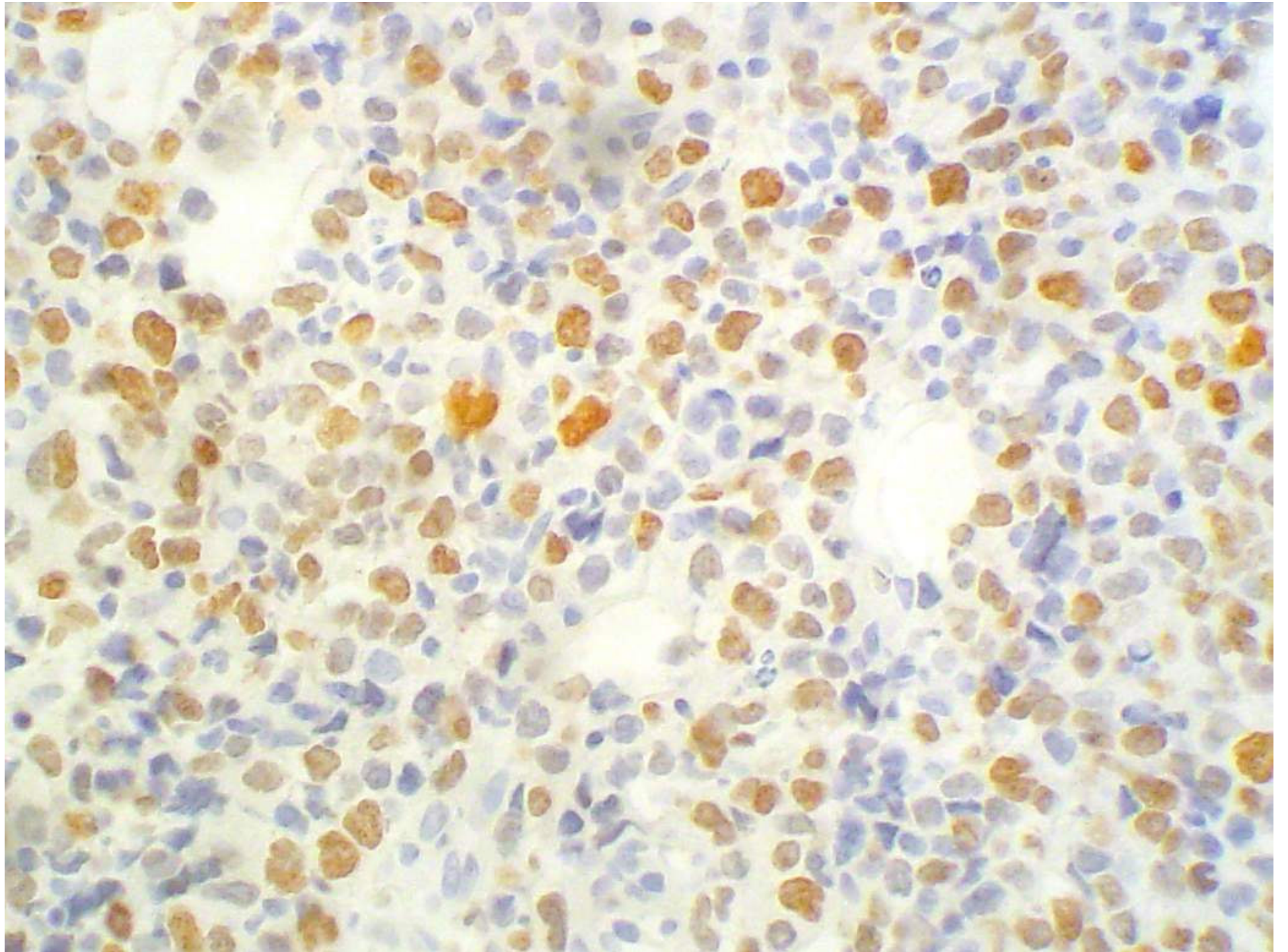

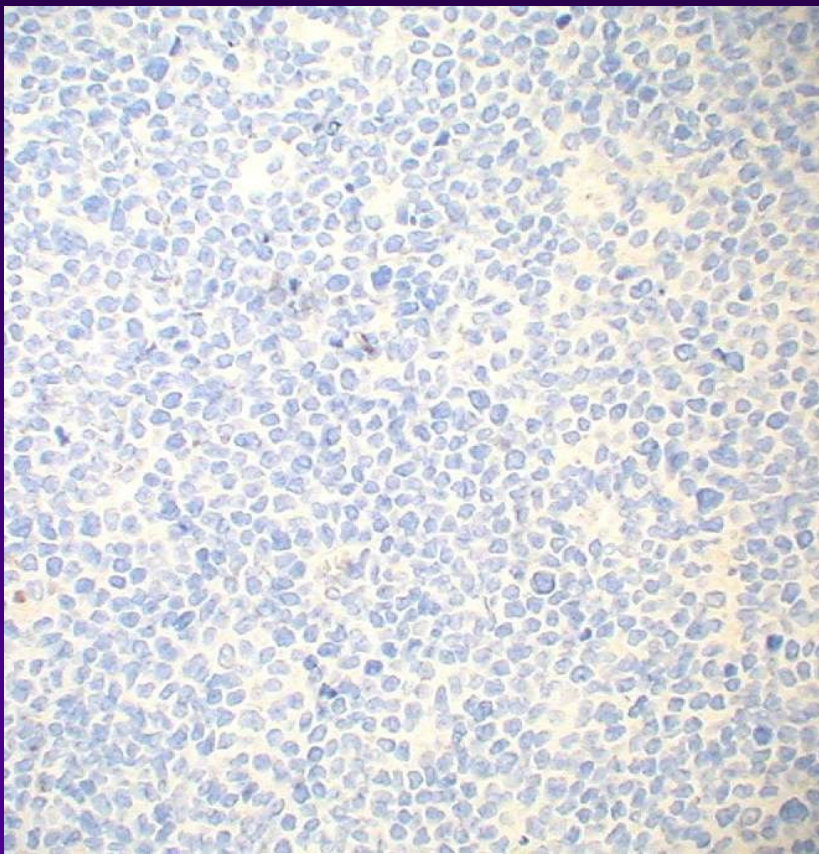

TDT



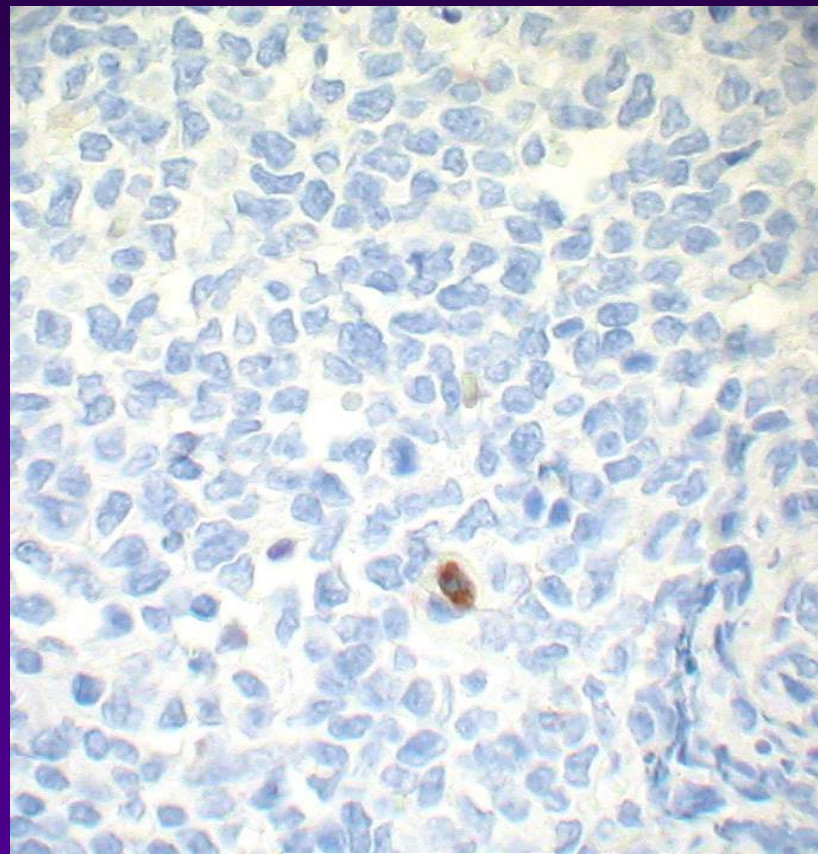

CD10

Qual é seu diagnóstico?