

**UNIVERSIDADE FEDERAL DE SÃO PAULO**

**DEPARTAMENTO DE PATOLOGIA**

HOSPITAL  
SÃO PAULO

**CASO DO MÊS SBP**  
**ESTHER OLIVA**  
**MÁRCIA HELENA CASTRO (R2)**



# DADOS CLÍNICOS

- ◆ 25 anos
- ◆ Hiperandrogenismo
- ◆ Massa ovariana direita

# MACROSCOPIA

- ◆ Massa cística (6 litros de fluido)
- ◆ Superfície externa lisa
- ◆ 30 cm de diâmetro
- ◆ 5 kg

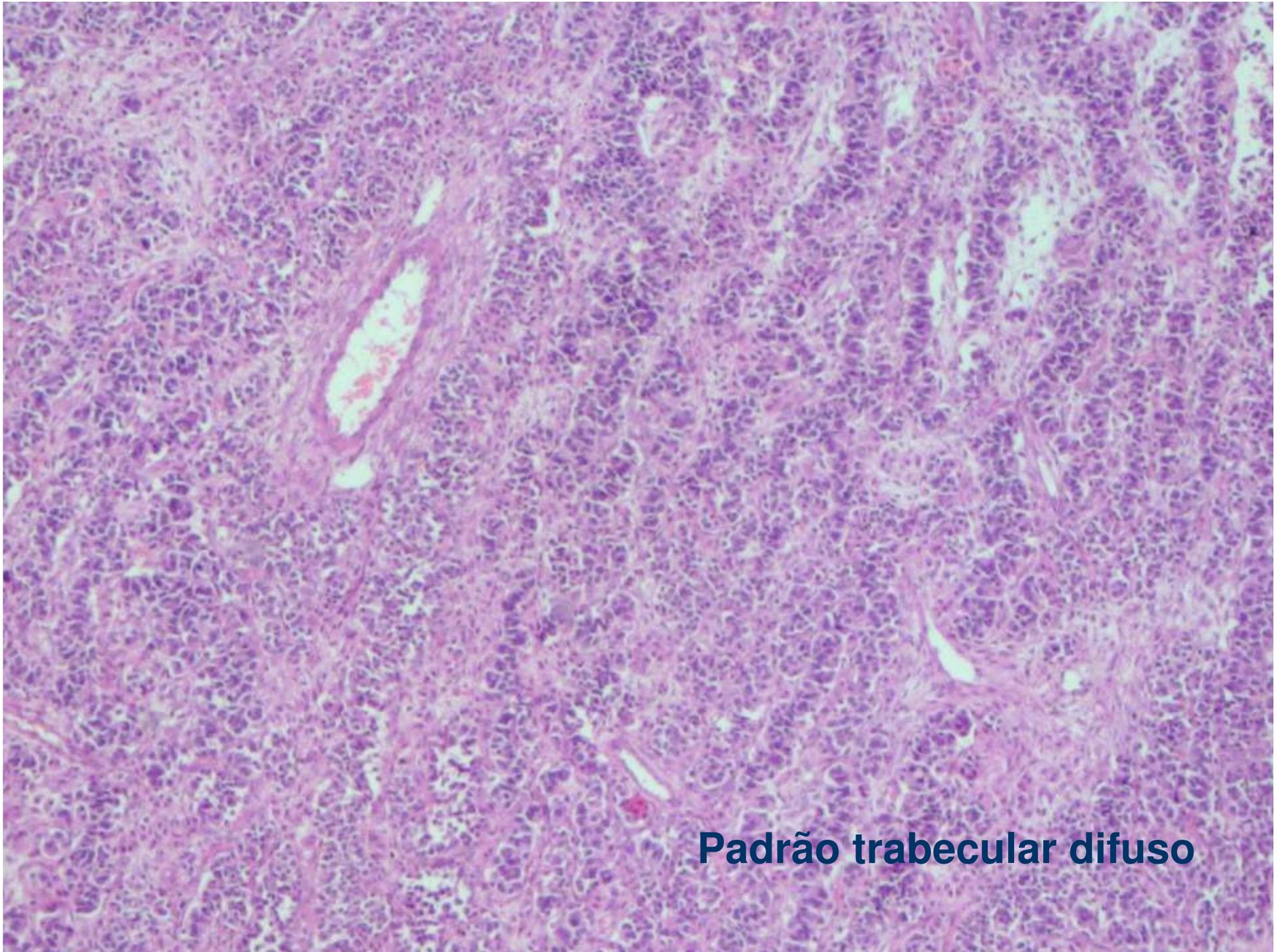

**Padrão trabecular difuso**



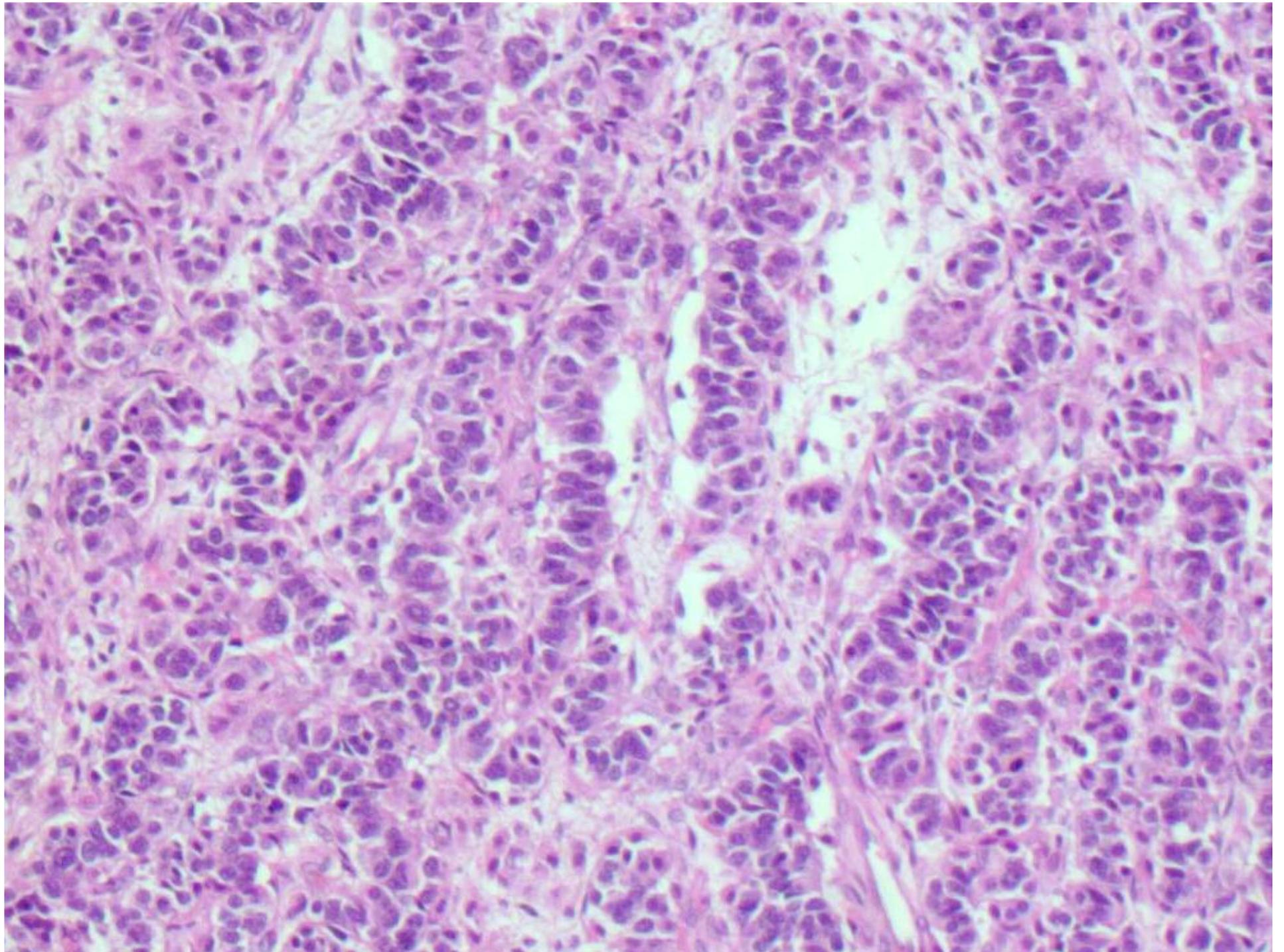

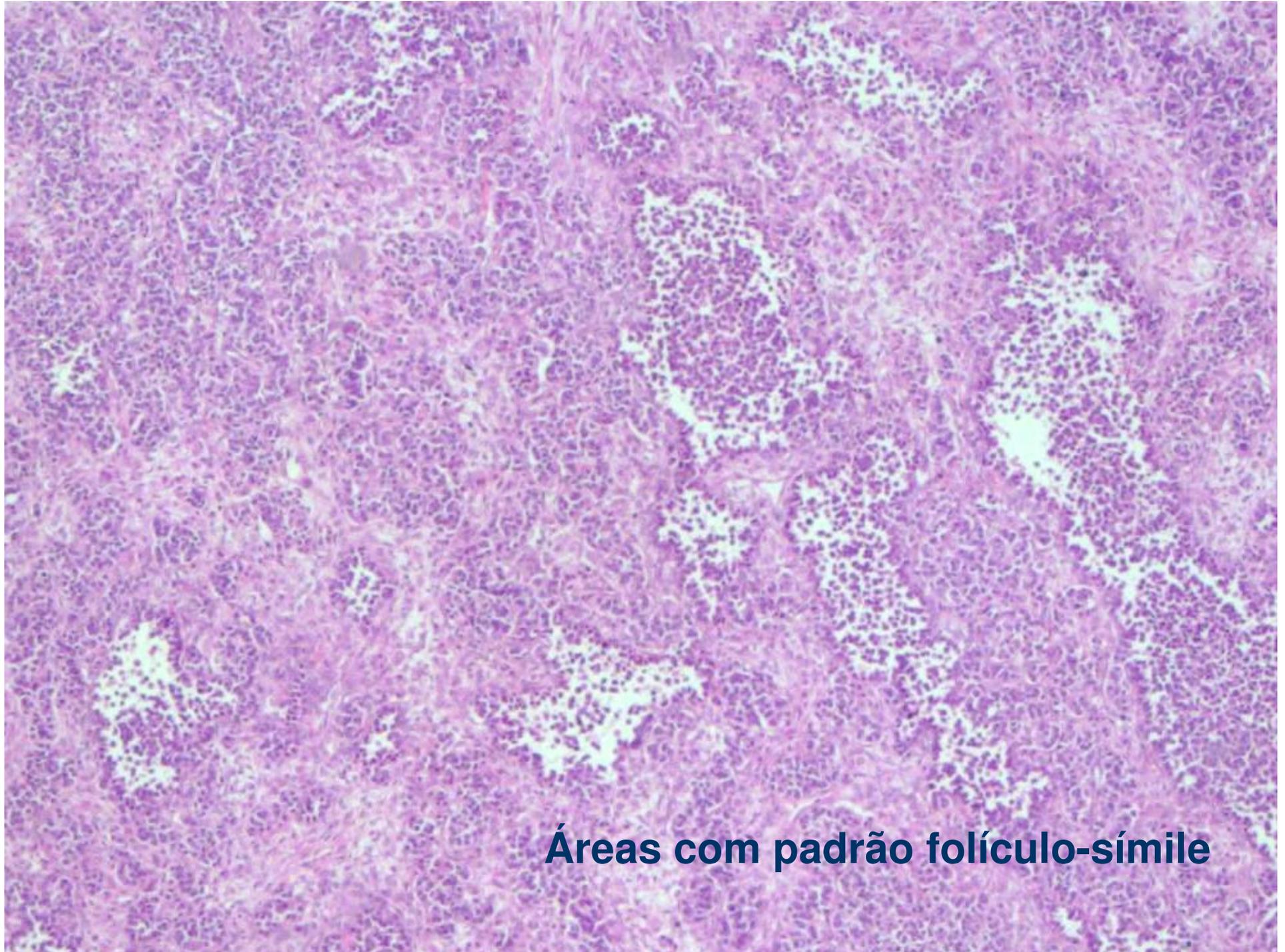

**Áreas com padrão folículo-símile**

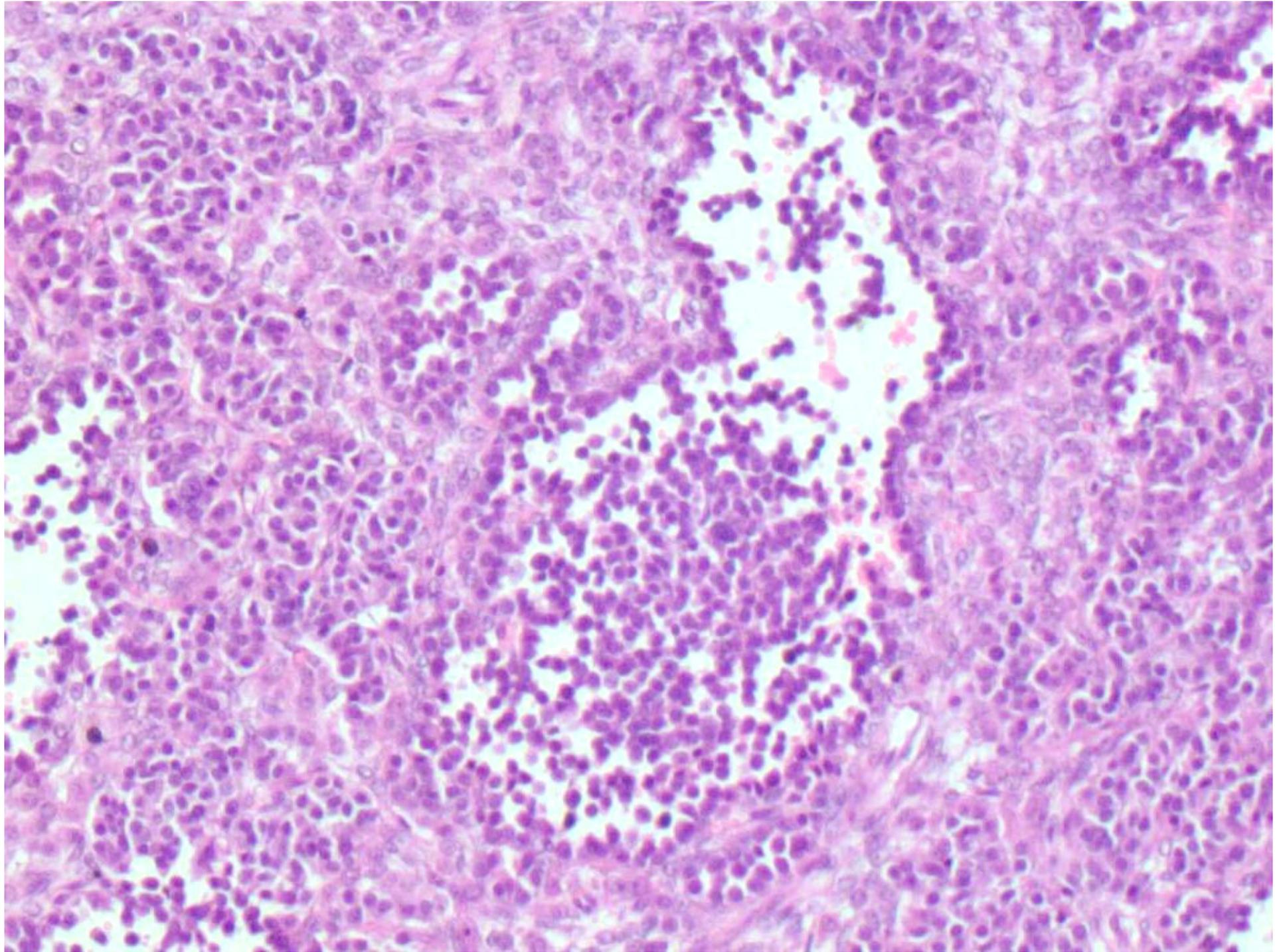

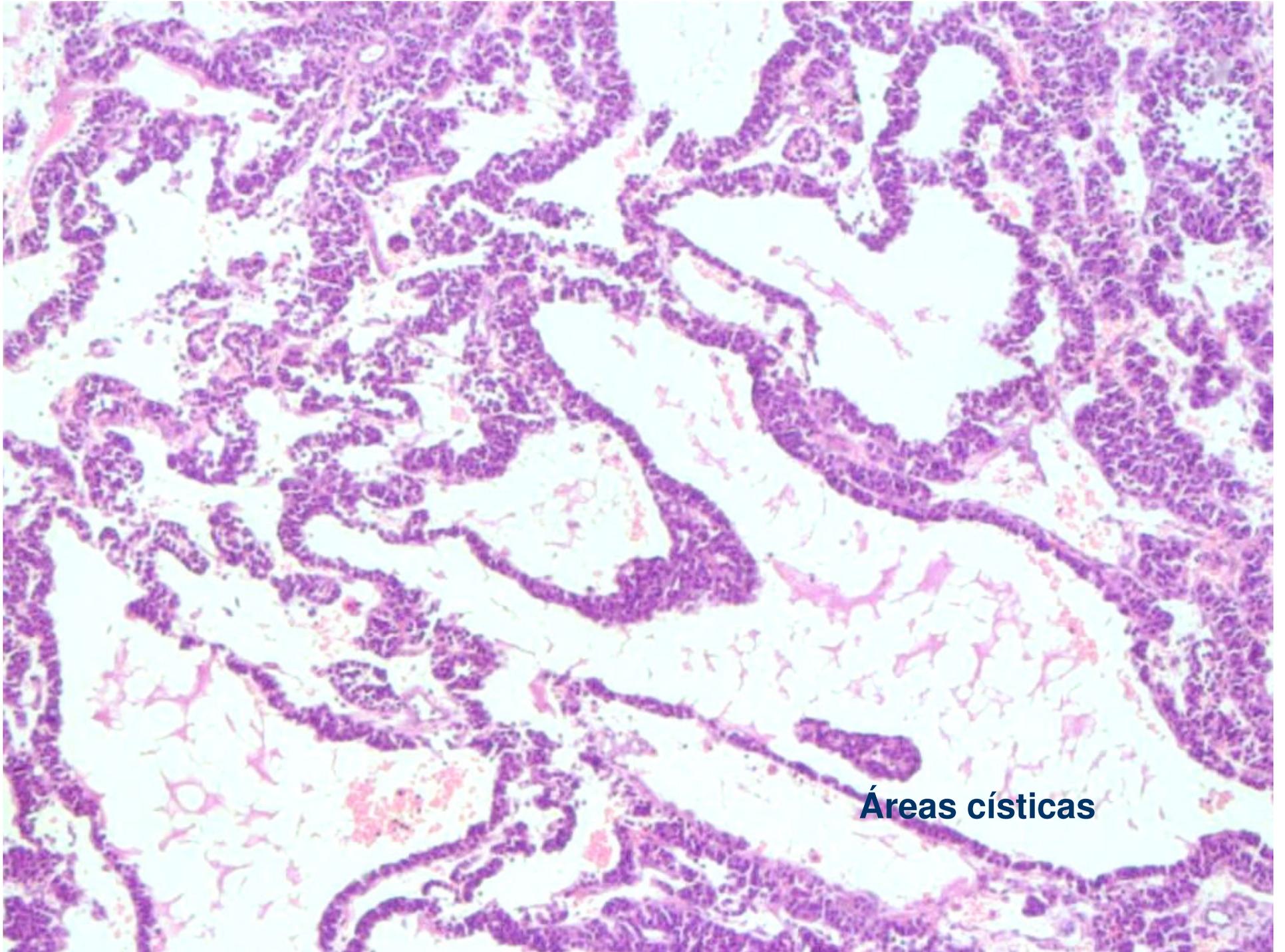

**Áreas císticas**









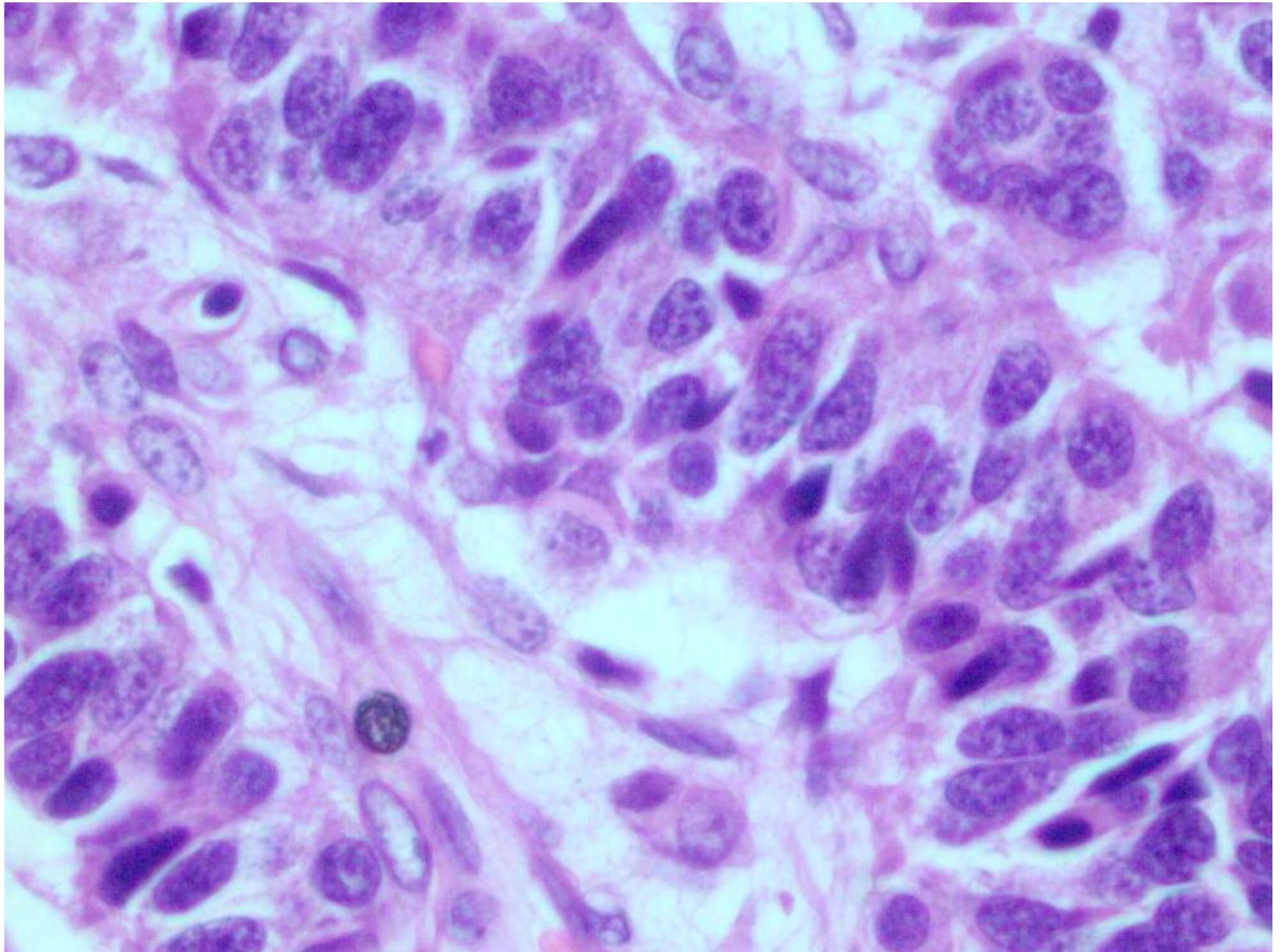

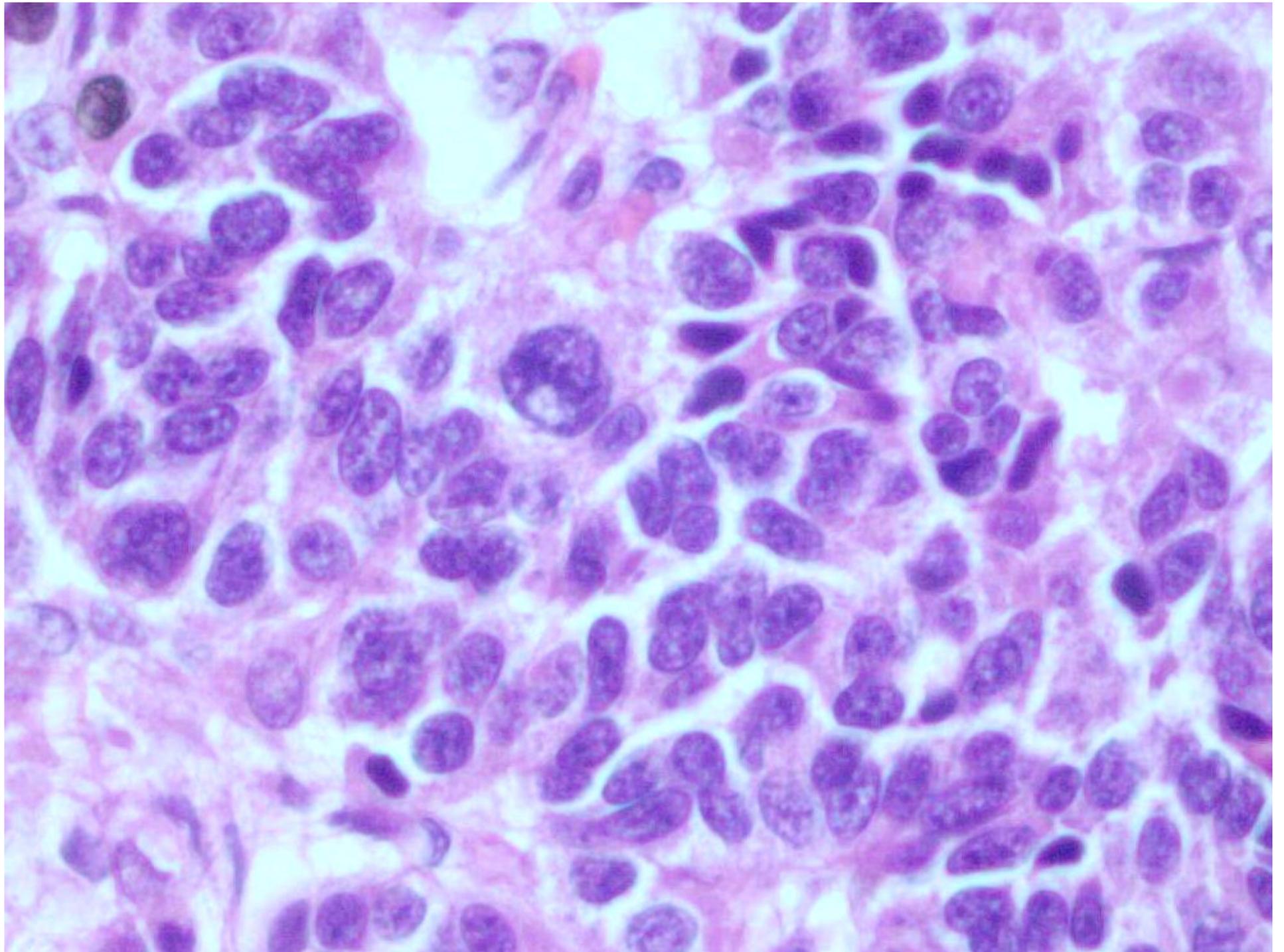

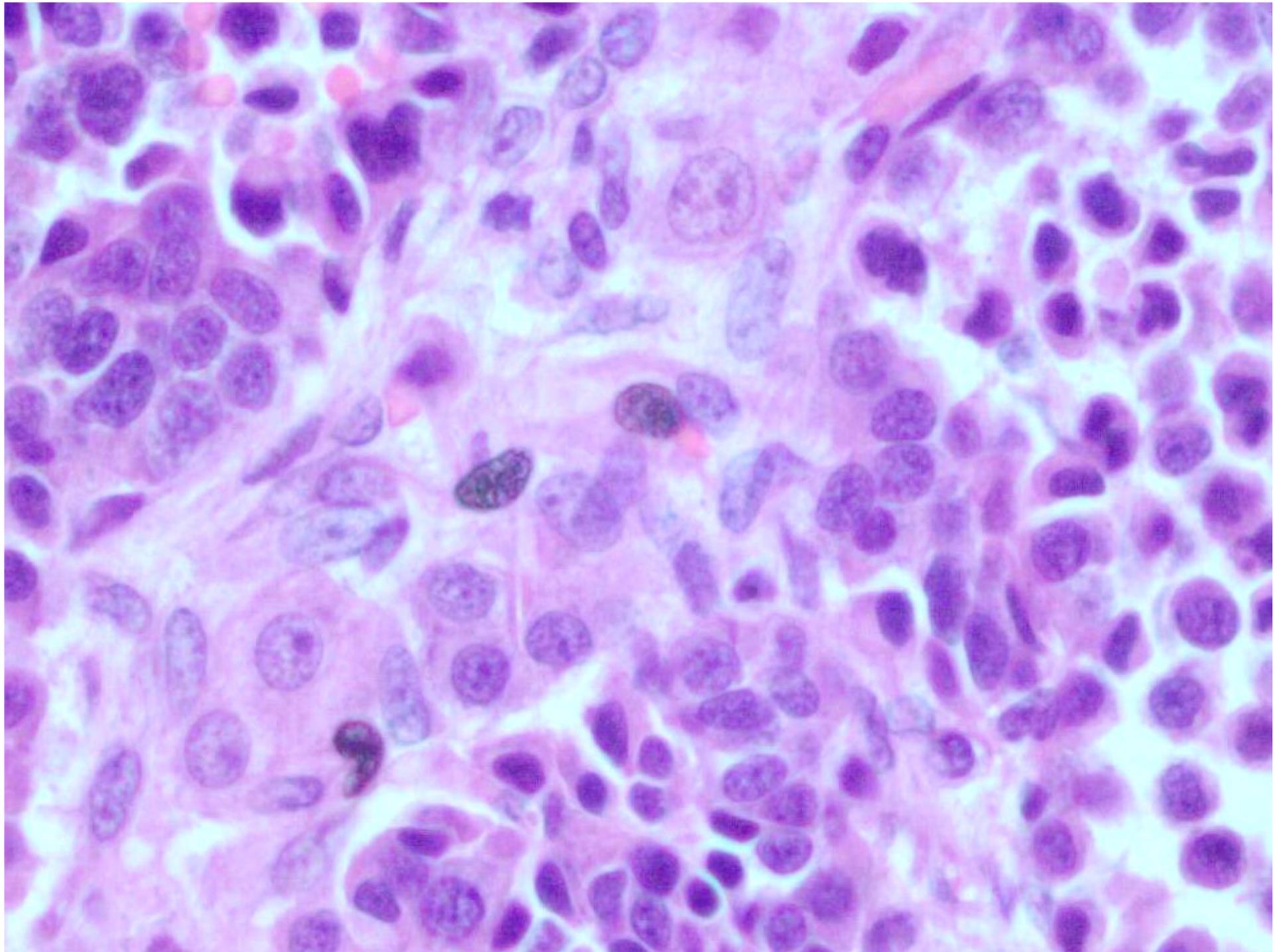

# IMUNO-HISTOQUÍMICA

- ◆ Cromogranina: positivo
- ◆ Sinaptofisina: positivo
- ◆ Inibina: negativo



# ESCOLHA O MELHOR DIAGNÓSTICO:

- ◆ Tumor carcinóide ovariano
- ◆ Tumor de células de Sertoli-Leydig
- ◆ Carcinoma de pequenas células
- ◆ Tumor de células da granulosa



**DIAGNÓSTICO**



**TUMOR CARCINÓIDE  
OVARIANO**



# TUMOR CARCINÓIDE OVARIANO

---

---

- ◆ Segundo mais freqüente dos Teratomas monodérmicos
- ◆ Formas puras ou combinadas
- ◆ Pacientes na peri ou pós-menopausa
- ◆ Síndrome carcinóide



# TUMOR CARCINÓDE OVARIANO

◆ Tipos:

- Insular
- Trabecular
- Mucinoso





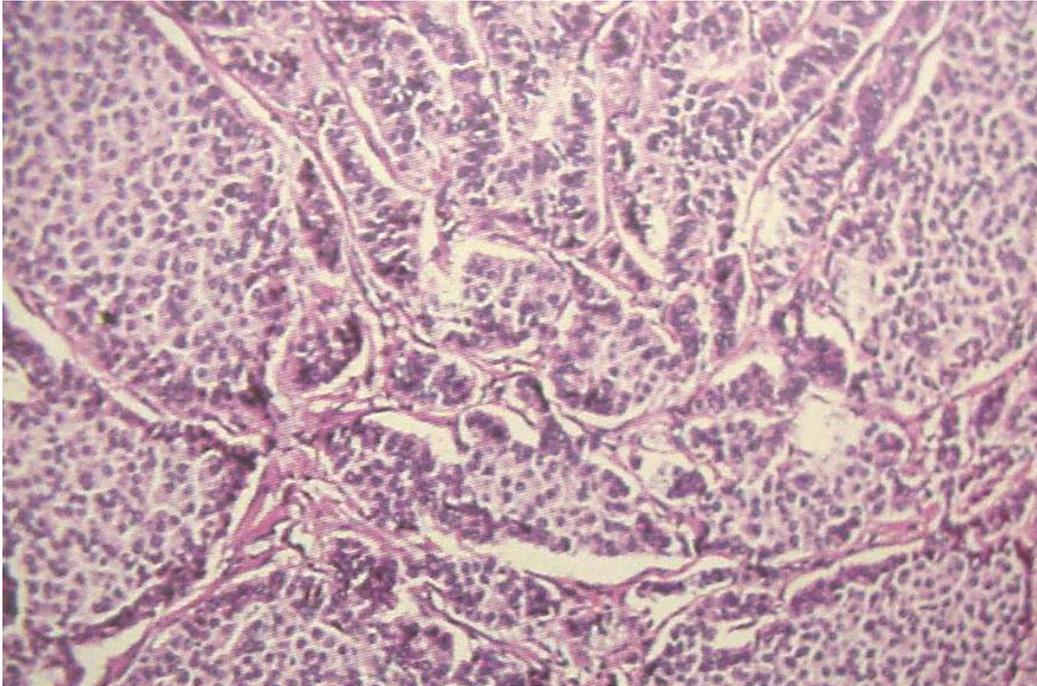

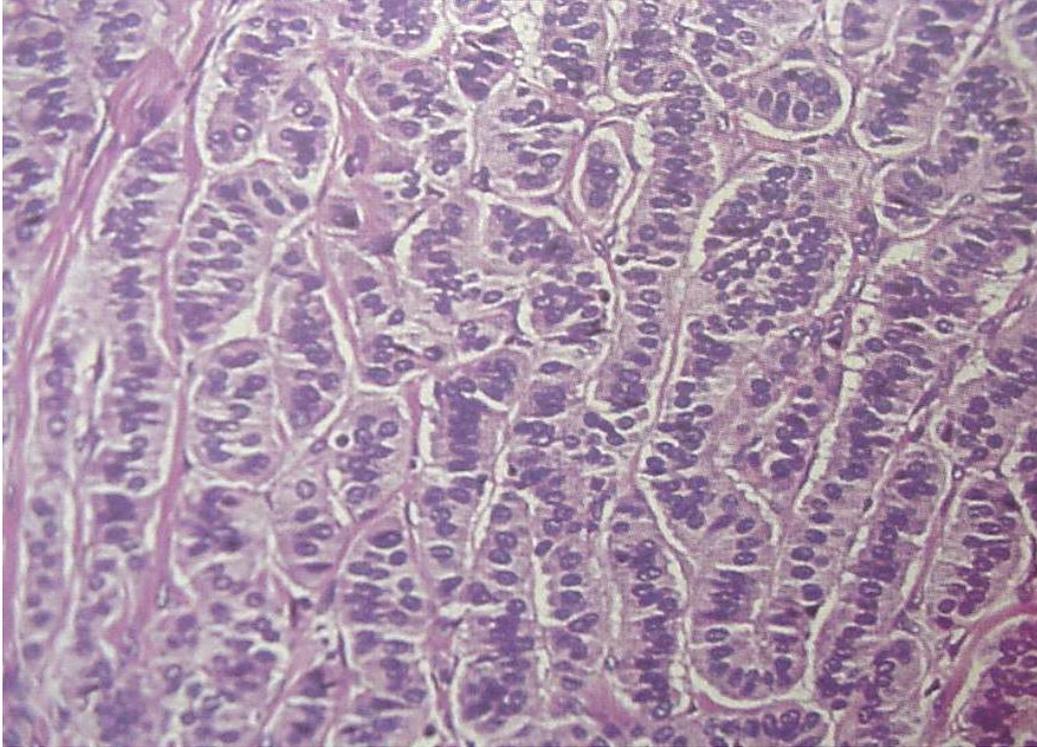

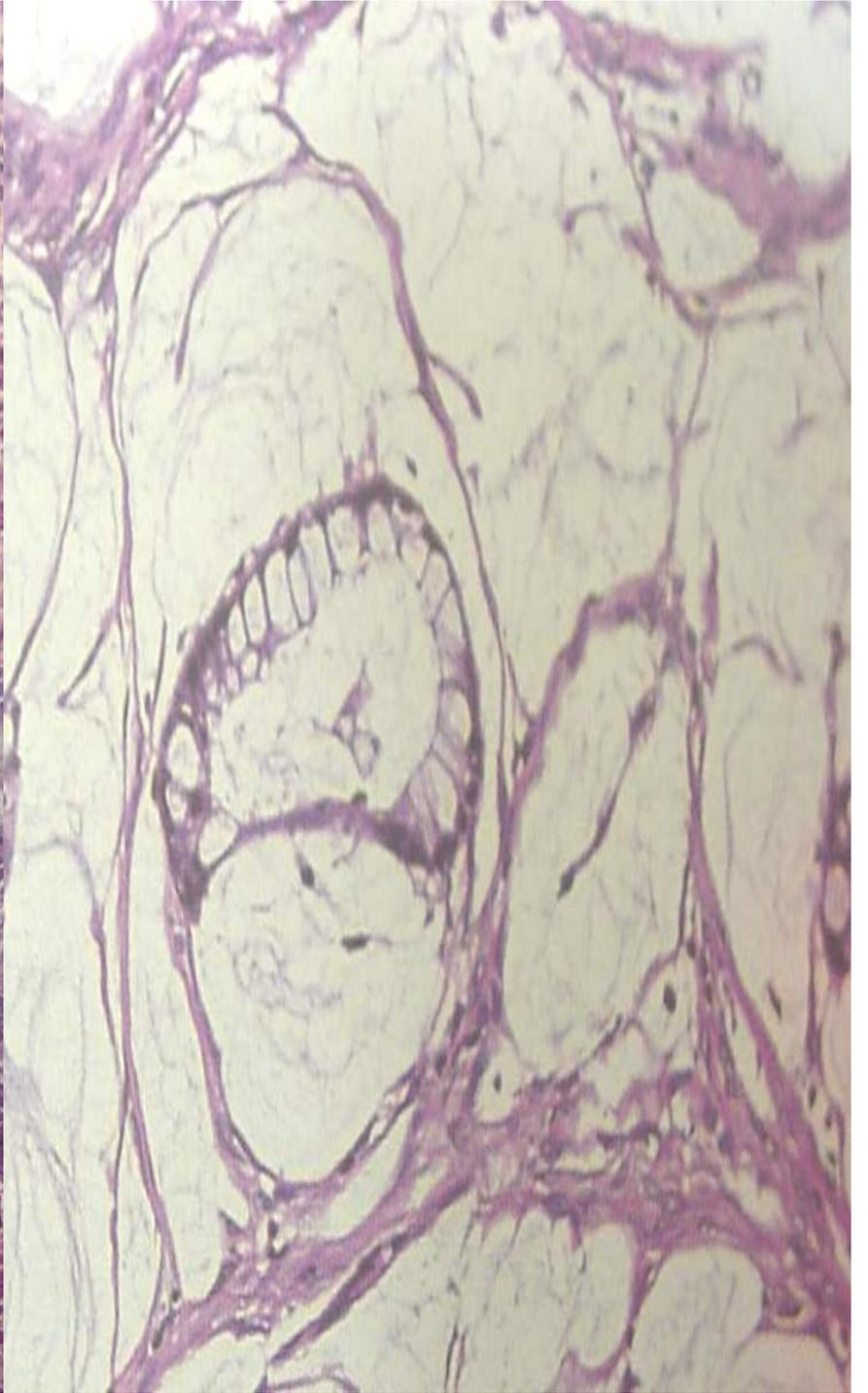

# DIAGNÓSTICO DIFERENCIAL

---

---

- ◆ Metástase
- ◆ Tumor de células de Sertoli-Leydig
- ◆ Carcinoma de pequenas células
- ◆ Tumor de células da granulosa

# Tumor de células da Granulosa, tipo adulto



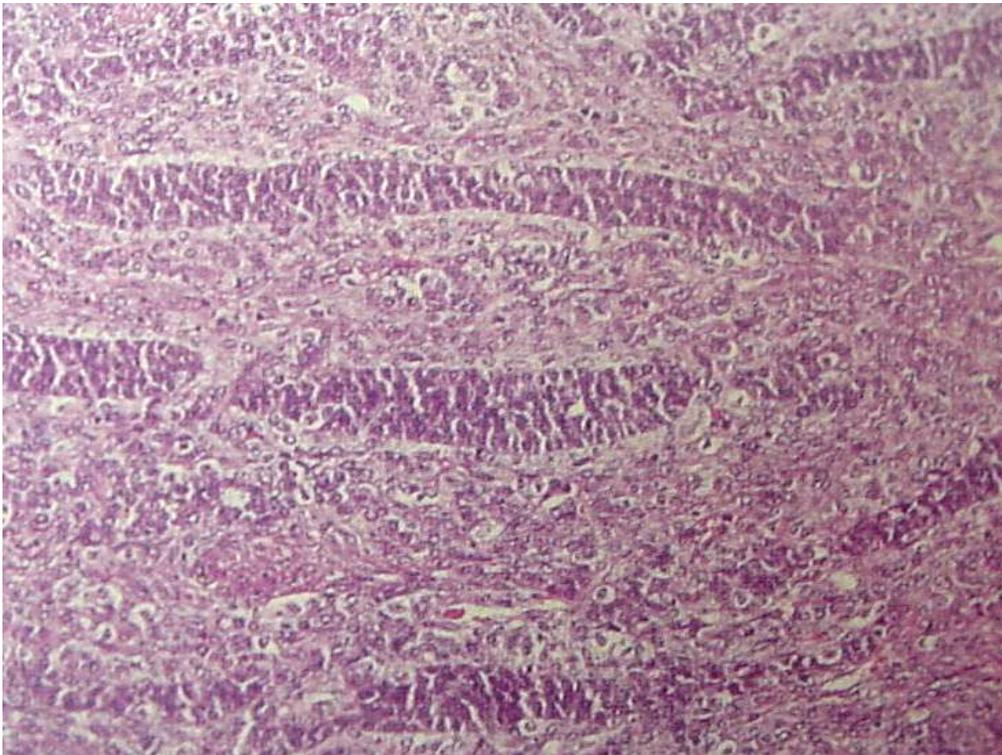

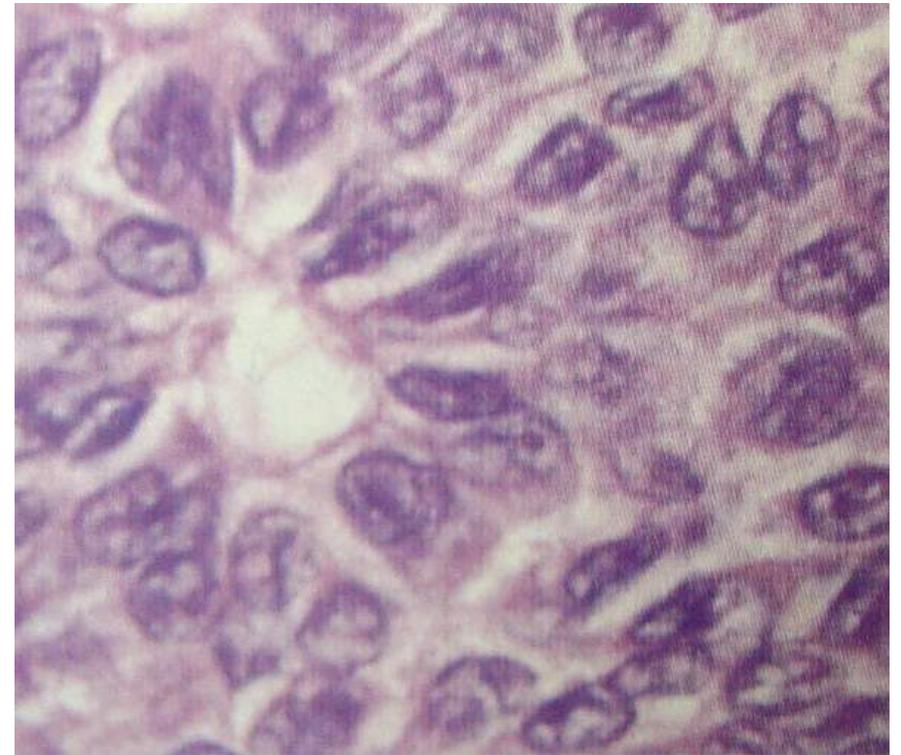

# Carcinoma de pequenas células



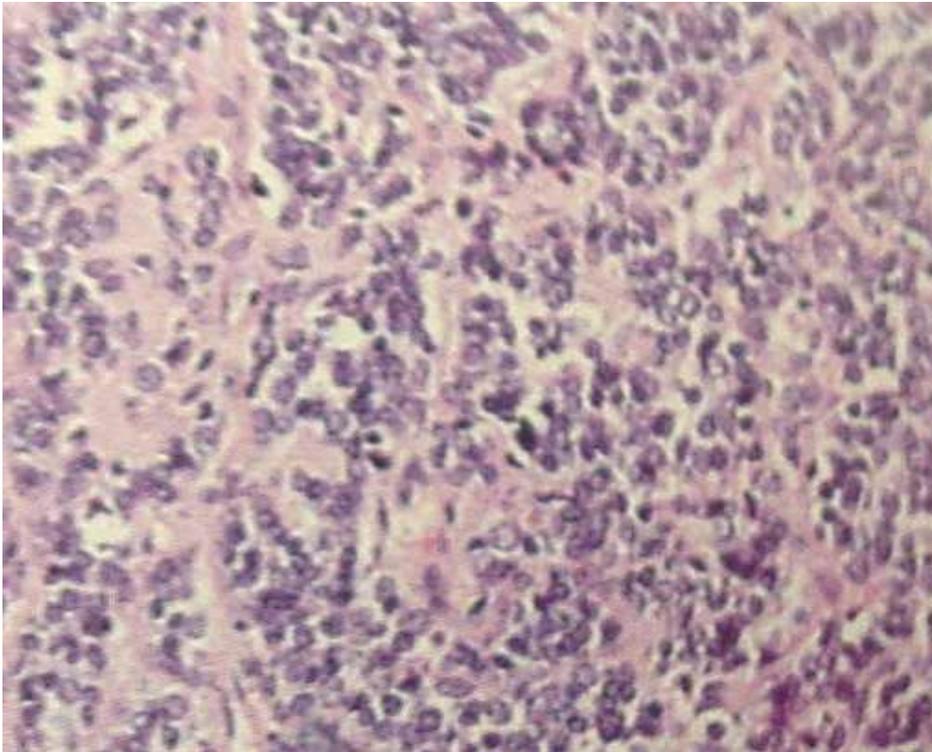

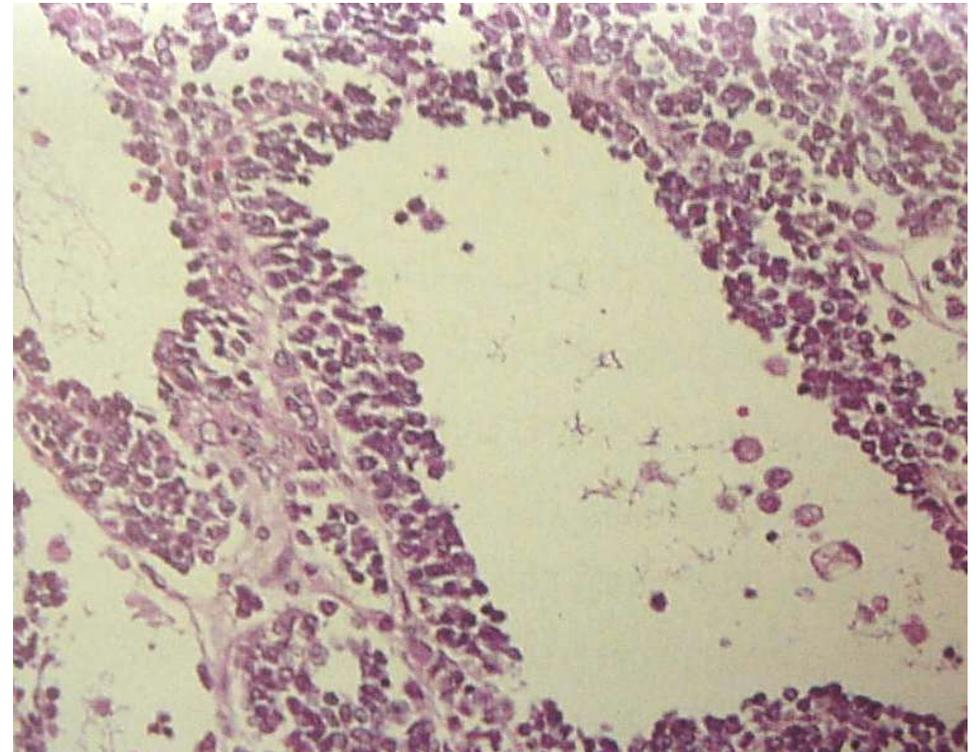

# Tumor de células de Sertoli-Leydig



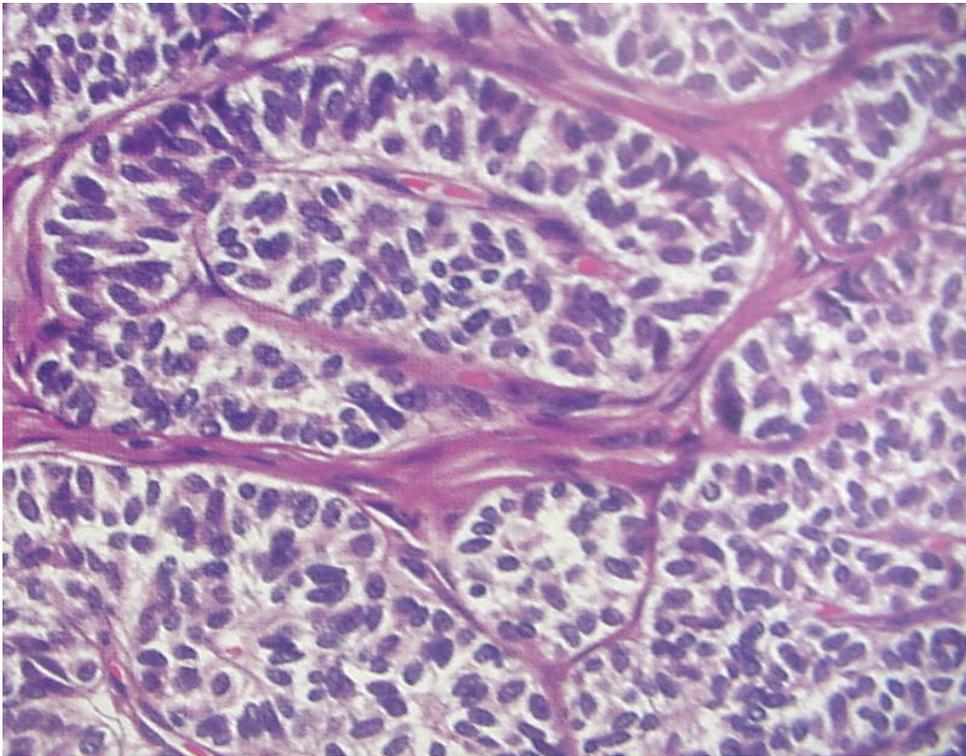

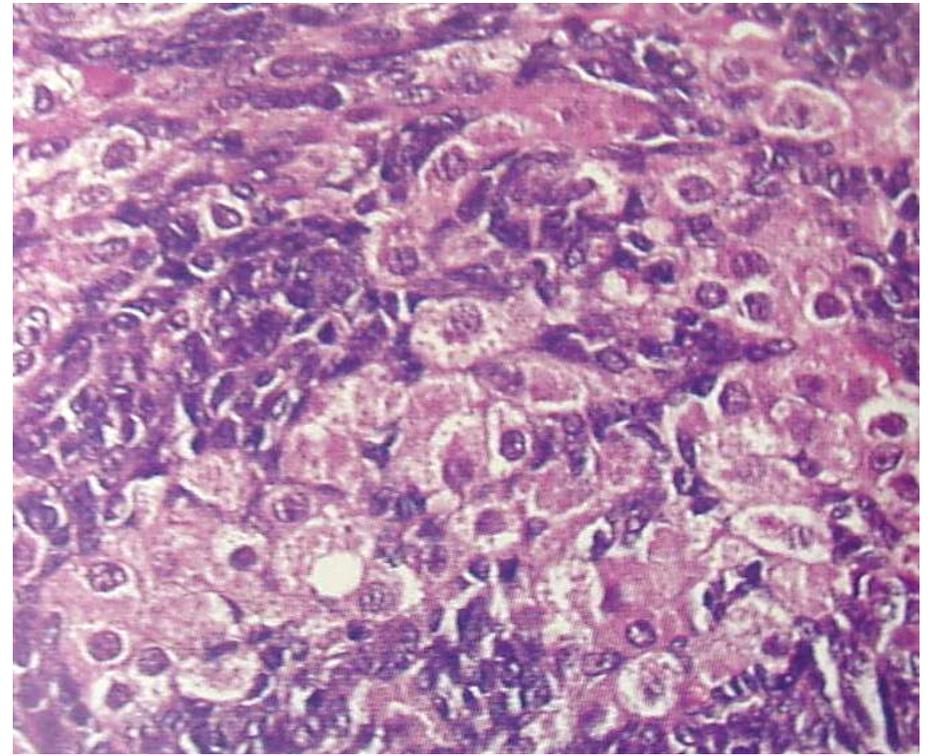

# REFERÊNCIAS

1: [Eur J Gynaecol Oncol](#), 2003;24(6):574-6.

**Primary carcinoid tumor of the ovary: a case report.**

[Kuscu E](#), [Eroglu D](#), [Ozdemir BH](#), [Secme S](#), [Haberal A](#).

1: [Arch Gynecol Obstet](#), 2008 Jan;277(1):79-82. Epub 2007 Jul 5.

**Primary carcinoid tumor of the ovary: a case report.**

[Somak R](#), [Shramana M](#), [Vijay S](#), [Nita K](#).

# REFERÊNCIAS

1: [Gynecol Oncol](#). 1996 May;61(2):259-65.

**Primary ovarian carcinoid tumors.**

[Davis KP](#), [Hartmann LK](#), [Keeney GL](#), [Shapiro H](#).

1: [Cancer](#). 1982 Oct 1;50(7):1403-7.

**Primary trabecular carcinoid tumor of the ovary.**

[Talerman A](#), [Evans MI](#).

# REFERÊNCIAS

1: [Int J Gynaecol Obstet](#). 1996 Feb;52(2):195-6.

**Primary trabecular carcinoid tumor of the ovary.**

[Ren JH](#), [Chang DY](#), [Huang SC](#).

# A SBP agradece a sua participação

